

AMERICAN ACADEMY OF OPHTHALMOLOGY®

Ocular Oncology and Pathology 2023

Myth or Reality? Wide-Opening Breakthroughs in Ophthalmic Oncology and Pathology

Subspecialty Day | AAO 2023 San Francisco | Nov 3

Ocular Oncology and Pathology 2023

Myth or Reality? Wide-Opening Breakthroughs in Ophthalmic Oncology and Pathology

Program Directors

Claudia Maria Prospero Ponce MD and Miguel A Materin MD

In conjunction with the American Association of **Ophthalmic Oncologists and Pathologists**

Moscone Center San Francisco, California Friday, Nov. 3, 2023

Presented by: The American Academy of Ophthalmology

Ocular Oncology and Pathology 2023 Planning Group Claudia Maria Prospero Ponce MD Program Director Miguel A Materin MD Program Director Matthew W Wilson MD

Subspecialty Day 2023 Advisory Committee R Michael Siatkowski MD Associate Secretary Julie Falardeau MD Jennifer Irene Lim MD Shahzad I Mian MD Jody R Piltz MD Sonia H Yoo MD Bennie H Jeng MD Secretary for Annual Meeting



AMERICAN ACADEMY OF OPHTHALMOLOGY® Protecting Sight. Empowering Lives.

Staff

Ann L'Estrange, Subspecialty Day Manager Mecca Boutte, Project Specialist Melanie R Rafaty CMP, Director, Scientific Meetings Debra Rosencrance CMP CAE, Vice President, Meetings & Exhibits Patricia Heinicke Jr, Copy Editor Mark Ong, Designer Jim Frew, Cover Design





Basic and Clinical Science Course:

An Ongoing Commitment to Education

Covering all subspecialties, the BCSC books are an invaluable resource not just for residents but also for practicing ophthalmologists.

The BCSC books are authored and revised by expert ophthalmic subspecialists, ensuring that the information presented is accurate, up-to-date, and authoritative. Please join us in thanking these volunteers for their hard work and commitment to education.

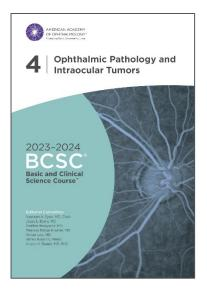

Faculty for BCSC Section 4 Ophthalmic Pathology and Intraocular Tumors

Jesse L. Berry, MD *Co-Chair* Los Angeles, California

Tatyana Milman, MD *Co-Chair* Philadelphia, Pennsylvania

Elaine M. Binkley, MD Iowa City, Iowa Swathi Kaliki, MD Telangana, India

Nora V. Laver, MD Boston, Massachusetts

Vivian Lee, MD Philadelphia, Pennsylvania

Amanda C. Maltry, MD Minneapolis, Minnesota

All Ophthalmologists are Invited to Help

The BCSC is created by ophthalmologists for ophthalmologists. As such, the writing committees are always looking for and considering new members. No previous experience necessary. As part of BCSC's commitment to diversity, we seek individuals who are good at writing and editing, and represent all aspects of the AAO's diverse membership, including gender, ethnicity, geography, and private versus academic practice. If you are interested in volunteering for a BCSC writing committee, please submit a CV and indicate your area of interest to: aaovolunteer@aao.org.

Ocular Oncology and Pathology Subspecialty Day 2023 Program Planning Group

On behalf of the American Academy of Ophthalmology and the American Association of Ophthalmic Oncologists and Pathologists (AAOOP), it is our pleasure to welcome you to San Francisco and Ocular Oncology and Pathology 2023: Myth or Reality? Wide-Opening Breakthroughs in Ophthalmic Oncology and Pathology.



Claudia Maria Prospero Ponce MD Program Director

None



Miguel A Materin MD Program Director

Astra Zeneca: C Carl Zeiss Meditec: L Castle Biosciences, Inc.: C Ideaya Biosciences: C

Program Planning Group



Matthew W Wilson MD Immunocore: C

Subspecialty Day 2023 Advisory Committee

iv

R Michael Siatkowski MD, Associate Secretary (Pediatric Ophthalmology) None

Bennie H Jeng MD (Secretary for Annual Meeting) GlaxoSmithKline: C Kiora: US

Julie Falardeau MD (Neuro-Ophthalmology) Medpace: S

Jennifer Irene Lim MD (Retina)

Adverum Biotechnologies: S Alderya Therapeutics, Inc.: S Allergan, Inc.: C Aura Biosciences, Inc.: C Chengdu Kanghong: S Cognition Therapeutics: C Eyenuk, Inc.: C Genentech: C,S,L Greybug: S Iveric Bio: C JAMA Network: C Janssen Pharmaceuticals, Inc.: S Luxa: C NGM: S Novartis Pharma AG: C Opthea: C Quark Pharmaceuticals: C Regeneron Pharmaceuticals, Inc.: C,S Santen, Inc.: C Spring Vision: S Stealth Biotherapeutics: S Taylor & Francis (CRC Press): P Unity: C Viridian: C

Shahzad I Mian MD (Cornea)

Kowa American Corp.: S Novartis: S VisionCare, Inc.: S

Jody R Piltz MD (Glaucoma)

Aerie Pharmaceuticals, Inc.: C,L Alcon Laboratories, Inc.: C,L Nanoscope Therapeutics: C

Sonia H Yoo MD

(Refractive Surgery) Carl Zeiss Meditec: C Dermavant: C Oyster Point Pharma: C

AAO Staff

Mecca Boutte None

Ann L'Estrange None

Melanie Rafaty None

Debra Rosencrance None

Beth Wilson None

Ocular Oncology and Pathology 2023 Contents

| | Program Planning Group iii |
|--------------|--|
| | CME vi |
| | Faculty Listing viii |
| | Using the Mobile Meeting Guide to Interact During the Meeting xii |
| | Program Schedule xiii |
| Section I: | Loch Ness Monster's Deep-Diving Into Liquid Biopsies 1 |
| Section II: | Bigfoot and Its Footprints in Ocular Melanoma Diagnosis, Prognosis, and Treatments 8 |
| Section III: | Giant Cyclops' Thunderstruck in Earth—Retinoblastoma Revamped 17 |
| Section IV: | Walking Over a Flat Earth—A Jump Toward Diversity, Equity, and Inclusion (DEI) 28 |
| | United for Sight: A Vision for Effective Advocacy 35 |
| Section V: | Kraken's Tentacles and a Spun Toward Other Tumors! 37 |
| | Faculty Financial Disclosure 51 |
| | Presenter Index 54 |

Contents

CME Credit

The Academy's CME Mission Statement

The purpose of the American Academy of Ophthalmology's Continuing Medical Education (CME) program is to present ophthalmologists with the highest quality lifelong learning opportunities that promote improvement and change in physician practices, performance, or competence, thus enabling such physicians to maintain or improve the competence and professional performance needed to provide the best possible eye care for their patients.

Ocular Oncology and Pathology Subspecialty Day 2023 Learning Objectives

Upon completion of this activity, participants should be able to:

- Identify clinical and pathologic features of certain tumors, such as uveal melanoma, retinoblastoma, and lymphoma
- Explain current therapeutic options, including new areas of individualized targeted therapy of certain ocular tumors
- Recognize advances in solid tissue and liquid biopsies and ocular pathology
- Determine when a patient should be referred to an ocular oncology center and when to consult an ocular pathologist
- Recognize the value of diversity, equity, and inclusion in the practice of ophthalmic pathology and oncology

Ocular Oncology and Pathology Subspecialty Day 2023 Target Audience

The intended target audience for this program is practicing ophthalmologists, ocular pathologists, ocular oncologists, residents in training, and fellows.

Teaching at a Live Activity

Teaching an instruction course or delivering a scientific paper or poster is not an AMA PRA Category 1 Credit[™] activity and should not be included when calculating your total AMA PRA Category 1 Credits[™]. Presenters may claim AMA PRA Category 1 Credits[™] through the American Medical Association. To obtain an application form, please contact the AMA at www.ama-assn.org.

Scientific Integrity and Disclosure of Conflicts of Interest

The American Academy of Ophthalmology is committed to ensuring that all CME information is based on the application of research findings and the implementation of evidence-based medicine. The Academy seeks to promote balance, objectivity, and absence of commercial bias in its content. All persons in a position to control the content of this activity must disclose any and all financial interests. The Academy has mechanisms in place to resolve all conflicts of interest prior to an educational activity being delivered to the learners.

Control of Content

The American Academy of Ophthalmology considers presenting authors, not coauthors, to be in control of the educational content. It is Academy policy and traditional scientific publishing and professional courtesy to acknowledge all people contributing to the research, regardless of CME control of the live presentation of that content. This acknowledgment is made in a similar way in other Academy CME activities. Though coauthors are acknowledged, they do not have control of the CME content, and their disclosures are not published or resolved.

Subspecialty Day 2023 CME Credit

The American Academy of Ophthalmology is accredited by the Accreditation Council for Continuing Medical Education (ACCME) to provide CME for physicians.

Friday Subspecialty Day Activity: Glaucoma, Neuro-Ophthalmology, Ocular Oncology and Pathology, Refractive Surgery, Retina (Day 1)

The Academy designates this Other (blended live and enduring material) activity for a maximum of 12 AMA PRA Category 1 *Credits*TM. Physicians should claim only the credit commensurate with the extent of their participation in the activity.

Saturday Subspecialty Day Activity: Cornea, Oculofacial Plastic Surgery, and Retina (Day 2)

The Academy designates this Other (blended live and enduring material) activity for a maximum of 12 AMA PRA Category 1 CreditsTM. Physicians should claim only the credit commensurate with the extent of their participation in the activity.

Physicians registered as In Person and Virtual are eligible to claim the above CME credit.

Attendance Verification for CME Reporting

Before processing your requests for CME credit, the Academy must verify your attendance at AAO 2023 and/or Subspecialty Day. Badges are no longer mailed before the meeting. Picking up your badge onsite will verify your attendance.

How to Claim CME

Attendees can claim credits online.

For AAO 2023, you can claim CME credit multiple times, up to the 50-credit maximum, through March 29, 2024. You can claim some in 2023 and some in 2024, or all in the same year.

For 2023 Subspecialty Day, you can claim CME credit multiple times, up to the 12-credit maximum per day, through

March 29, 2024. You can claim some in 2023 and some in 2024, or all in the same year.

You do not need to track which sessions you attend, just the total number of hours you spend in sessions for each claim.

You can view content in the virtual meeting through March 1, 2024.

Academy Members

CME transcripts that include AAOE Half-Day Coding Sessions, Subspecialty Day, and/or AAO 2023 credits will be available to Academy members through the Academy's CME Central web page.

The Academy transcript cannot list individual course attendance. It will list only the overall credits claimed for educational activities at AAOE Half-Day Coding Sessions, Subspecialty Day, and/or AAO 2023.

Nonmembers

The Academy provides nonmembers with verification of credits earned and reported for a single Academy-sponsored CME activity.

Proof of Attendance

You will be able to obtain a CME credit reporting/proof-ofattendance letter for reimbursement or hospital privileges, or for nonmembers who need it to report CME credit:

Academy Members

When you claim CME credits and complete the evaluation, you will be able to print a certificate/proof-of-attendance letter from your transcript page. Your certificate will also be emailed to you.

Nonmembers

When you claim CME credits and complete the evaluation, a new browser window will open with a PDF of your certificate. Please disable your pop-up blocker. Your certificate will also be emailed to you.

CME Questions

Send your questions about CME credit reporting to cme@aao.org. For Continuing Certification questions, contact the American Board of Ophthalmology at MOC@abpo.org.

Faculty



David Arturo Ancona Lezama MD Mexico City, Mexico



Mary E Aronow MD Frederick, MD



Jesse L Berry MD Altadena, CA



César A Briceño MD Philadelphia, PA



Paul J Bryar MD Chicago, IL



Patricia Chévez-Barrios MD Houston, TX



Maria Miguelina de la Garza MD Houston, TX



Hakan Demirci MD Ann Arbor, MI



Mukul K Divatia MBBS Houston, TX



Ambar Faridi MD Portland, OR



Jasmine H Francis MD New York, NY



Dan S Gombos MD Houston, TX



John A Gonzales MD San Francisco, CA



Hans E Grossniklaus MD Atlanta, GA



J William Harbour MD Dallas, TX



Swathi Kaliki MD Hyderabad, India



Carol L Karp MD Miami, FL



Arpita Suketu Maniar MD MBBS Durham, NC



Brian P Marr MD New York, NY



Miguel A Materin MD Durham, NC



Tara A McCannel MD Los Angeles, CA



Tatyana Milman MD Jenkintown, PA



Prithvi Mruthyunjaya MD Palo Alto, CA



Marlana Orloff MD Philadelphia, PA

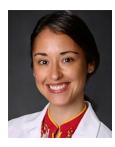

Claudia Maria Prospero Ponce MD El Paso, TX



Jose S Pulido MD MS Philadelphia, PA



Rajesh C Rao MD Ann Arbor, MI



Nikisha Q Richards MD FACS Chesterfield, VA



Debbie Rigney Walley MD Houston, TX



Fausto J Rodriguez MD Los Angeles, CA



Diva R Salomao MD Rochester, MN



Amy C Schefler MD Houston, TX



Amish C Shah MD Philadelphia, PA



Carol L Shields MD Philadelphia, PA



Arun D Singh MD Cleveland, OH



Alison H Skalet MD PhD Portland, OR



Andrew W Stacey MD Seattle, WA



Basil K Williams MD Miami, FL



Matthew W Wilson MD Memphis, TN

xii

Ask a Question During the Meeting Using the Mobile Meeting Guide

To ask the moderator a question during the meeting, follow the directions below.

- Access at www.aao.org/mobile
- Select "Polls/Q&A"
- Select "Current Session"
- Select "Interact with this session (live)" to open a new window
- Choose "Ask a Question"



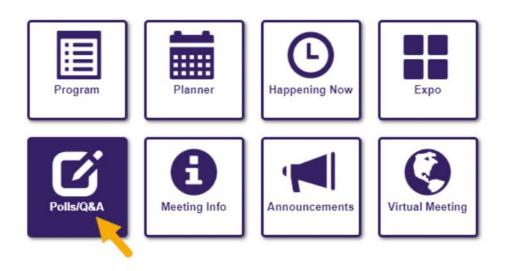

Ocular Oncology and Pathology Subspeciality Day 2023

Myth or Reality? Wide-Opening Breakthroughs in Ophthalmic Oncology and Pathology

FRIDAY, NOV. 3, 2023

| 8:00 AM | Welcome and Introductions | Claudia Maria Prospero Ponce MD Miguel A Materin MD |
|---------|---------------------------|--|
| | | |

| Section I: | Loch Ness Monster's Deep-Diving Into Liquid Biopsies | | |
|------------|---|-------------------------|---|
| | Moderators: Patricia Chévez-Barrios MD and Jose S Pulido MD MS | | |
| 8:05 AM | Science Behind Liquid Biopsy: Molecular Background | Debbie Rigney Walley MD | 1 |
| 8:15 AM | Aqueous Humor and Vitreous Needle Biopsy Technique and Care | Tara A McCannel MD | 2 |
| 8:25 AM | Retinoblastoma Liquid Biopsies: Where Are We Now? | Jesse L Berry MD | 3 |
| 8:35 AM | Uveal Melanoma Liquid Biopsies: Are We Going Anywhere? | Amy C Schefler MD | 4 |
| 8:45 AM | Liquid Biopsy Is Positive: Yes, It Is Vitreoretinal Lymphoma | Rajesh C Rao MD | 6 |
| 8:55 AM | Liquid Biopsy Is Positive: No, It Is Not Vitreoretinal Lymphoma | John A Gonzales MD | 7 |

Section II: Bigfoot and Its Footprints in Ocular Melanoma Diagnosis, Prognosis, and Treatments

| | Moderator: Prithvi Mruthyunjaya MD | | |
|----------|---|----------------------|----|
| 9:05 AM | PRAME and Other Markers | J William Harbour MD | 8 |
| 9:15 AM | Who Should Be Tested For HLA-A*02:01? | Marlana Orloff MD | 9 |
| 9:25 AM | AU-011: What Have We Learned? | Brian P Marr MD | 10 |
| 9:35 AM | Unresectable/Metastatic Uveal Melanoma: Treatments on the Horizon | Marlana Orloff MD | 11 |
| 9:45 AM | Prospective Trial For Radiation Retinopathy | Arun D Singh MD | 12 |
| 9:55 AM | Artificial Intelligence in Uveal Melanoma | Andrew W Stacey MD | 16 |
| 10:05 AM | Roundtable Discussion: When, Who, and How | | |
| | Moderator: Prithvi Mruthyunjaya MD | | |
| | Panelists: J William Harbour MD, Brian P Marr MD, Marlana Orloff MD, Arun D Singh MD, and Andrew W Stacey MD | | |
| 10:20 AM | REFRESHMENT BREAK | | |

Section III: Giant Cyclops' Thunderstruck in Earth-Retinoblastoma Revamped

| | Moderator: Dan S Gombos MD | | |
|----------|--|----------------------------|----|
| 10:50 AM | What's New in Retinoblastoma Diagnoses and Treatment in the World? | Swathi Kaliki MD | 17 |
| 11:00 AM | Children's Oncology Group: Current Treatment Trends | Dan S Gombos MD | 18 |
| 11:10 AM | Molecular and Pathology Testing in Retinoblastoma: Why, When, and How to Test? | Patricia Chévez-Barrios MD | 19 |
| 11:20 AM | Retinoblastoma Achievements Across Countries: Cybersight | Matthew W Wilson MD | 20 |
| 11:30 AM | Retinoblastoma Achievements Across Countries: International Retinoblastoma Consortium | Dan S Gombos MD | 21 |

xiv Program Schedule

| 11:40 AM | Retinoblastoma Overview in Mexico | David Arturo Ancona Lezama MD | 22 | | | |
|----------|---|----------------------------------|----|--|--|--|
| 11:50 AM | Is Intra-arterial Chemotherapy for Everyone? Part 1 | Jasmine H Francis MD | 26 | | | |
| 12:00 PM | Is Intra-arterial Chemotherapy for Everyone? Part 2 | Carol L Shields MD | 27 | | | |
| 12:10 PM | Roundtable Discussion | | | | | |
| | Moderator: Dan S Gombos MD | | | | | |
| | Panelists: David Arturo Ancona Lezama MD, Patricia Chévez-Barrios MD, Jasmine H Francis MD, Swathi Kaliki MD, Amish C Shah MD, Carol L Shields MD, and Matthew W Wilson MD | | | | | |
| 12:25 PM | LUNCH and American Association of Ophthalmic Oncologists ar | nd Pathologists Business Meeting | | | | |

Section IV: Walking Over a Flat Earth—A Jump Toward Diversity, Equity, and Inclusion (DEI)

| | Moderator: Basil K Williams MD | | |
|---------|--|--|---------|
| 1:45 PM | Baseline Comprehension and Verbiage: DEI Background | Ambar Faridi MD | 28 |
| 1:53 PM | Bias: Explicit vs. Implicit (Tests Available) | César A Briceño MD | 29 |
| 2:01 PM | Oculoplastics-Ocular Surgery and DEI | Nikisha Q Richards MD FACS | 30 |
| 2:09 PM | Women in Ocular Oncology and Pathology | Diva R Salomao MD | 31 |
| 2:17 PM | DEI's Current Application to Ocular Oncology | Basil K Williams MD | 32 |
| 2:25 PM | DEI Wave: Reaching a Balance | Miguel A Materin MD | 33 |
| 2:33 PM | A Look Back at American Association of Ophthalmic Oncologists and Pathologists Membership Representation: Ten-Year Projection | Patricia Chévez-Barrios MD and Claudia Maria Prospero Ponce MD | d 34 |
| 2:41 PM | United for Sight: A Vision for Effective Advocacy | Alison H Skalet MD PhD | 35 |
| 2:46 PM | REFRESHMENT BREAK | | |

Section V: Kraken's Tentacles and a Spun Toward Other Tumors!

| | Moderator: Hans E Grossniklaus MD | | |
|---------|---|---|----|
| 3:11 PM | Ocular Surface Tumors and Advances | Carol L Karp MD | 37 |
| 3:21 PM | Conjunctival Carcinomas With Goblet Cells, "Mucoepidermoid," "Adenosquamous," "Squamous," and "Adenocarcinoma": WHO Eye5 Update | Paul J Bryar MD | 38 |
| 3:31 PM | Indeterminate Melanocytic Conjunctival Lesions: A Myth and Reality | Hans E Grossniklaus MD | 40 |
| 3:41 PM | Conjunctival Melanocytic Intraepithelial Lesions: WHO Eye5 Update | Tatyana Milman MD | 41 |
| 3:51 PM | PRAME Expression of Conjunctival Melanocytic Lesions: Is It a Magic Bullet? | Maria Miguelina de la Garza MD | 43 |
| 4:01 PM | Conjunctival Melanoma Mutations and Significance in Prognosis | Mary E Aronow MD | 44 |
| 4:11 PM | Uveal Metastasis: Current Approach | Arpita Suketu Maniar MBBS | 45 |
| 4:21 PM | Gene Sequencing for Orbital Sarcomas: Is It Necessary? | Mukul K Divatia MBBS | 46 |
| 4:31 PM | Neurogenic Orbital Tumors: Advances in Diagnoses | Fausto J Rodriguez MD | 47 |
| 4:41 PM | Neurogenic Orbital Tumors: Advances in Treatments | Hakan Demirci MD | 48 |
| 4:51 PM | Can Radiation Be Delivered in Less Than 4 Days? | Miguel A Materin MD | 49 |
| 5:01 PM | Closing Remarks | Claudia Maria Prospero Ponce MD Miguel A Materin MD | |
| | | | |

Science Behind Liquid Biopsy: Molecular Background

Debbie Rigney Walley MD

- I. Circulating Cell-Free DNA (ccfDNA) Biology
 - A. Cell-free DNA (cfDNA) is genetic material within the body but outside of viable cells.
 - B. ccfDNA is cfDNA that is in the blood.
 - C. Half life of cfDNA is approximately 16 minutes to 2 hours.
 - D. cfDNA is thought to arise from necrotic or apoptotic cells.
 - E. cfDNA fragment length (~300-450 bp) is shorter than the fragment length of DNA extracted from tissue or whole blood.
 - F. Plasma levels of ccfDNA range from 10 to 100 ng/ mL.
- II. Circulating Tumor DNA (ctDNA)
 - A. ctDNA fragment length is ~150 base pairs.
 - B. ctDNA makes up 0.1%-10% of ccfDNA.
 - C. ctDNA levels vary depending on tumor burden, stage, and treatment status.
- III. Liquid Biopsy Testing
 - A. Plasma is the preferred specimen type.
 - B. cfDNA is isolated and quantified; purity is assessed.
 - C. Sequencing methods
 - 1. Polymerase chain reaction (PCR) based: digital droplet PCR, beads, emulsion, amplification, magnetics (BEAM), PARE, single base pair extension
 - a. Focused, tumor specific panel
 - b. Detects known gene rearrangements or gene mutations in "hot spot" regions
 - c. More sensitive than sequencing-based methods
 - d. Turnaround time: 1-3 days
 - 2. Sequencing based: next-generation sequencing (NGS), whole exome sequencing (WES), wholegenome sequencing (WGS)
 - a. Large, tumor agnostic panels
 - b. Can detect copy number variants, translocations, point mutations, and chromosomal abnormalities depending on assay design
 - c. Requires bioinformatics support
 - d. More "discoverability"
 - e. Turnaround time: 1-2 weeks

- D. Concordance of liquid biopsy with tissue
 - 1. Concordance varies with tumor type.
 - 2. In most cases tissue biopsy is more sensitive, but there are reports where liquid biopsy detects variants not identified on tissue.
- IV. Clinical Use
 - A. Tissue biopsy is the gold standard but may not be an option.
 - B. Liquid biopsy is complementary to tissue biopsymonitor cancer progression.
 - C. FDA-approved commercial liquid biopsy testing for solid tumors
 - Companion diagnostic: Identifies genetic variants with targeted therapy implications
 - 2. Tumor profiling: Identifies cancer-related genetic variants
 - D. Sensitivity and negative predictive values vary depending on tumor type and genetic variant.
- V. Liquid Biopsy of Ocular Tumors

Studies are being done but there are no concrete guide-lines.

VI. Liquid Biopsy on Ocular Fluids

Research is under way.

Selected Readings

- 1. Decker B, Sholl LM. Cell-free DNA testing. In: Tafe LJ, Arcila ME, eds. *Genomic Medicine*. Springer; 2020:41-54.
- FDA. Premarket Approval (PMA) for FoundationOne Liquid CDx (F1LCDx). Updated 8/21/2023. www.accessdata.fda.gov/scripts/ cdrh/cfdocs/cfpma/pma.cfm?id=P190032S004.
- 3. Im DH, Peng C-C, Xu L, Kim ME, et al. Potential of aqueous humor as a liquid biopsy for uveal melanoma. *Int J Mol Sci.* 2022; 23(11):6226.
- 4. Jin E, Burnier JV. Liquid biopsy in uveal melanoma: are we there yet? *Ocul Oncol Pathol*. 2021; 7(1):1-16.
- Lone SN, Nisar S, Masoodi T, et al. Liquid biopsy: a step closer to transform diagnosis, prognosis and future of cancer treatments. *Mol Cancer*. 2002; 21:79.
- 6. Martel A, Baillif S, Nahon-Esteve S, et al. Liquid biopsy for solid ophthalmic malignancies: an updated review and perspectives. *Cancers* 2020; 12(11):3284.
- Mehrotra M, Singh RR, Loghavi S, et al. Detection of somatic mutations in cell-free DNA in plasma and correlation with overall survival in patients with solid tumors. *Oncotarget* 2018; 9:10259-10271.

Aqueous Humor and Vitreous Needle Biopsy Technique and Care

Tara A McCannel MD

- I. Anterior Segment: Iris Biopsy Technique
 - A. Under air for iris melanoma prognostication
 - B. Use of 27-gauge instrumentation
- II. Posterior Segment
 - A. Transscleral approach, 30-gauge needle
 - B. Vitreous needle (always in conjunction with pars plana vitrectomy): long 27-gauge under air; mainly for prognostication
 - C. Vitreous cutter: under air, directly into tumor through retina

Retinoblastoma Liquid Biopsies: Where Are We Now?

Jesse Berry MD

- I. Why is a liquid biopsy needed for retinoblastoma?
- II. What do we know about DNA?
 - A. Chromosomal alterations
 - B. Mutational analysis for pathogenic variants
- III. What do we know about epigenetic alterations? Methylation profiles
- IV. Are there other biomarkers? Extracellular vesicles and others
- V. What are the various roles of the different analytes?
 - A. Blood
 - B. Aqueous humor
 - C. CSF
- VI. This is cool, but does any of it matter?

What current clinical tests are using liquid biopsy for retinoblastoma?

Uveal Melanoma Liquid Biopsies: Are We Going Anywhere?

Amy C Schefler MD

4

- I. Background
- II. History of Solid Tumor Biopsies for Uveal Melanoma (UM)
 - A. Advantages of solid tumor biopsy approach (FNAB)
 - 1. Highly accurate and targeted, with high sensitivity and specificity and low heterogeneity when performed correctly
 - 2. Ability to perform multiple tests on a single specimen
 - 3. Ability to confirm tissue source with cytology and next-generation sequencing (NGS)
 - B. Shortcomings of solid tumor biopsy approach
 - 1. Invasive
 - 2. Very rare complications
 - a. Vitreous hemorrhage
 - b. Retinal detachment
 - c. Endophthalmitis
 - 3. It is worth noting that many potential complications (iatrogenic extraocular tumor extension, limited ability to extract quality specimen, retinal detachment) have been generally overexaggerated in the historical literature.
- III. Goals of Liquid Biopsy as a Screening Tool
 - A. To distinguish patients at low risk from metastatic disease from patients at high risk with high sensitivity and specificity
 - B. To perform testing serially over time to use as a biomarker to indicate when patients have developed preradiographic metastases
 - C. To enrich clinical trials with high-risk patients
 - D. To monitor as a response to treatment for metastatic disease
- IV. Potential Liquid Biopsy Sources
 - A. Aqueous
 - Background: Interest has been generated by previous work in retinoblastoma; however, UM is much less necrotic than retinoblastoma and less likely to generate circulating tumor DNA (ctDNA) in the anterior chamber consistently

- 2. Advantages
 - a. Easily accessible and noninvasive, potentially even in clinic
 - b. Repeatable
- 3. Disadvantages
- 4. Previous published literature: pilot studies examining differentially expressed proteins in aqueous, cytokine expression in aqueous
- B. Blood
 - 1. Background: Types
 - a. Circulating tumor cells (CTCs): Cells released from the primary tumor believed to contribute to metastatic disease by seeding distant sites
 - b. ctDNA: small fragments of tumor DNA released by tumor cells that enter the circulation
 - c. Cell-free microRNA (miRNA): small noncoding RNAs, about 22 nucleotides, modify gene expression
 - d. Tumor-derived extracellular vesicles (EVs) including exosomes: tiny particles with a lipid bilayer membrane, act as messengers between cells; thought to play a key role in metastatic tumor dissemination and progression
 - 2. Advantages
 - a. Easily accessible and noninvasive, potentially even in clinic
 - b. Repeatable
 - c. No complications from extraction technique expected
 - 3. Disadvantages, CTCs
 - a. CTCs are rare in peripheral blood, and concentration techniques are necessary: reverse transcription polymerase chain reaction (RT-PCR), size filtration, immunodetection
 - b. Prognostic value unclear: insufficient accuracy and reproducibility
 - c. Previous published literature: many studies from early 1990s to the present; very heterogeneous; varying methodologies make it very difficult to compare studies

- 4. Disadvantages, ctDNA
 - a. Presence of large amount of normal nontumor derived cell-free DNA makes detection of ctDNA difficult.
 - b. Heterogeneous: ctDNA with initiating mutations (eg, GNAQ, GNA11) can also be present in patients with nevi.
- 5. Disadvantages, miRNA: Must be detected by RT-PCR, microarray analysis, or deep sequencing
- 6. Disadvantages, EVs
 - a. Not enough in-depth studies in UM
 - b. Highly variable in reproducibility
- C. Vitreous
 - 1. Background
 - 2. Advantages
 - a. Large volume of fluid to draw from
 - b. Repeatable
 - 3. Disadvantages
 - a. Requires invasive surgery
 - b. Technically just as difficult/complex as a tumor biopsy

- 4. Previous published literature: Few small pilot studies examining differentially expressed proteins
- D. Others: urine, CSF, ascites, saliva, tears
- V. Conclusions

Selected Readings

- 1. Abdouh M, Gao ZH, Arena V, et al. Oncosuppressor-mutated cells as a liquid biopsy test for cancer-screening. *Sci Rep.* 2019; 9(1):2384.
- Chen-Ching P, Sirivolu S, Pike S, et al. Diagnostic aqueous predicts metastatic potential in uveal melanoma. *Int J Mol Sci.* 2023; 24(7):6825.
- 3. Jin E, Burmier JV. Liquid biopsy in uveal melanoma. Ocul Oncol Pathol. 2021; 7(1):1-16.
- 4. Stark MS, Gray ES, Isaacs T, et al. A panel of circulating micro-RNAs detects uveal melanoma with high precision. *Transl Vis Sci Technol.* 2019; 8(6):12.
- 5. Velez G, Nguyen HV, Chemudupati T, et al. Liquid biopsy proteomics of uveal melanoma reveals biomarkers associated with metastatic risk. *Mol Cancer*. 2021; 20:39.
- Velez G, Tang PH, Cabral T, et al. Personalized proteomics for precision health: identifying biomarkers of vitreoretinal disease. *Transl Vis Sci Technol.* 2018; 7(5):12.

Liquid Biopsy Is Positive: Yes, It Is Vitreoretinal Lymphoma

Rajesh C Rao MD

NOTES

Liquid Biopsy Is Positive: No, It's *Not* Vitreoretinal Lymphoma

John Gonzales MD

I. Introduction

Clinicians base their suspicion for vitreoretinal lymphoma (VRL) on clinical signs and imaging studies. However, definitive diagnosis has relied on identifying lymphomatous cells from a liquid biopsy. Alternatively, additional assays may be diagnostic, complementary, or in some instances, highly suggestive of a lymphoproliferative process. However, as with any test, clinical correlation is required and a positive test in and of itself does not necessarily diagnose VRL.

- II. Tests Used to Diagnose Lymphoma/Pitfalls
 - A. Cytopathology^{1,2}
 - 1. Errors in interpretation
 - Cytopathology combined with immunohistochemistry (immunohistochemical immunophenotyping)³
 - B. Flow cytometry (for cell counting/sorting and immunophenotyping),^{4,5} B or T cells, light chain restriction
 - C. Directed polymerase chain reaction (PCR) for IgH or TCR gene rearrangement⁶⁻⁸
 - D. Directed PCR for *MYD88* L265P, interleukin (IL) $10:IL6 > 1^{9,10}$
- **III.** Teaching Points
 - A Clinical correlation is always required.
 - B. Rule out infection and noninfectious/autoimmune/ autoinflammatory uveitis.
 - C. Combining tests to identify lymphoproliferative process may be necessary.
 - D. Some tests used alone may be insufficient to begin treatment.

Selected Readings

- Garg S, Rohilla M, Srinivasan R, et al. Fine-needle aspiration diagnosis of lymphoma based on cytomorphology alone: how accurate is it? A cyto-histopathology correlative study. *J Cytol.* 2021; 38(3):164-170.
- Makarenko VV, DeLelys ME, Hasserjian RP, Ly A. Lymph node FNA cytology: diagnostic performance and clinical implications of proposed diagnostic categories. *Cancer Cytopathol.* 2022; 130(2):144-153.
- 3. Jiang QP, Liu SY, Yang YX, et al. CD20-positive NK/T-cell lymphoma with indolent clinical course: report of case and review of literature. *Diagn Pathol.* 2012; 7:133.
- Kussick SJ, Kalnoski M, Braziel RM, Wood BL. Prominent clonal B-cell populations identified by flow cytometry in histologically reactive lymphoid proliferations. *Am J Clin Pathol*. 2004; 121(4):464-472.
- Scott GD, Lau HD, Kurzer JH, Kong CS, Gratzinger DA. Flow immunophenotyping of benign lymph nodes sampled by FNA: representative with diagnostic pitfalls. *Cancer Cytopathol.* 2018; 126(9):797-808.
- Elenitoba-Johnson KS, Bohling SD, Mitchell RS, Brown MS, Robetorye RS. PCR analysis of the immunoglobulin heavy chain gene in polyclonal processes can yield pseudoclonal bands as an artifact of low B cell number. J Mol Diagn. 2000; 2(2):92-96.
- Klaren VN, Peek R. Evidence for a compartmentalized B cell response as characterized by IgG epitope specificity in human ocular toxoplasmosis. J Immunol. 2001; 167(11):6263-6269.
- 8. Peek R, Verjans GM, Meek B. Herpes simplex virus infection of the human eye induces a compartmentalized virus-specific B cell response. *J Infect Dis.* 2002; 186(11):1539-1546.
- Akpek EK, Maca SM, Christen WG, Foster CS. Elevated vitreous interleukin-10 level is not diagnostic of intraocular-central nervous system lymphoma. *Ophthalmology* 1999; 106(12):2291-2295.
- 10. Velez G, Buggage R. Interleukin-10 and intraocular-central nervous system lymphoma. *Ophthalmology* 2001; 108(3):427-428.

PRAME and Other Markers

J William Harbour MD

8

- I. Introduction
 - A. Uveal melanoma can be divided into low-risk and high-risk groups based on the presence of RNA and DNA-based biomarkers within the tumor.
 - B. Tumor biomarkers are now used in routine clinical care of patients with uveal melanoma for diagnostic confirmation, prognostication, personalized surveillance, and clinical trial enrollment.
- II. Gene Expression Profile and PRAME
 - A. Using validated 15-gene RNA-based gene expression profiling (GEP), uveal melanomas can be divided into 2 main subgroups associated with metastatic risk: class 1 (low risk) and class 2 (high risk).
 - B. Uveal melanomas can be further subdivided by RNA expression of the cancer-testis antigen PRAME (negative or positive) into four prognostically relevant subgroups: class 1/PRAME-, class 1/PRAME+, class 2/PRAME-, and class 2/ PRAME+.
 - C. PRAME is normally expressed only in the testis during meiotic crossing over, and its aberrant expression in uveal melanoma leads to DNA damage and chromosomal instability that may drive further tumor evolution.
 - D. Specific drugs have now been developed and are in clinical trials for targeting uveal melanomas and other cancer types that express PRAME; thus, not only is detecting PRAME in uveal melanomas prognostically important but it may also determine treatment choice.
- III. Driver Mutations

There are 7 canonical driver mutations in uveal melanoma that represent clinically useful biomarkers:

A. Initiating mutations: GNAQ, GNA11, CYSLTR2, and PLCB4.

These are not prognostically significant, but since 1 of these 4 genes is mutated in over 95% of uveal melanomas and nevi, and since these mutations are uncommon in other cancer types, their presence can serve as a confirmation that a uveal tumor is indeed of melanocytic origin. B. Prognostic mutations: BAP1, SF3B1, and EIF1AX

Mutations in BAP1, SF3B1, and EIF1AX occur in a nearly mutually exclusive fashion and are associated with high, intermediate, and low metastatic risk, respectively. These mutations cannot replace the accuracy of the GEP/PRAME classification, as they are not always present and cannot always be detected. However, they may guide the choice of treatment, as an increasing number of clinical trials require that 1 of these mutations be present.

Selected Readings

- 1. Cai L, Paez-Escamilla M, Walter SD, et al. Gene expression profiling and PRAME status versus tumor-node-metastasis staging for prognostication in uveal melanoma. *Am J Ophthalmol.* 2018; 195:154-160.
- 2. Field MG, Durante MA, Decatur CL, et al. Epigenetic reprogramming and aberrant expression of PRAME are associated with increased metastatic risk in class 1 and class 2 uveal melanomas. *Oncotarget* 2016; 7(37):59209-59219.
- Field MG, Decatur CL, Kurtenbach S, et al. PRAME as an independent biomarker for metastasis in uveal melanoma. *Clin Cancer Res.* 2016; 22(5):1234-1242.
- Harbour JW, Onken MD, Roberson ED, et al. Frequent mutation of BAP1 in metastasizing uveal melanomas. *Science* 2010; 330(6009):1410-1413.
- Harbour JW, Roberson ED, Anbunathan H, Onken MD, Worley LA, Bowcock AM. Recurrent mutations at codon 625 of the splicing factor SF3B1 in uveal melanoma. *Nat Genetics*. 2013; 45(2):133-135.
- 6. Decatur CL, Ong E, Garg N, et al. Driver mutations in uveal melanoma: associations with gene expression profile and patient outcomes. *JAMA Ophthalmol.* 2016; 134(7):728-733.
- Martin M, Masshofer L, Temming P, et al. Exome sequencing identifies recurrent somatic mutations in EIF1AX and SF3B1 in uveal melanoma with disomy 3. Nat Genetics. 2013; 45:933-936.
- Schefler AC, Koca E, Bernicker EH, Correa ZM. Relationship between clinical features, GEP class, and PRAME expression in uveal melanoma. *Graefes Arch Clin Exp Ophthalmol.* 2019; 257(7):1541-1545.

9

Who Should Be Tested For HLA-A*02:01?

Marlana Orloff MD

NOTES

AU-011: What Have We Learned?

Brian P Marr MD

NOTES

11

Unresectable/Metastatic Uveal Melanoma: Treatments on the Horizon

Marlana Orloff MD

- I. Summary of Currently Approved and Standard of Care Treatment Approaches
 - A. Tebentafusp
 - B. Immune checkpoint inhibitors
 - C. Liver-directed therapies
- II. Clinical Trials
 - A. Immunotherapies
 - 1. Other T-cell receptor targets (ie, PRAME)
 - 2. Adoptive T-cell therapy
 - B. Targeted therapy
 - 1. Protein kinase C + MEK
 - 2. Other targets (ie, focal adhesion kinase, vascular endothelial growth factor, histone deacetylase, receptor tyrosine kinase, poly ADP-ribose polymerase, phosphatidylinositol 3-kinase, Brahma)
 - C. Liver-directed therapy
 - 1. Percutaneous hepatic perfusion (PHP)
 - D. Combination approaches
 - 1. SD-101 + immune checkpoint inhibitors
 - 2. RP2/3 + immune checkpoint inhibitors
 - 3. PHP + immune checkpoint inhibitors
 - 4. Radiation + ...
 - E. Adjuvant/neoadjuvant strategies

Prospective Trial for Radiation Retinopathy DRCR Retina Network

Arun D Singh MD

A randomized clinical trial evaluating intravitreal faricimab (6.0 mg) injections or fluocinolone acetonide (0.19 mg) intravitreal implants vs. observation for prevention of visual acuity loss due to radiation retinopathy (Protocol AL). Sponsor: Jaeb Center for Health Research (JCHR) Version 4.0.

Table 1. Protocol Summary

| ltem | Description |
|-----------------------|---|
| Title | An RCT evaluating intravitreal faricimab (6.0 mg) injections or FAc, 0.19 mg) intravitreal implants vs. observa- tion for prevention of VA loss due to radiation retinopathy |
| Précis | This RCT will evaluate the effect of intravitreal faricimab or FAc intravitreal implant compared with observation on long-term VA following treatment of choroidal melanoma with iodine (¹²⁵ I) plaque brachytherapy. |
| Investigational drugs | Faricimab (6.0 mg) intravitreal injection (Vabysmo, Genentech Inc.) |
| | FAc (0.19 mg) intravitreal implant (Iluvien, Alimera Sciences Inc.) |
| Objectives | Primary |
| | • To compare long-term VA outcomes in eyes that receive repeated treatment with faricimab or FAc intravitreal implants with those observed initially and treated only if ME develops |
| | Secondary |
| | • To determine whether repeated treatment with faricimab or FAc intravitreal implants vs. observation can pre- vent or alter the course of ME from radiation retinopathy |
| | • To evaluate the natural history of radiation retinopathy with multimodal imaging including widefield color photographs, widefield fluorescein angiography, and OCT angiography |
| Study design | Randomized, controlled, multicenter clinical trial |
| Number of sites | Approximately 30 |
| Endpoints | Primary efficacy outcomes |
| | Change in VA from baseline at 3 years |
| | • Loss of 15 or more letters of VA from baseline at 3 years |
| | Key secondary outcome |
| | • Development of ME on OCT, assessed beginning at 6 months following randomization |
| | Additional secondary outcomes |
| | Development of neovascularization |
| | Development of radiation optic neuropathy |
| | Development of radiation retinopathy |
| | Development of retinal ischemia |
| | Change in VA from baseline area under the curve |
| | • Loss of 15 or more letters of VA over 3 years (time-to-event) |

(table continues on next page)

Table 1. Protocol Summary (continued)

| Item | Description | | | | |
|----------------------------|---|--|--|--|--|
| Population | Key inclusion criteria | | | | |
| | • Primary uveal melanoma (excluding iris melanoma) receiving primary treatment with plaque brachytherapy | | | | |
| | Absence of unrelated cause of visual loss | | | | |
| | • Baseline VA \ge 34 letters (20/200 Snellen equivalent or better) | | | | |
| | • Posterior tumor margin >0 mm from the center of the macula (ie, tumor is <i>not</i> under the geometric center of the fovea) | | | | |
| | Posterior tumor margin >0 mm from the closest disc margin (ie, tumor is not touching the edge of the optic disc) | | | | |
| | • Calculated total dose to center of the macula \geq 30 Gy | | | | |
| | Key exclusion criteria | | | | |
| | Opaque media | | | | |
| | Inability to undergo fluorescein angiography | | | | |
| | • Less than 18 years of age | | | | |
| | Prior vitrectomy | | | | |
| | • IOP ≥ 25 mmHg or history of steroid-induced IOP elevation that required treatment at baseline | | | | |
| | • IOP ≥25 mmHg at randomization or increase in IOP ≥8 mmHg from baseline to randomization (following steroid challenge) | | | | |
| Sample size | 600 | | | | |
| Phase | Phase 3 trial | | | | |
| Treatment groups | Random assignment (1:1:1) to intravitreal faricimab (every 3 months), FAc intravitreal implants (randomization and 24 months), or observation | | | | |
| Participant duration | 3 years of follow-up for each randomized participant | | | | |
| Study duration (planned) | Approximately 5.5 years from first enrollment until last participant visit | | | | |
| Protocol overview/synopsis | 1. Informed consent will be obtained. | | | | |
| | 2. Study eligibility will be assessed, and baseline procedures will be completed. | | | | |
| | 3. Eligible participants will proceed to standard of care treatment of the tumor (¹²⁵ I plaque placement). At this time, participants will undergo a steroid challenge consisting of a subtenon injection of steroid plus topical steroid treatment. | | | | |
| | 4. Participants will return to clinic for a randomization visit 2-4 weeks following plaque removal. At this visit IOP will be measured, and if eligible, participants will be randomly assigned 1:1:1 to faricimab, FAc intravit-real implants, or observation. If randomized to faricimab or FAc implant, the participant will receive their first study treatment. If randomized to the FAc implant, participants will have a 4-week postimplant IOP check. | | | | |
| | 5. Participants will return for follow-up visits every 3 months for 3 years. Preventive treatment will be given according to their randomized treatment group. | | | | |
| | 6. Beginning at the 6-month visit, eyes in all groups will be assessed for development of ME. If criteria for development of ME are met, the eye will initiate treatment, either with faricimab or FAc, according to their treatment group. | | | | |

Abbreviations: RCT, randomized clinical trial; FAc, fluocinolone acetonide; VA, visual acuity; ME, macular edema.

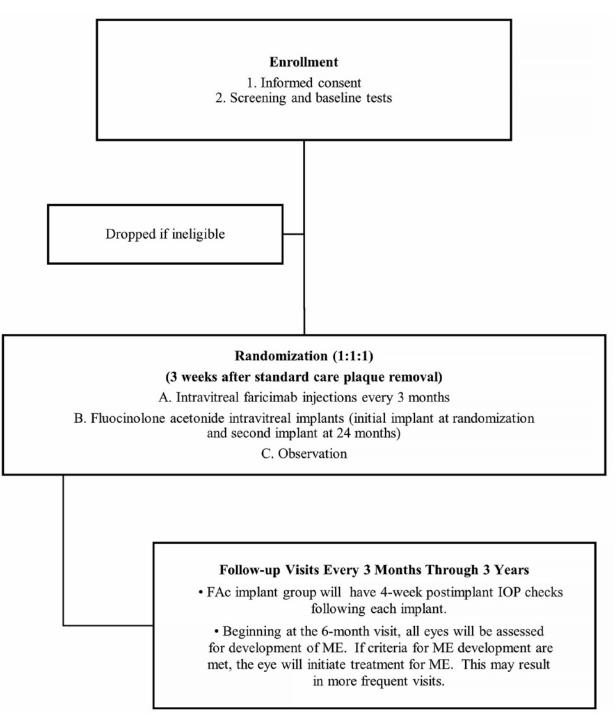

Figure 1. Schematic of study design.

| Visit | Baseline ^a | Plaque Placement (Standard of Care) | Randomization Visit | 6-, 12-, 18-, 24-, 30-, 36-Month Visits | Other Study Visits (3-, 9-, 15-, 21-, 27-, 33-Month) | 4-Week Postimplant IOP Check (FAc Implant Group Only) |
|---|--|--|--|---|---|---|
| Visit Window | Within 4 weeks prior to plaque placement | Within 4 weeks of baseline procedures | 3 weeks (±1 week) after plaque removal | ±12 weeks at annual visits; ±2 weeks at 6 months in between | ±2 weeks | 4 weeks ± 1 week post-FAc implant (following randomization and 24-month visit) |
| Randomization | | | Х | | | |
| ETDRS BCVA ^b | Х | | Х | Х | Х | |
| OCT | Х | | Х | Х | Х | |
| Eye exam ^c | Х | | | Х | Х | |
| IOP measurement | Х | | Х | Х | Х | Х |
| Fundus photography ^d | Х | | | Х | | |
| Fluorescein angiography ^d | Х | | | Х | | |
| OCT angiography ^e | Х | | | Х | | |
| Study treatment ^f | | | Х | Х | Х | |
| Plaque placement | | Х | | | | |

Table 2. Schedule of Study Visits and Procedures

^aBaseline procedures do not need to be completed on the same day provided they are completed prior to randomization and within 4 weeks prior to plaque placement.

^bVisual acuity testing includes protocol refraction at each visit followed by electronic-ETDRS testing using the Electronic Visual Acuity Tester that has been validated against 4-meter chart ETDRS testing.

cIncludes slit-lamp exam (including assessment of lens) and dilated ophthalmoscopy

 $^{\rm d}$ Using the widest approach available (eg, ultrawide-field imaging device)

^eOnly at sites with OCT angiography machine

^fStudy treatment will be according to treatment group: faricimab group will receive intravitreal injection every 3 months; FAc intravitreal implant group will receive an implant at randomization and 24 months; observation group will not be treated unless criteria for ME development are met. Study treatment will not be given at the final study visit (36-month visit).

Abbreviations: FAc, fluocinolone acetonide; ME, macular edema.

Artificial Intelligence in Uveal Melanoma

Andrew W Stacey MD

Introduction

16

Uveal melanoma (UM), the most common primary intraocular malignancy, often presents as a malignant transformation of a previously benign nevus. Patients usually present with vision symptoms, though the cancer can also be detected with routine dilated eye exam or ocular fundus photography.¹

Though biopsy can be used in some situations, diagnosis is usually made based on clinical exam findings and clinic-based imaging modalities. The visual appearance and clinical presentation of a lesion is clinically and diagnostically relevant. Qualities within a uveal lesion increasing the risk of UM include increased thickness of the lesion, vision changes, lipofuscin formation within the tumor, and presence of subretinal fluid.

Among lesions diagnosed as UM, there are clinical findings that increase the risk that the patient will develop metastatic disease. Importantly, the thickness of the lesion has been shown to be a reliable predictor of metastatic disease, with each 1-mm increase in thickness portending a ~5% increased risk of metastases.² Additionally, genetic mutations within the tumor are also predictive of future metastasis. Specifically, presence of monosomy 3 and gain of chromosome 8 are both associated with increased risk of metastasis. A 15-gene expression profile from UM cells has shown to be very predictive of future metastases.³ Although these findings are well established and easily identified by ocular oncologists, their utilization in machine learning algorithms has not been previously documented.

There are currently 2 methods for prognostication: (1) clinical staging based on size and location and (2) molecular analysis. Clinical staging can be summarized by the American Joint Commission on Cancer (AJCC) TNM (tumor, node, metastasis) staging system, information that is readily available during a routine ophthalmic examination. Molecular prognostication can be tested by various methods but requires tumor tissue, usually obtained from a fine needle aspiration. It is evident that both clinical staging and molecular prognostic studies are required to obtain the most accurate prognostic information available.⁴ While AJCC staging is noninvasive, molecular prognostic information requires anesthesia, surgery, and needle aspiration, which carries some ocular risks.

Background Observations

Clinical findings in UM are the foundation for diagnosis and play an important role in disease prognosis. Yet clinical images of UM have not previously been used in artificial intelligence models for diagnosis or prognostic prediction. To date, machine learning algorithms have utilized clinical data, histopathologic information, and molecular data from biopsy to build predictive models.⁵ Fundus photography and clinical imaging are routinely obtained in all patients with UM and have not been used to predict disease prognosis and mortality. If clinical images can provide prognostic information similar to what is provided by molecular prognostic testing, this would allow patients to eliminate the risk associated with surgery and biopsy.

Methods

UM is a rare disease with an incidence of approximately 5 per million. Artificial intelligence algorithms, and specifically machine learning algorithms, require many records to mature correctly. Obtaining data sufficient to perform appropriate automated algorithms on clinical images of UM requires thousands of images from thousands of patients, and a multicentered approach is necessary. Thus, an international, multicentered database was created, housed at the University of Washington. The data that are collected contain no patient identifiers and have been deemed by the University of Washington Internal Review Board to be "non-human data." Datapoints submitted include fundus photos, OCT images, ultrasound images, and fundus autofluorescence images. In addition, a small number of nonidentifiable clinical variables are also updated, including age at diagnosis, follow-up time or time to metastases, and gene expression profile result, if available.

The initial goal is to upload only images of lesions diagnosed as UM. Additional diagnoses, including nevi and nonmelanocytic lesions, will be investigated at a later date. The fundus photographs will be used to develop a training set for prognostic prediction. The Computational Ophthalmology Laboratory at the University of Washington will conduct the machine learning and prediction modelling. The images will be used to predict mortality and molecular prognosis.

Results

Currently 12 centers are submitting data from 4 countries. Over 1000 images have been uploaded. The intention is to produce an open-source database of clinical images of eye cancer that can be used by anyone who contributes to the resource. The images will remain open source after the initial models have been developed.

References

- 1. Jager MJ, Shields CL, Cebulla CM, et al. Uveal melanoma. *Nat Rev Dis Primers*. 2020; 6:1-25.
- Shields CL, Furuta M, Thangappan A, et al. Metastasis of uveal melanoma millimeter-by-millimeter in 8033 consecutive eyes. *Arch Ophthalmol.* 2009; 127(8):989-998.
- 3. Onken MD, Worley LA, Ehlers JP, Harbour JW. Gene expression profiling in uveal melanoma reveals two molecular classes and predicts metastatic death. *Cancer Res.* 2004; 64:7205-7209.
- Stacey AW, Dedania VS, Materin M, Demirci H. Improved prognostic precision in uveal melanoma through a combined score of clinical stage and molecular prognostication. Ocul Oncol Pathol. 2022; 8:35-41.
- Chandrabhatla AS, Horgan TM, Cotton CC, Ambati NK, Shildkrot YE. Clinical applications of machine learning in the management of intraocular cancers: a narrative review. *Invest Ophthalmol Vis Sci.* 2003; 64:29.

17

What's New in Retinoblastoma Diagnoses and Treatment in the World?

Swathi Kaliki MD

Summary

Retinoblastoma is the most common intraocular tumor of childhood. The diagnosis of retinoblastoma is mainly based on clinical examination findings. In recent times, OCT emerged as a new diagnostic tool for the detection of small tumors which may sometimes be clinically invisible. Artificial intelligence is another new entrant that can aid in community screening to detect retinoblastoma and also help in its classification, thus indicating the urgency of referral to an ocular oncologist. Liquid biopsy in the form of aqueous cell-free DNA, plasma cell-free DNA, and serum exosomes is slowly gaining importance in the diagnosis and prognosis of retinoblastoma.

The treatment of retinoblastoma has evolved drastically over the years, and so have the globe salvage rates. More and more eyes with retinoblastoma are being saved now, and this is mainly attributed to newer treatment strategies. Intra-arterial chemotherapy, which has been in use for more than 10 years now, has revolutionized retinoblastoma treatment. The treatment of vitreous seeds has shifted from external beam radiotherapy to subtenon chemotherapy to intravitreal chemotherapy currently. In the past, the treatment of aqueous seeds in retinoblastoma was enucleation, while the current, newer treatment modality is intracameral chemotherapy. Intravitreal and intracameral chemotherapy are safe when performed by an experienced ocular oncologist. When intra-arterial chemotherapy is combined with intravitreal chemotherapy for vitreous seeds and intracameral chemotherapy for aqueous seeds, the globe salvage rates have further improved. In this presentation, the audience will learn about newer developments in the diagnoses and treatment of retinoblastoma.

Children's Oncology Group: Current Treatment Trends

Dan S Gombos MD

18

I. Background

The Children's Oncology Group (COG) was established in 2001 and serves as an umbrella for many U.S. clinical trials in pediatric oncology.

II. ARET 0332: Unilateral Retinoblastoma and the Role of Adjuvant Chemotherapy

Concomitant less than 3 mm choroidal and any prelaminar/laminar optic nerve invasion show no recurrence and may warrant no adjuvant chemotherapy. In contrast, concomitant greater than 3 mm peripapillary choroidal invasion and 1.5 mm or greater of postlaminar optic nerve invasion have the poorest outcomes, supporting the need for a more intensive adjuvant chemotherapy regimen for this subgroup.

III. ARET 0331: Systemic Neoadjuvant Chemotherapy for Group B Intraocular Retinoblastoma

In the majority of patients with Group B intraocular retinoblastoma, treatment with systemic vincristine and carboplatin provides excellent opportunity for ocular salvage.

IV. ARET 0231: Systemic and sub-Tenon Chemotherapy for Groups C and D Intraocular Retinoblastoma

Subtenon carboplatin plus systemic carboplatin, vincristine, and etoposide was partially effective in managing Group D intraocular retinoblastoma but had unacceptable ocular toxicities. V. ARET 0321: Intensive Multimodality Therapy for Extraocular Retinoblastoma

Intensive multimodality therapy is highly effective for patients with regional extraocular retinoblastoma and stage IVa metastatic retinoblastoma.

VI. ARET 12P1: A Feasibility Study of Intra-Arterial Chemotherapy (IAC) in Children with Group D Intraocular Retinoblastoma

Within the context of this study IAC did not meet the feasibility goal of 67% success rate.

VII. ARET 2121. A Multi-Institutional Feasibility Study of Intravitreal Melphalan for Group D Retinoblastoma.

This clinical trial will explore the feasibility of incorporating intravitreal melphalan injections during Cycles 3-6 of neoadjuvant systemic chemotherapy. Open for enrollment.

Patients with either unilateral Group D or bilateral (worse eye with Group D) disease and vitreous seeding are eligible for enrollment. Patients will begin therapy with 2 cycles of systemic carboplatin, vincristine, and etoposide (CEV). All patients will be evaluated for eligibility to receive intravitreal melphalan injection concurrently with Cycle 3 and each subsequent cycle of CEV. A total of 6 injections are allowed per eye.

Molecular and Pathology Testing in Retinoblastoma: Why, When, and How to Test?

Patricia Chévez-Barrios MD

Pathology and/or genomic medicine for retinoblastoma is currently desirable in all patients undergoing treatment for retinoblastoma.

Scenario 1

Unilateral retinoblastoma group E with neovascular glaucoma undergoing enucleation

Pathology

Thorough evaluation of the enucleated eye to exclude histopathologic high-risk features for metastasis and recurrence: extraocular extension, postlaminar optic nerve invasion, massive choroidal invasion (>3 mm) and site, scleral invasion

- Genomic tumor typing (1 vs. 2)
- Retrieval of aqueous humor/blood at baseline as liquid biopsy

Genetic testing

- Tumor and blood to exclude heritable retinoblastoma: germline mutation vs. nonheritable retinoblastoma
- Final pathology and genetic classification (American Joint Commission on Cancer) reviewed to evaluate potential for adjuvant chemotherapy

Scenario 2

Unilateral or bilateral retinoblastoma treated conservatively

- Retrieval of aqueous humor/blood at baseline
- Retrieval of aqueous humor during intraocular chemotherapy for tumor seeds/other treatment
- Evaluation of therapy based on results; continue with efforts to salvage eye vs. enucleation

Scenario 3

Blood genetic testing of siblings/relatives of patients with germline heritable retinoblastoma: Ideal and probably widely available soon

Selected Readings

- 1. Liu J, Ottaviani D, Sefta M, et al. A high-risk retinoblastoma subtype with stemness features, dedifferentiated cone states and neuronal/ganglion cell gene expression. *Nat Commun.* 2021; 12(1):5578.
- Skalet AH, Gombos DS, Gallie BL, et al. Screening children at risk for retinoblastoma: consensus report from the American Association of Ophthalmic Oncologists and Pathologists. *Ophthalmology* 2018; 125(3):453-458.
- 3. Xu L, Kim ME, Polski A, et al. Establishing the clinical utility of ctDNA analysis for diagnosis, prognosis, and treatment monitoring of retinoblastoma: the aqueous humor liquid biopsy. *Cancers* (*Basel*). 2021; 13(6):1282.

Retinoblastoma Achievements Across Countries: Cybersight

Matthew W Wilson MD

- I. The Global Problem of Retinoblastoma
 - A. An estimated 9,000 new cases of retinoblastoma are diagnosed each year.
 - B. 80%-90% of the world's children live in low- and middle-income countries with limited capacity to diagnosis and treat.
 - C. Building capacity to treat retinoblastoma is a primary objective of the St. Jude Global Retinoblastoma Program.
- II. Orbis

Founded in 1982, Orbis is a nonprofit organization devoted to blindness prevention and treatment in lowand middle-income countries.

- A. Flying Eye Hospital
 - 1. Dedicated to ophthalmic education
 - 2. Surgical skill transfer between mentor and mentee
- B. Cybersight (launched in 2003)
 - 1. Telemedicine-based platform
 - 2. Fosters mentor-mentee relationships
 - 3. Reaches over 208 countries
 - 4. Facilitates over 27,000 ophthalmology consults

- III. Cybersight and Retinoblastoma
 - A. Approximately 1000 global retinoblastoma consults
 - B. 31 countries
 - C. 59 different mentees
 - D. Longitudinal outcomes
 - 1. Patient history
 - 2. Clinical findings
 - 3. Disease assessment
 - 4. Available diagnostics
 - 5. Treatment plan
 - 6. Patient and ocular outcomes
 - E. Longitudinal improvement in retinoblastomaspecific knowledge
 - F. Longitudinal improvement in retinoblastoma patient care

Retinoblastoma Achievements Across Countries: International Retinoblastoma Consortium

Dan S Gombos MD



Retinoblastoma Overview in Mexico

Therapeutic Approach to Patients With Retinoblastoma in Northern Mexico

David Arturo Ancona Lezama MD



Figure 1. Source: Eye Cancer Institute.

I. Retinoblastoma (RB) in Mexico.

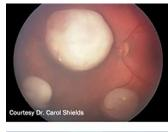

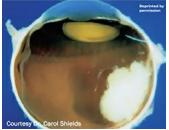

Figure 2. Reprinted by permission from Dr. Carol Shields.

A. Epidemiology (see Figure 3)

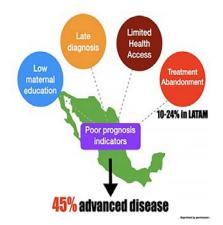

B. Relationship with Human Development Index (see Figures 4 and 5)

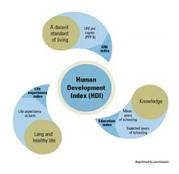

Figure 4. Source: Dr. David Ancona.

10 03 04 05 05 04 03 1990 2000 2010 2020 Year

Disease-free Survival according to HDI

Figure 5. Source: Dr. David Ancona.

C. Classification (see Figure 6)

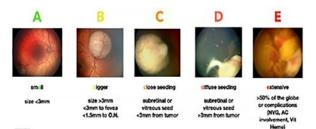

Figure 6. Source: Dr. David Ancona.

Figure 3. Source: Dr. David Ancona.

II. Research

A. Research question: Is intra-arterial chemotherapy (IAC) feasible in RB patients at a third-level private referral center in Northern Mexico?

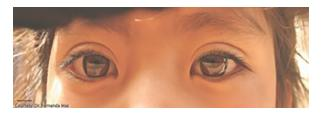

Figure 7. Reprinted by permission from Dr. Fernanda Mas.

- B. Research plan
- III. Published Articles
 - A. Challenge of RB in Mexico

Review Article

Challenge of Retinoblastoma in Mexico in 2020: Perspectives and Solutions

Lucas A. Garza-Garza,¹ Raúl F. Ruiz-Lozano ⁰,¹ Genaro Rebolledo-Méndez,² Ismael Ibarza-Nava,² Hictor J. Moreles-Garza,¹ and David Ancona-Lezama ⁰ ¹/loodge de Manteny, Shot of Madeine and Halth Storess, Oader Oodge Service at Ionator of Ophitabody and Walta Seenes, Hopeld Zaohrano Hellon, Sar Italo Garza Garza, Nave Luk, Massa

nameny, nataza Dammeng (Prosenine Mathicine and Public Hadih, Faculty of Mathicine, Universitad Antinema de Niewe Lein, Manteny, Maxia Cerengendence shreid be indhresed to David Ancona Lezanic, davidanconagmedicon.tecsiud mx Received 23 March 2000; Revised 24 Marg 2020; Accorged 29 June 2020; Published 11 Anguet 2020 Accdemic Editor: En Claude Novana

Figure 8

B. Modern treatment of RB





Figure 10. Reprinted with permission from: Ancona-Lezama D, Dalvin LA, Shields cl. Modern treatment of retinoblastoma: a 2020 review. *Indian J Ophthalmol.* 2020; 68(11):2356-2365.

Table 1. Challenges and Possible Solutions for Improving RB Outcomes in Mexico

| Challenge | Possible Solution | |
|---|--|--|
| Differences in RB incidence, HDI, health resources, and professional availability among federal states | 1. Promoting universal eye health coverage | |
| | 2. Specific direction of health resources to the most vulnerable states | |
| | 3. Twinning and telemedicine | |
| Insufficient data and lack of subgroup analysis of RB outcomes per federal state | 1. Encompassing all public and private institutions from different federal states in existing or new national registries | |
| | 2. Modification of registries to allow for complete demographic data and subsequent subgroup analysis | |
| Insufficient medical knowledge, delayed RB diagnosis, metastatic disease at diagno- sis, and cancer therapy abandonment | 1. Strengthening RB programs in general medicine, academic formation | |
| | 2. Maintenance and stimulation of RB awareness campaigns for the medical and general popula- tions | |
| | 3. Promoting universal eye health coverage | |
| | 4. Vigilance and timewise intervention in cases with risk of therapy abandonment | |
| Maternal-fetal programs and new universal health coverage | 1. An excellent program ("control del niño sano") already exists to cover child health from birth to 5 years of age; it should be maintained and strengthened. | |
| | 2. Previous universal health programs have successfully covered RB; this coverage should be main- tained and strengthened. | |

Adapted with permission from Garza-Garza AA, Ruiz-Lozano RE, Rebolledo-Méndez G, Ibarra-Nava I, Morales-Garza HG, Ancona-Lezama D. Challenge of retinoblastoma in Mexico in 2020: perspectives and solutions. J Ophthalmol. 2020; 2020:1953602.

Abbreviations: RB, retinoblastoma; HDI, Human Development Index.

C. IAC

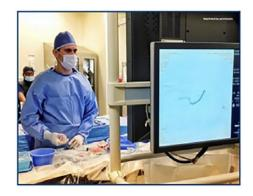

Figure 11. Interventional neurosurgeon Dr. Antonio Figueroa successfully performing an IAC procedure in Hospital Zambrano Hellion. Source: José Antonio Figueroa.

- D. Initial experience in Northern Mexico
- E. Alternative routes for IAC delivery

> Neurosurgery. 2020 Oct 15;87(5):956-963. doi: 10.1093/neuros/nyaa142.

The Use of Alternative Routes for the Delivery of Intra-Arterial Chemotherapy for Retinoblastoma

Ahmad Sweid ¹, Batoul Hammoud ², Pavlos Texakalídis ³, Vivian Xu ¹, Kavya Shivashankar ¹, Michael P Baldassari ¹, Somnath Das ¹, Stavropoula Tjoumakaris ¹, Carol L Shields ⁴, David Ancona-Lezama ⁴ ⁵, Li-Anne S Lim ⁴, Lauren A Dalvin ⁴ ⁶, Dimitri J Maamari ⁷, Pascal Jabbour ¹ Affiliations + expand

PMID: 32396190 DOI: 10.1093/neuros/nyaa142

Figure 12

- F. IAC in infants: Two groups
 - 1. ≤10 kg
 - 2. >10 kg

> AJNR Am J Neuroradiol. 2020 Jul;41(7):1286-1292. doi: 10.3174/ajnr.A6590. Epub 2020 Jun 25.

Intra-Arterial Chemotherapy for Retinoblastoma in Infants ≤10 kg: 74 Treated Eyes with 222 IAC Sessions

A Sweid ¹, B Hammoud ², J H Weinberg ¹, P Tenkalidis ³, V Xu ¹, K Shivashankar ¹, M P Baldassari ¹, S Das ¹, S Ramesh ¹, S Tjournakaris ¹, C L Shields ⁴, D Ancona-Lezama ⁴, ⁵, L-A S Lim ⁴, L A Dalvin ⁴, ⁶, P Jabbour ⁷ Affiliations + expand PMID: 32566963 PMCID: PMC7357663 DOI: 10.3174/ajnr.A6590

PMID: 32300303 PMOD. P

Figure 13

G. Novel RB1 germline mutation

Novel RB1 germline mutation in a healthy man Eugenia M. Ramos Dávia @, Lucas A. Gara-Garca @, Rocio Villafuerte-de la Cruz @,

Cogenia Antonizzationa (C. 1996) A State A Sta

- IV. Research Results
- V. Conclusions
- VI. Future Actions

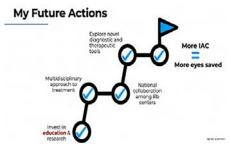

Figure 15. Source: Dr. David Ancona.

VII. Acknowledgments



Figure 16



Figure 17. Source: Dr. David Ancona.

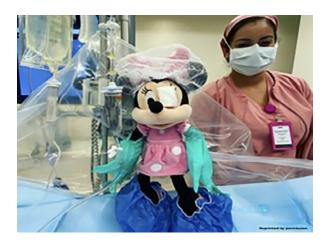

Figure 18. Source: Dr. David Ancona.

- 1. Rivera-Luna R, Shalkow-Klincovstein J, Velasco-Hildago L, et al. Descriptive epidemiology in Mexican children with cancer under an open national public health insurance program. *BMC Cancer*. 2014; 14:790.
- 2. Ramírez-Ortiz MA, Lansingh VC, Eckert KA, et al. Systematic review of the current status of programs and general knowledge of diagnosis and management of retinoblastoma. *Bol Med Hosp Infant Mex.* 2017; 74(1):41-54.
- 3. Scelfo C, Francis JH, Khetan V, et al. An international survey of classification and treatment choices for group D retinoblastoma. *Int J Ophthalmol.* 2017; 10:961-967.
- Alvarado-Castillo B, Campos-Campos LE, Villavicencio-Torres A. Prevalencia de retinoblastoma del 2002 al 2006 en una unidad médica de alta especialidad. *Rev Mex Oftalmol.* 2007; 81:336-339.
- 5. Ramírez-Ortiz MA, Lansingh VC, Eckert KA, et al. Systematic review of the current status of programs and general knowledge of diagnosis and management of retinoblastoma. *Bol Med Hosp Infant Mex.* 2017; 74(1):41-54.

- Munier FL, Mosimann P, Puccinelli F, et al. First-line intra-arterial versus intravenous chemotherapy in unilateral sporadic group D retinoblastoma: evidence of better visual outcomes, ocular survival and shorter time to success with intra-arterial delivery from retrospective review of 20 years of treatment. *Br J Ophthalmol.* 2017; 101(8):1086-1093.
- Chantada GL. Retinoblastoma: lessons and challenges from developing countries. Ellsworth Lecture 2011. Ophthalmic Genet. 2011; 32(4):196-203.
- 8. HDI data from the UN Development Programme online microsite. https://hdr.undp.org/data-center.
- 9. Ancona-Lezama D, Dalvin LA, Shields cl. Modern treatment of retinoblastoma: a 2020 review. *Indian J Ophthalmol*. 2020; 68(11):2356-2365.

Is Intra-arterial Chemotherapy for Everyone? Part 1

Jasmine H Francis MD

- I. Outcomes of Intra-arterial Chemotherapy for Intraocular Retinoblastoma
 - A. Less advanced (International Classification of Retinoblastoma [ICRB] Groups A-C)
 - B. More advanced (ICRB Group D)
 - C. Most advanced (ICRB Group E)
 - D. Vitreous seeds
 - E. Unilateral retinoblastoma
 - F. Bilateral retinoblastoma
- II. When Intra-arterial Chemotherapy Is Not Indicated for Retinoblastoma
 - A. Age and weight
 - B. Systemic conditions
 - C. Disease conditions
- III. Intra-arterial Chemotherapy for Extraocular Retinoblastoma
- IV. Intra-arterial Chemotherapy for Other Ocular Tumors
 - A. Histiocytosis
 - B. Von Hippel-Lindau syndrome
 - C. Orbital tumors
 - D. Other vision-threatening conditions

Is Intra-arterial Chemotherapy for Everyone? Part 2

Carol L Shields MD

- I. Intra-arterial chemotherapy (IAC) for retinoblastoma (Rb) is wonderful.
 - A. Excellent before and after results in experienced hands
 - B. Some children demonstrate excellent visual acuity.
- II. IAC for Rb-Many Concerns
 - A. If germline, bilateral, we prefer intravenous chemotherapy (IVC).
 - 1. If IVC fails and you need IAC for both eyes, use staggered IAC (20-day interval) because you can get normal dose to each eye and don't risk bilateral NLP.
 - 2. Avoid tandem IAC, especially if inexperienced.
 - B. If 0- to 3-month-old baby with Rb, there is 61% chance for germline mutation.
 - 1. Baby is too young for IAC.
 - 2. Avoid IAC and use IVC.

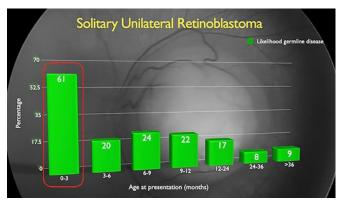

Figure 1

- C. If Rb is invasive into choroid or optic nerve, enucleate and give systemic IVC to prevent metastasis.
- D. Technique matters
 - 1. Document eye and dose with marker to assist interventional neuroradiologists. They do not do eye examination before treating.
 - 2. Many IAC errors lead to NLP vision. Send to an experienced center.
- E. Cost: Honavar editorial in *Indian Journal of Ophthalmology*:
 - 1. IAC in India costs \$1000-\$2000, whereas in the United States it costs \$40,000.
 - 2. IAC costs are direct and indirect.
 - 3. Need to have only centers of excellence perform IAC
 - 4. Need to reduce direct costs
 - 5. Need government support

- 1. Shields CL, Dockery PW, Yaghy A, et al. Intra-arterial chemotherapy for retinoblastoma in 341 consecutive eyes (1292 infusions): comparative analysis of outcomes based on patient age, race, and sex. J AAPOS. 2021; 25(3):150.e1-9.
- Shields CL, Dockery PW, Ruben M, et al. Likelihood of germline mutation with solitary unilateral retinoblastoma based on patient age at presentation: analysis of 482 consecutive patients. J Pediatr Ophthalmol Strabismus. 2021; 58:355-364.
- 3. Honavar SG. Intraarterial chemotherapy for retinoblastoma in low and lower-middle-income countries—can we break the barriers? *Indian J Ophthalmol.* 2023; 71:325-326.

Baseline Comprehension and Verbiage: DEI Background

What's DEI Got to Do With It?

Ambar Faridi MD

- I. Baseline Comprehension and Verbiage
 - A. Diversity, equity, and inclusion (DEI) background, awareness, and terminology
 - B. The importance of DEI in medicine and ophthalmology: DEI is more than just a current-day requirement.
 - C. The application and importance of utilizing inclusive language: Think about the words you use.
- II. DEI in the Clinic and Work Space
 - A. Recruitment and retention practices with a DEI lens
 - B. Practical tips on building and maintaining an inclusive work and patient environment
 - C. An eye on reducing health disparities in ophthalmology, in both patient care and research
- III. DEI Progress, Pitfalls, and Priorities Summary
 - A. Progress we have made
 - B. Pitfalls we have to recognize
 - C. Priorities we have to put into action

Bias: Explicit vs. Implicit (Tests Available)

César A Briceño MD

- I. Introduction
 - A. Background on bias in health care
 - B. Importance of addressing bias in medical practice
 - C. Overview of explicit and implicit bias
- II. Understanding Explicit Bias
 - A. Definition of explicit bias
 - B. Examples of explicit bias in health care
 - C. Impact of explicit bias on patient outcomes
 - D. Recognition and self-reflection to identify explicit bias
- III. Understanding Implicit Bias
 - A. Definition of implicit bias
 - B. Unconscious nature of implicit bias
 - C. Examples of implicit bias in health care
 - D. Impact of implicit bias on patient outcomes
 - E. Role of cognitive biases in shaping implicit bias
- IV. Assessing Bias: Tests Available
 - A. Overview of tests for measuring explicit bias
 - B. Commonly used explicit bias assessment tools
 - 1. Implicit Association Test (IAT)
 - 2. Modern Racism Scale (MRS)
 - 3. Symbolic Racism Scale (SRS)
 - 4. Attitudes Toward Disabled Persons (ATDP) Scale
 - 5. Sexism Attitudes Scale (SAS)
 - 6. Homophobia Scale
 - C. Benefits and limitations of explicit bias tests
 - D. Overview of tests for measuring implicit bias
 - E. Commonly used implicit bias assessment tools
 - 1. Implicit Association Test (IAT)
 - 2. Implicit Relational Assessment Procedure (IRAP)
 - 3. Affect Misattribution Procedure (AMP)
 - 4. Single Category Implicit Association Test (SC-IAT)
 - 5. Go/No-Go Association Task (GNAT)
 - F. Benefits and limitations of implicit bias tests

- V. Addressing Bias in Medical Practice
 - A. Importance of awareness and education
 - B. Strategies for reducing explicit bias
 - 1. Bias training programs
 - 2. Implementing policies and guidelines
 - C. Strategies for reducing implicit bias
 - 1. Implicit bias training
 - 2. Structural and systemic changes
 - D. Promoting diversity and inclusion in health care
- VI. Case Studies and Real-World Examples
 - A. Presenting case studies illustrating the impact of bias
 - B. Discussing real-world examples of bias reduction initiatives
 - C. Highlighting successful interventions and outcomes
- VII. Conclusion
 - A. Recap of key points discussed
 - B. Emphasis on the importance of addressing bias in medical practice
 - C. Call to action for physicians to be proactive in combating bias

- 1. FitzGerald C, Hurst S. Implicit bias in healthcare professionals: a systematic review. *BMC Med Ethics*. 2017; 18(1):19.
- Shah HS, Bohlen J. Implicit bias. 2023 Mar 4. In: StatPearls [Internet]. Treasure Island (FL): StatPearls Publishing; 2023 Jan.
- Pershing S, Stell L, Fisher AC, Goldberg JL. Implicit bias and the association of redaction of identifiers with residency application screening scores. JAMA Ophthalmol. 2021; 139(12):1274-1282.
- Knight OJ, Mike EV, Elam AR. Beyond implicit bias to explicit action. JAMA Ophthalmol. 2021; 139(12):1283-1284.
- Woreta FA, Gordon LK, Knight OJ, Randolph JD, Zebardast N, Pérez-González CE. Enhancing diversity in the ophthalmology workforce. *Ophthalmology* 2022; 129(10):e127-e136.
- Vela MB, Erondu AI, Smith NA, Peek ME, Woodruff JN, Chin MH. Eliminating explicit and implicit biases in health care: evidence and research needs. *Annu Rev Public Health*. 2022; 43:477-501.
- van Ryn M, Hardeman R, Phelan SM, et al. Medical school experiences associated with change in implicit racial bias among 3547 students: a medical student CHANGES study report. J Gen Intern Med. 2015; 30(12):1748-1756.

Oculoplastics-Ocular Surgery and DEI

Nikisha Q Richards MD FACS

I. Patient Inclusivity

30

- A. Avoiding old dictums
- B. Fitzpatrick scale and characteristics of Fitzpatrick scale
- II. Recognizing and Acknowledging Differences in Facial Structure in Those Across the Fitzpatrick Scale
- III. Making the Diagnosis of Common Ocular Adnexal Lesions in those Across the Fitzpatrick Scale
 - A. Basal cell
 - B. Sebaceous cell
 - C. Squamous cell
 - D. Xanthelasma
 - E. American Academy of Ophthalmology/Minority Ophthalmology Mentoring program push
- IV. Pigmentation After Surgery in Those Across the Fitzpatrick Scale

Women in Ocular Oncology and Pathology

Diva Regina Salomao MD

Despite progress made in the past decades, physician gender/ sex inequalities still exist in many specialties in medicine. A recent study found that the percentage of women in ophthalmology, across all levels of training, remains lower than that of the general population. Data from the Association of American Medical Colleges which evaluates yearly the mean percentage of female clinical faculty at U.S. medical schools, meaning percentage of women in academia by specialty, has consistently shown participation below 50% for both ophthalmology and pathology when compared to other clinical departments. Ocular oncology and ocular pathology are niche subspecialties within ophthalmology and pathology. Therefore, it could be assumed that the number of women physicians in these subspecialties has been lower than that of their male colleagues.

This session will evaluate the past and current participation of female physicians in the fields of ophthalmic (ocular) oncology and pathology.

The objectives are as follows:

- Review historical data of participation in national and international ophthalmic oncology and pathology societies
- Review major contributions made by female physicians to advance the field of ocular oncology and pathology
- Evaluate gender/sex gaps and progression over time
- Discuss challenges and opportunities to attract more female physicians to these subspecialties

- 1. Aguwa UT, Srikumaran D, Green LK, et al. Analysis of sex diversity trends among ophthalmology match applicants, residents, and clinical faculty. *JAMA Ophthalmol.* 2021; 139(11):1184-1190.
- Association of American Medical Colleges. Faculty roster: U.S. medical school faculty. AAMC website. https://www.aamc.org/ data-reports/faculty-institutions/report/faculty-roster-us-medicalschool-faculty.
- 3. Acosta DA, Lautenberger DM, Castillo-Page L, Skorton DJ. Achieving gender equity is our responsibility: leadership matters. *Acad Med.* 2020; 95(10):1468-1471.

DEI's Current Application to Ocular Oncology

Basil K Williams Jr MD

32

- I. Introduction
 - A. What is diversity, equity, and inclusion (DEI)?
 - B. What is health equity?
- II. Applications Locally, Nationally, and Internationally
 - A. What is your clinic like?
 - 1. Information for patients
 - 2. Social services
 - 3. Language assistance
 - 4. Staff diversity
 - B. What are national trends?
 - 1. Patient outcomes by race and ethnicity
 - a. Medical oncology
 - b. Uveal melanoma
 - c. Retinoblastoma
 - 2. Geographic access to care for patients
 - 3. Provider diversity by race/ethnicity, gender, and subspecialty training
 - C. Global focus
 - 1. Treatment trends
 - 2. Gender trends
 - 3. Access to education
- III. Opportunities for Improvement
- IV. Conclusions

DEI Wave: Reaching a Balance

Miguel A Materin MD

Examples of Challenging Cases in DEI

1. "I can do whatever I want, they will not fire me" (from a first-year resident)

2. "34-year-old Asian male with BRCA gene and family history of breast cancer"

3. "They fired me because I am . . . "

A Look Back at American Association of Ophthalmic Oncologists and Pathologists Membership Representation: Ten-Year Projection

Claudia Maria Prospero Ponce MD and Patricia Chévez-Barrios MD

I. Introduction

Diversity, equity, and inclusion (DEI) is a powerful combination that allows groups to succeed and provide better outcomes in patient care. DEI is important because uneven access to health care and underrepresentation in ophthalmology/oncology/pathology have been known to negatively impact health quality in ophthalmologic patients. DEI requires an intentional and conscious change in order to improve the future of our profession.

- II. Learning Objectives
 - A. Describe the importance of DEI in the AAOOP
 - B. Define the current status of AAOOP in the area of DEI
 - C. List some of the questions important for DEI achievement
 - D. Describe the current demographics of AAOOP
 - E. List the future plans of AAOOP to address DEI future
- III. What Are Diversity, Equity, and Inclusion?
 - A. Diversity: Different characteristics in a group of members/patients
 - B. Equity: Each patient/member has what they need to succeed
 - C. Inclusion: Different individuals are culturally and socially accepted and welcomed
- IV. Current AAOOP Demographics

Current AAOOP demographics may not reflect our patient population or the general population in the country.

- A. AAOOP member demographics race/ethnicity, gender, orientation, disability (available at the time of presentation)
- B. AAOOP member participation in committees/ board/panelist/moderator
- C. AAOOP areas of improvement in DEI
 - 1. Increase diversity to enhance representation
 - 2. Understand equity vs. equality
 - 3. Identify implicit and explicit bias
 - 4. Promote inclusion

V. The Future of DEI in AAOOP

- A. Before addressing the future of DEI in AAOOP, we first need to identify our current status and compare it to the rest of the country and other specialties.
 - 1. DEI survey distribution and statistical analysis
- B. The final goal is to modify our approach to DEI and to intentionally make it part of our daily lives.
- C. The plan
 - 1. Educate members and learners in DEI
 - 2. Provide statistics on DEI from our current and past members
 - 3. Participate in inclusion of minorities (students and patients)
 - 4. Increase representation in leadership from diverse individuals

- 1. AAOOP DEI Survey.
- 2. United States Census Bureau. Quick Facts: United States. U.S. Census Bureau website. www.census.gov/quickfacts/fact/table /US/PST045222.
- 3. Tallent A. Equity, diversity, and inclusion in cancer care is not one thing. It's everything. *ASCO Connection*. Jan 4, 2022. https:// connection.asco.org/magazine/features/equity-diversity-and -inclusion-cancer-care-not-one-thing-its-everything.
- 4. Jones N, Marks R, Ramirez R, Ríos-Vargas M. 2020 census illuminates racial and ethnic composition of the country. U.S. Census Bureau website. www.census.gov/library/stories/2021/08/improved -race-ethnicity-measures-reveal-united-states-population-much -more-multiracial.html. Aug 12, 2021.
- Aguwa UT, Srikumaran D, Brown N, Woreta F. Improving racial diversity in the ophthalmology workforce: a call to action for leaders in ophthalmology. *Am J Ophthalmol.* 2021; 223:306-307.
- Xierali IM, Nivet MA, Wilson MR. Current and future status of diversity in ophthalmologist workforce. *JAMA Ophthalmol.* 2016; 134(9):1016-1023.

United for Sight: A Vision for Effective Advocacy Ocular Oncology and Pathology Subspecialty Day 2023

Alison H Skalet MD PhD

Action Requested: Donate to strengthen ophthalmology's legislative voice and protect patients and your profession

Please respond to your Academy colleagues and join the community that advocates for ophthalmology: OPHTHPAC, the Surgical Scope Fund, and your State Eye PAC. Ensure you and your patients are heard by our nation's lawmakers by giving to each of these funds.

Where and How to Contribute

During AAO 2023 in San Francisco, please contribute to OPH-THPAC[®] and Surgical Scope Fund at one of our two convention center booths or online. You may also donate via phone to both funds by sending two texts:

- Text MDEYE to 41444 for OPHTHPAC
- Text GIVESSF to same number (41444) for the Surgical Scope Fund

We also encourage you to support our congressional champions by making a personal investment via OPHTHPAC Direct, a unique and award-winning program that lets *you decide* who receives your political support.

Surgical Scope Fund contributions are *completely confidential* and may be made with corporate checks or credit cards. PAC contributions may be subject to reporting requirements.

Why Should You Contribute?

Member support of the Academy's advocacy funds—OPH-THPAC and the Surgical Scope Fund—powers our advocacy efforts at the federal and state levels. When you give to OPH-THPAC, you give ophthalmology a voice on Capitol Hill on critical issues like Medicare payment, optometry's scope expansion efforts in the VA, and prior authorization and step therapy burdens. When you give to the Surgical Scope Fund, you're funding our efforts to fight dangerous optometric surgery initiatives at the state level, whenever and wherever they arise. And finally, when you give to your state Eye PAC, you help elect officials in your state who will support the interests of you and your patients. Giving to *each* of these three funds is essential to helping protect sight and empower lives.

Protecting quality patient eye care and high surgical standards is a "must" for everybody. Our mission of "protecting sight and empowering lives" requires robust funding of both OPHTHPAC and the Surgical Scope Fund. Each of us has a responsibility to ensure that these funds are strong so that ophthalmology continues to thrive and patients receive optimal care.

OPHTHPAC for Federal Advocacy

OPHTHPAC is the Academy's award-winning, non-partisan political action committee representing ophthalmology on Capitol Hill. OPHTHPAC works to build invaluable relationships with our federal lawmakers to garner their support on issues such as:

- Improving the Medicare payment system, so ophthalmologists are fairly compensated for their services, and working to prevent impending payment cuts of 3.36% scheduled to take effect in 2024
- Securing payment equity for postoperative visits, which will increase global surgical payments
- **Stopping** optometry from obtaining surgical laser privileges in the veterans' health-care system
- Increasing patient access to treatment and care by reducing prior authorization and step therapy burdens

Academy member support of OPHTHPAC makes all this possible. Your support provides OPHTHPAC with the resources needed to engage and educate Congress on our issues, helping advance ophthalmology's federal priorities. Your support also ensures that we have a voice in helping shape the policies and regulations governing the care we provide. Academy member support of OPHTHPAC is the driving factor behind our advocacy push, and we ask that you get engaged to help strengthen our efforts and make sure that the ophthalmology specialty has a seat at the table for the critical decisions being made that affect our ability to care for our patients.

At the Academy's annual Mid-Year Forum, the Academy and the American Association of Ophthalmic Oncologists and Pathologists (AAOOP) ensure a strong presence of ocular oncology and pathology specialists to support ophthalmology's priorities. As part of this year's meeting, AAOOP supported participation of fellowship trainees via the Academy's Advocacy Ambassador Program. During Congressional Advocacy Day, they visited Members of Congress and their key health care staff to discuss ophthalmology priorities. The AAOOP remains a crucial partner with the Academy in its ongoing federal and state advocacy initiatives.

Surgical Scope Fund (SSF) for State Advocacy

The Surgical Scope Fund works in partnership with state ophthalmic societies to protect patient safety from dangerous optometric surgery proposals through advocacy. The Fund's mission is to ensure surgery by surgeons, and since its inception, it has helped 43 state/territorial ophthalmology societies reject optometric scope-of-practice expansions into surgery.

Support for the Surgical Scope Fund from ophthalmic interest societies like the American Association of Ophthalmic Oncologists and Pathologists makes our advocacy efforts

| Surgical Scope Fund | OPHTHPAC* | State EyePAC | |
|---|---|---|--|
| To protect patient safety by defeating opto- metric <i>surgical</i> scope-of-practice initiatives that threaten quality surgical care | Working across the political spectrum to advance ophthalmology and protect its mem- bers and patients at the federal level | Support for candidates for state House, Senate, and governor | |
| | Support for candidates for U.S. Congress | | |
| Political grassroots activities, government relations, PR and media campaigns | Campaign contributions, legislative education | Campaign contributions, legislative education | |
| No funds may be used for campaign contribu- tions or PACs. | | | |
| Contributions: Unlimited | Contributions: Personal contributions are | Contribution limits vary based on state | |
| Individual, practice, corporate, and organization | limited to \$5,000. Corporate contributions are confidential. | regulations. | |
| Contributions are 100% confidential. | Personal contributions of \$199 or less and all corporate contributions are confidential. Per- sonal contributions of \$200 and above are public record. | Contributions are on the public record depending upon state statutes. | |

possible. These efforts include research, lobbyists, political organization, polling, advertising, social media, digital communications, and grassroots mobilization. However, the number of states facing aggressive optometric surgery legislation each year has grown exponentially. And with organized optometry's vast wealth of resources, these advocacy initiatives are becoming more intense—and more expensive. That's why ophthalmologists must join together and donate to the Surgical Scope Fund to fight for patient safety.

The Academy's Secretariat for State Affairs thanks the AAOOP for its ongoing commitment to the Surgical Scope Fund. The AAOOP's support for the Surgical Scope Fund is essential to fighting for patient safety and quality eye care!

State Eye PAC

The presence of a strong state Eye PAC providing financial support for campaign contributions and legislative education to elect ophthalmology-friendly candidates to the state legislature is critical, as scope of practice battles and many regulatory issues are all fought on the state level.

Support Your Colleagues Who Are Working on Your Behalf

Two Academy committees made up of your ophthalmology colleagues are working hard on your behalf. The OPHTHPAC Committee continues to identify Congressional Advocates in each state to maintain close relationships with federal legislators to advance ophthalmology and patient causes. The Surgical Scope Fund Committee is raising funds used to protect Surgery by Surgeons during scope battles at the state level.

OPHTHPAC Committee

Sohail J Hasan MD PhD (IL)—Chair Renee Bovelle MD (MD) Ninita Brown MD PhD (GA) Zelia M Correa MD PhD (FL) Thomas A Graul MD (NE) Lindsey D Harris MD (TX) Jeffrey D Henderer MD (PA) John B Holds MD (MO) Julie Lee MD (KY) Gareth M Lema MD PhD (NY) Stephen H Orr MD (OH) Sarwat Salim MD (MA) Frank A Scotti MD (CA) Steven H Swedberg MD (WA) Matthew J Welch MD (AZ)

Ex-Officio Members

Daniel J Briceland MD (AZ) David B Glasser MD (MD) Stephen D McLeod MD (CA) Michael X Repka MD MBA (MD) George A Williams MD (MI)

Surgical Scope Fund Committee

Lee A Snyder MD (MD)—Chair Robert L Bergren MD (PA) K David Epley MD (WA) Nina A Goyal MD (IL) Roman Krivochenitser MD (MI) Saya V Nagori MD (MD) Christopher C Teng MD (CT) Sarah Wellik MD (FL)

Ex-Officio Members

John D Peters MD (NE) George A Williams MD (MI)

Ocular Surface Tumors and Advances

Carol L Karp MD

Conjunctival and corneal intraepithelial neoplasia and squamous cell carcinoma of the conjunctiva are a spectrum of diseases known as ocular surface squamous neoplasia (OSSN). Risk factors include human papilloma virus, ultraviolet light exposure, heavy cigarette smoking, and human immunodeficiency virus.

The main therapy for these lesions has been surgical excision, with "no-touch" technique and adjunctive cryotherapy. The advantages of surgery are that it provides rapid resolution of the tumor, provides tissue for diagnostic confirmation, and is covered by most insurance companies. The problem with surgical therapy is that recurrence rates can be high. Tabin reported up to 33% recurrence rates on surgical excisions, even with clear surgical margins. This rose to up to 56% recurrence with positive margins. Wide excisions may cause stem cell issues. Advances in techniques, including the use of high-resolution OCT (HR-OCT) perioperatively, will be discussed, as will limbal stem cell allograft in selected cases.

Medical therapy has taken on a key role in the treatment of these OSSN lesions. Medical therapy has the theoretical advantage of treating the entire ocular surface and treating "invisible" or microscopic disease. Furthermore, it can avoid stem cell deficiency associated with extensive surgical excisions. Mitomycin C, 5-fluorouracil, and interferon will all be discussed. Novel advances in medical therapies will be discussed.

The last advance to be discussed is HR-OCT. This is a powerful, noninvasive, rapid, and reproducible adjunct to the clinical examination. We will discuss what we have learned with OCT angiography for OSSN. HR-OCT has been most helpful in the diagnosis of various benign and neoplastic ocular surface lesions. Its applications are numerous and can enable clinicians to obtain "optical" biopsies in the clinic setting.

Conjunctival Carcinomas With Goblet Cells, "Mucoepidermoid," "Adenosquamous," "Squamous," and "Adenocarcinoma": WHO Eye5 Update

Paul J Bryar MD

- I. Mucoepidermoid Carcinoma and Adenosquamous Carcinoma of the Conjunctiva
 - A. Nomenclature
 - 1. Starting with WHO 4th edition, "adenosquamous carcinoma" (ASC) was the preferred term for conjunctival mucoepidermoid carcinoma.
 - 2. In WHO 5, the term "adenosquamous carcinoma" should be used only for neoplasms with a biphenotypic differentiation comprised of squamous cell carcinoma (SCC) and adenocarcinoma.
 - 3. The terms "mucoepidermoid carcinoma" and "squamous carcinoma with mucinous differentiation" are not recommended.
 - B. Clinical features
 - 1. Can occur anywhere on the conjunctiva: limbus, fornix, palpebral, and bulbar. Up to 60% are in the fornix or on tarsal conjunctiva, so examination of these areas is important.
 - 2. Usually conjunctival mass of short duration
 - 3. Similar to SCC, may have a varied appearance: nodular, multinodular, leukoplakic, papillomatous, or ulcerative
 - 4. Rare tumor, male predilection. Mean age at presentation is 64; UV exposure is risk factor.
 - C. Histopathology: biphasic SCC and adenocarcinoma, varying ratio of these components in each lesion
 - 1. ASC squamous component: cords or sheets of squamous cells with varying keratinization
 - 2. ASC adenocarcinoma component: tubule-glandular structures or confluent sheets of atypical cells with intracytoplasmic mucin with positive mucicarmine, Alcian blue, and periodic acid Schiff (PAS) with diastase staining
 - 3. Immunohistochemistry
 - a. SCC component: positive p40, CK5/6, and CK17
 - b. Adenocarcinoma component: positive CK7, BerEP4, MUC-1, and CEA

- 4. Pathologic differential diagnosis includes SCC with mucinous differentiation and pseudoglandular hyperplasia. SCC with mucinous differentiation will not have true glandular structures or confluent sheets of mucinous cells; rather, it will have small clusters of cells in a mucinous background. (See Part III, SCC, below.)
- D. Prognosis: Local recurrence is common; rare involvement of globe or orbit. Death from ASC is rare.
- II. Conjunctival Squamous Intraepithelial Neoplasia (CSIN)
 - A. Nomenclature
 - 1. Also known as conjunctival intraepithelial neoplasia (CIN)
 - 2. Subtypes also include pigmented CIN and CIN with mucinous differentiation (CIN-Muc)
 - B. Clinical features
 - 1. Mostly on conjunctiva that is exposed to sun; can show corneal invasion
 - 2. Like conjunctival SCC, CSIN can have gelatinous (most common), papilliform, or leukoplakic appearance.
 - 3. Freely mobile, which helps differentiate from invasive SCC which can be fixed to episclera
 - 4. Etiology: UV light, immunosuppression, and in certain subtypes human papillomavirus (HPV) can be a factor.
 - C. Histopathology
 - 1. Architectural (loss of polarity) and cytological: atypical squamous cells with nuclear pleomorphism/enlargement, high nuclear-to-cytoplasmic (NC) ratio, prominent nucleoli, mitoses, and sometimes foci of dyskeratosis and apoptosis. All changes are within the epithelium.
 - 2. Degrees of dysplasia: mild (less than 1/3 of epithelium in basal layer), moderate (extending to middle third of epithelium), and severe (>2/3 of epithelium); carcinoma in situ (full thickness)
 - 3. Immunohistochemistry: p53 and CK17 are positive; loss of CK7

- D. Prognosis
 - 1. Usually indolent but can recur or progress to SCC
 - 2. Recurrence reduced with adjuvant cryo- or chemotherapy
- III. Conjunctival SCC
 - A. Nomenclature: conjunctival SCC (see morphologic patterns below)
 - B. Clinical features
 - 1. Occurs in interpalpebral conjunctiva and limbus (nasal > temporal) and can involve cornea
 - 2. Less commonly involves tarsal and fornix and caruncle. Intraocular invasion is rare.
 - 3. Can appear as nodular, papilliform, gelatinous, or leukoplakic with none or variable pigment
 - 4. OCT, confocal microscopy, and MRI may aid in diagnosis and assessment for spread beyond the conjunctiva.
 - 5. Etiology: Sunlight exposure, HIV, HPV, and immunosuppression are risk factors.
 - C. Histopathology: morphologic patterns
 - 1. Conventional SCC
 - a. Well differentiated: cells with eosinophilic cytoplasm, intercellular bridges, dyskeratosis, hyperchromatic nuclei, minimal pleomorphism, and sparse mitoses
 - b. Moderately differentiated: some pleomorphic nuclei, keratinization, more mitoses
 - c. Poorly differentiated: higher degrees of nuclear pleomorphism, increased mitoses and NC ratio, little or no keratinization, with invasion beneath the epithelial basement membrane.
 - 2. Basaloid SCC
 - a. Poorly differentiated SCC with scant basophilic cytoplasm, high NC ratio, oval to spindle hyperchromatic nuclei
 - b. May have necrosis
 - 3. Spindle SCC
 - a. Sheets of spindle shaped cells with eosinophilic cytoplasm, mitoses
 - b. May also have areas of conventional SCC
 - 4. SCC with mucinous differentiation (formerly called mucoepidermoid carcinoma)
 - a. Areas of conventional SCC with cells with mucinous cytoplasm, no glandular structures (as opposed to adenosquamous CA which has glandular structures)

- 5. Pigmented SCC
 - a. Conventional SCC with hyperplastic melanocytes and melanophages
 - b. Some melanosomes may be found in squamous carcinoma cells.
- 6. Acantholytic SCC
 - a. Pseudolumens with acantholytic and dyskeratotic cells/debris
- 7. Immunohistochemistry: Useful in poorly differentiated tumors
 - a. Positive high molecular weight cytokeratin stains, EMA, p63. Negative for androgen receptor.
 - b. In spindle variant, focal cytokeratin positivity; smooth muscle actin and calponin may be positive.
- 8. Pathologic differential diagnoses
 - a. For SCC with mucinous differentiation: adenosquamous carcinoma
 - b. For spindle SCC: spindle melanoma, atypical fibroxanthoma
 - c. For basaloid SCC: basal cell carcinoma extension from eyelid
- D. Prognosis
 - 1. Low risk of tumor-related death
 - 2. High rate of recurrence
 - 3. Rare lymph node metastasis
 - 4. Spindle SCC may have more aggressive tumor behavior.

- WHO Classification of Tumours Editorial Board. Eye tumours. 5th ed. Beta version online ahead of print. Lyon (France): Interna- tional Agency for Research on Cancer; 2023. WHO Classification of Tumours series, vol. 13.
- Mudhar HS, Milman T, Zhang PJL, et al. Conjunctival 'mucoepidermoid carcinoma' revisited: a revision of terminology, based on morphologic, immunohistochemical and molecular findings of 14 cases, and the 2018 WHO Classification of Tumours of the Eye. *Mod Pathol.* 2020; 33(7):1242-1255.
- Reese A, Margo CE. Conjunctival squamous intraepithelial neoplasia and its differential diagnosis. J Clin Pathol. 2022; 75(5):354-358.
- 4. Carreira H, Coutinho F, Carrilho C, Lunet N. HIV and HPV infections and ocular surface squamous neoplasia: systematic review and meta-analysis. *Br J Cancer*. 2013; 109(7):1981-1988.
- Liu Z, Karp CL, Galor A, Al Bayyat GJ, Jiang H, Wang J. Role of optical coherence tomography angiography in the characterization of vascular network patterns of ocular surface squamous neoplasia. Ocul Surf. 2020; 18(4):926-935.

Indeterminate Melanocytic Conjunctival Lesions: A Myth and Reality

Hans E Grossniklaus MD

- I. Background
 - A. First described in 1999
 - B. Benign and malignant features
 - C. Impossible to classify further in existing schemes
 - D. Since first described, subclassifications have emerged based on immunohistochemistry (IHC) and molecular genetics.
- II. WNT-Activated Deep Penetrating/Plexiform Melanocytoma (Nevus) (DPN)
 - A. Darkly pigmented area withing pre-existing nevus
 - B. Combined nevocellular and deep penetrating nevus
 - C. Intensely pigmented melanophages
 - D. IHC
 - 1. Beta catenin
 - 2. Cyclin D1
 - 3. BRAFV600E
 - 4. HMB45
 - 5. Ki67 (low)
 - E. Molecular profile
 - 1. BRAF V600E
 - 2. CTNNB1 c. 134C>T
- III. Granular Cell Nevus (GCN)
 - A. May be variant of DPN
 - B. Dense cytoplasmic positivity for periodic acid Schiff staining
 - C. Absence of nuclear positivity for beta-catenin
 - D. Positive for cyclin D1

- IV. Nevoid Melanoma
 - A. Lack of junctional component peripheral to subepithelial component
 - B. Poorly demarcated tumor base
 - C. Sharp lateral demarcation
 - D. "Puffy shirt" appearance
 - E. IHC
 - 1. Loss of p16
 - 2. Negative for HMB45
 - 3. Negative for PRAME
 - 4. Low Ki-67 index
 - F. Melanoma fluorescence in situ hybridization (FISH) positive for one
 - 1. RREB1 (6p25)
 - 2. MYB (6q23)
 - 3. CCND1 (11q13)
 - 4. MYC (8q24)
 - 5. Centromeres 6 and 8
- V. Indeterminate Melanocytic Proliferations
 - A. With nevus features
 - B. With primary acquired melanosis features
 - C. With nevoid melanoma features
- VI. Conclusion
 - A. Indeterminate melanocytic proliferations of conjunctiva exist.
 - B. Since the original description, some may be reclassified as nevus or melanoma.
 - C. Treatment is excision/cryotherapy and close follow-up.

Conjunctival Melanocytic Intraepithelial Lesions: WHO Eye5 Update

Tatyana Milman MD

Conjunctival melanocytic intraepithelial lesions (C-MIL) represent a spectrum of melanocytic hyperplasia with varying degrees of melanocytic atypia to melanoma in situ. Terminologies commonly used to classify these lesions include "primary acquired melanosis" (PAM) and "conjunctival melanocytic intraepithelial neoplasia" (C-MIN), along with the C-MIL classification proposed in the 4th edition of the World Health Organization Tumours of the Eye (WHO Eye4). In the WHO Eye4, C-MIL are classified as:

- 1. Low-grade C-MIL: Corresponding to PAM with or without mild atypia and lesions with C-MIN scores 1-2
- 2. High-grade C-MIL: Corresponding to PAM with moderate to severe atypia and C-MIN scores 3-5
- 3. Conjunctival melanoma in situ: Corresponding to PAM with severe atypia generally involving >75% of the epithelium and a C-MIN score >5.

This C-MIL system results in similar interobserver agreement when compared with PAM and C-MIN classification systems.

In a recent WHO Tumours of the Eye and Orbit 5th edition (WHO Eye5) consensus editorial meeting between dermatopathologists and ophthalmic pathologists, a refinement of the C-MIL classification was proposed, as outlined in Table 1.

Selected Readings

- 1. Jakobiec FA, Folberg R, Iwamoto T. Clinicopathologic characteristics of premalignant and malignant melanocytic lesions of the conjunctiva. *Ophthalmology* 1989; 96(2):147-166.
- 2. Folberg R, McLean IW, Zimmerman LE. Primary acquired melanosis of the conjunctiva. *Hum Pathol*. 1985; 16(2):129-135.

| wно | Acceptable Alternative Terminology | Increased Cellularity | Histologic Features | Risk of Association With or Progression to Invasive Melanoma |
|---------------------|---------------------------------------|--------------------------|--|--|
| Not applicable | • Benign melanosis | No/minimal | • Conjunctival hypermelanosis (increased pigment in epi- thelial cells without melanocytic hyperplasia or atypia) | None |
| | • C-MIN (grades (0-1) | | | |
| | • PAM without atypia | | Slight or focal melanocytic hyperplasia without atypia (parabasal melanocytes with condensed round nuclei, smaller than basal epithelial cell, inconspicuous nucle- oli, and inconspicuous cytoplasm) may be seen. | |
| Low-grade C-MIL | • PAM with mild atypia | Yes | Predominantly basilar melanocytic proliferation with | Lower |
| | • C-MIN (grades 2-4) | | low-grade atypia (dendritic or small to moderate size polyhedral, usually nonepithelioid melanocytes with round to irregular nuclear contours, often nuclear hyper- chromasia, inconspicuous nucleoli, and inconspicuous or scant cytoplasm) | |
| High-grade C-MIL | | Yes | Yes More confluent basilar and significant nonbasilar prolif- eration of melanocytes with high-grade atypia (moderate to severe), evidence of intraepithelial nested and/or paget- oid growth, and epithelioid cell cytomorphology | Higher |
| • (| • C-MIN (grade 5-10) | | | |
| Melanoma in situ | Melanoma in situ | tu Yes | The term "melanoma in situ" may be used for | Highest |
| | | | • The most atypical high-grade C-MILs involving close to full-thickness of the epithelium | |
| | | | • Histologically obvious melanomas without documented evidence of subepithelial invasion | |

WHO Classification of Tumours Editorial Board. Eye tumours. 5th ed. Beta version online ahead of print. Lyon (France): International Agency for Research on Cancer; 2023. WHO Classification of Tumours series, vol. 13. https://tumourclassification.iarc.who.int/welcome/#

Abbreviations: C-MIN, conjunctival melanocytic intraepithelial neoplasia; PAM, primary acquired melanosis; C-MIL, conjunctival melanocytic intraepithelial lesion.

Table 1

- 3. Sugiura M, Colby KA, Mihm MC, et al. Low-risk and high-risk histologic features in conjunctival primary acquired melanosis with atypia: clinicopathologic analysis of 29 cases. *Am J Surg Pathol.* 2007; 31(2):185-192.
- 4. Shields CL, Manchandia A, Subbiah R, et al. Pigmented squamous cell carcinoma in situ of the conjunctiva in 5 cases. *Ophthalmology* 2008; 115(10):1673-1678.
- 5. Damato B, Coupland SE. Conjunctival melanoma and melanosis: a reappraisal of terminology, classification and staging. *Clin Exp Ophthalmol.* 2008; 36(8):786-795.
- 6. Milman T, Eiger-Moscovich M, Henry RK, et al. Validation of the newly proposed World Health Organization classification system for conjunctival melanocytic intraepithelial lesions: a comparison with the C-MIN and PAM classification schemes. *Am J Ophthalmol.* 2021; 223:60-74.
- WHO Classification of Tumours Editorial Board. Eye tumours. 5th ed. Beta version online ahead of print. Lyon (France): International Agency for Research on Cancer; 2023. WHO Classification of Tumours series, vol. 13. https://tumourclassification.iarc.who .int/welcome/#.

PRAME Expression of Conjunctival Melanocytic Lesions: Is It a Magic Bullet?

Maria Miguelina de la Garza Bravo MD

PRAME immunohistochemical stain is the new kid on the block in the evaluation of melanocytic lesions of the skin and eye. After the original paper, published in 2018, numerous publications have followed. However, is the stain useful in distinguishing benign from malignant in conjunctival melanocytic lesions? We will present our experience using PRAME in conjunctival lesions.

Pathology

We will show the histological features of interesting cases in conjunctival melanocytic lesions, the immunohistochemical profile (including PRAME), and the final diagnosis.

After the presentation of our findings, attendees will draw their own conclusions about whether PRAME is the magic bullet we have all been waiting for or if it is another tool that needs to be put in context with age, location of the lesion, histological findings, and results of other immunohistochemical stains that were once also called "the new kid on the block."

- Šekoranja D, Hawlina G, Pižem J. PRAME expression in melanocytic lesions of the conjunctiva. *Histopathology* 2021; 79(6):989-996.
- 2. Ahmadian SS, Dryden IJ, Naranjo A, et al. Preferentially expressed antigen in melanoma immunohistochemistry labeling in uveal melanomas. *Ocul Oncol Pathol.* 2022; 8(2):133-140.

- Bogdánici CM, Costea CF, Dumitrescu GF, et al. Clinical and immunohistopathological study of conjunctival melanocytic lesions in pediatric and adolescent patients: a case series. *Rom J Morphol Embryol.* 2021; 62(4):907-915.
- Westekemper H, Karimi S, Süsskind D, et al. Expression of MCSP and PRAME in conjunctival melanoma. *Br J Ophthalmol.* 2010; 94:1322-1327.
- LeBlanc RE, Miller DM, Zegans ME. PRAME immunohistochemistry is useful in the evaluation of conjunctival melanomas, nevi, and primary acquired melanosis. *J Cutan Pathol*. 2021; 48(12):1442-1448.
- 6. Huang YY, Hrycaj SM, Chan MP, Stagner AM, Patel RM, Bresler SC. PRAME expression in junctional melanocytic proliferations of the conjunctiva: a potential biomarker for primary acquired melanosis/conjunctival melanocytic intraepithelial lesions. *Am J Dermatopathol.* 2022; 44(10):734-740.
- 7. Mudhar HS, Milman T, Stevenson S, et al. PRAME expression by immunohistochemistry and reverse transcription quantitative PCR in conjunctival melanocytic lesions—a comprehensive clinicopathologic study of 202 cases and correlation of cytogenetics with PRAME expression in challenging conjunctival melanocytic lesions. *Hum Pathol*. 2023; 134:1-18.

Conjunctival Melanoma Mutations and Significance in Prognosis

Mary E Aronow MD

- I. Introduction
 - A. Incidence
 - B. Demographics
- II. Clinical and Histopathologic Prognostic Features

Indicators such as tumor thickness, location, degree of pigmentation, other clinical and histologic features will be briefly reviewed.

III. Mutational Landscape and Significance in Prognosis

Mutations in genes including *BRAF*, *NRAS*, *KIT*, *TERT*, *NF1*, *PTEN*, *ATRX*, and others, as well as their prognostic significance, will be discussed.

- IV. Future Impact
 - A. Identification of clinically actionable mutations for new potential therapies
 - B. Future opportunities for precision medicine

- Zeiger JS, Lally SE, Dalvin LA, Shields CL. Advances in conjunctival melanoma: clinical features, diagnostic modalities, staging, genetic markers, and management. *Can J Ophthalmol.* Epub ahead of print 2023 Mar 12. doi:10.1016/j.jcjo.2023.02.003.
- 2. Lally SE, Milman T, Orloff M, et al. Mutational landscape and outcomes of conjunctival melanoma in 101 patients. *Ophthalmology* 2022; 129(6):679-693.

- Brouwer NJ, Verdijk RM, Heegaard S, Marinkovic M, Esmaeli B, Jager MJ. Conjunctival melanoma: new insights in tumour genetics and immunology, leading to new therapeutic options. *Prog Retin Eye Res.* 2022; 86:100971.
- 4. van Poppelen NM, van Ipenburg JA, van den Bosch Q, et al. Molecular genetics of conjunctival melanoma and prognostic value of *TERT* promoter mutation analysis. *Int J Mol Sci.* 2021; 22(11):5784.
- Djulbegovic MB, Uversky VN, Harbour JW, Galor A, Karp CL. Structural protein analysis of driver gene mutations in conjunctival melanoma. *Genes* 2021; 12(10):1625.
- Brouwer NJ, Marinkovic M, Luyten GPM, Shields CL, Jager MJ. Lack of tumour pigmentation in conjunctival melanoma is associated with light iris colour and worse prognosis. *Br J Ophthalmol.* 2019; 103(3):332-337.
- 7. Kenawy N, Kalirai H, Sacco JJ, et al. Conjunctival melanoma copy number alterations and correlation with mutation status, tumor features, and clinical outcome. *Pigment Cell Melanoma Res.* 2019; 32(4):564-575.
- Rossi E, Schinzari G, Maiorano BA, et al. Conjunctival melanoma: genetic and epigenetic insights of a distinct type of melanoma. *Int J Mol Sci.* 2019; 20(21):5447.
- Scholz SL, Cosgarea I, Süßkind D, et al. NF1 mutations in conjunctival melanoma. Br J Cancer. 2018; 118(9):1243-1247.
- Esmaeli B, Roberts D, Ross M, et al. Histologic features of conjunctival melanoma predictive of metastasis and death (an American Ophthalmological thesis). *Trans Am Ophthalmol Soc.* 2012; 110:64-73.

Uveal Metastasis: Current Approach

Arpita Suketu Maniar MBBS

- I. Various Presentations of Uveal Metastasis Common and atypical presentations
- II. Noninvasive Diagnostic Modalities
 - A. AF
 - B. Fluorescein angiography
 - C. Ultrasound
 - D. OCT
- III. Fine Needle Aspiration Biopsy
 - A. Cytology
 - B. Next-generation sequencing
- IV. Systemic Screening Modalities
- V. Treatment Modalities
 - A. Local treatment
 - 1. Photodynamic therapy
 - 2. Transpupillary thermotherapy
 - 3. External beam radiotherapy
 - 4. Proton beam radiotherapy
 - B. Systemic treatment/immunotherapy
- VI. Newer Modalities

Gene Sequencing for Orbital Sarcomas: Is It Necessary?

Mukul K Divatia MBBS

Orbital soft tissue sarcomas are a group of mesenchymal malignancies with significant genetic, biologic, and clinical heterogeneity, thus posing a challenge for identification of targeted therapies and optimization of clinical outcomes and advanced patient treatment. Accurate classification of these tumors is often made challenging by overlapping histologic and immunohistochemical features, resulting in potential misdiagnoses of these neoplasms, which presently include more than 100 subtypes recognized by the World Health Organization.

Sarcomas may be broadly categorized into 2 groups based on genetic analyses:

- 1. tumors with simple karyotypes, exhibiting genetic translocations or activating mutations, and
- 2. tumors with highly complex karyotypes, including numerous genomic rearrangements and large chromosomal gains and losses, frequently involving cell cycle genes.

Next-generation sequencing (NGS), including whole-genome profiling as RNA and DNA sequencing analyses, tremendously aids pathological classification not only by detecting diagnostic mutations and translocations between partner genes but also by identifying actionable mutations for biomarker-based targeted treatment. Additionally, NGS also recognizes frequently underreported pathogenic germline variants present in approximately 10% of sarcoma cases. NGS is an extremely valuable tool in appropriately guiding patients to mutation-specific clinical trials. Genomic characterization is imperative to avoid misdiagnosis, identify potential treatment options, and detect underrecognized hereditary diseases. NGS analysis of sarcomas is already facilitating improved diagnostic precision, identifying prognostic biomarkers, and vastly aiding in the understanding of sarcoma pathophysiology disease mechanisms to allow for better drug development to treat these malignancies and provide optimized patient care.

- 1. Cote GM, He J, Choy E. Next-generation sequencing for patients with sarcoma: a single center experience. *Oncologist* 2018; 23:234-242.
- Nacev BA, Sanchez-Vega F, Smith SA, et al. Clinical sequencing of soft tissue and bone sarcomas delineates diverse genomic landscapes and potential therapeutic targets. *Nat Commun.* 2022; 13:3405.
- Schipper LJ, Monkhorst K, Samsom KG, et al. Clinical impact of prospective whole genome sequencing in sarcoma patients. *Cancers (Basel)* 2022; 14:436.

Neurogenic Orbital Tumors: Advances in Diagnoses

Fausto Rodriguez MD

I. Introduction

A variety of neurogenic tumors may arise in the orbit. With some exceptions, these are primarily benign/ low grade and include a variety of sporadic or familial tumors of nerve sheath derivation. Peripheral nerve sheath tumors (PNSTs), which are common soft tissue and cutaneous neoplasms accounting for approximately 4% of all orbital tumors, are presumed to arise from orbital sensory nerves. Additionally, gliomas and glial proliferations as well as meningiomas may present as primary orbital masses and present diagnostic challenges. In this presentation the pathology of selected cases will be discussed, as well as the utility of high-throughput molecular techniques for diagnosis in the context of the recent World Health Organization (WHO) Classification of Tumors of the Eye and Orbit.

- II Tumor Categories
 - A. Nerve sheath tumors
 - 1. Benign nerve sheath tumors (schwannoma, neurofibroma, mixed nerve sheath tumors)
 - 2. Malignant peripheral nerve sheath tumors
 - B. Glioma and glial proliferations
 - C. Meningioma

III. Molecular Markers for Tumor Classification

High-throughput molecular platforms have found increased utility in the diagnosis of sporadic and familial neurogenic tumors. These include next-generation sequencing for pathogenic gene variants and array techniques for copy number changes and methylation profiling.

- 1. Zhang ML, Suarez MJ, Bosley TM, Rodriguez FJ. Clinicopathological features of peripheral nerve sheath tumors involving the eye and ocular adnexa. *Hum Pathol.* 2017; 63:70-78.
- WHO Classification of Tumours Editorial Board. Eye tumours. 5th ed. Beta version online ahead of print. Lyon (France): International Agency for Research on Cancer; 2023. WHO Classification of Tumours series, vol. 13.

Neurogenic Orbital Tumors: Advances in Treatments

Hakan Demirci MD

Primary neurogenic orbital tumors are responsible for about 10% of all orbital tumors. The neurogenic orbital tumors include meningiomas, optic nerve gliomas, neurofibromas, schwannomas, malignant peripheral nerve sheath tumors, and granular cell tumors.

In recent years, there were significant advances in the diagnosis and management of orbital neurogenic tumors. Nonsurgical management of orbital neurogenic tumors usually included external beam radiotherapy. Recently, selumetinib, a MEK inhibitor, was USFDA-approved for an inoperable, symptomatic plexiform neurofibroma and evaluated in clinical trials for gliomas, with some good results.

With recent advances in surgical techniques, a combined endoscopic approach to the sphenoid bone and orbitotomy allowed for the surgical excision of sphenoid wing meningiomas and orbital apex nerve tumors with less morbidity. Similarly, the developments in surgical instrumentation, such as navigation systems and ultrasonic surgical aspirators, allowed for the debulking of orbital neurogenic tumors with significantly less morbidity.

In this presentation, the nonsurgical treatment of orbital neurogenic tumors, including external beam radiotherapy and targeted therapy with MEK inhibitors, as well as new surgical techniques with combined endoscopic and orbitotomy approaches and ultrasonic surgical aspirator, will be reviewed.

Can Radiation Be Delivered in Less than 4 Days?

Miguel A Materin MD

- Yttrium 90 brachytherapy (Y-90 Disc)
- Anterior and surface tumors
- Posterior tumors
- Delivery time (in minutes)

Financial Disclosure

The Academy has a profound duty to its members, the larger medical community and the public to ensure the integrity of all of its scientific, educational, advocacy and consumer information activities and materials. Thus each Academy Trustee, Secretary, committee Chair, committee member, taskforce chair, taskforce member, councilor and representative to other organizations ("Academy Leader"), as well as the Academy staff and those responsible for organizing and presenting CME activities, must disclose interactions with Companies and manage conflicts of interest or the appearance of conflicts of interest that affect this integrity. Where such conflicts or perceived conflicts exist, they must be appropriately and fully disclosed and mitigated.

All contributors to Academy educational and leadership activities must disclose all financial relationships (defined below) to the Academy annually. The ACCME requires the Academy to disclose the following to participants prior to the activity:

- All financial relationships with Commercial Companies that contributors have had within the previous 24 months. A Commercial Company is any entity producing, marketing, re-selling or distributing health care goods or services consumed by, or used on, patients.
- Meeting presenters, authors, contributors or reviewers who report they have no known financial relationships to disclose.

The Academy will request disclosure information from meeting presenters, authors, contributors or reviewers, committee members, Board of Trustees and others involved in Academy leadership activities ("Contributors") annually. Disclosure information will be kept on file and used during the calendar year in which it was collected for all Academy activities. Updates to the disclosure information file should be made whenever there is a change. At the time of submission of a Journal article or materials for an educational activity or nomination to a leadership position, each Contributor should specifically review his/her statement on file and notify the Academy of any changes to his/her financial disclosures. These requirements apply to relationships that are in place at the time of or were in place 24 months preceding the presentation, publication submission or nomination to a leadership position. Any financial relationship that may constitute a conflict of interest will be mitigated prior to the delivery of the activity.

Visit www.aao.org/about/policies for the Academy's policy on identifying and resolving conflicts of interest.

Financial Relationship Disclosure

For purposes of this disclosure, a known financial relationship is defined as any financial gain or expectancy of financial gain brought to the Contributor by:

- Direct or indirect compensation;
- Ownership of stock in the producing company;

- Stock options and/or warrants in the producing company, even if they have not been exercised or they are not currently exercisable;
- Financial support or funding to the investigator, including research support from government agencies (e.g., NIH), device manufacturers and/or pharmaceutical companies.

Description of Financial Interests

| Code | Description | | | |
|------|--|--|--|--|
| С | Consultant/Advisor Consultant fee, paid advisory boards or fees for attending a meeting. | | | |
| E | Employee Hired to work for compensation or received a W2 from a company. | | | |
| L | Lecture Fees/Speakers Bureau Lecture fees or honoraria, travel fees or reimburse- ments when speaking at the invitation of a commercial company. | | | |
| Р | Patents/Royalty Beneficiary of patents and/or royalties for intellectual property. | | | |
| S | Grant Support Grant support or other financial support from all sources, including research support from government agencies (e.g., NIH), foundations, device manufac- turers and\or pharmaceutical companies. Research funding should be disclosed by the principal or named investigator even if your institution receives the grant and manages the funds. | | | |
| EE | Employee, Executive Role Hired to work in an executive role for compensation or received a W2 from a company. | | | |
| EO | Owner of Company Ownership or controlling interest in a company, other than stock. | | | |
| SO | Stock Options Stock options in a private or public company. | | | |
| PS | Equity/Stock Holder – Private Corp (not listed on the stock exchange) Equity ownership or stock in privately owned firms, excluding mutual funds. | | | |
| US | Equity/Stock Holder – Public Corp (listed on the stock exchange) Equity ownership or stock in publicly traded firms, excluding mutual funds. | | | |
| I | Independent Contractor Contracted work, including contracted research. | | | |

Financial Disclosures

Disclosure list contains individual's relevant disclosures with ineligible companies. All relevant financial relationships have been mitigated.

David Arturo Ancona Lezama MD None

Mary E Aronow MD Genentech: E

Jesse L Berry MD Elsevier: P Provisional Patent PCT US19/26221: P Springer: P UpToDate, Inc.: P

Cesar A Briceño MD Horizon Therapeutics Plc: C

Paul J Bryar MD None

Patricia Chévez-Barrios MD None

Maria Miguelina de la Garza MD None

Hakan Demirci MD Aura Biosciences, Inc.: C Castle Biosciences, Inc.: C

Mukul K Divatia MBBS None

Ambar Faridi MD None

Jasmine H Francis MD None

Dan S Gombos MD

3T Ophthalmics: C Aura Biosciences, Inc.: C Castle Biosciences, Inc.: C Houseman/Wilkins Ophthalmological Foundation: S Lois Kuss Fund for Glaucoma: S Seagen: C

John A Gonzales MD None

Hans E Grossniklaus MD Aura Biosciences, Inc.: C

J William Harbour MD

Aura Biosciences, Inc.: C Castle Biosciences, Inc.: C Immunocore: C Washington University in St. Louis: P

Swathi Kaliki MD None

Carol L Karp MD Glaukos: US Pending patent PCT/US2022/029842: P

Arpita Suketu Maniar MD MBBS None

Brian P Marr MD Aura Biosciences, Inc.: C Castel Bioscience: C Immunicore: C

Miguel A Materin MD Astra Zeneca: C Carl Zeiss Meditec: L Castle Biosciences, Inc.: C Ideaya Biosciences: C Tara A McCannel MD None

Tatyana Milman MD None

Prithvi Mruthyunjaya MD Alcon Laboratories, Inc.: C Aura Biosciences, Inc.: C Castle Biosciences, Inc.: C Genetech: C,S

Marlana Orloff MD Delcath: C Ideaya: C Immunocore: C,L Replimune: C Trisalus: C

Claudia Maria Prospero Ponce MD None

Jose S Pulido MD MS Lagen: PS

Rajesh C Rao MD None

Nikisha Q Richards MD FACS Horizon Therapeutics Plc: C

Debbie Rigney Walley MD None

Fausto J Rodriguez MD None

Diva R Salomao MD None

Amy C Schefler MD

Allergan, Inc.: C Aura Biosciences, Inc.: C,S Castle Biosciences, Inc.: C,S Genentech: C,S Regeneron Pharmaceuticals, Inc.: S

Amish C Shah MD None

Carol L Shields MD

Aura Biosciences, Inc.: C Immunocore, Inc.: C Interveen, Inc.: C iOnctura, Inc.: C

Arun D Singh MD

Aura Biosciences, Inc.: C Immunocore: C IsoAid: C

Alison H Skalet MD PhD

Castle Biosciences, Inc.: C Immunocore: C

Andrew W Stacey MD None

Basil K Williams MD

Alimera Sciences, Inc.: C Allergan, Inc.: C Castle Biosciences, Inc.: C EyePoint Pharmaceuticals: C Genentech: C Immunocore: C Lumata Health: PS Regeneron Pharmaceuticals, Inc.: C

Matthew W Wilson MD

Immunocore: C

Presenter Index

Ancona Lezama, David Arturo 22 Aronow, Mary E 44 Berry, Jesse L 3 Briceño, Cesar A 29 Bryar, Paul J 38 Chévez-Barrios, Patricia 19, 34 de la Garza, Maria Miguelina 43 Demirci, Hakan 48 Divatia, Mukul K 46 Faridi, Ambar 28 Francis, Jasmine H 26 Gombos, Dan S 18, 21 Gonzales, John A 7 Grossniklaus, Hans E 40 Harbour, J William 8 Kaliki, Swathi 17 Karp, Carol L 37 Maniar, Arpita Suketu 45 Marr, Brian P 10 Materin, Miguel A 33, 49 McCannel, Tara A 2 Milman, Tatyana 41 Orloff, Marlana 9, 11 Prospero Ponce, Claudia Maria 34 Rao, Rajesh C 6 Richards, Nikisha Q 30 Rigney Walley, Debbie 1 Rodriguez, Fausto J 47 Salomao, Diva R 31 Schefler, Amy C 4 Shields, Carol L 27 Singh, Arun D 12 Skalet, Alison H 35 Stacey, Andrew W 16 Williams, Basil K 32 Wilson, Matthew W 20