THIS MONTH'S BLINK

Inadvertent Subretinal Triamcinolone Injection

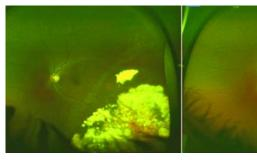

At presentation

Two months later

38-year-old phakic woman with intermediate uveitis was referred following inadvertent subretinal triamcinolone acetonide (TA) injection in her left eye. The intended injection site was the posterior sub-

Tenon space. Prior to referral, her primary treating ophthalmologist had applied laser demarcation to reduce the likelihood of macular involvement by the secondary retinal detachment.

On examination, BCVA was 20/40 and intraocular pressure (IOP) was 14 mm Hg in the left eye. We did not find any retinal break. Given the facts that the patient had received laser demarcation

to prevent macular damage, the fovea was not involved, and vision was good, we opted for observation and monitored the patient closely with serial fundus photos and OCT. The subretinal TA deposits spontaneously absorbed over a period of 2 months, and the patient had BCVA of 20/30 and IOP of 12 mm Hg at her last visit.

WRITTEN BY POOJA BANSAL, MD, AMOD GUPTA, MD, REEMA BANSAL, MD, AND PHOTOS BY ARUN KAPIL, ADVANCED EYE CENTRE, POST GRADUATE INSTITUTE OF MEDICAL EDUCATION AND RESEARCH, CHANDIGARH, INDIA.