## MYSTERY IMAGE BLINK

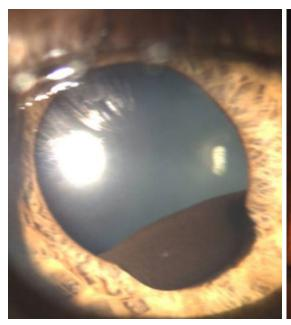

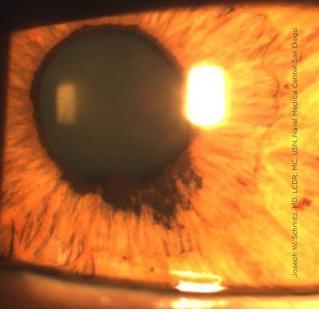

WHAT IS THIS MONTH'S MYSTERY CONDITION?

Join the conversation at aao.org/eyenet, where
you can post a comment on this image.

LAST MONTH'S BLINK

## Silicone Bubble From Avastin Syringe

woman in her 80s who was undergoing treatment for wet age-related macular degeneration presented complaining of a new floater. The floater had appeared a few days after she received an intravitreal injection of an anti–vascular endothelial growth factor drug. The slit-lamp examination revealed a

quiet and white eye, clear cornea, quiet anterior chamber, and a well-centered intraocular lens. The dilated fundus examination showed an old posterior vitreous detachment without cells and a small "bubble" floating in the mid vitreous. The macula was noted to have confluent drusen with retinal pigment epithelial and fibrovascular changes.

Based on the patient's history and examination, the "bubble" was determined to be silicone oil from the previous intravitreal injection. Silicone oil is used as a lubricant to facilitate movement of

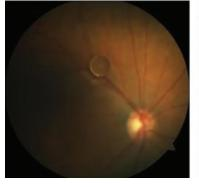

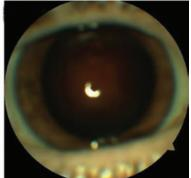

the plunger during injection, and the presence of silicone oil droplets after intravitreal injections has been previously reported in the literature. L2 As the patient adapted to this new floater over time, the recommended treatment was continued observation.

Bakri SJ, Ekdawi NS. *Retina*. 2008;28(7):996-1001.
 Kocabora MS et al. *Acta Ophthalmol*. 2010;88(2):e44-45.

WRITTEN AND PHOTO BY **MICHAEL A. NEGREY, MD,** NEGREY EYE ASSOCIATES, HAVERTOWN, PA.