

Proceedings From a CME Symposium During AAO 2015

Jointly provided by **New York Eye and Ear Infirmary of Mount Sinai** and MedEdicus LLC





This continuing medical education activity is supported through an unrestricted educational grant from Bausch & Lomb Incorporated.

Distributed with EYENET

Faculty

Eric D. Donnenfeld, MD (Chair)

John A. Hovanesian, MD, FACS

Tal Raviv, MD, FACS

Robert J. Weinstock, MD

Original Release: June 1, 2016 Last Review: April 29, 2016 Expiration: June 30, 2017



Faculty

Eric D. Donnenfeld, MD (Chair)
Clinical Professor of Ophthalmology
New York University Langone Medical Center
New York, New York
Founding Partner
Ophthalmic Consultants of Long Island
Rockville Centre, New York

John A. Hovanesian, MD, FACS

Clinical Faculty
Jules Stein Eye Institute
University of California, Los Angeles
Los Angeles, California
Specialist in Refractive Surgery, Cataracts,
Cornea, and External Disease
Harvard Eye Associates
Laguna Hills, California

Tal Raviv, MD, FACS

Associate Clinical Professor of Ophthalmology Icahn School of Medicine at Mount Sinai Associate Adjunct Ophthalmologist New York Eye and Ear Infirmary of Mount Sinai Founder and Medical Director Eye Center of New York New York, New York

Robert J. Weinstock, MD

Associate Clinical Professor Department of Ophthalmology University of South Florida Director of Cataract and Refractive Surgery The Eye Institute of West Florida Tampa Bay, Florida

CME Reviewer for New York Eye and Ear Infirmary of Mount Sinai

Joseph F. Panarelli, MD

Assistant Professor of Ophthalmology Icahn School of Medicine of Mount Sinai Associate Residency Program Director New York Eye and Ear Infirmary of Mount Sinai New York, New York

This CME activity is copyrighted to MedEdicus LLC @2016. All rights reserved.

Learning Method and Medium

This educational activity consists of a supplement and ten (10) study questions. The participant should, in order, read the learning objectives contained at the beginning of this supplement, read the supplement, answer all questions in the post test, and complete the Activity Evaluation/Credit Request form. To receive credit for this activity, please follow the instructions provided on the post test and Activity Evaluation/Credit Request form. This educational activity should take a maximum of 1.5 hours to complete.

Content Source

This continuing medical education (CME) activity captures content from a CME symposium held on November 14, 2015, in Las Vegas, Nevada.

Activity Description

Advances in diagnostic systems, surgical technologies, and pharmaceutical products are enabling cataract surgeons to deliver improved outcomes and meet the expectations of today's patient population. This monograph uses case histories as a framework for an expert panel discussion of the role of these developments for patient evaluation, surgical planning, surgical execution, and postoperative care. Topics explored include astigmatism management, ocular surface optimization, inflammation control, and prevention of postoperative endophthalmitis.

Target Audience

This educational activity is intended for ophthalmologists.

Learning Objectives

Upon completion of this activity, participants will be better able to:

- Manage ocular surface conditions preoperatively in patients undergoing cataract surgery
- Select appropriate medication regimens for preventing inflammation and infection in patients undergoing cataract surgery
- Demonstrate optimal IOL selection
- Review the advantages and disadvantages of femtosecond cataract surgery technology

Accreditation Statement

This activity has been planned and implemented in accordance with the accreditation requirements and policies of the Accreditation Council for Continuing Medical Education (ACCME) through the joint providership of New York Eye and Ear Infirmary of Mount Sinai and MedEdicus LLC. The New York Eye and Ear Infirmary of Mount Sinai is accredited by the ACCME to provide continuing medical education for physicians.



In July 2013, the Accreditation Council for Continuing Medical Education (ACCME) awarded New York Eye and Ear Infirmary of Mount Sinai "Accreditation with Commendation," for six years as a provider of continuing medical education for physicians, the highest accreditation status awarded by the ACCME.

AMA Credit Designation Statement

The New York Eye and Ear Infirmary of Mount Sinai designates this enduring activity for a maximum of 1.5 AMA PRA Category 1 Credits™. Physicians should claim only the credit commensurate with the extent of their participation in the activity.

Grantor Statement

This continuing medical education activity is supported through an unrestricted educational grant from Bausch & Lomb Incorporated.

Disclosure Policy Statement

It is the policy of New York Eye and Ear Infirmary of Mount Sinai that the faculty and anyone in a position to control activity content disclose any real or apparent conflicts of interest relating to the topics of this educational activity, and also disclose discussions of unlabeled/unapproved uses of drugs or devices during their presentation(s). New York Eye and Ear Infirmary of Mount Sinai has established policies in place that will identify and resolve all conflicts of interest prior to this educational activity. Full disclosure of faculty/planners and their commercial relationships, if any, follows.

Disclosures

Eric D. Donnenfeld, MD, had a financial agreement or affiliation during the past year with the following commercial interests in the form of Consultant/Advisory Board: Abbott Laboratories Inc; AcuFocus, Inc; Alcon; Allergan; AqueSys, Inc; Bausch & Lomb Incorporated; Beaver-Visitec International; Carl Zeiss Meditec, Inc; Cataract and Refractive Surgery Today; ELENZA, Inc; Glaukos Corporation; Icon Bioscience; Kala Pharmaceuticals: Katena Products, Inc: LacriPen/LacriSciences LLP; Mati Therapeutics, Inc; Merck & Co, Inc; Mimetogen Pharmaceuticals; NovaBay Pharmaceuticals, Inc; Novaliq GmbH; OcuHub LLC; Omeros Corporation; Pfizer Inc; PRN, Inc; Rapid Pathogen Screening, Inc; Shire; Strathspey Crown; TearLab Corporation; TLC Laser Eye Centers; TrueVision; Versant Venture Management, LLC; and WaveTec Vision; Stockholder: AcuFocus, Inc; AqueSys, Inc; ELENZA, Inc; Glaukos Corporation; LacriPen/LacriSciences LLP; Mati Therapeutics, Inc; Mimetogen Pharmaceuticals; NovaBay Pharmaceuticals; OcuHub LLC; Rapid Pathogen Screening, Inc; SARcode Bioscience, Inc; Strathspey Crown; TearLab Corporation; TrueVision; Versant Venture Management LLC; and WaveTec Vision.

John A. Hovanesian, MD, FACS, had a financial agreement or affiliation during the past year with the following commercial interests in the form of Royalties: TLC Laser Eye Centers; Consultant/ Advisory Board: 1-800-Doctors; Abbott Laboratories Inc; Alcon; Allegro Ophthalmics, LLC; Allergan; Bausch & Lomb Incorporated; BlephEx, LLC; Clarity Medical Systems, Inc; Essex Bio-Technology Ltd; Glaukos Corporation;



Guardion Health Sciences, Inc; Halozyme, Inc; Ivantis Inc; Katena Products, Inc; MDbackline, LCC; Mylan N.V.; Ocular Therapeutix, Inc; Omeros Corporation; Optos; QSI Management, LLC; ReVision Optics, Inc; Sarentis Ophthalmics Inc; Shire; Sight Sciences; TearScience; TrueVision; and Valeant; Contracted Research: Abbott Laboratories Inc; Alcon; Allergan; Bausch & Lomb Incorporated: Glaukos Corporation: Ivantis Inc: Katena Products, Inc; Ocular Therapeutix, Inc; Omeros Corporation; ReVision Optics, Inc; Shire; TearScience; and Valeant; Stockholder: Alicia Surgery Center; Allegro Ophthalmics, LLC; Allergan; Guardion Health Sciences, Inc; Harvard Eye Associates; Harvard Hearing; MDbackline, LLC; Ocular Therapeutix, Inc: Sight Sciences: and South Orange County Outpatient Surgery Center.

Tal Raviv, MD, FACS, had a financial agreement or affiliation during the past year with the following commercial interests in the form of *Consultant/ Advisory Board:* Abbott Laboratories Inc; and WaveTec Vision; *Honoraria from promotional, advertising or non-CME services received directly from commercial interests or their Agents (eg, Speakers Bureaus):* Glaukos Corporation.

Robert J. Weinstock, MD, had a financial agreement or affiliation during the past year with the following commercial interests in the form of Consultant/Advisory Board: Bausch & Lomb Incorporated; LENSAR, LLC; and STAAR Surgical; Honoraria from promotional, advertising or non-CME services received directly from commercial interests or their Agents (eg, Speakers Bureaus): Abbott Laboratories Inc; Alcon; Bausch & Lomb Incorporated; i-Optics; Omeros Corporation; and STAAR Surgical; Stockholder: Bausch & Lomb Incorporated; Calhoun Vision, Inc; Digihealth; Rapid Pathogen Screening, Inc; and TrueVision.

Peer Review Disclosure

Joseph F. Panarelli, MD, has no relevant commercial relationships to disclose.

Editorial Support Disclosures Cheryl Guttman Krader; Cynthia Tornallyay,

RD, MBA, CHCP; Diane McArdle, PhD; Kimberly Corbin, CHCP; Barbara Aubel; and Michelle Ong have no relevant commercial relationships to disclose.

Disclosure Attestation

The contributing physicians and instructors listed above have attested to the following:

- that the relationships/affiliations noted will not bias or otherwise influence their involvement in this activity;
- 2) that practice recommendations given relevant to the companies with whom they have relationships/affiliations will be supported by the best available evidence or, absent evidence, will be consistent with generally accepted medical practice; and
- that all reasonable clinical alternatives will be discussed when making practice recommendations.

Off-Label Discussion

This educational activity might contain discussion of evidence-based and/or investigational uses of agents that are not indicated by the FDA. For additional information about approved uses, including approved indications, contraindications, and warnings, please refer to the official prescribing information for each product for discussion of approved indications, contraindications, and warnings.

For Digital Editions

System Requirements:

If you are viewing this activity online, please ensure the computer you are using meets the following requirements:

- Operating System: Windows or Macintosh
- Media Viewing Requirements: Flash Player or Adobe Reader
- Supported Browsers: Microsoft Internet Explorer, Firefox, Google Chrome, Safari, and Opera
- A good Internet connection

New York Eye and Ear Infirmary of Mount Sinai Privacy & Confidentiality Policies http://www.nyee.edu/health-professionals/cme/enduring-activities

CME Provider Contact InformationFor questions about this activity, call

For questions about this activity, call 212-979-4383.

To Obtain AMA PRA Category 1 Credit™

To obtain AMA PRA Category 1 Credit™ for this activity, read the material in its entirety and consult referenced sources as necessary. Complete the evaluation form along with the post test answer box within this supplement. Remove the Activity Evaluation/Credit Request page from the printed supplement or print the Activity Evaluation/Credit Request page from the Digital Edition. Return via mail to Kim Corbin, Director, ICME, New York Eye and Ear Infirmary of Mount Sinai, 310 East 14th Street. New York, NY 10003 or fax to (212) 353-5703. Your certificate will be mailed to the address you provide on the Activity Evaluation/Credit Request form. Please allow 3 weeks for Activity Evaluation/ Credit Request forms to be processed. There are no fees for participating in and receiving CME credit for this activity.

Alternatively, we offer instant certificate processing and support Green CME. Please take this post test and evaluation online by going to http://tinyurl.com/improvingyourodds.

Upon passing, you will receive your certificate immediately. You must score 70% or higher to

opon passing, you will receive your certificate immediately. You must score 70% or higher to receive credit for this activity, and may take the test up to 2 times. Upon registering and successfully completing the post test, your certificate will be made available online and you can print it or file it.

Disclaimer

The views and opinions expressed in this educational activity are those of the faculty and do not necessarily represent the views of New York Eye and Ear Infirmary of Mount Sinai, MedEdicus LLC, Bausch & Lomb Incorporated, *EyeNet*, or American Academy of Ophthalmology.

Introduction

Advances in diagnostic systems, surgical technologies, and pharmaceutical products are enabling cataract surgeons to deliver improved outcomes and meet the expectations of today's patient population. Using a case-based format, members of an expert panel discuss these developments and offer practical pearls for their successful implementation.

CASE 1: ASTIGMATISM MANAGEMENT

A 64-year-old male presents with a visually significant cataract that is 2+ NS 2+ PSC on examination. His other findings are best corrected visual acuity (BCVA) 20/50 OD, 20/30 OS; refraction +1.00 +2.00 × 180 OD, +1.25 +1.75 × 180 OS; and keratometry 42/43.75 D at 180 OD, 42/43.50 D at 180 OS. The patient expresses a desire for good quality vision after surgery, with a reduced dependence on glasses, at least for distance.

Dr Donnenfeld: Dr Weinstock, what information would you include in your preoperative discussion with this patient?

Dr Weinstock: The patient needs to be told he has 2 problems affecting his vision, cataracts and astigmatism, and about the opportunities to treat both. Considering he has regular astigmatism, which is demonstrated by the symmetric bow-tie pattern on topography, and its magnitude, I think this patient is a great candidate for a toric intraocular lens (IOL).

Dr Raviv: In preoperative counseling, cataract surgeons should explain to patients that they have hyperopia or myopia that will be corrected by the IOL. In addition, patients need to be told if they have presbyopia or astigmatism, and then about the options for treating those conditions.

Dr Donnenfeld: Dr Hovanesian, would you offer limbal relaxing incisions (LRIs) to this patient?

Dr Hovanesian: I consider LRIs for correcting up to approximately 1 D of astigmatism, and then I favor a toric IOL for anything above that cutoff because the results are more predictably accurate in my hands with the implant. This patient is well suited to receive a monofocal toric IOL because he is prioritizing reduced spectacle dependence for distance vision. I think the toric-accommodating IOL is also a good option because it will give him an extended range of good uncorrected vision. I particularly like the

toric-accommodating IOL because it is rotated with equal ease either clockwise or counterclockwise, which makes alignment very easy. In addition, it has excellent rotational stability. In a multicenter study, rotation of a toric-accommodating IOL was ≤ 5° in 96% of 123 eyes evaluated at 4 to 6 months after surgery.¹

Dr Donnenfeld: Dr Raviv, what are your considerations for using LRIs vs a toric IOL?

Dr Raviv: I generally use LRIs to correct astigmatism < 1.0 D and think about using a toric IOL for higher amounts, although the choice also depends on the axis. We know that because of the contribution of posterior corneal astigmatism, against-the-rule (ATR) astigmatism is typically higher than it seems on anterior keratometry, so I will favor a toric IOL when ATR astigmatism is as low as 0.8 D.

Compared with a toric IOL, the incisional approach is more effective for correcting low-level astigmatism in my hands. LRIs are also less expensive and easily integrated into either manual or femtosecond laser-assisted cataract surgery (FLACS). Although a toric IOL costs more upfront, I find it gives more predictable results than LRIs for correcting astigmatism ≥ 1.0 D. With our modern lenses that have good rotational stability, the long-term outcomes are good as well.

Dr Donnenfeld: Another downside of LRIs is that they incise corneal nerves. For this reason, they may exacerbate dry eye, which is common in the cataract surgery patient population. The integrity of the corneal nerve plexus is maintained, however, with intrastromal relaxing incisions made with a femtosecond laser. Compared with surface incisions, intrastromal LRIs are also associated with better postoperative comfort and expected to have better stability, although there are yet no longer-term follow-up data in the peer-reviewed literature.²

Decreasing even low levels of astigmatism improves visual performance and reduces spectacle dependence.^{3,4} According to unpublished data from Warren Hill, approximately 50% of patients who present for cataract surgery have at least 0.75 D of astigmatism, and approximately 40% have more than 1.0 D. Considering almost 4 million cataract operations are done in the United States annually, my advice for anyone who wants to be a refractive cataract surgeon is that correction of astigmatism is the way to get started, not multifocal IOL implantation.

Toric IOLs have minimal downsides and fewer exclusions compared with multifocal IOLs. Because multifocal IOLs reduce contrast sensitivity, their use should be avoided in patients with an epiretinal membrane or macular degeneration, and patients with glaucoma should also be given special counseling on this point.⁵ In contrast, individuals with these conditions remain good candidates for a toric IOL.

A toric IOL, however, should not be used in someone with a highly irregular cornea or in a patient who has been wearing rigid gaspermeable (RGP) contact lenses to correct irregular astigmatism because with the cylinder inside the eye, the patient will no longer be able to wear the contact lens.

Patients with a mildly irregular cornea, such as an individual with forme fruste keratoconus whose topography shows a skewed asymmetric cylinder (Figure 1), may be acceptable candidates for a toric IOL. The main challenge surgeons face in this situation is in identifying the steep axis. This is one of the few times when I like to correlate the refractive and topographic axes. When the refractive and topographic axes are similar, I am comfortable with implanting a toric IOL. If there is a lot of discordance, a toric IOL is not a good idea.

Dr Raviv: Patients wearing RGP lenses will have corneal warpage and need to discontinue lens wear until topography stabilizes. I will then offer a toric IOL to a patient with forme fruste keratoconus if the topography shows regular central astigmatism.

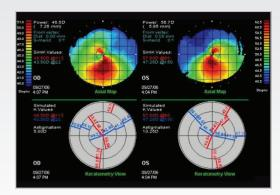

Figure 1. Topography showing a skewed radial axis consistent with keratoconus

Images courtesy of Eric D. Donnenfeld, MD

Dr Hovanesian: If the astigmatism is regular 1 to 2 mm centrally, then you have a reasonable idea of what to correct. It is important, however, to consider that quality of vision may be suboptimal if there is irregular astigmatism in the overall corneal shape. A patient who has been wearing an RGP to correct irregular astigmatism will probably have a better quality of vision postoperatively with continued RGP use than with a toric IOL. Thorough counseling on the outcomes is necessary in these situations for patients to make an informed decision.

Dr Donnenfeld: Unlike patients with mildly irregular corneas, those with significant keratoconus or pellucid marginal degeneration (PMD) are often poor candidates for a toric IOL. Keratoconus may be identified on topography by an asymmetric bow tie with a skewed radial axis, and the keratoconus indices will support the diagnosis. A "crab claw" or "lobster claw" pattern on topography that shows inferior steepening is diagnostic for PMD (Figure 2). The astigmatism, however, may appear to be regular if the inferior portion of the image is cut off.

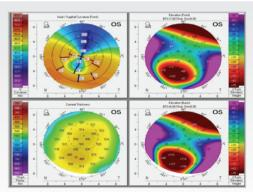

Figure 2. Pellucid marginal degeneration with a "crab claw" deformity *Images courtesy of Eric D. Donnenfeld, MD*

I do preoperative topography in all patients with cataracts. Aside from having patients discontinue contact lens wear, what other issues should be considered for getting an accurate map?

Dr Hovanesian: I have the technician make sure the pupil is centered on the topography map. If it is not, the patient was probably not fixating well, and the imaging should be repeated. An eye with regular astigmatism may show a crab claw pattern with inferior steepening on topography if the patient is in downgaze rather than fixating centrally.

Dr Weinstock: The topography should be done before placing any drops in the eye because they may affect the regularity of the tear film and therefore the cylinder measurement and quality of the test.

Dr Raviv: Speaking as a corneal specialist, I agree that it is important to get topography preoperatively in all refractive cataract surgery patients because occult conditions, such as forme fruste keratoconus, need to be identified. Furthermore, ocular surface disease, which is common in cataract surgery patients, can be characterized on topography and ideally must be treated first.

Dr Donnenfeld: In planning for toric IOL surgery, we identify the astigmatism, determine its magnitude and the steep axis, and then use a toric IOL calculator for power determination. All toric IOL manufacturers have online calculators, but I like to use Graham Barrett's tool (http://www.ascrs.org/barrett-toric-calculator).

Is there any particular instrument reading that you rely on most for the astigmatism measurements you use?

Dr Weinstock: I look at all of the data, and if one measurement is an outlier, I might repeat the test. I will not implant a toric IOL unless the measurements from at least 2 different biometry devices agree on the cylinder axis and magnitude. Preoperatively, I obtain measurements with an optical biometer, a manual keratometer, and 2 topographers: the dual Scheimpflug analyzer and a device combining LED (light-emitting diode) imaging with second Purkinje imaging technology. During surgery, I use intraoperative aberrometry and computer-guided 3-dimensional software for checking IOL power and guiding toric IOL alignment.

Dr Raviv: I also look for concordance on anterior keratometry among the K values from autorefraction, optical biometry, and topography. I have been relying on a new topographer that uses LED imaging combined with second Purkinje imaging technology because it measures total cornea astigmatism, which is the sum of anterior and posterior corneal astigmatism, rather than just anterior astigmatism. Intraoperative aberrometry is a critical tool for me as well.

Dr Hovanesian: I think the optical biometry instruments give more reliable readings for astigmatism magnitude than the topography sim K values. The sim K values can be very misleading because they are based on just 2 of 6000 points in the topography.

Dr Donnenfeld: I rely most on the optical biometry measurements, and I think both of the 2 commercially available devices give very accurate information. When in doubt about the axis, I take a straight ruler and put it through the topography to find the steep axis. I recommend against using sim K information from devices that derive topography through keratometric reconstruction.

For accuracy in toric IOL power calculations, it is also essential to account for surgically induced astigmatism (SIA). SIA can be significant, shifting the axis 15° to 20°, and we know that with 10° of misalignment, a toric IOL loses 33% of its cylinder-correcting effect.⁶

Dr Weinstock: I recommend surgeons use Warren Hill's online calculator to determine their SIA (http://www.doctor-hill.com/physicians/sia_calculator.htm). They will need to input astigmatism change data from at least 10 routine cases done without astigmatic correction. The change for each case is calculated using the anterior topography maps from baseline and 3 to 4 weeks after surgery.

Dr Donnenfeld: Dr Raviv already mentioned measurement of posterior corneal astigmatism. Work by Koch and colleagues has shown that failing to account for posterior corneal astigmatism can affect outcomes of toric IOL procedures.^{7,8}

In the future, we will have more technology for measuring posterior corneal astigmatism. For now, surgeons planning toric IOL surgery can try to account for posterior corneal astigmatism and an age-related shift in the

steep anterior corneal meridian by overcorrecting ATR astigmatism and undercorrecting with-the-rule (WTR) astigmatism.⁸ As a general rule, considering that the net effect of posterior corneal astigmatism is ATR in the vast majority of eyes and averages approximately 0.3 D, surgeons can aim to leave patients with 0.25 to 0.5 D WTR astigmatism.^{7,8}

Dr Raviv: The Barrett toric IOL calculator nicely estimates for posterior corneal astigmatism for those who do not have access to posterior corneal measurements.

Now that we recognize the contribution of posterior corneal astigmatism to total corneal astigmatism, I think it is also important to revisit the conventional advice to forget refractive astigmatism when planning astigmatic correction. For example, if I see someone whose glasses have 2.25 D cylinder ATR correction, but the topography shows a 0.8 D cylinder, I am going to suspect the patient has a higher than average ATR contribution from posterior corneal astigmatism. In such a case, I would plan to use a toric IOL with a higher cylinder power than what the topography shows, but I would bring a few toric IOLs with different powers into the operating room and check the aphakic refraction with intraoperative aberrometry.

Dr Hovanesian: Intraoperative aberrometry is useful in a case like that. Otherwise, you have to make a judgment call, and I think there is no pat answer for how much you can fudge the calculation.

Dr Donnenfeld: Toric IOLs should be aligned on the keratometric steep axis, which has historically been identified by marking the eye preoperatively with a gentian violet pen. Intraoperative image guidance systems currently available from several manufacturers allow for much greater precision in IOL alignment and better refractive outcomes.

CASE 2: OPTIMIZING THE OCULAR SURFACE

A retired, 67-year-old physician with a history of atopy presents for further management 6 months after cataract surgery with toric IOL implantation in his right eye. He was formerly a -10 D myope.

Findings on examination are corneal astigmatism 3.25 D at 12, uncorrected visual acuity 20/200 and 20/70 with pinhole, BCVA 20/30, and refraction -1.75 \pm 3.50 \times 5.

His topographic map and an image from the slit lamp after fluorescein dye instillation appear in Figure 3. Dilated examination shows no problem with toric IOL rotation.

Dr Donnenfeld: On the basis of assessment of the topography alone, the differential diagnosis for this patient could include dry eye, epithelial basement membrane dystrophy, or Salzmann's nodular corneal degeneration. A detailed slit-lamp examination is needed to understand the cause of the topographic pattern, and ocular surface staining indicates the presence of moderately severe dry eye. With worse dry eye, the

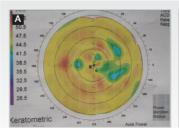

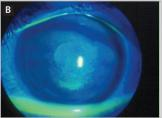

Figure 3. Irregular topography in a patient with dry eye disease **(A)**. Fluorescein shows central corneal staining **(B)**.

Images courtesy of Eric D. Donnenfeld, MD

topography map would also show white areas of dropout where information could not be captured.

Dry eye is common in the cataract surgery population. When present preoperatively, dry eye can affect the reliability of keratometry measurements used for IOL power calculations. Dry eye after surgery will limit optimal vision. Therefore, it is important to identify and manage dry eye prior to and after cataract surgery.

Keep in mind when evaluating patients for dry eye that ocular allergy is also common, should be controlled prior to cataract surgery, and may coexist with dry eye, but the 2 conditions share overlapping signs and symptoms. A point-of-care test is now available to help ophthalmologists diagnose ocular allergy.¹⁰

Dr Weinstock: This test is a noninvasive skin test. A technician can administer it in 2 minutes, and the results are available in 20 minutes. Each kit includes a regionally specific panel of 60 allergens. The test is usually covered by the patient's insurance.

On the basis of the results, ophthalmologists can establish the diagnosis of ocular allergy, and I find it is useful for determining the best treatment and counseling patients on specific strategies for allergen avoidance. I believe patients feel empowered by knowing what they are allergic to and are glad to have a more definitive understanding of their condition and symptoms.

Dr Donnenfeld: Knowing the etiology of the ocular allergy is very helpful for individualizing the treatment strategy. For example, if I am prescribing a once-daily dual-acting antihistamine/mast cell stabilizer for allergic conjunctivitis, I tell patients to use the medication at bedtime if they are allergic to dust mites and in the morning before they go outside if they have seasonal allergies. The skin test has a positive histamine control. If a patient does not respond to the histamine challenge, the test results are not valid and whatever allergy the patient has will not respond to an antihistamine.

Ophthalmologists should be aggressive about diagnosing dry eye as well. In our practice, we use a modified version of the Ocular Surface Disease Index that patients fill out at their first visit. A technician reviews the questionnaire, and if the responses raise suspicion of dry eye, the patient will have additional testing, including measurement of tear film osmolarity, assay of matrix metalloproteinase-9 (MMP-9), and meibomian gland imaging. Having this information available by the time I see the patient saves time and helps me make an accurate diagnosis and decide on appropriate treatment.

We also evaluate patients for Sjögren syndrome, when indicated, according to the history and clinical findings, such as a younger patient who has severe staining, highly elevated osmolarity, and a positive MMP-9 test. Now we are using a test that measures 3 novel biomarkers in addition to the 4 traditional ones because there is some evidence that it may detect Sjögren syndrome earlier than other screens and with greater accuracy. 11,12 Patients with Sjögren syndrome should be referred to a rheumatologist. They often need systemic treatment, and early diagnosis can change their prognosis and even be lifesaving.

Dr Hovanesian, what is your approach for diagnosing dry eye?

Dr Hovanesian: Asking questions to get a good history is very important because patients may not spontaneously report symptoms if they are not their chief complaint. We do conventional studies, including a careful slit-lamp examination, and sometimes tear breakup time. In addition, it may be worthwhile to measure tear film osmolarity. Of course, we get topography in all cataract and refractive surgery patients.

Dr Donnenfeld: Treatment for dry eye should take into account the type of disease: aqueous deficiency, evaporative, or mixed. I would use artificial tears and topical cyclosporine in a patient who has aqueous-deficiency disease, and include a short course of a topical corticosteroid as induction

therapy because it will mitigate the burning and stinging that can occur with cyclosporine and hasten improvement of the ocular surface. 13,14

I think punctal occlusion is underused for the management of aqueousdeficiency dry eye. Dr Hovanesian, what role does it have in your practice?

Dr Hovanesian: We use it often, although it is important to control inflammation first so that the ocular surface is not exposed to a tear film full of proinflammatory mediators.

Dr Donnenfeld: Most patients with dry eye have some component of meibomian gland dysfunction (MGD), either by itself or combined with aqueous deficiency.¹⁵ Treatment for MGD includes lid hygiene with hot compresses and/or lid scrubs and increased intake of omega-3 fatty acids.^{16,17} Topical azithromycin can also have a role as well as a short course of a topical corticosteroid for inflammation, whereas for more moderate-to-severe MGD, oral doxycycline is useful because it has anti-inflammatory effects and inhibits lipase activity and MMPs.¹⁷

In our practice, we are also treating MGD by relieving meibomian gland obstruction with a device that delivers thermal pulsation therapy.

Dr Raviv: Using meibography, we are identifying meibomian gland dropout in some very young patients — people who are just in their 20s or 30s (Figure 4). The dropout indicates obstructive disease and is something I could not detect with only a clinical examination. I think thermal pulsation therapy has a valuable role in the management of these patients.

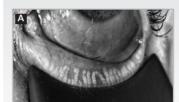

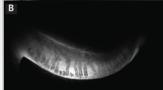

Figure 4. Direct **(A)** and transilluminated **(B)** meibography helps visualize truncated and atrophied glands indicative of obstructive MGD *Image courtesy of Tal Raviv, MD, FACS*

Dr Weinstock: I agree that meibomian gland imaging is a helpful diagnostic adjunct because it can identify obstructive MGD before a patient becomes symptomatic. In that regard, I think we need to start thinking about dry eye management in the same way we think about glaucoma. Dry eye, like glaucoma, may be asymptomatic early on, but it can be a chronic, progressive disease, leading to severe symptoms and tissue damage. Early treatment initiation is critical because it can arrest that process.

Dr Donnenfeld: Considering that dry eye can affect postoperative vision, surgeons can try to minimize the risk by choosing techniques that limit damage to the corneal nerve plexus. ¹⁸ These strategies would include minimizing the size of a clear corneal incision or considering a scleral tunnel incision in patients with more severe dry eye as well as correcting astigmatism with a toric IOL rather than arcuate or limbal relaxing incisions.

Returning to our case, assuming it is determined that the patient's refractive error was explained by significant postoperative rotation of the toric IOL, how would you address this problem?

Dr Hovanesian: The patient needs to be taken back to the operating room for lens rotation, and this is best done as early as possible after the primary procedure. The Toric Results Analyzer developed by David Hardten, MD, and John Berdahl, MD, is a helpful tool for evaluating toric IOL misalignment (http://www.astigmatismfix.com).

After the rotation, I recommend sealing the incision with either a suture or hydrogel ocular sealant because incision leakage can lead to anterior chamber instability and movement of the IOL. Suturing the incision or

using a sealant is also something to consider in the primary procedure. In a study investigating the hydrogel ocular sealant, we found by Seidel testing that approximately half of the incisions considered by the surgeons to be intact after stromal hydration would actually leak.¹⁹

Dr Raviv: I like intraoperative aberrometry to guide rotation and verify the refractive result when repositioning a toric IOL.

In my opinion, the capsule tension ring (CTR) designed by Bonnie Henderson, MD, is something surgeons might consider placing when repositioning a toric IOL. I think this device may particularly help limit IOL rotation because it features indentations around its circumference that may enable haptic capture.

Dr Weinstock: In cases in which a CTR is placed during the primary procedure before complete cataract and cortex removal, this particular ring is advantageous in that it does not completely trap the cortex, unlike some earlier-generation rings.²⁰

CASE 3: INFECTION AND INFLAMMATION CONTROL

A 64-year-old man who works as a hospital orderly presents with a cataract in his right eye. BCVA is 20/100, and he is a -7.5 D myope. He lost his left eye because of endophthalmitis. He is currently on tamsulosin.

Dr Donnenfeld: Preventing endophthalmitis is critical in this monocular patient. In the United States, most cataract surgeons are using a topical fluoroquinolone for infection prophylaxis.²¹ A 2015 paper reviewing Medicare beneficiaries with postcataract surgery endophthalmitis found that coagulase-negative *Staphylococcus*, followed by *Staphylococcus aureus*, was the most common pathogen isolated in culture-positive cases.²² Antimicrobial activity against methicillin-resistant species is relevant, considering data from a multicenter study documenting ocular surface/periocular colonization with methicillin-resistant staphylococci in 39.3% of 399 patients presenting for cataract surgery.²³

The most recent data from the ARMOR surveillance study published in 2015 show resistance among methicillin-resistant staphylococci isolates was high for fluoroquinolones, azithromycin, and tobramycin. 24 Among the fluoroquinolones, besifloxacin had the lowest minimum inhibitory concentration that inhibits the growth of 90% of indicated isolates (MIC₉₀) values for methicillin-resistant coagulase-negative staphylococci and methicillin-resistant S aureus (Table 1). 24

Table 1. ARMOR Surveillance MIC₉₀ Values²⁴

Antibiotic	MIC ₉₀ , μg/mL							
	MSSA	MRSA	MSCoNS	MRCoNS				
Vancomycin	1	1	2	2				
Besifloxacin	0.25	2	0.25	4				
Gatifloxacin	2	16	2	32				
Moxifloxacin	1	16	1	32				
Ciprofloxacin	8	256	8	64				
Tobramycin	1	> 256	4	16				
Azithromycin	> 512	> 512	> 512	> 512				

Abbreviations: MIC₉₀, minimum inhibitory concentration that inhibits the growth of 90% of indicated isolates; MRCoNS, methicillin-resistant coagulase-negative staphylococci; MRSA, methicillin-resistant *Staphylococcus aureus*; MSCoNS, methicillin-susceptible coagulase-negative staphylococci.

Other than choosing a topical antibiotic according to its potency against common endophthalmitis pathogens, surgeons can consider other steps to reduce the risk of this sight-threatening infection (Table 2).

Table 2. Steps to Reduce the Risk of Endophthalmitis

Prepare the eye with povidone-iodine²⁵

Select a topical antibiotic with activity against common pathogens

Inject an intracameral antibiotic at the end of the case

Cefuroxime, moxifloxacin, or vancomycin

Assure incision integrity

- Careful construction
- · Place a suture or sealant

Reduce the risk of vitreous loss

Avoid intraoperative miosis

First, good evidence supports the efficacy of intracameral antibiotics, including cefuroxime, moxifloxacin, and vancomycin.²⁶⁻²⁸ A guideline issued by the European Society of Cataract & Refractive Surgeons (ESCRS) recommended the use of intracameral cefuroxime for endophthalmitis prevention, taking into account results from the ESCRS prospective randomized study and other data.²⁹ The ESCRS guideline panel acknowledged, however, weaker evidence for a benefit of cefuroxime against coagulase-negative staphylococcal endophthalmitis than against streptococcal infection, and cefuroxime is not effective against methicillinresistant S aureus. 29,30 Currently, an intracameral cefuroxime product is commercially available in Europe. In the United States, no commercially available antibiotics are approved for intracameral use. Although information in the peer-reviewed literature generally supports the safety of using intracameral cephalosporins, vancomycin, and moxifloxacin, there is the potential for dosing errors and compounding risks.³¹ In addition, a possible association between intracameral vancomycin use and the development of retinal vasculitis has been reported.32,33

Dr Weinstock: Some surgeons in the United States are performing "dropless" cataract surgery for endophthalmitis prophylaxis and inflammation control using a preparation supplied by a compounding pharmacy that is injected into the vitreous humor.³⁴ Available formulations contain either moxifloxacin plus triamcinolone or those agents combined with vancomycin.

The peer-reviewed literature has no reports about the dropless approach for endophthalmitis, although an editorial pointed out a number of potential downsides.³⁴ Concerns that would be relevant to this particular approach relate to compounding risks, the unknown duration of antimicrobial coverage, the potential for intravitreal triamcinolone to induce ocular hypertension, and iatrogenic complications, including vitreous hemorrhage and retinal detachment.

I believe there is a learning curve for becoming skilled with the injection technique and a need for evidence on the efficacy and safety of dropless cataract surgery. Nevertheless, I think it is a reasonable option in situations in which there is concern about patient compliance with topical medications after surgery, such as for people residing in assisted-living facilities or patients with severe arthritis.

Dr Donnenfeld: Assuring incision integrity postoperatively is another important step for endophthalmitis prophylaxis, considering that incision leakage is associated with a 44-fold increased risk of this complication.³⁵

I believe that use of a femtosecond laser increases the consistency of constructing a self-sealing surgical incision. Recently, I have been using the laser to make an incision with a tunnel length of 1.2 mm, instead of 1.8 mm, and a 120° side cut angle, which basically creates a tongue and



Femtosecond Laser-Assisted Cataract Surgery

Dr Donnenfeld: Cataract surgeons who believe there is no need for a femtosecond laser say they can do all of the same steps manually. Intrastromal incisions for reference marks or astigmatism correction, however, are exceptions.

Dr Weinstock, do you see advantages for FLACS?

Dr Weinstock: In my opinion, and because I see a lot of dense cataracts in my practice, lens fragmentation is probably where the laser has its greatest benefit for improving efficacy and safety.

Dr Raviv: I agree that pretreating the lens with the laser makes a difference for facilitating lens removal. I like to use the analogy of trying to cut butter that has been softened in the microwave rather than taken from the freezer. Removing the softened nucleus reduces the need for ultrasound energy.¹

However, cortex removal is a little more challenging in a femtosecond laser-assisted case. To protect the capsule, I always use a disposable silicone-tipped irrigation and aspiration.

Dr Hovanesian: There are reports that laser capsulotomy is associated with a higher rate of anterior capsule tears relative to conventional surgery.²⁻⁴ However, that was early on, and low anterior capsule tear rates using platforms with newer software and after surgeons overcome the learning curve have been reported.^{5,6}

Dr Donnenfeld: I had a few anterior capsular tears during my early experience, but I was making capsulotomies that were just 4.5 or 4.6 mm in diameter, and I think having such a small opening created a situation in which there was increased pressure on the anterior capsule during the surgery. I have not had any anterior capsule tears since I have gone to a 5.3-mm capsulotomy. I perform a 4-quadrant cracking technique, and I recommend making a 5.5- or 5.7-mm capsulotomy to surgeons using a flip technique.

References

- Conrad-Hengerer I, Hengerer FH, Schultz T, Dick HB. Effect of femtosecond laser fragmentation on effective phacoemulsification time in cataract surgery. J Refract Surg. 2012;28(12):879-883.
- 2. Abell RG, Darian-Smith E, Kan JB, Allen PL, Ewe SY, Vote BJ. Femtosecond laser-assisted cataract surgery versus standard phacoemulsification cataract surgery: outcomes and safety in more than 4000 cases at a single center. *J Cataract Refract Surg.* 2015;41(1):47-52.
- 3. Abell RG, Davies PE, Phelan D, Goemann K, McPherson ZE, Vote BJ. Anterior capsulotomy integrity after femtosecond laser-assisted cataract surgery. *Ophthalmology*. 2014;121(1):17-24.
- Quiñones A, Gleitsmann K, Freeman M, et al. Benefits and Harms of Femtosecond Laser Assisted Cataract Surgery: A Systematic Review. Washington, DC: Department of Veterans Affairs; 2013.
- Roberts TV, Lawless M, Bali SJ, Hodge C, Sutton G. Surgical outcomes and safety of femtosecond laser cataract surgery: a prospective study of 1500 consecutive cases. *Ophthalmology*. 2013;120(2):227-233.
- Day AC, Gartry DS, Maurino V, Allan BD, Stevens JD. Efficacy of anterior capsulotomy creation in femtosecond laser-assisted cataract surgery. J Cataract Refract Surg. 2014;40(12):2031-2034.

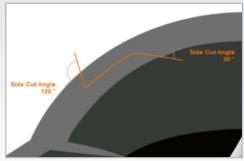

Figure 5. Planning diagram of a reverse side cut incision with the femtosecond laser

Image courtesy of Eric D. Donnenfeld, MD

groove architecture (Figure 5). I find that the incision seals beautifully with hydration. In addition, the configuration of this incision eliminates instrument oarlocking, and its small size makes complete subincisional cortex removal easier.

Five femtosecond laser systems can now be used in cataract surgery for capsulotomy and lens fragmentation and to make the cataract surgery and astigmatic incisions. Whether FLACS has benefits compared with conventional cataract surgery remains a controversial topic *Isee Sidebar: Femtosecond Laser-Assisted Cataract Surgeryl*.

Dr Hovanesian: The hydrogel incision sealant is another option for achieving incision integrity. It is simple to use, and I think it takes less time than suturing. Furthermore, the US Food and Drug Administration (FDA) study of the hydrogel incision sealant showed it was more effective than a suture for preventing postoperative fluid egress.¹⁹

In addition to reducing the risk of endophthalmitis, ensuring incision integrity may also lead to better refractive results, considering that incision leakage allows for forward vaulting of the IOL. We found a 0.5 D myopic shift in refraction after surgery in eyes with a leaking incision.³⁶

Dr Donnenfeld: Vitreous loss is another leading risk factor for endophthalmitis, and intraoperative miosis is associated with an increased risk for vitreous loss.^{35,37,38} Preoperative treatment with a nonsteroidal anti-inflammatory drug (NSAID) can help to maintain pupil dilation while also controlling postoperative pain and inflammation.^{39,40}

Because NSAIDs act by blocking prostaglandin synthesis, which is triggered by surgical trauma, it is important to start the treatment before surgery. In a double-masked prospective study including 100 patients randomized to different regimens for initiating ketorolac, 0.4%, we found the mean pupil constriction was significantly less in eyes pretreated with an NSAID for 3 days compared with those that received no pretreatment or started the NSAID 1 hour or 1 day before surgery (P = .043) (Figure 6).³⁹ Postoperative patient discomfort was significantly reduced by 1- and 3-day pretreatment with the NSAID. Mean anterior chamber inflammatory scores were also significantly lower in the groups treated with ketorolac for 1 day or 3 days preoperatively vs just 1 hour before (P < .001), and a difference favoring the 3-day preoperative regimen vs the 1-day preoperative regimen nearly reached statistical significance (P = .084).

The mydriatic effect of NSAIDs is considered a class effect, although flurbiprofen is the only topical NSAID with an indication for preventing intraoperative miosis.⁴⁰ On the basis of the results of 2 pivotal phase 3 placebo-controlled trials, the FDA has approved an NSAID-containing product for intracameral use for preventing intraoperative miosis and reducing postoperative pain.^{41,42} This product is a fixed combination of ketorolac, 0.3%, and phenylephrine, 1%, which is added to the irrigating solution.⁴¹ Analyses of the safety data in the pivotal trials found no clinically significant differences between the ketorolac, 0.3%/phenylephrine, 1%, and placebo groups.⁴² However, systemic exposure to phenylephrine may potentially elevate blood pressure.⁴¹

Dr Hovanesian: Phenylephrine/ketorolac does not eliminate the need for an NSAID before or after surgery, but I find that it helps reduce postoperative inflammation. Eyes are very quiet the next day.

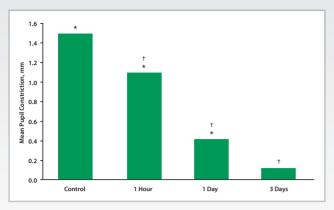

Figure 6. Mean intraoperative pupil constriction was significantly less in all groups receiving preoperative ketorolac, 0.4%, than in the placebo-treated controls ($P \le .002$) and was significantly less with 3 days of ketorolac pretreatment compared with 1 day, 1 hour, or no pretreatment (controls) (P = .043)³⁹

* $P \le .043 \text{ vs } 3 \text{ days}$

 † P ≤ .002 vs control

Dr Donnenfeld: Corticosteroids are also used for controlling inflammation after cataract surgery. Returning to the patient in our case, he is a 64-year-old with high myopia. According to a published retrospective chart review, high myopia and age ≤ 65 years were risk factors for a postoperative steroid response. Among patients with an axial length > 29 mm and aged 40 to 54 years, 35.7% had a significant intraocular pressure (IOP) spike. The study's authors suggested several strategies for controlling inflammation after cataract surgery in patients at high risk for a steroid response, including treating with a topical NSAID alone in the case of uneventful surgery, prescribing a shorter course of a topical corticosteroid, or using loteprednol or fluorometholone because each agent has a reduced potential to raise IOP relative to other corticosteroids.

Summary

Continuing developments in technology and pharmaceuticals are helping cataract surgeons meet or exceed patient expectations for outcomes after cataract surgery. Nevertheless, a comprehensive preoperative evaluation to identify issues that can affect surgical planning and results, thorough patient counseling to set proper expectations, and a meticulous surgical technique are still critical elements for achieving success and satisfying patients. Cataract surgeons should not gamble with their patients' surgical outcomes and can improve the odds for excellent results through a customized approach that takes into account each patient's clinical findings and goals.

▶▶▶ TAKE-HOME POINTS

Residual astigmatism limits optimal visual outcomes after cataract surgery

- New diagnostics are enabling improved assessment of preoperative astigmatism
- Depending on the situation, toric IOLs, LRIs, or femtosecond laser-created intrastromal incisions can be used for intraoperative astigmatic correction

Evaluation and optimization of the tear film and ocular surface is critical prior to cataract surgery

• New objective tests are improving diagnosis of dry eye and ocular allergy and enabling individualized patient care

Endophthalmitis remains the most dreaded complication of cataract surgery

- When choosing a topical antimicrobial agent for prophylaxis, surgeons should consider its activity against the most common pathogens
- Other strategies for reducing endophthalmitis risk include avoiding vitreous loss, using intracameral antibiotics, and avoiding incision leaks through good construction and use of a suture or wound sealant, as needed

Appropriate use of NSAIDs helps to deliver optimal results

 NSAIDs maximize and maintain pupillary dilation, improve postoperative comfort, and hasten visual recovery by reducing inflammation

Corticosteroids can be important for controlling ocular surface inflammation before cataract surgery and for controlling inflammation after cataract surgery

 Selection of a particular regimen should be based on understanding the differences in the potency and safety profiles of available corticosteroids and the patient's risk for a steroid response



References

- 1. Pepose JS. Havashidea J. Hovanesian J. et al. Safety and effectiveness of a new toric presbyopia-correcting posterior chamber silicone intraocular lens. J Cataract Refract Surg. 2015;41(2):295-305.
- 2. Day AC, Lau NM, Stevens JD. Nonpenetrating femtosecond laser intrastromal astigmatic keratotomy in eyes having cataract surgery. J Cataract Refract Surg. 2016;42(1):102-109
- 3. Lehmann RP, Houtman DM. Visual performance in cataract patients with low levels of postoperative astigmatism: full correction versus spherical equivalent correction. Clin Ophthalmol. 2012;6:333-338.
- 4. Kessel L, Andresen J, Tendal B, Erngaard D, Flesner P, Hjortdal J. Toric intraocular lenses in the correction of astigmatism during cataract surgery: a systematic review and meta-analysis. Ophthalmology. 2016;123(2):275-286.
- 5. Braga-Mele R, Chang D, Dewey S, et al; ASCRS Cataract Clinical Committee. Multifocal intraocular lenses: relative indications and contraindications for implantation. J Cataract Refract Surg. 2014;40(2):313-322.
- 6. Vale C, Menezes C, Firmino-Machado J, et al. Astigmatism management in cataract surgery with Precizon® toric intraocular lens: a prospective study. Clin Ophthalmol. 2016:10:151-159.
- 7. Koch DD, Ali SF, Weikert MP, Shirayama M, Jenkins R, Wang L. Contribution of posterior corneal astigmatism to total corneal astigmatism. J Cataract Refract Surg. 2012;38(12):2080-2087.
- 8. Koch DD, Jenkins RB, Weikert MP, Yeu E, Wang L. Correcting astigmatism with toric intraocular lenses: effect of posterior corneal astigmatism. J Cataract Refract Surg. 2013;39(12):1803-1809.
- 9. Epitropoulos AT, Matossian C, Berdy GJ, Malhotra RP, Potvin R. Effect of tear osmolarity on repeatability of keratometry for cataract surgery planning. J Cataract Refract Surg. 2015;41(8):1672-1677.
- 10. Desai NR, Weinstock RJ. A new take on allergy diagnostics & treatment. Rev Ophthalmol. http://www.reviewofophthalmology.com/content/i/2802/c/47565. Published April 2, 2014. Accessed April 12, 2016.
- 11. Beckman KA. Detection of early markers for Sjögren syndrome in dry eye patients. Cornea. 2014;33(12):1262-1264.
- 12. Shen L, Suresh L, Lindemann M, et al. Novel autoantibodies in Sjögren's syndrome. Clin Immunol. 2012;145(3):251-255.
- 13. Byun YJ, Kim TI, Kwon SM, et al. Efficacy of combined 0.05% cyclosporine and 1% methylprednisolone treatment for chronic dry eye. Cornea. 2012;31(5):
- 14. Sheppard JD, Donnenfeld ED, Holland EJ, et al. Effect of loteprednol etabonate 0.5% on initiation of dry eye treatment with topical cyclosporine 0.05%. Eye Contact Lens. 2014;40(5):289-296.
- 15. Lemp MA, Crews LA, Bron AJ, Foulks GN, Sullivan BD. Distribution of aqueousdeficient and evaporative dry eye in a clinic-based patient cohort: a retrospective study. Cornea. 2012;31(5):472-478.
- 16. Geerling G, Tauber J, Baudouin C, et al. The international workshop on meibomian gland dysfunction: report of the subcommittee on management and treatment of meibomian gland dysfunction. Invest Ophthalmol Vis Sci. 2011;52(4):2050-2064.
- 17. Behrens A. Dovle JJ. Stern L. et al: Dysfunctional Tear Syndrome Study Group. Dysfunctional tear syndrome: a Delphi approach to treatment recommendations. Cornea. 2006;25(8):900-907.
- 18. St. Clair R, Lai EC, Starr CE. Cataract surgery in the dry eye patient. In: Chakrabarti A, ed. Cataract Surgery in Diseased Eyes. New Delhi, India: Jaypee Brothers Medical Publishers Ltd; 2014.
- 19. Masket S, Hovanesian JA, Levenson J, et al. Hydrogel sealant versus sutures to prevent fluid egress after cataract surgery. J Cataract Refract Surg. 2014;40(12):2057-2066.
- 20. Henderson BA, Kim JY. Modified capsular tension ring for cortical removal after implantation. J Cataract Refract Surg. 2007;33(10):1688-1690
- 21. Chang DF, Braga-Mele R, Henderson BA, Mamalis N, Vasavada A; ASCRS Cataract Clinical Committee. Antibiotic prophylaxis of postoperative endophthalmitis after cataract surgery: results of the 2014 ASCRS member survey. J Cataract Refract Surg. 2015;41(6):1300-1305.
- 22. Gower EW, Keay LJ, Stare DE, et al. Characteristics of endophthalmitis after cataract surgery in the United States Medicare population. Ophthalmology. 2015;122(8):1625-1632.

- 23. Olson R. Donnenfeld E. Bucci FA Jr. et al. Methicillin resistance of Staphylococcus species among health care and nonhealth care workers undergoing cataract surgery. Clin Ophthalmol. 2010;4:1505-1514.
- 24. Asbell PA, Sanfilippo CM, Pillar CM, DeCory HH, Sahm DF, Morris TW. Antibiotic resistance among ocular pathogens in the United States: five-year results from the Antibiotic Resistance Monitoring in Ocular Microorganisms (ARMOR) surveillance study. JAMA Ophthalmol. 2015;133(12):1445-1454.
- 25. Speaker MG, Menikoff JA. Prophylaxis of endophthalmitis with topical povidone-iodine. Ophthalmology. 1991;98(12):1769-1775.
- 26. Endophthalmitis Study Group, European Society of Cataract & Refractive Surgeons. Prophylaxis of postoperative endophthalmitis following cataract surgery: results of the ESCRS multicenter study and identification of risk factors. J Cataract Refract Surg. 2007;33(6):978-988.
- 27. Matsuura K, Miyoshi T, Suto C, Akura J, Inoue Y. Efficacy and safety of prophylactic intracameral moxifloxacin injection in Japan. J Cataract Refract Surg. 2013:39(11):1702-1706.
- 28. Shorstein NH, Winthrop KL, Herrinton LJ. Decreased postoperative endophthalmitis rate after institution of intracameral antibiotics in a northern California eye department. J Cataract Refract Surg. 2013;39(1):8-14.
- 29. Barry P, Behrens-Baumann W, Pleyer U, Seal D, eds. ESCRS Guidelines on Prevention, Investigation and Management of Post-operative Endophthalmitis. Version 2. Dublin, Ireland: European Society of Cataract & Refractive Surgeons;
- 30. Mah FS, Davidson R, Holland EJ, et al; ASCRS Cornea Clinical Committee. Current knowledge about and recommendations for ocular methicillin-resistant Staphylococcus aureus. J Cataract Refract Surg. 2014;40(11):1894-1908.
- 31. Braga-Mele R, Chang DF, Henderson BA, Mamalis N, Talley-Rostov A, Vasavada A; ASCRS Clinical Cataract Committee. Intracameral antibiotics: safety, efficacy, and preparation. J Cataract Refract Surg. 2014;40(12):2134-2142.
- 32. Witkin AJ, Shah AR, Engstrom RE, et al. Postoperative hemorrhagic occlusive retinal vasculitis: expanding the clinical spectrum and possible association with vancomycin. Ophthalmology. 2015;122(7):1438-1451.
- 33. Lenci LT, Chin EK, Carter C, Russell SR, Almeida DR. Ischemic retinal vasculitis associated with cataract surgery and intracameral vancomycin. Case Rep Ophthalmol Med. 2015;2015:683194.
- 34. Stringham JD, Flynn HW Jr, Schimel AM, Banta JT. Dropless cataract surgery: what are the potential downsides? Am J Ophthalmol. 2016;164:viii-x.
- 35. Wallin T, Parker J, Jin Y, Kefalopoulos G, Olson RJ. Cohort study of 27 cases of endophthalmitis at a single institution. J Cataract Refract Surg. 2005;31(4): 735-741
- 36. Hovanesian JA. Small wound leaks are associated with myopic surprises in cataract surgery. Poster presented at: American Academy of Ophthalmology 2008; November 8-11, 2008; Atlanta, GA.
- 37. Jabbarvand M, Hashemian H, Khodaparast M, et al. Endophthalmitis occurring after cataract surgery: outcomes of more than 480 000 cataract surgeries, epidemiologic features, and risk factors. Ophthalmology. 2016;123(2):295-301.
- 38. Hashemi H, Seyedian MA, Mohammadpour M. Small pupil and cataract surgery. Curr Opin Ophthalmol. 2015;26(1):3-9.
- 39. Donnenfeld ED, Perry HD, Wittpenn JR, Solomon R, Nattis A, Chou T. Preoperative ketorolac tromethamine 0.4% in phacoemulsification outcomes: pharmacokinetic-response curve. J Cataract Refract Surg. 2006;32(9): 1474-1482
- 40. Kim SJ, Flach AJ, Jampol LM. Nonsteroidal anti-inflammatory drugs in ophthalmology. Surv Ophthalmol. 2010;55(2):108-133.
- 41. Omidria [package insert]. Seattle, WA: Omeros Corporation; 2015.
- 42. Hovanesian JA, Sheppard JD, Trattler WB, et al. Intracameral phenylephrine and ketorolac during cataract surgery to maintain intraoperative mydriasis and reduce postoperative ocular pain: integrated results from 2 pivotal phase 3 studies. J Cataract Refract Surg. 2015;41(10):2060-2068.
- 43. Chang DF, Tan JJ, Tripodis Y. Risk factors for steroid response among cataract patients. J Cataract Refract Surg. 2011;37(4):675-681.



▶ ▶ For instant processing, complete the CME Post Test online



http://www.tinyurl.com/improvingyourodds

CME Post Test Questions

To obtain *AMA PRA Category 1 Credit*™ for this activity, complete the CME Post Test by writing the best answer to each question in the Answer Box located on the Activity Evaluation/Credit Request form on the following page. Alternatively, you can complete the CME Post Test online at **http://www.tinyurl.com/improvingyourodds**.

See detailed instructions at **To Obtain AMA PRA Category 1 Credit**™ on page 3.

- 1. Which finding makes a patient a poor candidate for a toric IOL?
 - A. Glaucoma
 - B. Macular degeneration
 - C. RGP contact lens wearer
 - D. All the above
- 2. On what steep axis do you align a toric IOL?
 - A. Refractive
 - B. Topographic
 - C. Keratometric
 - D. None of the above
- 3. A cataract surgery patient with myopic astigmatism is interested in a toric IOL. On topography, he has a 1.25 D ATR cylinder. His glasses have a 2.25 D ATR cylinder. What would you do?
 - A. Disregard the refractive astigmatism, knowing his glasses are a few years old
 - B. Repeat the topography
 - C. Plan to use a toric IOL with a lower power cylinder than what his topography shows, assuming he has greater than average posterior cornea WTR astigmatism
 - D. B and C
- 4. A patient presents with complaints of decreased and fluctuating vision. On examination, he has 2+ NS cataracts OU, his topography shows small areas of dropout, and he is found to have moderate MGD. He is anxious to proceed with surgery. What would you do?
 - A. Plan surgery and recommend he start using artificial tears as needed
 - B. Recommend surgery with intraoperative aberrometry to check IOL power
 - C. Treat the MGD and bring the patient back for another preoperative evaluation
 - D. Place artificial tears in the eyes before repeating topography and schedule surgery
- 5. When would oral doxycycline be considered for treating MGD?
 - A. In a patient with moderate or worse MGD severity
 - B. Only if the lid margin disease is associated with acne rosacea
 - C. Only if the MGD is Demodex-related
 - D. Only if the patient also has inflammation from an autoimmune aqueous-deficient dry eye condition

- 6. In a paper published in 2015, what was the most common pathogen found in postcataract surgery endophthalmitis cases among Medicare beneficiaries?
 - A. Coagulase-negative Staphylococcus
 - B. Methicillin-resistant S aureus
 - C. Methicillin-sensitive S aureus
 - D. Propionibacterium acnes
- 7. According to data from the ARMOR surveillance study published in 2015, which fluoroquinolone had the lowest MIC₉₀ value (greatest potency) against methicillin-resistant *S aureus*?
 - A. Besifloxacin
 - B. Gatifloxacin
 - C. Moxifloxacin
 - D. Ofloxacin
- 8. Why might you consider starting a topical NSAID 3 days prior to cataract surgery rather than waiting until after surgery?
 - A. If the patient will be using a generic product
 - B. To reduce intraoperative miosis
 - C. If the patient has inflammation from ocular surface disease
 - D. In no case because it is off-label
- 9. A new fixed combination of ketorolac, 0.3%/phenylephrine, 0.1%:
 - A. Is indicated for preventing intraoperative miosis and reducing postoperative pain
 - B. Is indicated for preventing intraoperative miosis and reducing postoperative pain and inflammation
 - C. Is indicated for preventing intraoperative miosis and reducing postoperative pain and cystoid macular edema
 - D. Should be applied every 15 minutes preoperatively, starting 1 hour before surgery
- 10. Compared with cataract surgery performed using conventional techniques, cataract surgery using the femtosecond laser is associated with:
 - A. Higher posterior capsule tear rates when the laser is used for lens fragmentation
 - B. Less intraoperative miosis
 - C. Less ultrasound energy use
 - D. Reduced risk of endophthalmitis

Activity Evaluation/Credit Request

Improving Your Odds for Excellent Cataract and Refractive Outcomes

Case Discussions From a Day in the Life of an Ophthalmic Surgeon

Proceedings from a CME Symposium During AAO 2015

To receive *AMA PRA Category 1 Credit*™, you must complete this **Evaluation** form and the **Post Test**. Record your answers to the **Post Test** in the **Answer Box** located below. Mail or Fax this completed page to **New York Eye and Ear Infirmary of Mount Sinai**–ICME, 310 East 14th Street, New York, NY 10003 (Fax: 212-353-5703). Your comments help us to determine the extent to which this educational activity has met its stated objectives, assess future educational needs, and create timely and pertinent future activities. Please provide all the requested information below. This ensures that your certificate is filled out correctly and is mailed to the proper address. It also enables us to contact you about future CME activities. Please print clearly or type. Illegible submissions cannot be processed.

PARTICIPANT INFORMATION (Please Print) ☐ Hor	ne 🖵 Office										
Last Name		First Name									
Specialty	Degree 🖵 MD	□ DO □ (DD 🖵 PharmD	□ RPh	□ NP	□ RN	□ PA	□ Ot	her		
Institution											
Street Address											
City	State		ZIP Code			Cou	ntry				
E-mail	Phone			Fax							
Please note: We do not sell or share e-mail address educational activity on your practice.	ses. They are used strictly	y for conduc	ting post-activity	follow-up	surveys	s to asse	ess the i	mpact	of this		
Learner Disclosure: To ensure compliance with the U Infirmary of Mount Sinai Institute for CME requires the CME certificates cannot be awarded unless you an	at you disclose whether o	r not you hav	e any financial, r	eferral, an	d/or oth	er relatio	nship v	ith ou	r institu	tion.	
☐ Yes ☐ No I and/or my family member have a fina patients to it.	ncial relationship with Ne	ew York Eye	and Ear Infirma	ry of Mou	ınt Sina	i and/or	refer M	edicar	e/Medi	caid	
☐ I certify that I have participated in the entire active	vity and claim 1.5 AMA I	PRA Catego	ry 1 Credits™.								
Signature Required				_ Date C	Complet	ted					
OUTCOMES MEASUREMENT											
☐ Yes ☐ No Did you perceive any commercial bi	as in any part of this ac	tivity? IMPC	RTANT! If you a	nswered	"Yes."	we urae	vou to	be sr	ecific		
about where the bias occurred so we can address		-	•			_	-				
Circle the number that best reflects your opinion or 5 = Strongly Agree 4 = Agree 3 = Neutral 2 = D			learning object	ives were	met:						
Upon completion of this activity, I am better able to:											
Manage ocular surface conditions preoperatively		•	•		5	4		3	2	1	
Select appropriate medication regimens for preve undergoing cataract surgery	enting inflammation and ir	nfection in pa	tients		5			3	2	1	
 Demonstrate optimal IOL selection Review the advantages and disadvantages of fer 	ntococond cataract curac	ny toohnolog	v		5 5			3 3	2	1 1	
-	_	_									
Please list one or more things, if any, you learned from	om participating in this ed	ucational act	ivity that you did	not alread	dy know						
As a result of the knowledge gained in this education 4 = definitely will implement changes 3 = likely will						definitel	-	ot mal	ce any	change	
Please describe the change(s) you plan to make:											
3. Related to what you learned in this activity, what bar	riers to implementing the	se changes o	or achieving bette	er patient o	outcome	s do yo	u face?				
4. Please check the Core Competencies (as defined by	the Accreditation Council	for Graduate	Medical Education	on) that we	are enha	inced fo	r you thi	ough r	narticin:	ation	
in this activity. Patient Care	Practice-Based Learning Interpersonal and Comm	and Improv	ement	☐ Profes☐ Syster	sionalis	m	•	ougiii	σαιτισιρι	auon	
5. What other topics would you like to see covered in fu	uture CME programs?										
ADDITIONAL COMMENTS											

10

Original Release: June 1, 2016 Last Review: April 29, 2016

Expiration: June 30, 2017