Q



### • Chlorpromazine (Thorazine)?

- Thiorida; e (Mellaril)
- Tamoxife
- Sildenafil (\agra)
- Cidofovir
- Isotretinoin (λ cutane)
- Rifabutin
- Digitalis

- Blue tinting of vision
- Retinopathy rare at doses <800 mg/d</li>
- Blair Witch cataract
- Iritis, hypotony can develop
- Causes a crystalline retinopathy
- Causes nyctalopia
- Yellow tinting of vision
- Causes uveitis with hypopyon

(Matching! Start with chlorpromazine and work down the list)





### • Chlorpromazine (Thorazine)

- Thioridazine (Mellaril)
- Tamoxifen
- Sildenafil (Viagra)
- Cidofovir
- Isotretinoin (Accutane)
- Rifabutin
- Digitalis

- Blue tinting of vision
- Retinopathy rare at doses <800 mg/d
- Blair Witch cataract
- Iritis, hypotony can develop
- Causes a crystalline retinopathy
- Causes nyctalopia
- Yellow tinting of vision
- Causes uveitis with hypopyon



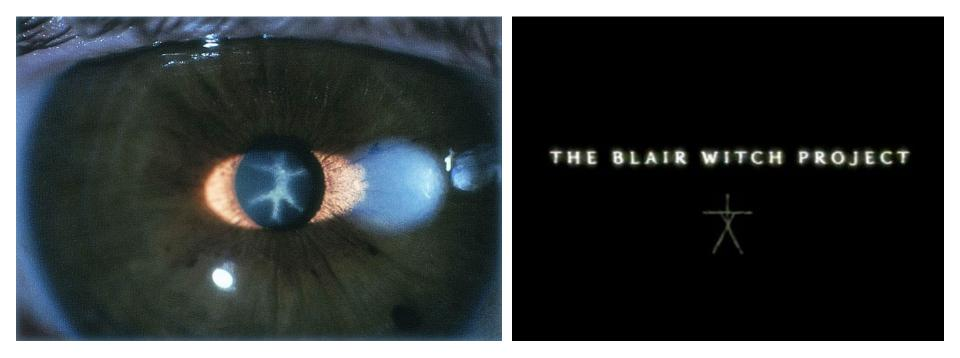

Chlorpromazine: *Blair Witch* cataract

Q



# Chlorpromazine (Thorazine) What class of medicine is chlorpromazine? เป็นเป็น

• Digitalis

- Blue tinting of vision
- Retinopathy rare at doses <800 mg/d
- Blair Witch cataract
- Iritis, hypotony can develop
- Causes a crystalline retinopathy
- Causes nyctalopia
- Yellow tinting of vision
- Causes uveitis with hypopyon





### • Chlorpromazine (Thorazine)

What class of medicine is chlorpromazine?
 It is a phenothiazine

- Digitalis

- Blue tinting of vision
- Retinopathy rare at doses <800 mg/d
- Blair Witch cataract
- Iritis, hypotony can develop
- Causes a crystalline retinopathy
- Causes nyctalopia
- Yellow tinting of vision
- Causes uveitis with hypopyon

Q



# Chlorpromazine (Thorazine) What class of medicine is chlorpromazine? It is a phenothiazine What sort of med are phenothiazines? เป็นเป็น

• Digitalis

- Blue tinting of vision
- Retinopathy rare at doses <800 mg/d
- Blair Witch cataract
- Iritis, hypotony can develop
- Causes a crystalline retinopathy
- Causes nyctalopia
- Yellow tinting of vision
- Causes uveitis with hypopyon





### • Chlorpromazine (Thorazine)

- What class of medicine is chlorpromazine?
   It is a phenothiazine
  - What sort of med are phenothiazines? They are neuroleptics

- Digitalis

- Blue tinting of vision
- Retinopathy rare at doses <800 mg/d
- Blair Witch cataract
- Iritis, hypotony can develop
- Causes a crystalline retinopathy
- Causes nyctalopia
- Yellow tinting of vision
- Causes uveitis with hypopyon



## Chlorpromazine (Thorazine) What class of medicine is chlorpromazine? It is a phenothiazine What sort of median phenothiazines? They are neuroleptics

What sort of drug are neuroleptics?

•	
	NII AUUUU

### • Digitalis

- Blue tinting of vision
- Retinopathy rare at doses <800 mg/d
- Blair Witch cataract
- Iritis, hypotony can develop
- Causes a crystalline retinopathy
- Causes nyctalopia
- Yellow tinting of vision
- Causes uveitis with hypopyon





### • Chlorpromazine (Thorazine)

- What class of medicine is chlorpromazine? It is a phenothiazine
  - What sort of med are phenothiazines? They are neuroleptics

*What sort of drug are neuroleptics?* They are antipsychotics--so-called 'major tranquilizers'

- Digitalis

- Blue tinting of vision
- Retinopathy rare at doses <800 mg/d
- Blair Witch cataract
- Iritis, hypotony can develop
- Causes a crystalline retinopathy
- Causes nyctalopia
- Yellow tinting of vision
- Causes uveitis with hypopyon

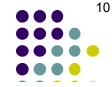

### Chlorpromazine (Thorazine)

- What class of medicine is chlorpromazine? It is a phenothiazine
  - What sort of med are phenothiazines? They are neuroleptics

In addition to cataracts, what ophthalmic effects does high-dose chlorpromazine therapy have?

- เป็นเป็น
- Digitalis

- Blue tinting of vision
- Retinopathy rare at doses <800 mg/d
- Blair Witch cataract
- Iritis, hypotony can develop
- Causes a crystalline retinopathy
- Causes nyctalopia
- Yellow tinting of vision
- Causes uveitis with hypopyon



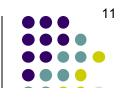

### • Chlorpromazine (Thorazine)

- What class of medicine is chlorpromazine?
   It is a phenothiazine
  - What sort of med are phenothiazines? They are neuroleptics

In addition to cataracts, what ophthalmic effects does high-dose chlorpromazine therapy have? It causes pigmentation of the lids and conj

• Digitalis

- Blue tinting of vision
- Retinopathy rare at doses <800 mg/d
- Blair Witch cataract
- Iritis, hypotony can develop
- Causes a crystalline retinopathy
- Causes nyctalopia
- Yellow tinting of vision
- Causes uveitis with hypopyon

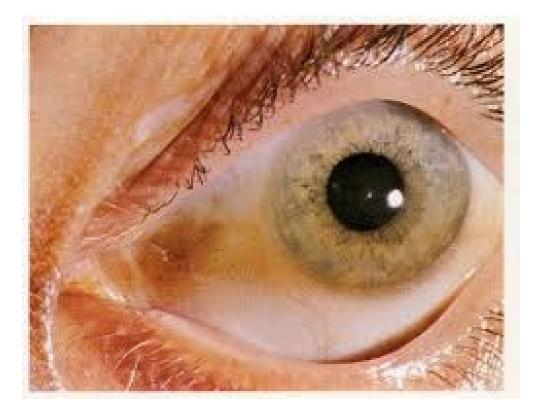

#### Chloropromazine-associated pigmentation



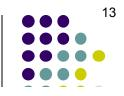

### • Chlorpromazine (Thorazine)

- What class of medicine is chlorpromazine?
   It is a phenothiazine
  - What sort of med are phenothiazines? They are neuroleptics
    - In addition to cataracts, what ophthalmic effects does high-dose chlorpromazine therapy have? It causes pigmentation of the lids and conj
  - What corneal finding is associated with high-dose phenothiazine use?
- Digitalis

- Blue tinting of vision
- Retinopathy rare at doses <800 mg/d
- Blair Witch cataract
- Iritis, hypotony can develop
- Causes a crystalline retinopathy
- Causes nyctalopia
- Yellow tinting of vision
- Causes uveitis with hypopyon





### • Chlorpromazine (Thorazine)

- What class of medicine is chlorpromazine? It is a phenothiazine
  - What sort of med are phenothiazines? They are neuroleptics
    - In addition to cataracts, what ophthalmic effects does high-dose chlorpromazine therapy have? It causes pigmentation of the lids and conj
- What corneal finding is associated with high-dose phenothiazine use? Corneal verticillata
- Digitalis

- Blue tinting of vision
- Retinopathy rare at doses <800 mg/d
- Blair Witch cataract
- Iritis, hypotony can develop
- Causes a crystalline retinopathy
- Causes nyctalopia
- Yellow tinting of vision
- Causes uveitis with hypopyon

Q

#### Systemic Meds and Ocular Toxicity

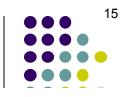

### • Chlorpromazine (Thorazine)

What class of medicine is chlorpromazine?It is a phenothiazineWhat are corneal we

What sort of med are p They are neuroleptics

In addition to cataracts high-dose chlorpromaz It causes pigmentation

What corneal finding is phenothiazine use? Corneal verticillata

• Digitalis

What are corneal verticillata?

- Blue tinting of vision
- Retinopathy rare at doses <800 mg/d</li>

Witch cataract

hypotony can op es a crystalline pathy es nyctalopia v tinting of





### • Chlorpromazine (Thorazine)

- What class of medicine is chlorpromazine?

   It is a phenothiazine

   What are correctly
- What sort of med are p They are neuroleptics
  - In addition to cataracts high-dose chlorpromaz It causes pigmentation
- What corneal finding is phenothiazine use? Corneal verticillata
- Digitalis

What are corneal verticillata? Whorl-shaped pigmented deposits found in the inferior interpalpebral zone of the cornea

Blue tinting of vision
Retinopathy rare at doses <800 mg/d</li>

#### Witch cataract

hypotony can op es a crystalline pathy es nyctalopia v tinting of



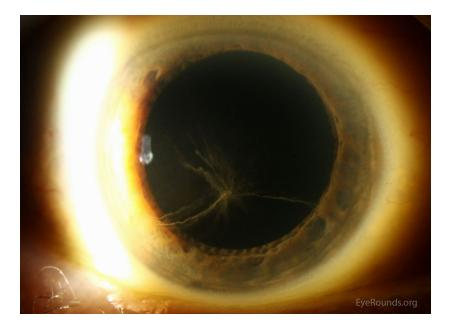

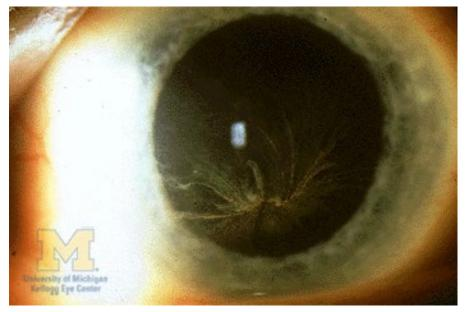

#### Cornea verticillata



### Chlorpromazine (Thorazine)

- What class of medicine is chlorpromazine? It is a phenothiazine
- What sort of med are p They are neuroleptics

In addition to cataracts high-dose chlorpromaz It causes pigmentation

What corneal finding is enothiazine use Corneal verticillata เสบบท

Digitalis

What are corneal verticillata? Whorl-shaped pigmented deposits found in the inferior interpalpebral zone of the cornea

By what other name is this condition known?

- Blue tinting of vision Retinopathy rare at
- doses <800 mg/d

#### Witch cataract

hypotony can OD es a crystalline pathy es nyctalopia w tinting of





### Chlorpromazine (Thorazine)

- What class of medicine is chlorpromazine? It is a phenothiazine
- What sort of med are p They are neuroleptics
  - In addition to cataracts high-dose chlorpromaz It causes pigmentation
- What corneal finding is ienothiazine use Corneal verticillata เสมมา
- Digitalis

What are corneal verticillata? Whorl-shaped pigmented deposits found in the inferior interpalpebral zone of the cornea

By what other name is this condition known? 'Vortex keratopathy'

- Blue tinting of vision
- Retinopathy rare at doses <800 mg/d

#### Witch cataract

hypotony can OD es a crystalline pathy es nyctalopia

w tinting of



### • Chlorpromazine (Thorazine)

- What class of medicine is chlorpromazine?

   It is a phenothiazine

   What are corport with the phenothiazine
- What sort of med are p They are neuroleptics
  - In addition to cataracts high-dose chlorpromaz It causes pigmentation

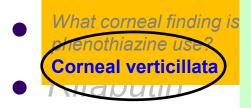

• Digitalis

What are corneal verticillata? Whorl-shaped pigmented deposits found in the inferior interpalpebral zone of the cornea

*By what other name is this condition known?* 'Vortex keratopathy'

Are they visually significant?

- Blue tinting of vision
  Retinopathy rare at
- Retinopathy rare at doses <800 mg/d</li>

#### Witch cataract

hypotony can op es a crystalline pathy es nyctalopia v tinting of





### • Chlorpromazine (Thorazine)

- What class of medicine is chlorpromazine?

   It is a phenothiazine

   What are corport with the phenothiazine
- What sort of med are p They are neuroleptics
  - In addition to cataracts high-dose chlorpromaz It causes pigmentation

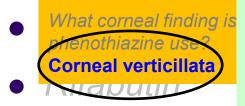

• Digitalis

What are corneal verticillata? Whorl-shaped pigmented deposits found in the inferior interpalpebral zone of the cornea

*By what other name is this condition known?* 'Vortex keratopathy'

Are they visually significant? Only rarely

- Blue tinting of vision
- Retinopathy rare at doses <800 mg/d</li>

#### Witch cataract

hypotony can op es a crystalline pathy es nyctalopia v tinting of



### • Chlorpromazine (Thorazine)

- What class of medicine is chlorpromazine?

   It is a phenothiazine

   What are corport with the phenothiazine
- What sort of med are p They are neuroleptics
  - In addition to cataracts high-dose chlorpromaz It causes pigmentation

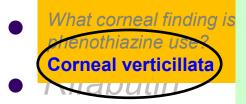

Digitalis

*What are* corneal verticillata? Whorl-shaped pigmented deposits found in the inferior interpalpebral zone of the cornea

*By what other name is this condition known?* 'Vortex keratopathy'

Are they visually significant? Only rarely

Do verticillate resolve with cessation of the drug?

- Blue tinting of vision
- Retinopathy rare at doses <800 mg/d</li>

#### Witch cataract

hypotony can op es a crystalline pathy es nyctalopia v tinting of





### • Chlorpromazine (Thorazine)

- What class of medicine is chlorpromazine?

   It is a phenothiazine

   What are corported with the phenothiazine
- What sort of med are p They are neuroleptics
  - In addition to cataracts high-dose chlorpromaz It causes pigmentation

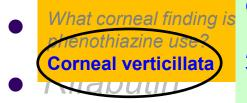

Digitalis

- *What are* corneal verticillata? Whorl-shaped pigmented deposits found in the inferior interpalpebral zone of the cornea
- *By what other name is this condition known?* 'Vortex keratopathy'
- Are they visually significant? Only rarely
- *Do verticillate resolve with cessation of the drug?* Yes

- Blue tinting of vision
- Retinopathy rare at doses <800 mg/d</li>

#### Witch cataract

hypotony can op es a crystalline pathy es nyctalopia v tinting of



### Chlorpromazine (Thorazine)

What class of medicine is chlorpromazine? It is a phenothiazine

What sort of med are p They are neuroleptics

In addition to cataracts high-dose chlorpromaz It causes pigmentation

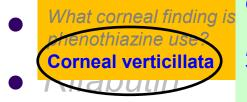

igitalis

What are corneal verticillata? Whorl-shaped pigmented deposits found in the inferior interpalpebral zone of the cornea

By what other name is this condition known? 'Vortex keratopathy'

Are they visually significant? Only rarely

Do verticillate resolve with cessation of the drug? Yes

Name three other meds, and one metabolic dz, associated with corneal verticillata:

Mnemonic forthcoming...

--Thorazine



### Blue tinting of vision

 Retinopathy rare at doses <800 mg/d

#### Witch cataract

hypotony can OD es a crystalline pathy es nyctalopia v tinting of

es uveitis with DVON





### • Chlorpromazine (Thorazine)

- What class of medicine is chlorpromazine?

   It is a phenothiazine

   What are corporative
- What sort of med are p They are neuroleptics
  - In addition to cataracts high-dose chlorpromaz It causes pigmentation

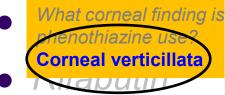

• Digitalis

*What are* corneal verticillata? Whorl-shaped pigmented deposits found in the inferior interpalpebral zone of the cornea

*By what other name is this condition known?* 'Vortex keratopathy'

Are they visually significant? Only rarely

*Do verticillate resolve with cessation of the drug?* Yes

Name three other meds, and one metabolic dz, associated with corneal verticillata:

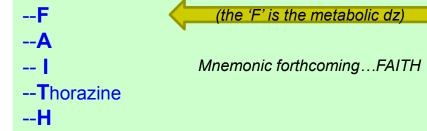

• Blue tinting of vision

 Retinopathy rare at doses <800 mg/d</li>

#### Witch cataract

hypotony can op es a crystalline pathy es nyctalopia v tinting of



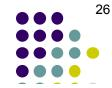

### Chlorpromazine (Thorazine)

- What class of medicine is chlorpromazine? It is a phenothiazine
- What sort of med are p They are neuroleptics
  - In addition to cataracts high-dose chlorpromaz It causes pigmentation

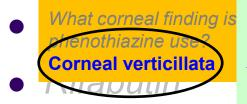

Digitalis

What are corneal verticillata? Whorl-shaped pigmented deposits found in the inferior interpalpebral zone of the cornea

By what other name is this condition known? 'Vortex keratopathy'

Are they visually significant? Only rarely

Do verticillate resolve with cessation of the drug? Yes

Name three other meds, and one metabolic dz, associated with corneal verticillata:

- --Fabry's dz
- --Amiodarone
- -- Indomethacin
- --Thorazine
- --Hydroxychloroquine

Blue tinting of vision

 Retinopathy rare at doses <800 mg/d

#### Witch cataract

hypotony can OD es a crystalline pathy es nyctalopia v tinting of



### Chlorpromazine (Thorazine)

What class of medicine is chlorpromazine? It is a phenothiazine

What sort of med are p They are neuroleptics

In addition to cataracts high-dose chlorpromaz It causes pigmentation

What corneal finding is enothiazine use Corneal verticillata алл

Digitalis

What are corneal verticillata? Whorl-shaped pigmented deposits found in the inferior interpalpebral zone of the cornea

By what other name is this condition known? 'Vortex keratopathy'

Are they visually significant? **Only rarely** 

Do verticillate resolve with cessation of the drug? Yes

Name three other meds, and one metabolic dz, associated with corneal verticillata:

- --Fabry's dz?
- --Amiodarone? -- Indomethacin?
- --**T**horazine?
- --*Hydroxychloroquine*?

 Blue tinting of vision Retinopathy rare at doses <800 mg/d

#### Witch cataract

hypotony can OD es a crystalline pathy

es nyctalopia w tinting of

#### es uveitis with DVON

Of these, which is the most common cause?





### • Chlorpromazine (Thorazine)

What class of medicine is chlorpromazine? It is a phenothiazine

What sort of med are p They are neuroleptics

*In addition to cataracts high-dose chlorpromaz* It causes pigmentation

What comeal finding is phenothiazine use? Corneal verticillata

• Digitalis

*What are* corneal verticillata? Whorl-shaped pigmented deposits found in the inferior interpalpebral zone of the cornea

*By what other name is this condition known?* 'Vortex keratopathy'

Are they visually significant? Only rarely

*Do verticillate resolve with cessation of the drug?* Yes

Name three other meds, and one metabolic dz, associated with corneal verticillata:

- --**F**abry's dz
- --Amiodarone!
- -- Indomethacin
- --Thorazine
- --**H**ydroxychloroquine
- Of these, which is the most common cause? **Amiodarone**

ovon

Blue tinting of vision
Retinopathy rare at doses <800 mg/d</li>

### Witch cataract

hypotony can op es a crystalline

pathy

es nyctalopia v tinting of

es uveitis with

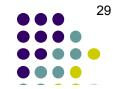

### Chlorpromazine (Thorazine)

What class of medicine is chlorpromazine? It is a phenothiazine

What sort of med are p They are neuroleptics

In addition to cataracts high-dose chlorpromaz It causes pigmentation

What corneal finding is phenothiazine use? Corneal verticillata) Habuli

Digitalis

What are corneal verticillata? Whorl-shaped pigmented deposits found in the inferior interpalpebral zone of the cornea

By what other name is this condition known? 'Vortex keratopathy'

Are they visually significant? Only rarely

Do verticillate resolve with cessation of the drug? Yes

Name three other meds, and one metabolic dz, associated with corneal verticillata:

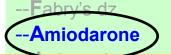

 Blue tinting of vision Retinopathy rare at doses <800 mg/d

#### Witch cataract

hypotony can OD es a crystalline

pathy

es nyctalopia w tinting of

es uveitis with ovon

A pt on amiodarone with corneal verticillata c/o decreased vision. How should you respond?





### • Chlorpromazine (Thorazine)

- What class of medicine is chlorpromazine? It is a phenothiazine
- What sort of med are p They are neuroleptics
  - In addition to cataracts high-dose chlorpromaz It causes pigmentation
- What corneal finding is phenothiazine use? Corneal verticillata
- Digitalis

*What are* corneal verticillata? Whorl-shaped pigmented deposits found in the inferior interpalpebral zone of the cornea

*By what other name is this condition known?* 'Vortex keratopathy'

Are they visually significant? Only rarely

*Do verticillate resolve with cessation of the drug?* Yes

Name three other meds, and one metabolic dz, associated with corneal verticillata:

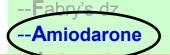

Blue tinting of vision
Retinopathy rare at doses <800 mg/d</li>

#### Witch cataract

hypotony can op

es a crystalline pathy

es nyctalopia v tinting of

#### es uveitis with byon

A pt on amiodarone with corneal verticillata c/o decreased vision. How should you respond? By considering whether the amiodarone might be resulting in an two words , which is a **far** more likely cause of amiodarone-induced vision loss than verticillata!





### • Chlorpromazine (Thorazine)

What class of medicine is chlorpromazine? It is a phenothiazine

What sort of med are p They are neuroleptics

In addition to cataracts high-dose chlorpromaz It causes pigmentation

What corneal finding is phenothiazine use? Corneal verticillata

• Digitalis

*What are* corneal verticillata? Whorl-shaped pigmented deposits found in the inferior interpalpebral zone of the cornea

*By what other name is this condition known?* 'Vortex keratopathy'

Are they visually significant? Only rarely

*Do verticillate resolve with cessation of the drug?* Yes

Name three other meds, and one metabolic dz, associated with corneal verticillata:

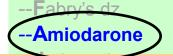

Blue tinting of vision
Retinopathy rare at doses <800 mg/d</li>

#### Witch cataract

hypotony can op os a crystalling

es a crystalline pathy

es nyctalopia v tinting of

#### es uveitis with byon

A pt on amiodarone with corneal verticillata c/o decreased vision. How should you respond? By considering whether the amiodarone might be resulting in an optic neuropathy, which is a **far** more likely cause of amiodarone-induced vision loss than verticillata!



### • Chlorpromazine (Thorazine)

What class of medicine is chlorpromazine? It is a phenothiazine

What sort of med are p They are neuroleptics

In addition to cataracts high-dose chlorpromaz It causes pigmentation

What corneal finding is phenothiazine use? Corneal verticillata

• Digitalis

*What are* corneal verticillata? Whorl-shaped pigmented deposits found in the inferior interpalpebral zone of the cornea

*By what other name is this condition known?* 'Vortex keratopathy'

Are they visually significant?

Only rarely

*Do verticillate resc* Yes

Name three other associated with co --**Fabry's dz** --**A**miodarone

- -- Indomethacin
- --Thorazine
- --Hydroxychloroqu

Blue tinting of vision

 Retinopathy rare at doses <800 mg/d</li>

#### Witch cataract

hypotony can op es a crystalline

What class of metabolic disorder is Fabry's?



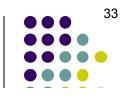

### • Chlorpromazine (Thorazine)

What class of medicine is chlorpromazine? It is a phenothiazine

What sort of med are p They are neuroleptics

In addition to cataracts high-dose chlorpromaz It causes pigmentation

What corneal finding is phenothiazine use? Corneal verticillata

• Digitalis

*What are* corneal verticillata? Whorl-shaped pigmented deposits found in the inferior interpalpebral zone of the cornea

*By what other name is this condition known?* 'Vortex keratopathy'

Are they visually significant?

Only rarely

*Do verticillate resc* Yes

Name three other associated with cc --**Fabry's dz** 



- -- Indomethacin
- --Thorazine
- --Hydroxychloroqu

• Blue tinting of vision

 Retinopathy rare at doses <800 mg/d</li>

### Witch cataract

hypotony can op es a crystalline

What class of metabolic disorder is Fabry's? A lysosomal-storage disorder

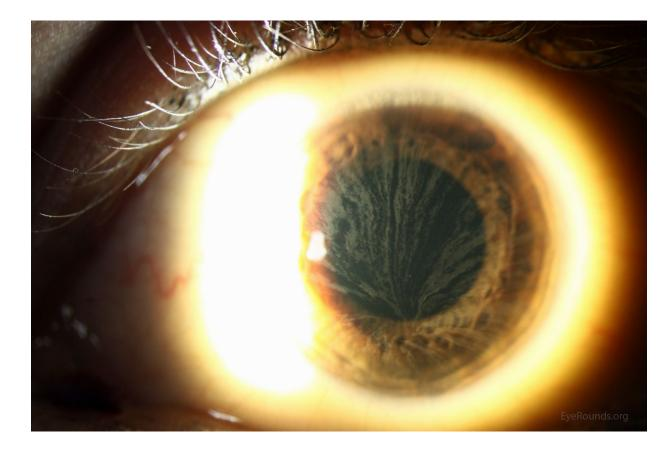

Cornea verticillata in Fabry's dz





### • Chlorpromazine (Thorazine)

What class of medicine is chlorpromazine? It is a phenothiazine

What sort of med are p They are neuroleptics

In addition to cataracts high-dose chlorpromaz It causes pigmentation

What corneal finding is phenothiazine use? Corneal verticillata

• Digitalis

*What are* corneal verticillata? Whorl-shaped pigmented deposits found in the inferior interpalpebral zone of the cornea

*By what other name is this condition known?* 'Vortex keratopathy'

Are they visually significant?

Only rarely

Do verticillate reso Yes What class of metabolic disorder is Fabry's? A lysosomal-storage disorder

Which enzyme is deficient in Fabry's?

Name three other associated with co --**Fabry's dz** --**A**miodarone -- Indomethacin --**T**horazine

--Hydroxychloroqu

• Blue tinting of vision

 Retinopathy rare at doses <800 mg/d</li>

#### Witch cataract

hypotony can op es a crystalline





### • Chlorpromazine (Thorazine)

What class of medicine is chlorpromazine? It is a phenothiazine

What sort of med are p They are neuroleptics

In addition to cataracts high-dose chlorpromaz It causes pigmentation

What corneal finding is phenothiazine use? Corneal verticillata

• Digitalis

*What are* corneal verticillata? Whorl-shaped pigmented deposits found in the inferior interpalpebral zone of the cornea

*By what other name is this condition known?* 'Vortex keratopathy'

Are they visually significant?

Only rarely

*Do verticillate resc* Yes What class of metabolic disorder is Fabry's? A lysosomal-storage disorder

Which enzyme is deficient in Fabry's? Galactosidase A

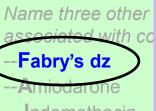

- -- Indomethacin
- --Thorazine
- --Hydroxychloroqu

• Blue tinting of vision

 Retinopathy rare at doses <800 mg/d</li>

#### Witch cataract

hypotony can op es a crystalline



# Chlorpromazine (Thorazine)

What class of medicine is chlorpromazine? It is a phenothiazine

What sort of med are p They are neuroleptics

In addition to cataracts high-dose chlorpromaz It causes pigmentation

What corneal finding is phenothiazine use? Corneal verticillata) Hayuu

Digitalis

doses <800 mg/d What are corneal verticillata? Whorl-shaped pigmented deposits found in the inferior interpalpebral zone of the cornea

By what other name is this condition known? 'Vortex keratopathy'

Are they visually significant?

**Only rarely** 

Do verticillate resc Yes

What class of metabolic disorder is Fabry's? A lysosomal-storage disorder

Which enzyme is deficient in Fabry's? Galactosidase A

Name three other ciated with co



-- Indomethacin

- --Thorazine
- --Hydroxychlorogu

What other signs/symptoms are characteristic of Fabry's... In childhood:

Witch cataract

Blue tinting of vision

Retinopathy rare at

hypotony can OD es a crystalline





### Chlorpromazine (Thorazine)

What class of medicine is chlorpromazine? It is a phenothiazine

What sort of med are p They are neuroleptics

In addition to cataracts high-dose chlorpromaz It causes pigmentation

What corneal finding is phenothiazine use? Corneal verticillata) Hayuu

Digitalis

What are corneal verticillata? Whorl-shaped pigmented deposits found in the inferior interpalpebral zone of the cornea

By what other name is this condition known? 'Vortex keratopathy'

Are they visually significant?

**Only rarely** 

Do verticillate resc Yes

What class of metabolic disorder is Fabry's? A lysosomal-storage disorder

Which enzyme is deficient in Fabry's? Galactosidase A

Name three other sseciated with cc In childhood:

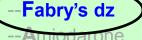

-- Indomethacin

- --Thorazine
- --Hydroxychlorogi

What other signs/symptoms are characteristic of Fabry's...

- --Severe extremity pain
- --Angiokeratomas

Blue tinting of vision

 Retinopathy rare at doses <800 mg/d

Witch cataract

hypotony can OD es a crystalline



Blue tinting of vision

Retinopathy rare at

00

Witch cataract

es a crystalline

hypotony can

# Chlorpromazine (Thorazine)

What class of medicine is chlorpromazine? It is a phenothiazine

What sort of med are p They are neuroleptics

In addition to cataracts high-dose chlorpromaz It causes pigmentation

What corneal finding is phenothiazine use? Corneal verticillata) Hayuu

Digitalis

doses <800 mg/d What are corneal verticillata? Whorl-shaped pigmented deposits found in the inferior interpalpebral zone of the cornea

By what other name is this condition known? 'Vortex keratopathy'

Are they visually significant? What class of metabolic disorder is Fabry's?

**Only rarely** 

Do verticillate resc Yes

A lysosomal-storage disorder

Which enzyme is deficient in Fabry's? Galactosidase A

Name three other sseciated with cc In childhood: -Fabry's dz



-- Indomethacin

- --Thorazine
- --Hydroxychlorogu --

What other signs/symptoms are characteristic of Fabry's...

- --Severe extremity pain
- --Angiokeratomas

In early adulthood:



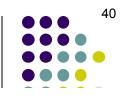

Blue tinting of vision

Retinopathy rare at

00

Witch cataract

es a crystalline

hypotony can

### Chlorpromazine (Thorazine)

What class of medicine is chlorpromazine? It is a phenothiazine

What sort of med are p They are neuroleptics

In addition to cataracts high-dose chlorpromaz It causes pigmentation

What corneal finding is phenothiazine use? Corneal verticillata) Hayuu

Digitalis

doses <800 mg/d What are corneal verticillata? Whorl-shaped pigmented deposits found in the inferior interpalpebral zone of the cornea

By what other name is this condition known? 'Vortex keratopathy'

Are they visually significant?

**Only rarely** 

Do verticillate resc Yes

What class of metabolic disorder is Fabry's? A lysosomal-storage disorder

Which enzyme is deficient in Fabry's? Galactosidase A

Name three other sseciated with cc In childhood: -Fabry's dz



-- Indomethacin

--Thorazine

--Hydroxychloroqu --Renal failure

--Seizures

What other signs/symptoms are characteristic of Fabry's...

- --Severe extremity pain
- --Angiokeratomas

#### In early adulthood:

- --Cardiovascular problems



Blue tinting of vision

Retinopathy rare at

OD

Witch cataract

es a crystalline

hypotony can

# Chlorpromazine (Thorazine)

What class of medicine is chlorpromazine? It is a phenothiazine

What sort of med are p They are neuroleptics

In addition to cataracts high-dose chlorpromaz It causes pigmentation

What corneal finding is phenothiazine use? Corneal verticillata) 

Digitalis

doses <800 mg/d What are corneal verticillata? Whorl-shaped pigmented deposits found in the inferior interpalpebral zone of the cornea

By what other name is this condition known? 'Vortex keratopathy'

Are they visually significant?

Do verticillate resc

Name three other associated with co

**Only rarely** 

Yes

-Fabry's dz -- Amiodarone

Severe extremity pain --Angiokeratomas

What is the clinical appearance of the angiokeratomas? -- Indom

- --Thoraz
- --Hydro





Blue tinting of vision

# • Chlorpromazine (Thorazine)

What class of medicine is chlorpromazine? It is a phenothiazine

What sort of med are p They are neuroleptics

In addition to cataracts high-dose chlorpromaz It causes pigmentation

What corneal finding is phenothiazine use? Corneal verticillata

• Digitalis

 Retinopathy rare at doses <800 mg/d What are corneal verticillata? Witch cataract Whorl-shaped pigmented deposits found in the inferior interpalpebral zone of the cornea hypotony can By what other name is this condition known? OD 'Vortex keratopathy' es a crystalline Are they visually significant? **Only rarely** Do verticillate resc Yes Name three other associated with cc In childhood: -Fabry's dz extremity pain --Angiokeratomas -- Amiodarone What is the clinical appearance of the angiokeratomas? -- Indon --Thora: They are small red-black skin papules, found typically in a distribution --Hydro: 'two words'



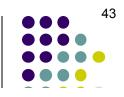

Blue tinting of vision

Retinopathy rare at

OD

Witch cataract

es a crystalline

hypotony can

### Chlorpromazine (Thorazine)

What class of medicine is chlorpromazine? It is a phenothiazine

What sort of med are p They are neuroleptics

In addition to cataracts high-dose chlorpromaz It causes pigmentation

What corneal finding is phenothiazine use? Corneal verticillata) Hayuu

Digitalis

doses <800 mg/d What are corneal verticillata? Whorl-shaped pigmented deposits found in the inferior interpalpebral zone of the cornea

By what other name is this condition known? 'Vortex keratopathy'

Are they visually significant?

**Only rarely** 

Do verticillate resc Yes

Name three other associated with CC In childhood:

-Fabry's dz -- Amiodarone

extremity pain -- Angiokeratomas

What is the clinical appearance of the angiokeratomas? -- Indon

- They are small red-black skin papules, found typically in a --Thoraz
- --Hydro: 'bathing trunks' distribution

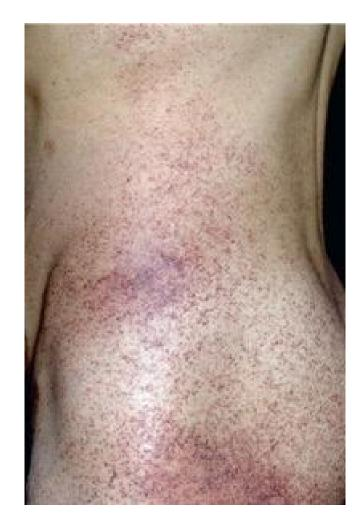



Angiokeratomas in Fabry's dz

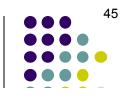

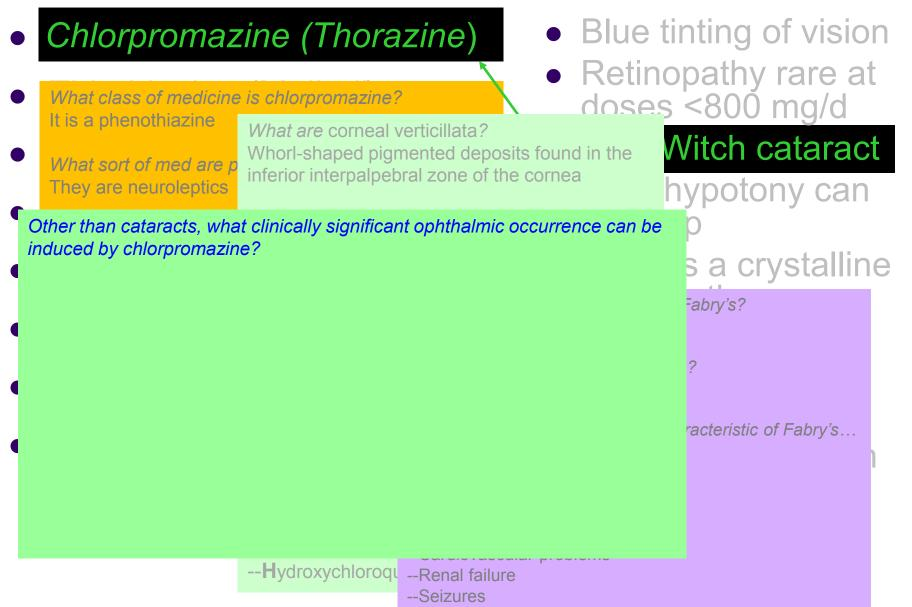





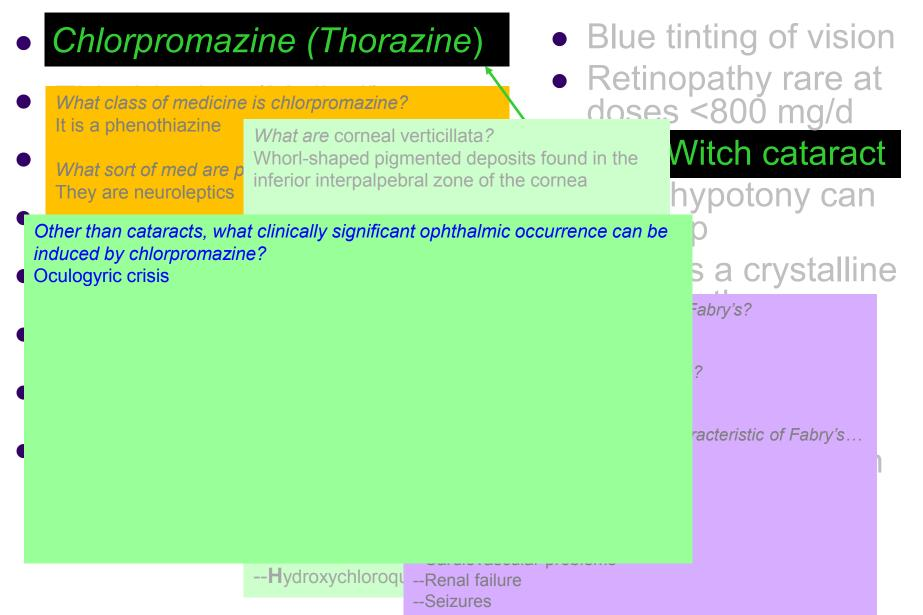



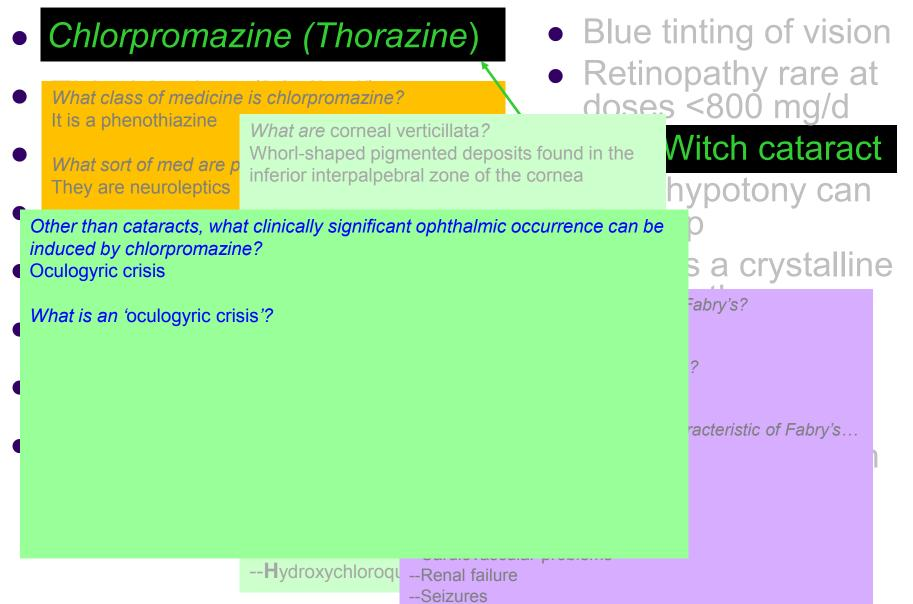



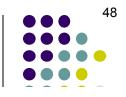

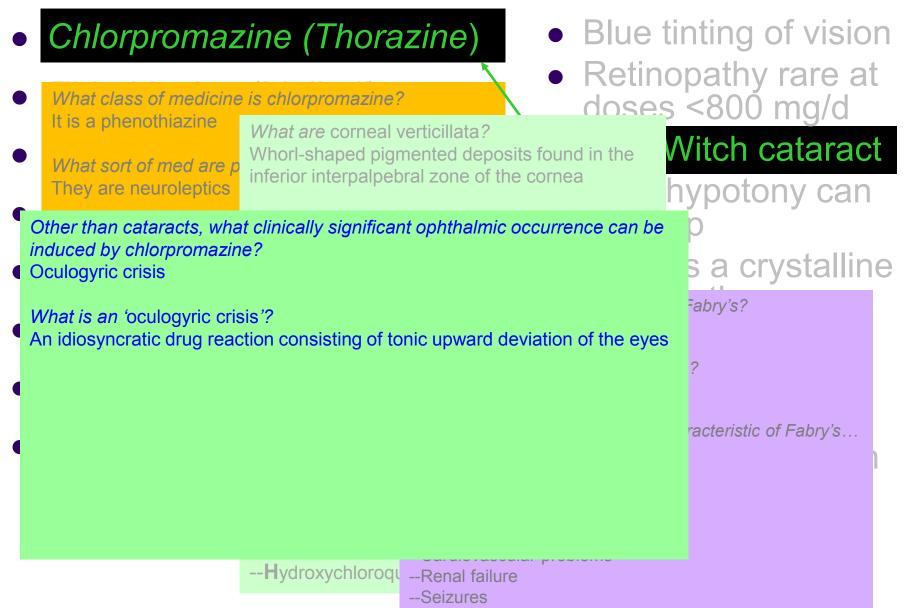

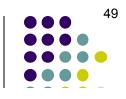

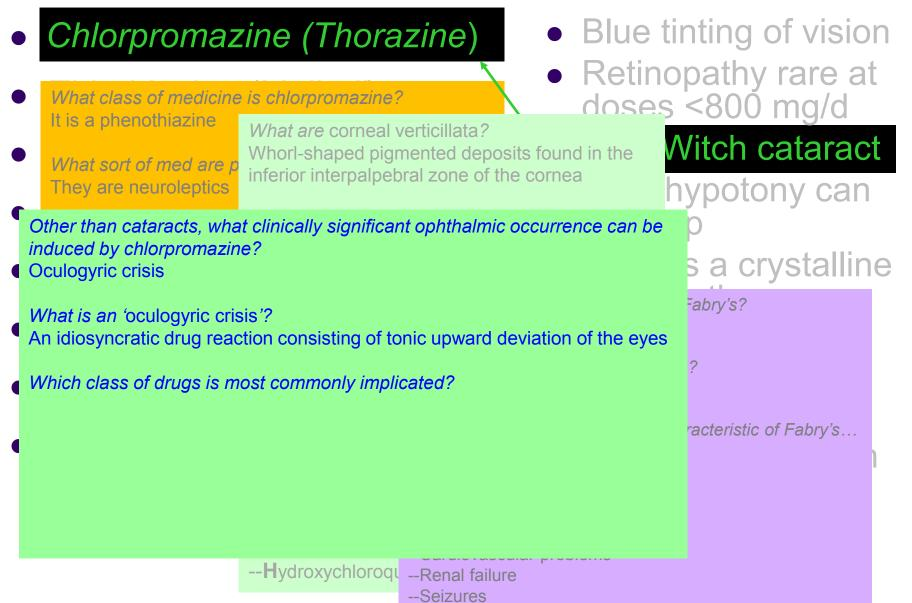



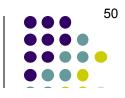

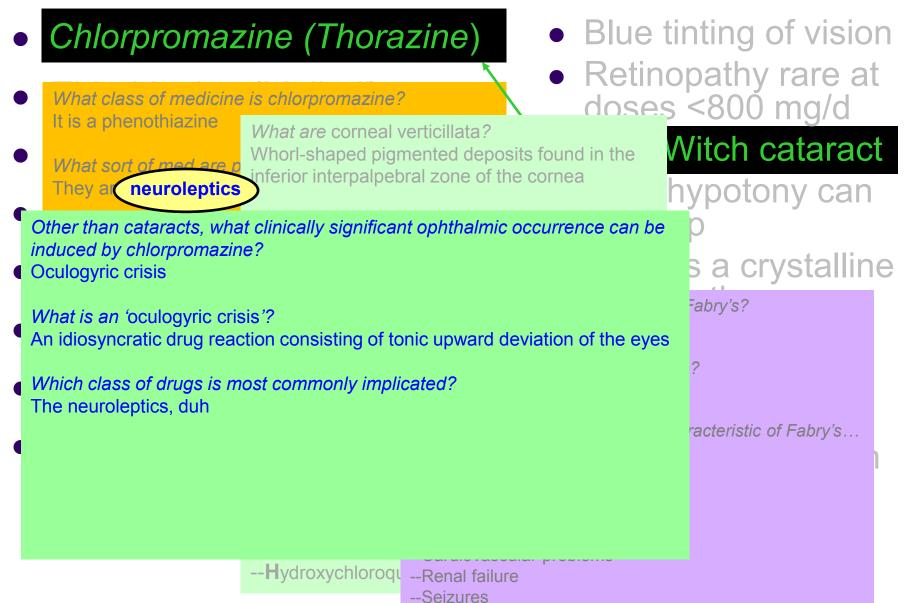





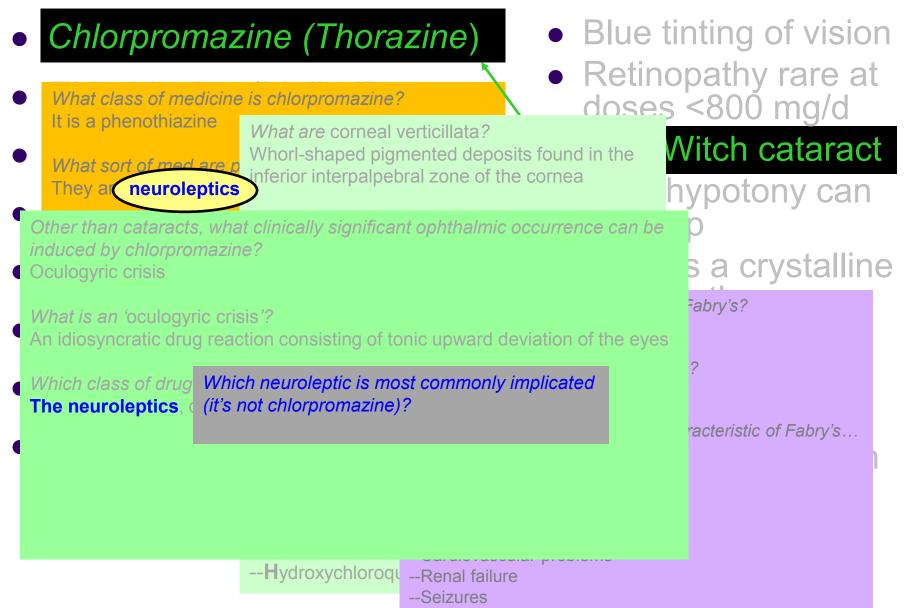



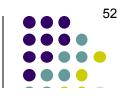

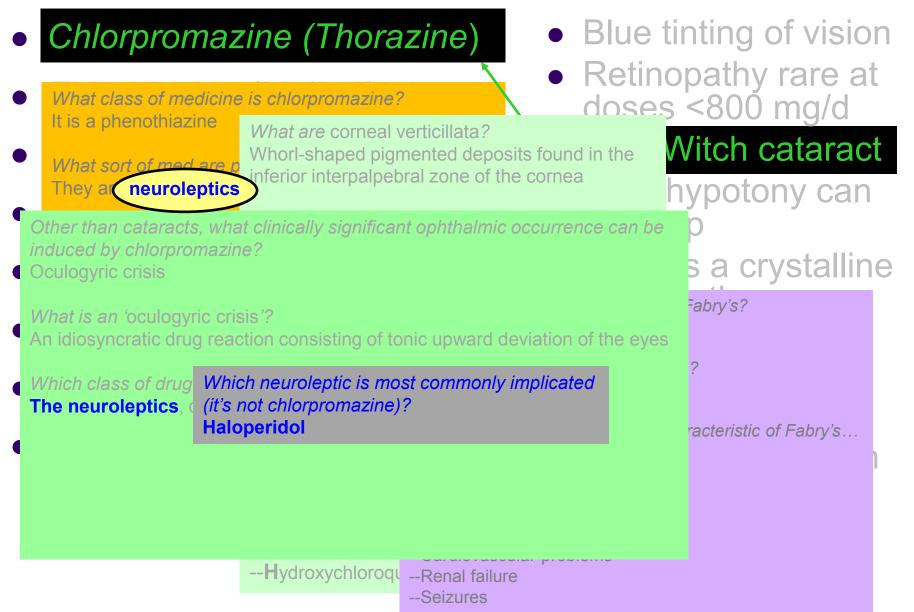

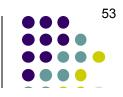

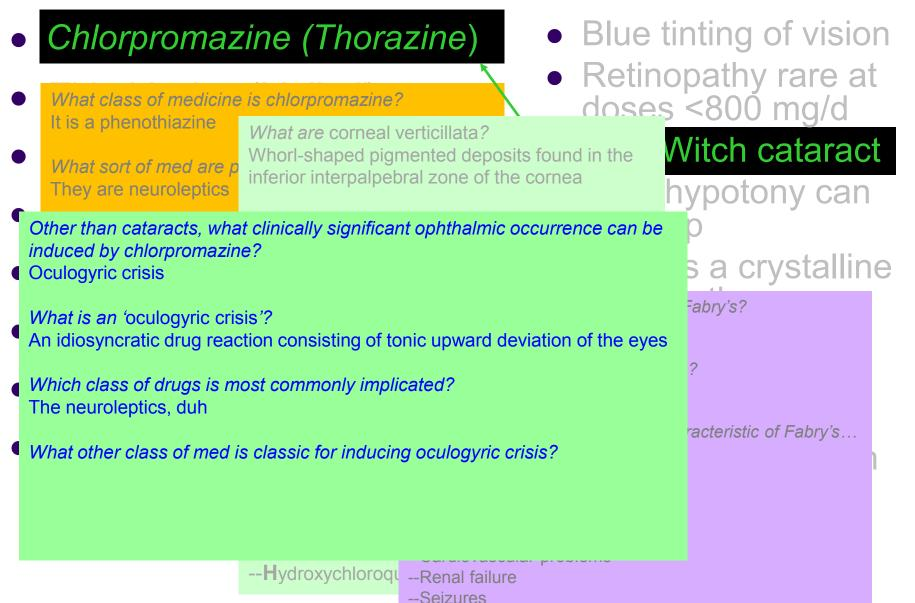





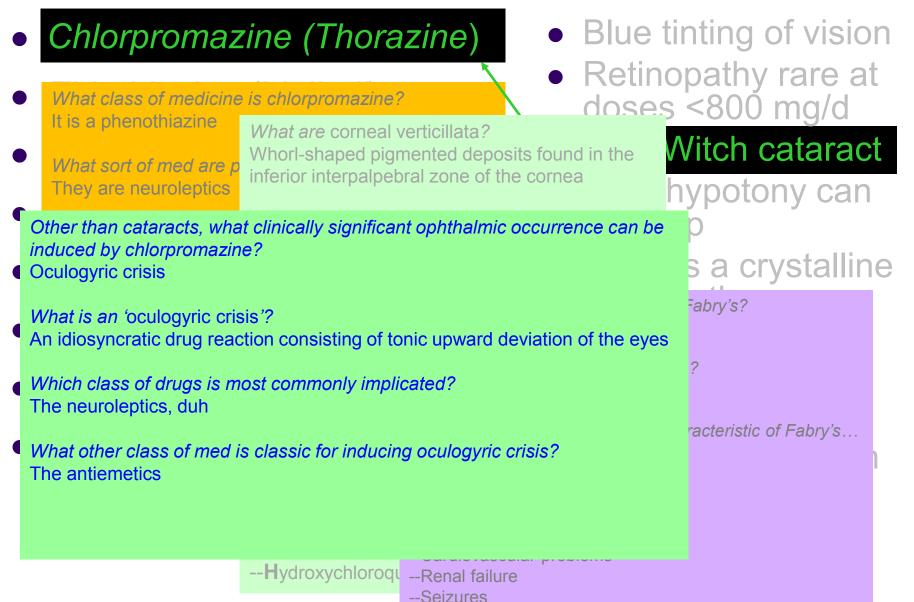

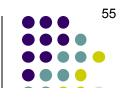

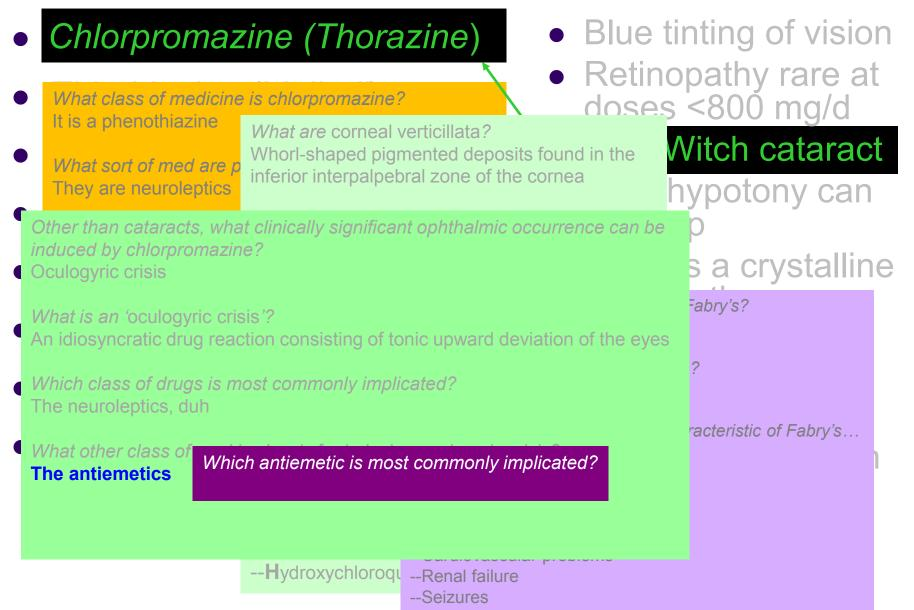



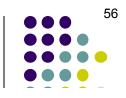

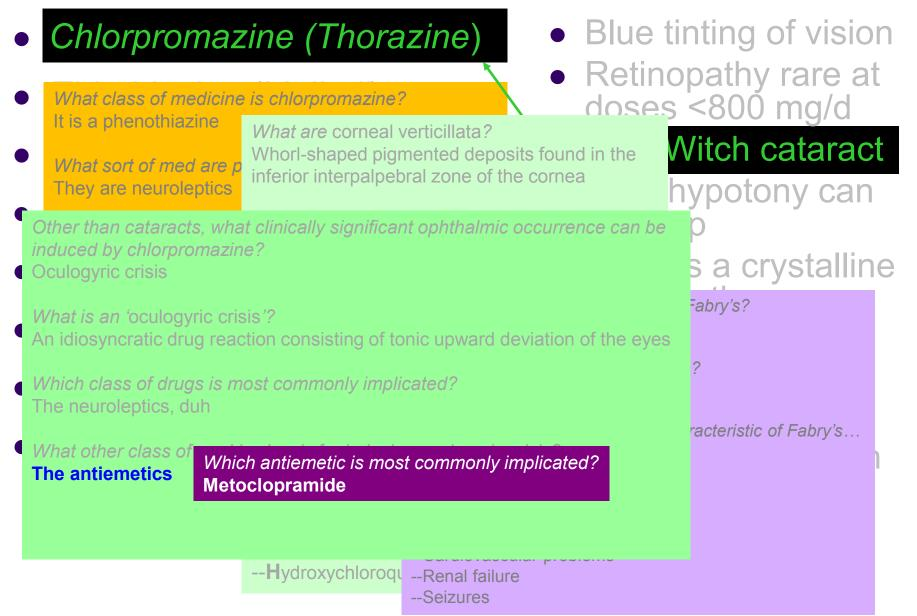

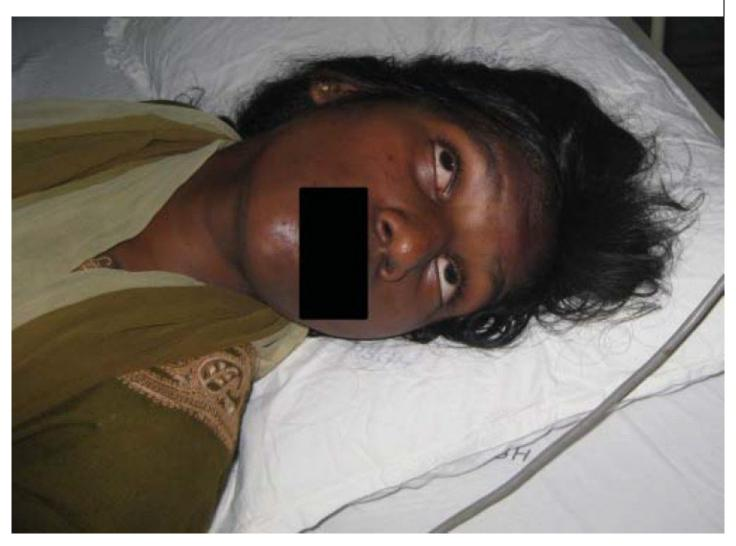

Oculogyric crisis 2ndry to metoclopramide

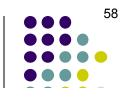

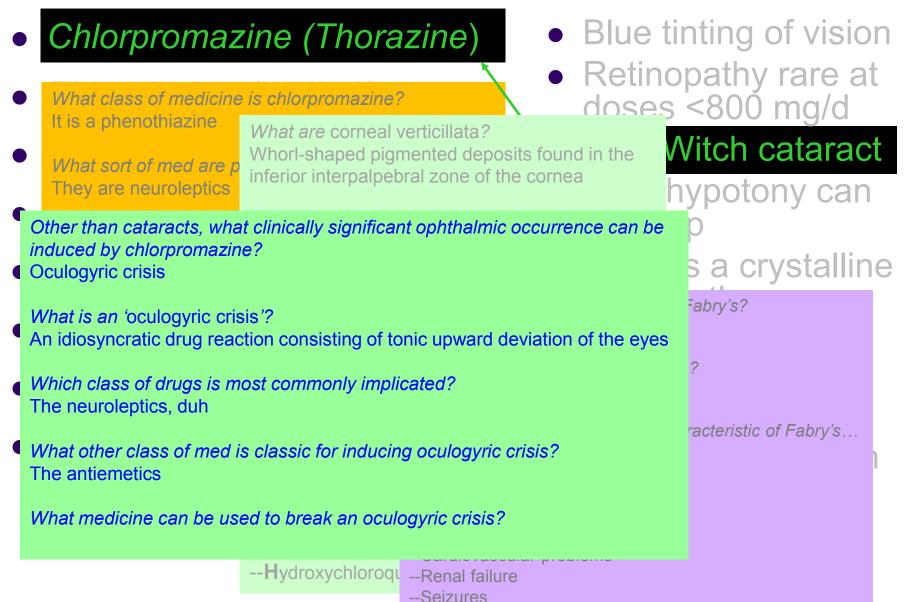



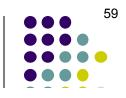

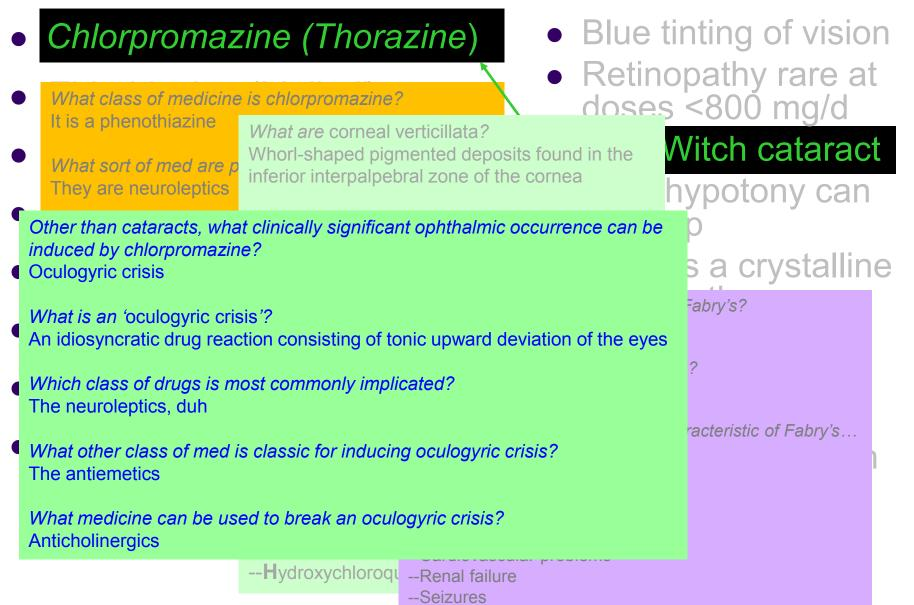

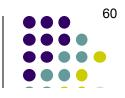

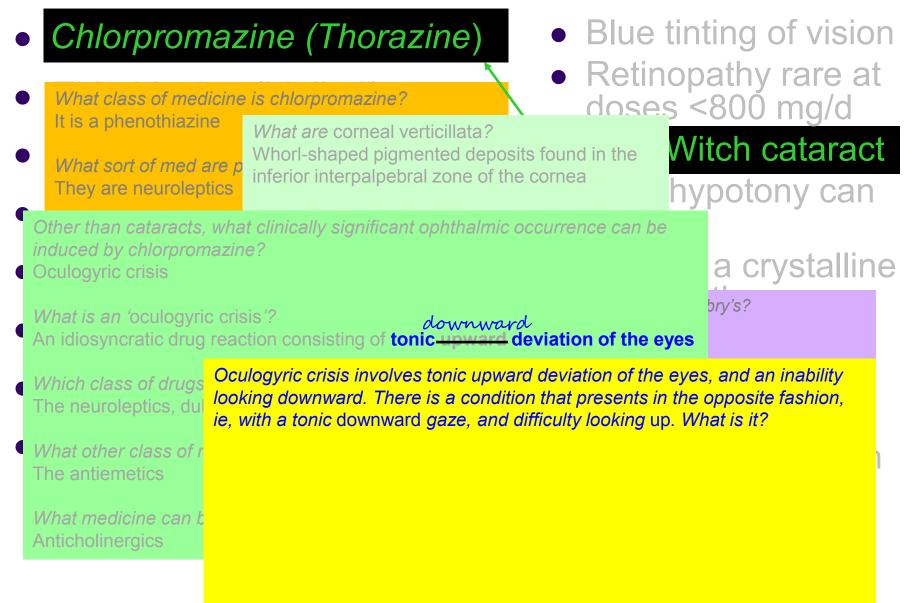





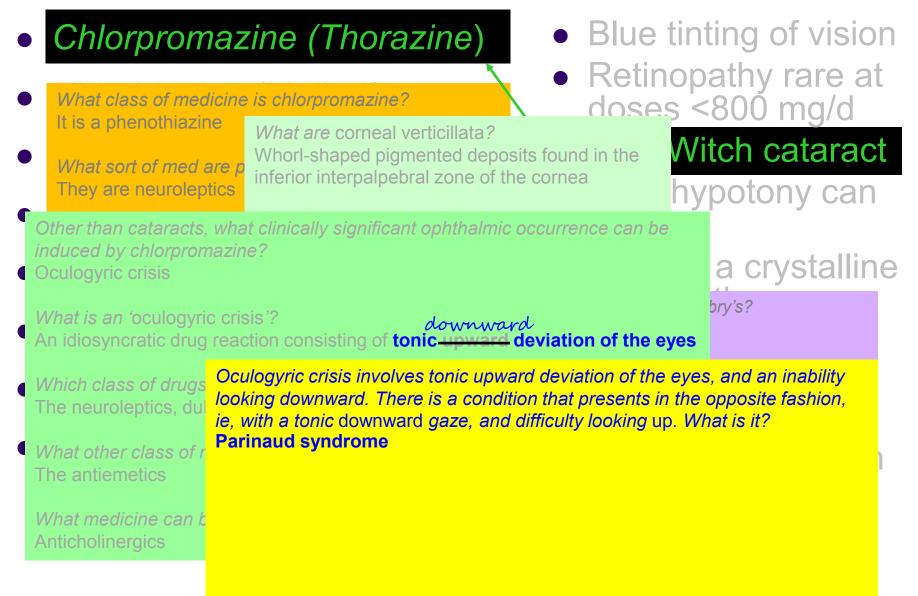



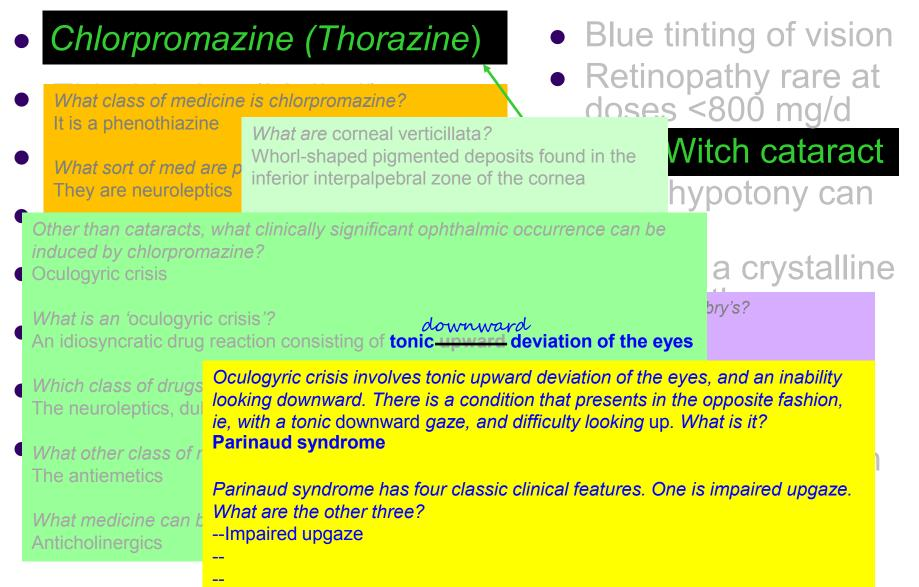





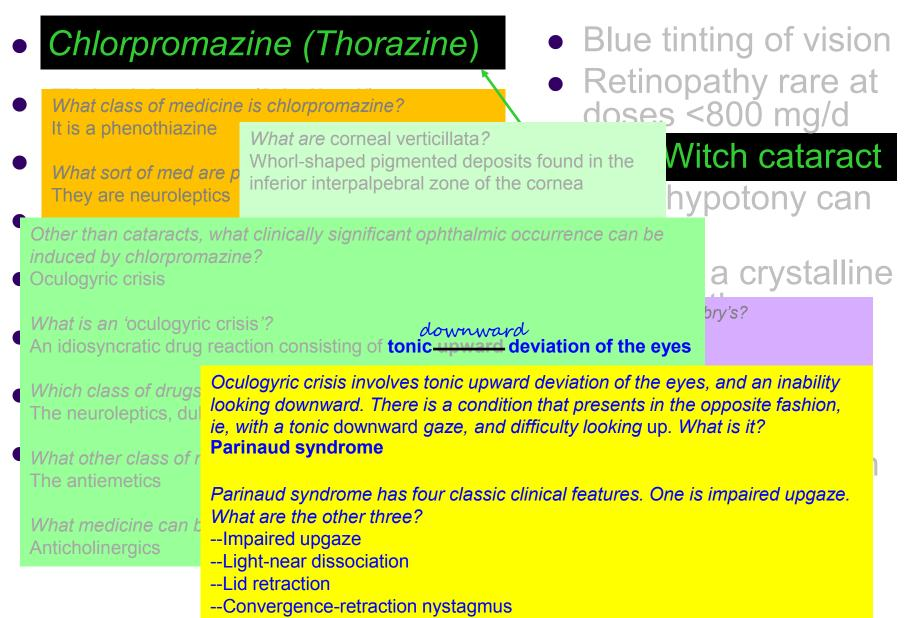

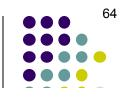

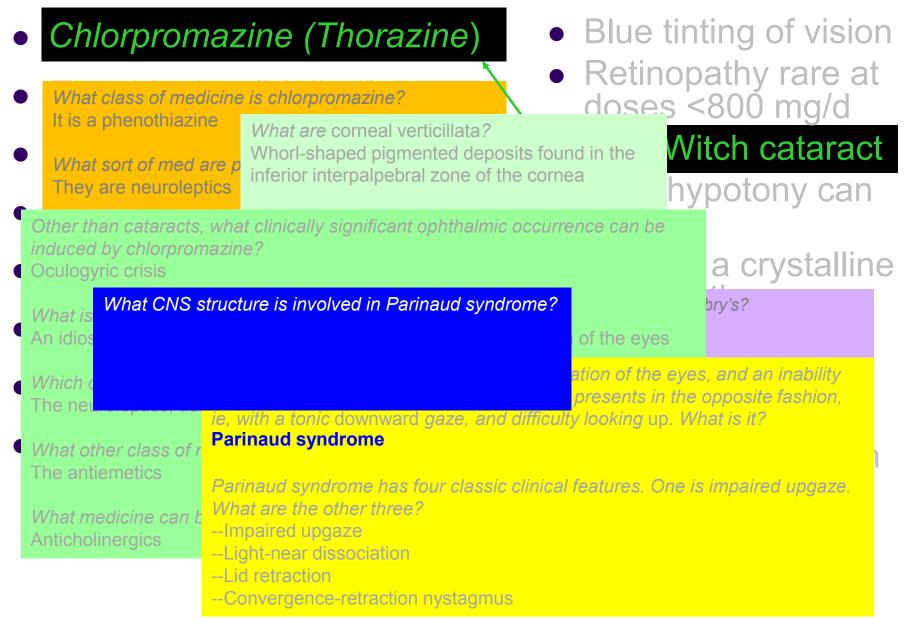



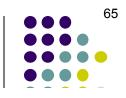

What class of medicir		Retin	tinting of vision opathy rare at s <800 mg/d
It is a phenothiazine What sort of med are They are neuroleptics	Interior internalineoral zone of the corn	nd in the	Witch cataract hypotony can
Other than cataracts, wh induced by chlorpromaze Oculogyric crisis	nat clinically significant ophthalmic occurr ine?	ence can be	a crystalline
What is An idios	<i>cture is involved in Parinaud syndrome?</i> brain	of the eyes	bry's?
What other class of r	with a tonic downward gaze, and difficul arinaud syndrome	presents in	eyes, and an inability the opposite fashion, b. What is it?
What medicine can b Anticholinergics	arinaud syndrome has four classic clinica hat are the other three? mpaired upgaze Light-near dissociation Lid retraction Convergence-retraction nystagmus	l features. O	ne is impaired upgaze.



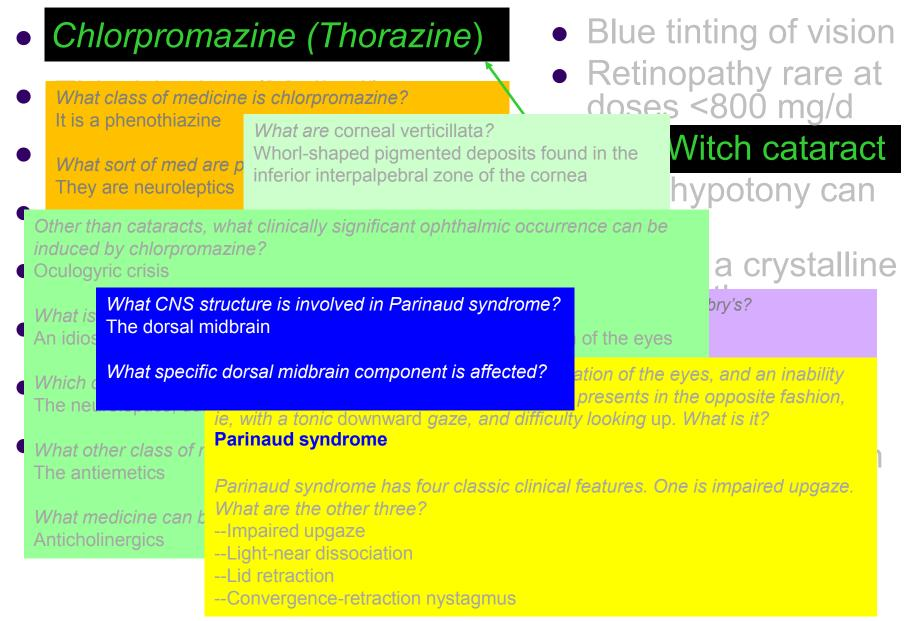





Chlorpromaz     What class of medicine		<ul> <li>Blue tinting of vision</li> <li>Retinopathy rare at doses &lt;800 mg/d</li> </ul>
It is a phenothiazine What sort of med are p They are neuroleptics	What are corneal verticillata? Whorl-shaped pigmented deposits for inferior interpalpebral zone of the cor	ound in the Witch cataract
<i>induced by chlorpromazin</i> Oculogyric crisis	ture is involved in Parinaud syndrome	a crystalline
Which the pretectal nuclear the net the pretectal nuclear the pretectal nuclear the net the ne	with a tonic downward gaze, and diffic inaud syndrome inaud syndrome has four classic clinic at are the other three? paired upgaze ght-near dissociation	

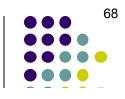

Chlorpromaz		Blue tinting of vision Retinopathy rare at
<ul> <li>What class of medicine</li> <li>It is a phenothiazine</li> </ul>	<i>e is chlorpromazine?</i> <i>What are</i> corneal verticillata?	doses <800 mg/d
What sort of med are p They are neuroleptics	Whorl-shaped pigmented deposits found in the Witch cat	
Other than cataracts, wha induced by chlorpromazin Oculogyric crisis	at clinically significant ophthalmic occurr ne?	rence can be a crystallin
What is An idios	<i>ture is involved in Parinaud syndrome?</i> rain	bry's? of the eyes
Which c The pretectal nuclei The neu		ation of the eyes, and an inability presents in the opposite fashion, lty looking up. What is it?
What other class of r The antiemetics By what two noneponymous names is Parinaud syndrome also known		
-L	npaired upgaze ight-near dissociation id retraction	
	onvergence-retraction nystagmus	



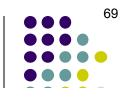

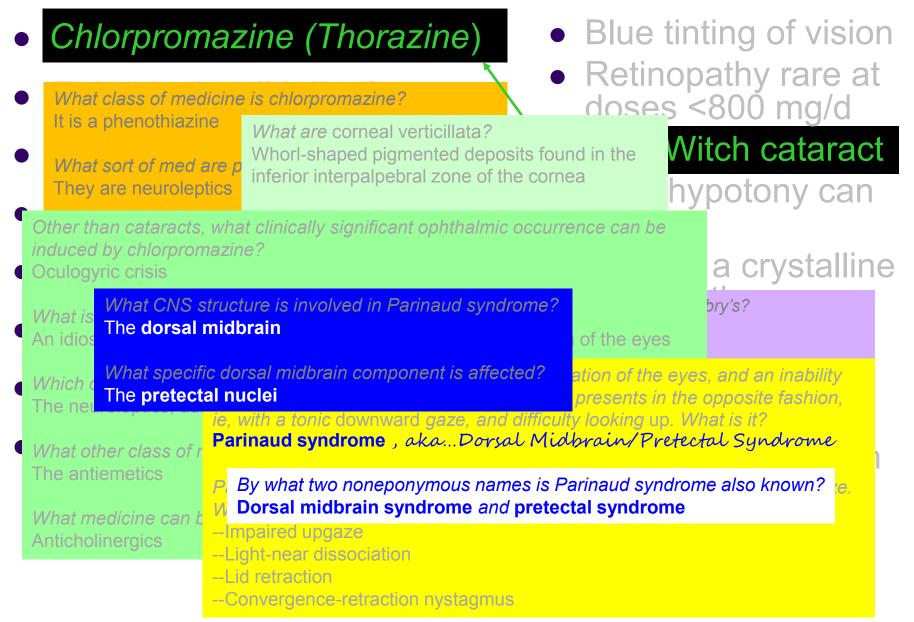

Q

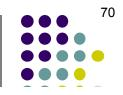

- Chlorpromazine (Thorazine)
- Thioridazine (Mellaril)?
- Tamoxifen
- Sildenafil (Viagra)
- Cidofovir
- Isotretinoin (Accutane)
- Rifabutin
- Digitalis

- Blue tinting of vision
- Retinopathy rare at doses <800 mg/d</li>
- Blair Witch cataract
- Iritis, hypotony can develop
- Causes a crystalline retinopathy
- Causes nyctalopia
- Yellow tinting of vision
- Causes uveitis with hypopyon



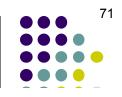

- Chlorpromazine (Thorazine)
- Thioridazine (Mellaril) +
- Tamoxifen
- Sildenafil (Viagra)
- Cidofovir
- Isotretinoin (Accutane)
- Rifabutin
- Digitalis

- Blue tinting of vision
   Retinopathy rare at doses <800 mg/d</li>
- Blair Witch cataract
- Iritis, hypotony can develop
- Causes a crystalline retinopathy
- Causes nyctalopia
- Yellow tinting of vision
- Causes uveitis with hypopyon

Q

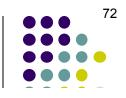

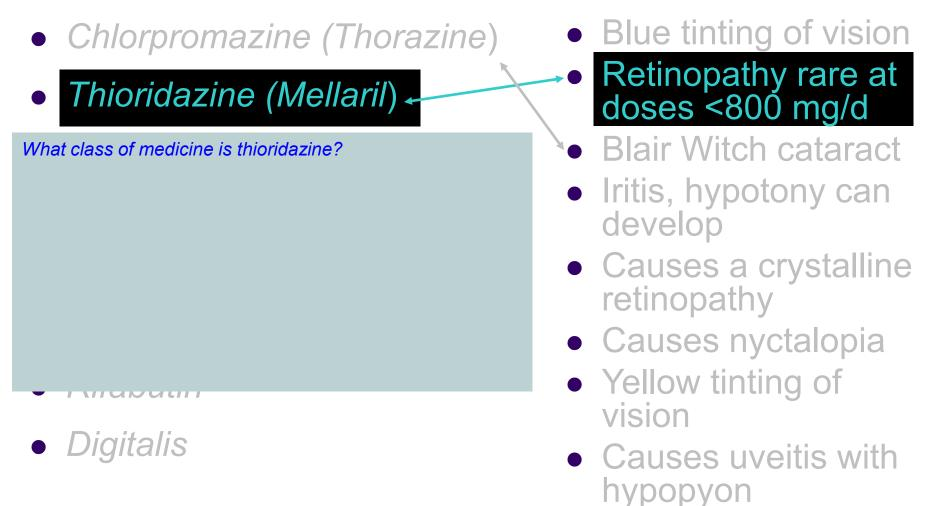



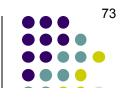

#### Blue tinting of vision • Chlorpromazine (Thorazine) Retinopathy rare at Thioridazine (Mellaril) doses <800 mg/d Blair Witch cataract What class of medicine is thioridazine? Like chlorpromazine, it is a phenothiazine Iritis, hypotony can develop Causes a crystalline retinopathy Causes nyctalopia Yellow tinting of vision

• Digitalis

 Causes uveitis with hypopyon



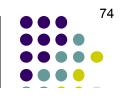

## • Chlorpromazine (Thorazine)

Thioridazine (Mellaril) -

*What class of medicine is thioridazine?* Like chlorpromazine, it is a phenothiazine

In a word, what sort of retinopathy does thioridazine cause?

#### тлающит



### Blue tinting of vision

- Blair Witch cataract
- Iritis, hypotony can develop
- Causes a crystalline retinopathy
- Causes nyctalopia
- Yellow tinting of vision
- Causes uveitis with hypopyon



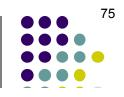

## • Chlorpromazine (Thorazine)

Thioridazine (Mellaril) -

*What class of medicine is thioridazine?* Like chlorpromazine, it is a phenothiazine

*In a word, what sort of retinopathy does thioridazine cause?* **Pigmentary** retinopathy

#### тламант



### Blue tinting of vision

- Blair Witch cataract
- Iritis, hypotony can develop
- Causes a crystalline retinopathy
- Causes nyctalopia
- Yellow tinting of vision
- Causes uveitis with hypopyon

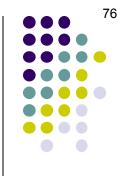

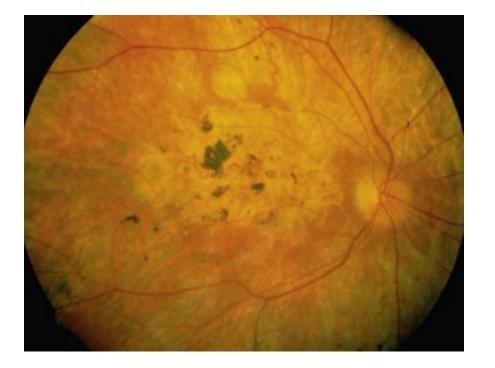

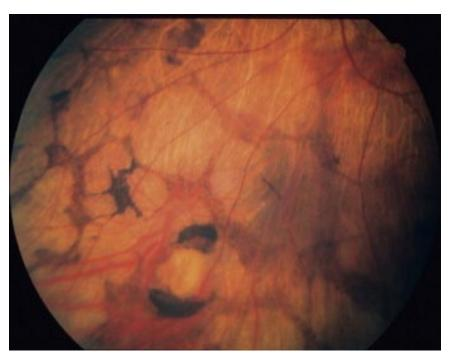

Thioridazine: Pigmentary retinopathy



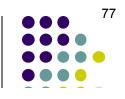

## • Chlorpromazine (Thorazine)

Thioridazine (Mellaril) -

*What class of medicine is thioridazine?* Like chlorpromazine, it is a phenothiazine

*In a word, what sort of retinopathy does thioridazine cause?* **Pigmentary** retinopathy

Does thioridazine-induced retinopathy vision-threatening?

тараци

• Digitalis

## Blue tinting of vision

- Blair Witch cataract
- Iritis, hypotony can develop
- Causes a crystalline retinopathy
- Causes nyctalopia
- Yellow tinting of vision
- Causes uveitis with hypopyon



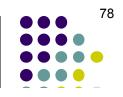

### • Chlorpromazine (Thorazine)

• Thioridazine (Mellaril) +

*What class of medicine is thioridazine?* Like chlorpromazine, it is a phenothiazine

*In a word, what sort of retinopathy does thioridazine cause?* **Pigmentary** retinopathy

*Does thioridazine-induced retinopathy vision-threatening?* Yes, profound vision loss can result

тлавали

• Digitalis

### Blue tinting of vision

- Blair Witch cataract
- Iritis, hypotony can develop
- Causes a crystalline retinopathy
- Causes nyctalopia
- Yellow tinting of vision
- Causes uveitis with hypopyon



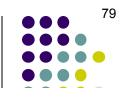

## • Chlorpromazine (Thorazine)

Thioridazine (Mellaril) -

*What class of medicine is thioridazine?* Like chlorpromazine, it is a phenothiazine

*In a word, what sort of retinopathy does thioridazine cause?* **Pigmentary** retinopathy

*Does thioridazine-induced retinopathy vision-threatening?* Yes, profound vision loss can result

Does thioridazine require regular monitoring for retinopathy?

тарации

• Digitalis

## Blue tinting of vision

- Blair Witch cataract
- Iritis, hypotony can develop
- Causes a crystalline retinopathy
- Causes nyctalopia
- Yellow tinting of vision
- Causes uveitis with hypopyon



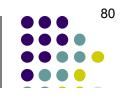

## • Chlorpromazine (Thorazine)

• Thioridazine (Mellaril) +

*What class of medicine is thioridazine?* Like chlorpromazine, it is a phenothiazine

*In a word, what sort of retinopathy does thioridazine cause?* **Pigmentary** retinopathy

*Does thioridazine-induced retinopathy vision-threatening?* Yes, profound vision loss can result

*Does thioridazine require regular monitoring for retinopathy?* Not at normal doses, ie, less than 800 mg/d

тлавали

• Digitalis

## • Blue tinting of vision

- Blair Witch cataract
- Iritis, hypotony can develop
- Causes a crystalline retinopathy
- Causes nyctalopia
- Yellow tinting of vision
- Causes uveitis with hypopyon



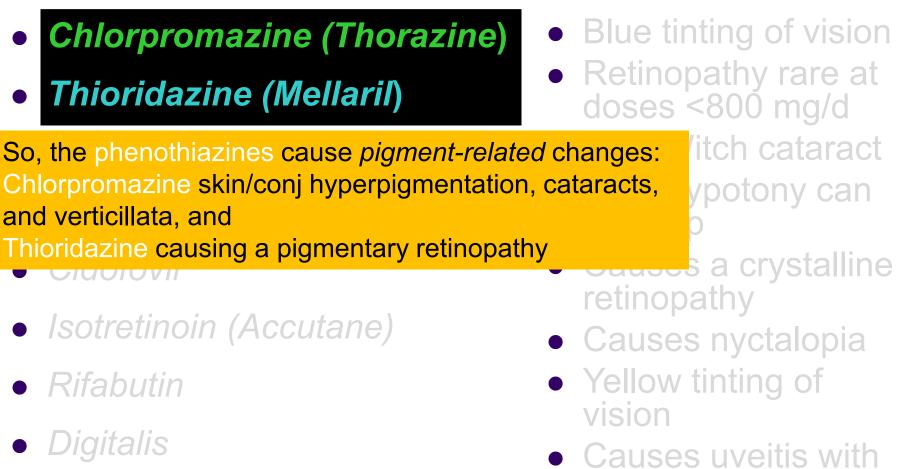

hypopyon





- Chlorpromazine (Thorazine)
  Thioridazine (Mellaril)
- Blue tinting of vision
   Retinopathy rare at doses <800 mg/d</li>
   changes: /itch cataract

So, the phenothiazines cause *pigment-related* changes: ItCh Catarac **Chlorpromazine** skin/conj hyperpigmentation, cataracts, and verticillata, and *pigmentary retinopathy?*Thiori Can chlorpromazine cause pigmentary rotinopathy?

Can chlorpromazine cause pigmentary retinopathy?

nopathy nopathy noses nyctalopia

Rifabutin

IS

• Digitalis

- Yellow tinting of vision
- Causes uveitis with hypopyon



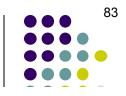

- Chlorpromazine (Thorazine)
   This violatine (Mallevin)
- Thioridazine (Mellaril)

- Blue tinting of vision
- Retinopathy rare at doses <800 mg/d</li>

So, the phenothiazines cause *pigment-related* changes: (itch cataract **Chlorpromazine** skin/conj hyperpigmentation, cataracts, and verticillata, and *pigmentary retinopathy?* Yes but...

Can chlorpromazine cause pigmentary retinopathy? It can indeed. **But**... nopathy Ises nyctalopia

- /s
- Rifabutin
- Digitalis

- Yellow tinting of vision
- Causes uveitis with hypopyon





- Chlorpromazine (Thorazine)
- Thioridazine (Mellaril)

- Blue tinting of vision
- Retinopathy rare at doses <800 mg/d</li>

So, the phenothiazines cause *pigment-related* changes: (itch cataract **Chlorpromazine** skin/conj hyperpigmentation, cataracts, and verticillata, and *pigmentary retinopathy?* Yes but...

- Can chlorpromazine cause pigmentary retinopathy? It can indeed. But...for OKAP purposes it's probably best to think of them as chlorpromazine ←→cataracts, etc,
- IS and thioridazine ← → pigmentary retinopathy.
- Rifabutin
- Digitalis

noos a crystalline hopathy

ises nyctalopia

- Yellow tinting of vision
- Causes uveitis with hypopyon

## Q



- Chlorpromazine (Thorazine)
- Thioridazine (Mellaril)
- Tamoxifen?
- Sildenafil (Viagra)
- Cidofovir
- Isotretinoin (Accutane)
- Rifabutin
- Digitalis

- Blue tinting of vision
- Retinopathy rare at doses <800 mg/d</li>
- Blair Witch cataract
- Iritis, hypotony can develop
- Causes a crystalline retinopathy
- Causes nyctalopia
- Yellow tinting of vision
- Causes uveitis with hypopyon





- Chlorpromazine (Thorazine)
- Thioridazine (Mellaril)
- Tamoxifen
- Sildenafil (Viagra)
- Cidofovir
- Isotretinoin (Accutane)
- Rifabutin
- Digitalis

- Blue tinting of vision
- Retinopathy rare at doses <800 mg/d</li>
- Blair Witch cataract
- Iritis, hypotony can develop
- Causes a crystalline retinopathy
- Causes nyctalopia
- Yellow tinting of vision
- Causes uveitis with hypopyon

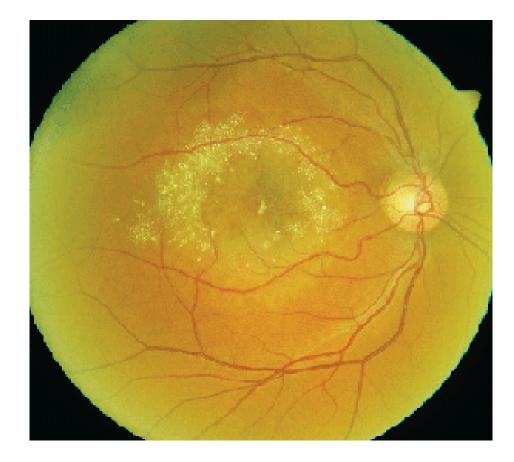



Tamoxifen retinopathy





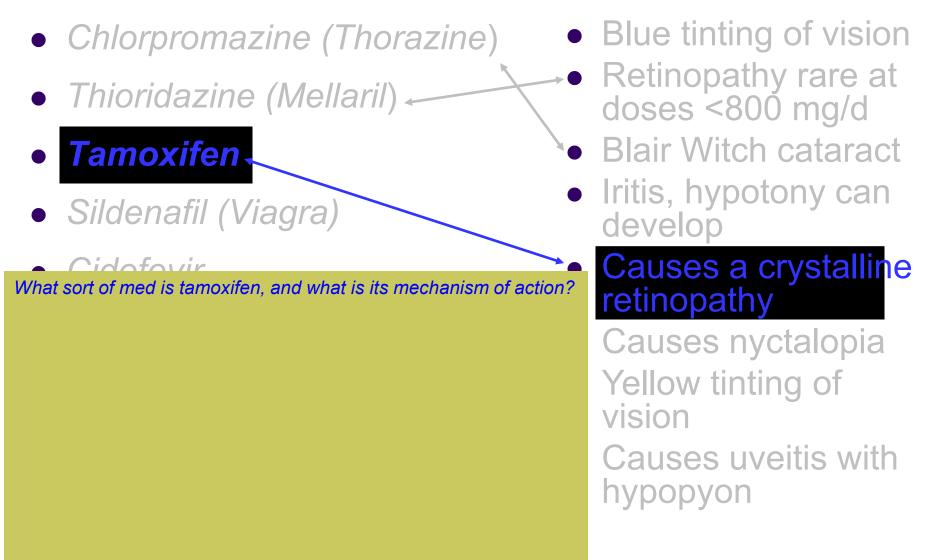





 Blue tinting of vision • Chlorpromazine (Thorazine) Retinopathy rare at • Thioridazine (Mellaril) doses <800 mg/d Tamoxifen Blair Witch cataract Iritis, hypotony can Sildenafil (Viagra) develop Causes a crystalline Cidafovir What sort of med is tamoxifen, and what is its mechanism of action? retinopathy An antiestrogen, it works by binding the estrogen receptor Causes nyctalopia Yellow tinting of vision Causes uveitis with hypopyon

## Q

#### Systemic Meds and Ocular Toxicity



- Chlorpromazine (Thorazine)
- Thioridazine (Mellaril) +
- Tamoxifen
- Sildenafil (Viagra)
  - Cidofovir

What sort of med is tamoxifen, and what is its mechanism of action? An antiestrogen, it works by binding the estrogen receptor

What is the most common indications for tamoxifen therapy?

- Blue tinting of vision
  Retinopathy rare at doses <800 mg/d</li>
- Blair Witch cataract
- Iritis, hypotony can develop

Causes a crystalline retinopathy



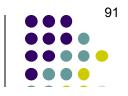

- Chlorpromazine (Thorazine)
- Thioridazine (Mellaril) +
- Tamoxifen
- Sildenafil (Viagra)
  - Cidofovir

What sort of med is tamoxifen, and what is its mechanism of action? An antiestrogen, it works by binding the estrogen receptor

What is the most common indications for tamoxifen therapy? Hormone-receptor-positive breast cancer

- Blue tinting of vision
  Retinopathy rare at doses <800 mg/d</li>
- Blair Witch cataract
- Iritis, hypotony can develop

Causes a crystalline retinopathy



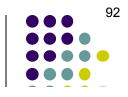

- Chlorpromazine (Thorazine)
- Thioridazine (Mellaril) +
- Tamoxifen
- Sildenafil (Viagra)
  - Cidofovir

What sort of med is tamoxifen, and what is its mechanism of action? An antiestrogen, it works by binding the estrogen receptor

What is the most common indications for tamoxifen therapy? Hormone-receptor-positive breast cancer

What is a typical daily adult dose of tamoxifen?

- Blue tinting of vision
  Retinopathy rare at doses <800 mg/d</li>
- Blair Witch cataract
- Iritis, hypotony can develop

Causes a crystalline retinopathy

## Q

#### Systemic Meds and Ocular Toxicity

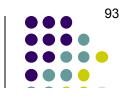

- Chlorpromazine (Thorazine)
- Thioridazine (Mellaril) +
- Tamoxifen
- Sildenafil (Viagra)
  - Cidofovir

What sort of med is tamoxifen, and what is its mechanism of action? An antiestrogen, it works by binding the estrogen receptor

What is the most common indications for tamoxifen therapy? Hormone-receptor-positive breast cancer

*What is a typical daily adult dose of tamoxifen?* 20 mg

- Blue tinting of vision
  Retinopathy rare at doses <800 mg/d</li>
- Blair Witch cataract
- Iritis, hypotony can develop

Causes a crystalline retinopathy

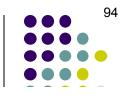

- Chlorpromazine (Thorazine)
- Thioridazine (Mellaril) +
- Tamoxifen
- Sildenafil (Viagra)
  - Cidofovir

What sort of med is tamoxifen, and what is its mechanism of action? An antiestrogen, it works by binding the estrogen receptor

What is the most common indications for tamoxifen therapy? Hormone-receptor-positive breast cancer

*What is a typical daily adult dose of tamoxifen?* 20 mg

At what daily and total doses of tamoxifen does the risk of retinopathy increase? Daily: Cumulative:

- Blue tinting of vision
  Retinopathy rare at doses <800 mg/d</li>
- Blair Witch cataract
- Iritis, hypotony can develop

# Causes a crystalline retinopathy



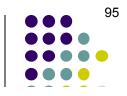

- Chlorpromazine (Thorazine)
- Thioridazine (Mellaril) +
- Tamoxifen
- Sildenafil (Viagra)
  - Cidofovir

What sort of med is tamoxifen, and what is its mechanism of action? An antiestrogen, it works by binding the estrogen receptor

What is the most common indications for tamoxifen therapy? Hormone-receptor-positive breast cancer

*What is a typical daily adult dose of tamoxifen?* 20 mg

At what daily and total doses of tamoxifen does the risk of retinopathy increase? Daily: >200mg Cumulative:

- Blue tinting of vision
  Retinopathy rare at doses <800 mg/d</li>
- Blair Witch cataract
- Iritis, hypotony can develop

# Causes a crystalline retinopathy

## Q

#### Systemic Meds and Ocular Toxicity

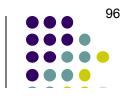

- Chlorpromazine (Thorazine)
- Thioridazine (Mellaril) +
- Tamoxifen
- Sildenafil (Viagra)
  - Cidofovir

What sort of med is tamoxifen, and what is its mechanism of action? An antiestrogen, it works by binding the estrogen receptor

What is the most common indications for tamoxifen therapy? Hormone-receptor-positive breast cancer

*What is a typical daily adult dose of tamoxifen?* 20 mg

At what daily and total doses of tamoxifen does the risk of retinopathy increase? Daily: >200mg Cumulative:

- Blue tinting of vision
  Retinopathy rare at doses <800 mg/d</li>
- Blair Witch cataract
- Iritis, hypotony can develop

# Causes a crystalline retinopathy



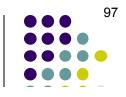

- Chlorpromazine (Thorazine)
- Thioridazine (Mellaril) +
- Tamoxifen
- Sildenafil (Viagra)
  - Cidofovir

What sort of med is tamoxifen, and what is its mechanism of action? An antiestrogen, it works by binding the estrogen receptor

What is the most common indications for tamoxifen therapy? Hormone-receptor-positive breast cancer

*What is a typical daily adult dose of tamoxifen?* 20 mg

At what daily and total doses of tamoxifen does the risk of retinopathy increase? Daily: >200mg Cumulative: >100g

- Blue tinting of vision
  Retinopathy rare at doses <800 mg/d</li>
- Blair Witch cataract
- Iritis, hypotony can develop

# Causes a crystalline retinopathy

Q



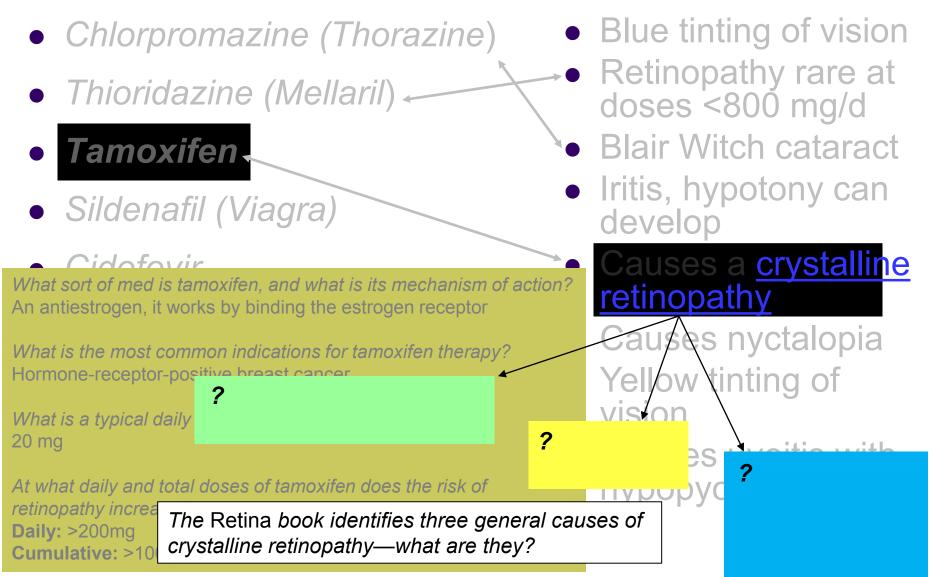





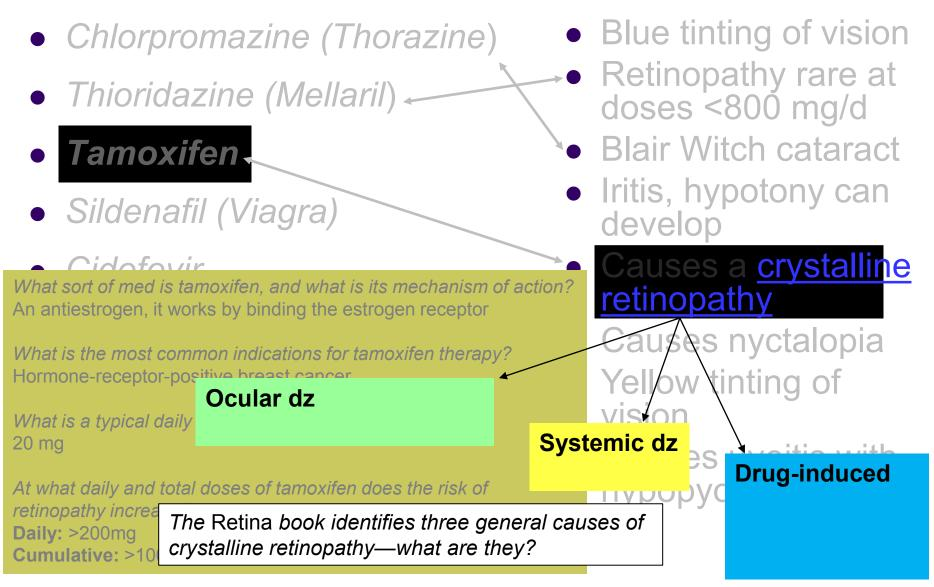



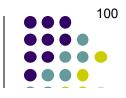

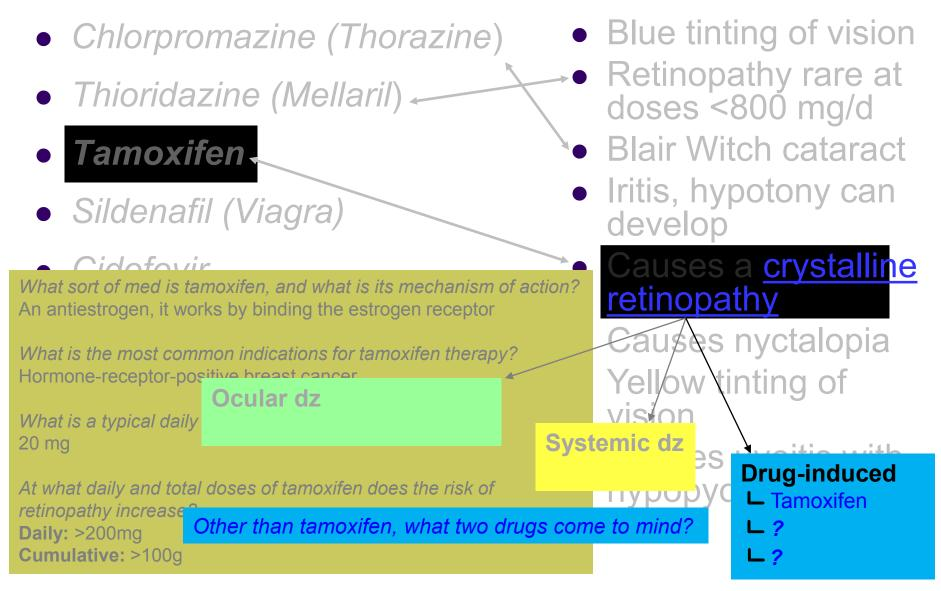





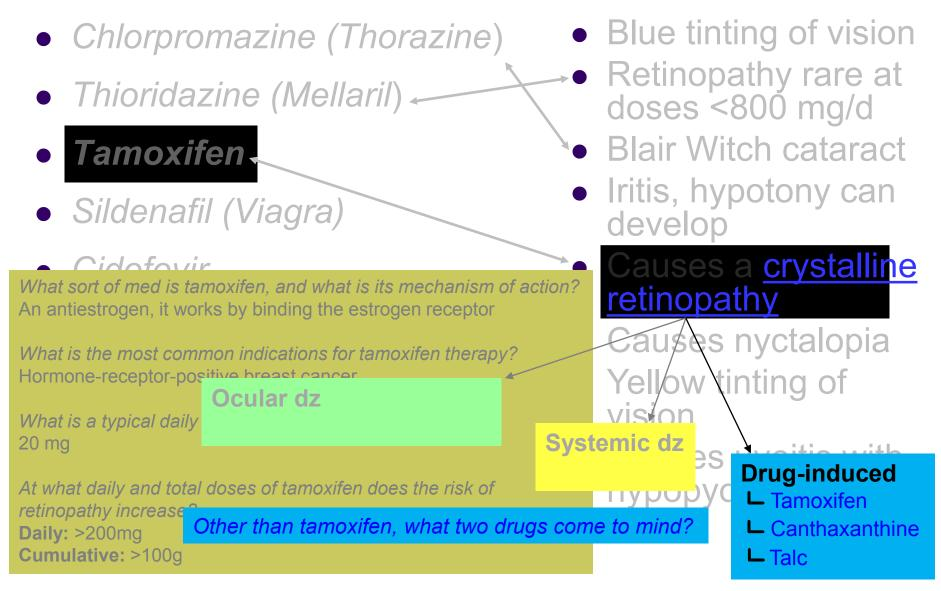





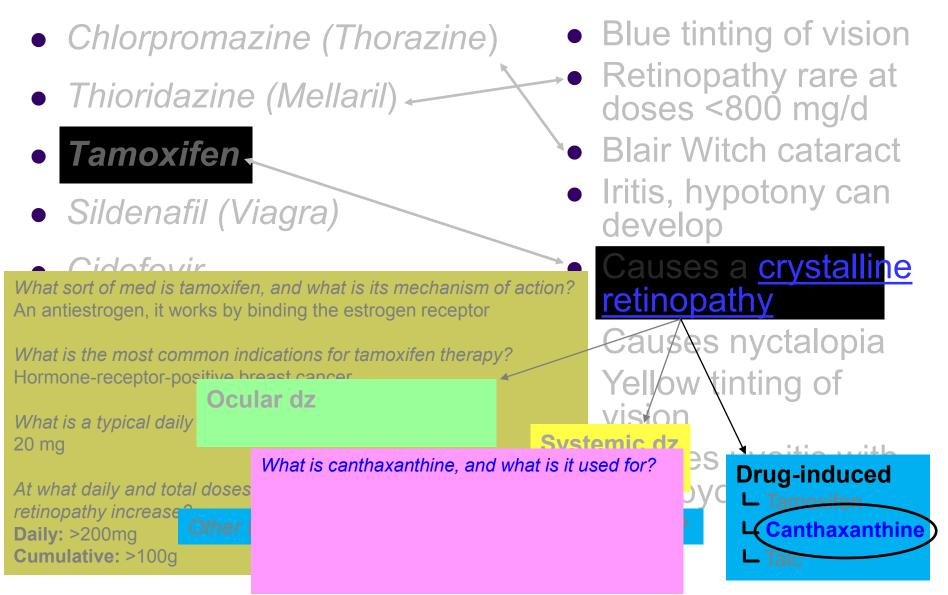



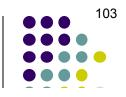

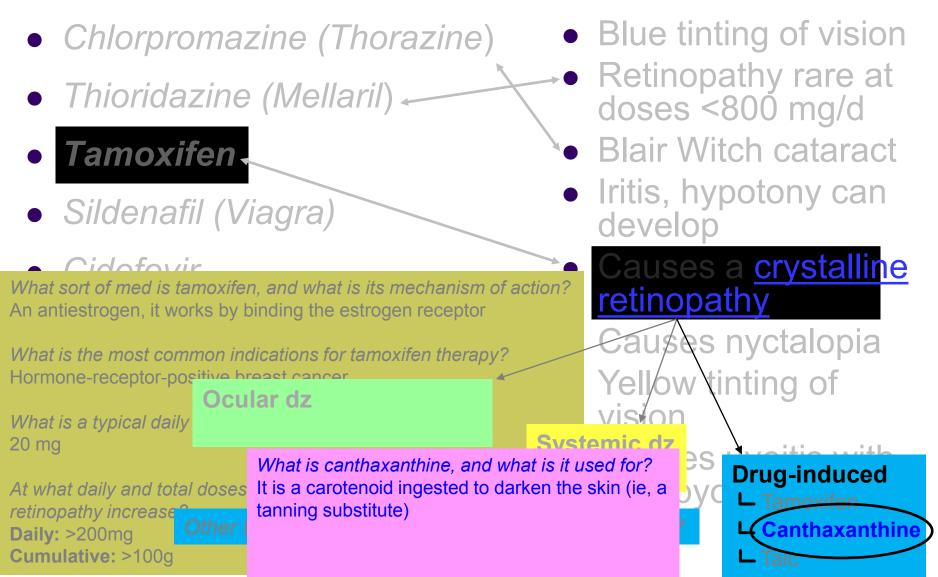



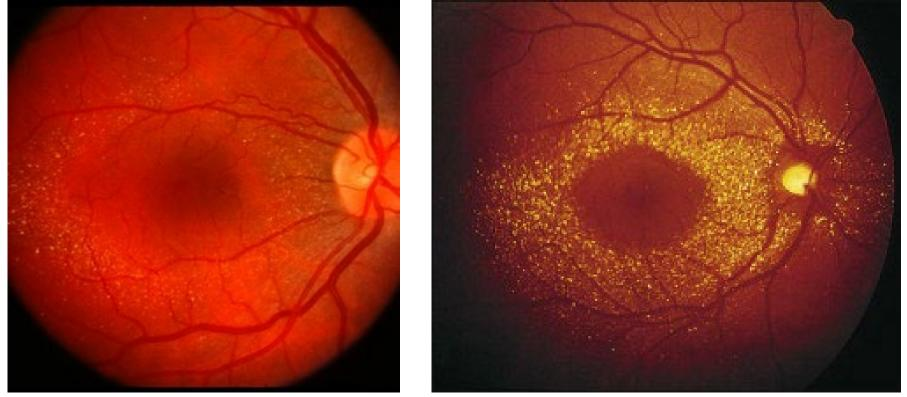

Canthaxanthine crystalline retinopathy





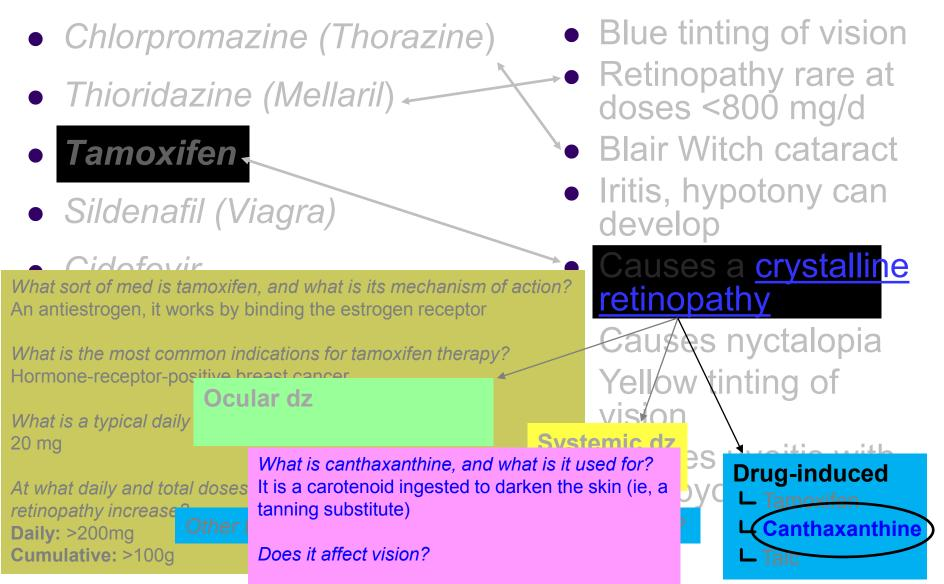





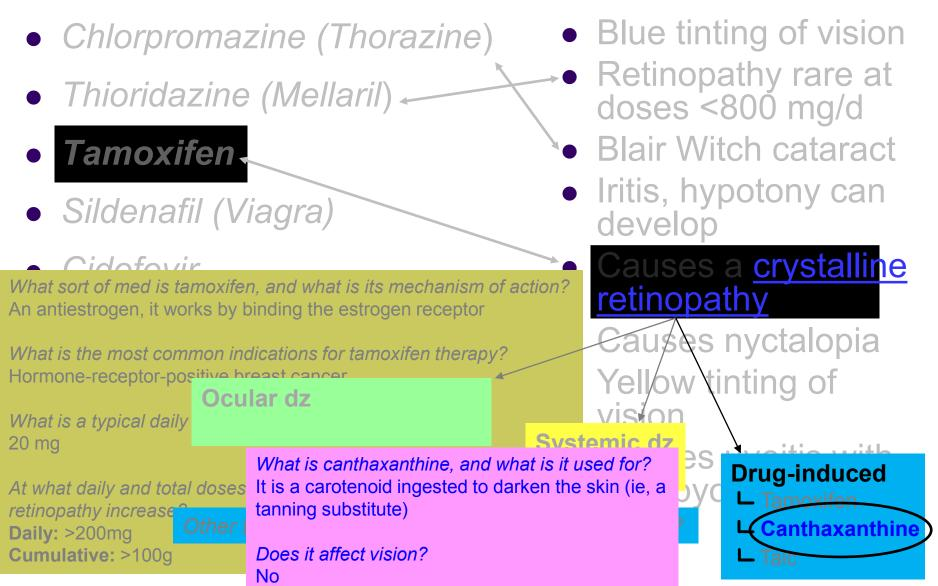





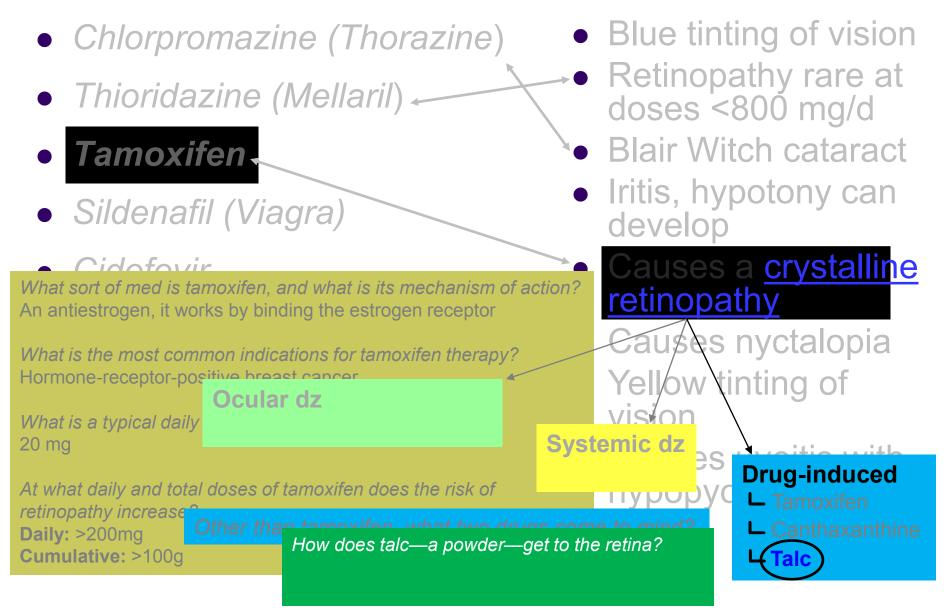





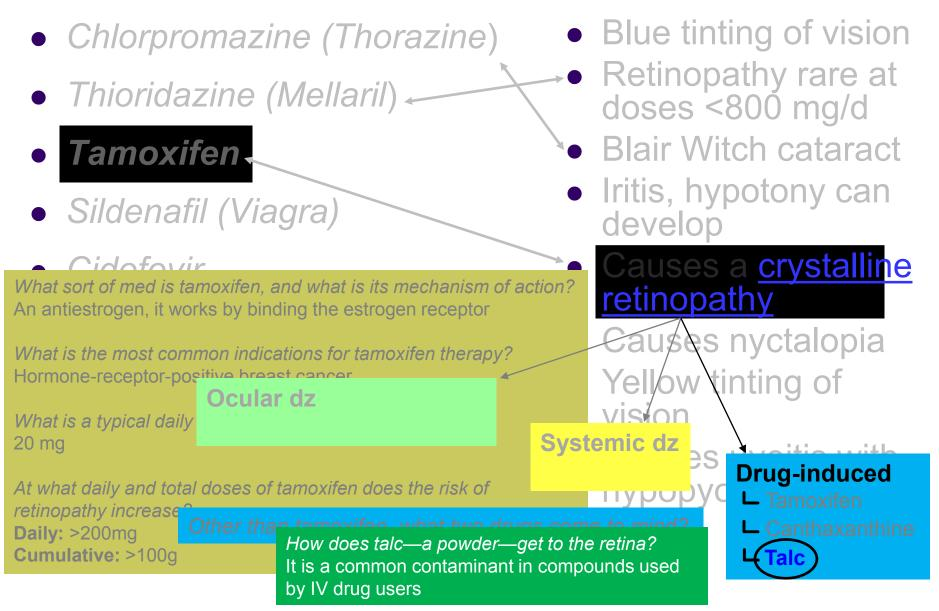

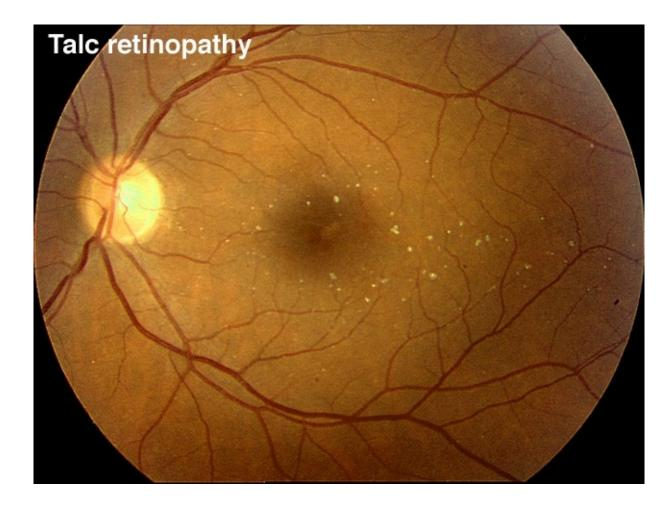



Talc retinopathy





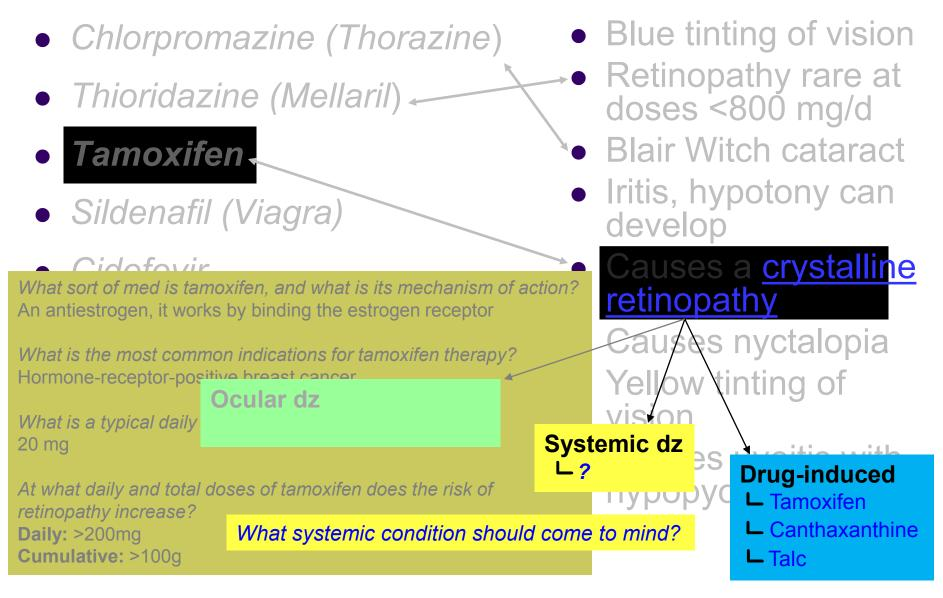





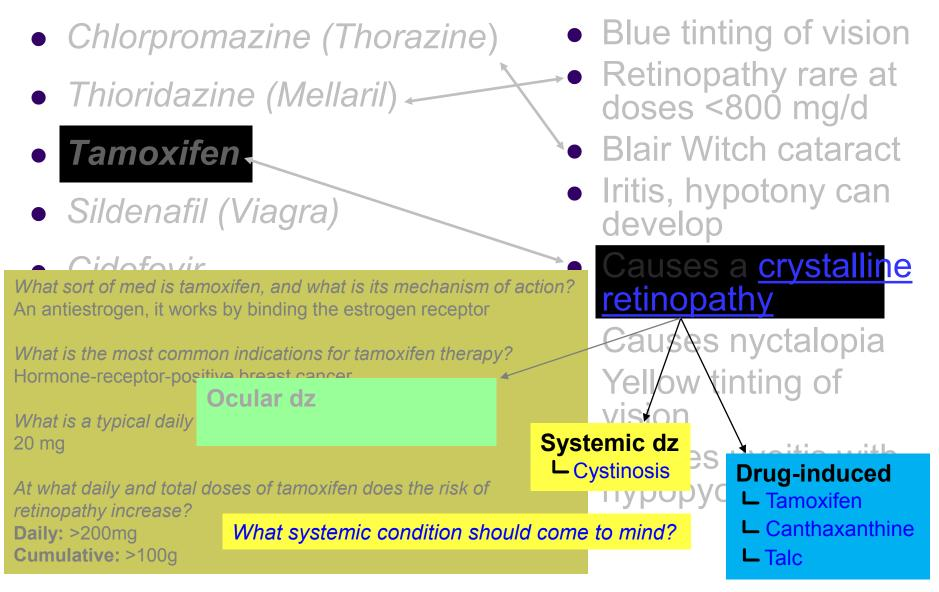





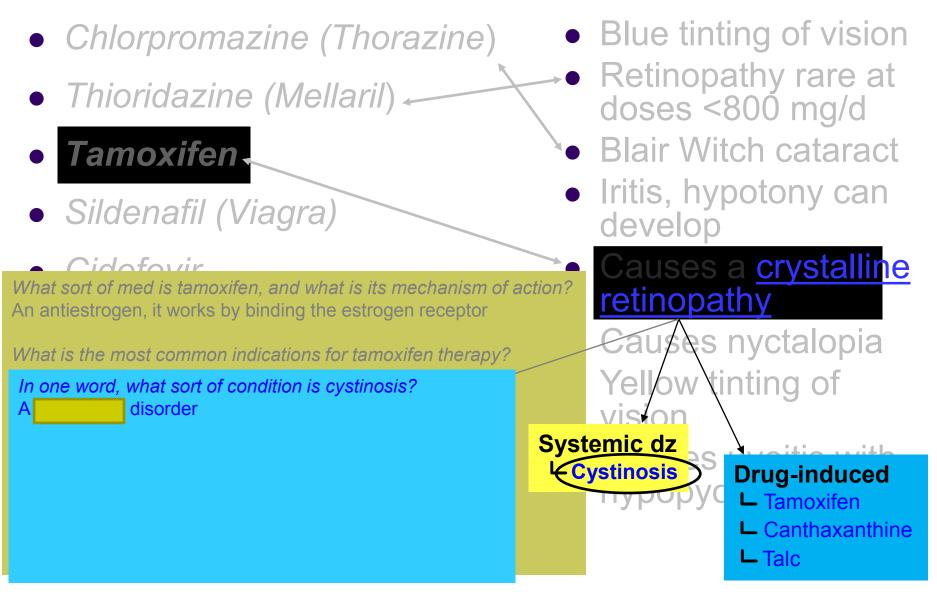





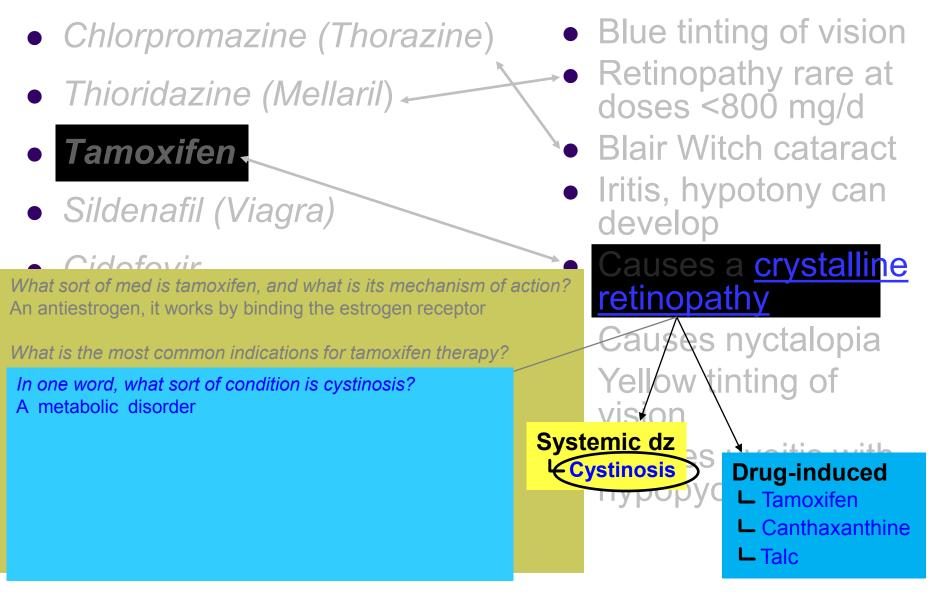

## Q



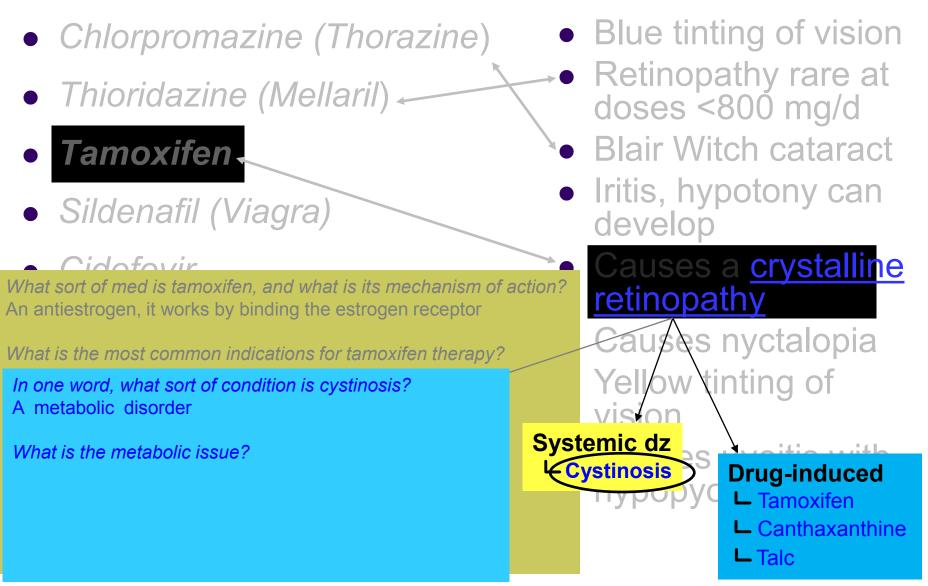





- Chlorpromazine (Thorazine)
- Thioridazine (Mellaril) +
- Tamoxifen -
- Sildenafil (Viagra)
  - Cidofovir

What sort of med is tamoxifen, and what is its mechanism of action? An antiestrogen, it works by binding the estrogen receptor

What is the most common indications for tamoxifen therapy?

*In one word, what sort of condition is cystinosis?* A metabolic disorder

What is the metabolic issue? The amino acid cystine cannot be properly disposed of, and accumulates in organs

- Blue tinting of vision
  Retinopathy rare at doses <800 mg/d</li>
- Blair Witch cataract
- Iritis, hypotony can develop
  - Causes a <u>crystalline</u> retinopathy
  - Causes nyctalopia Yellow tinting of

**Drug-induced** 

└─ Canthaxanthine

L Tamoxifen

L Talc

Systemic dz

Cystinosis

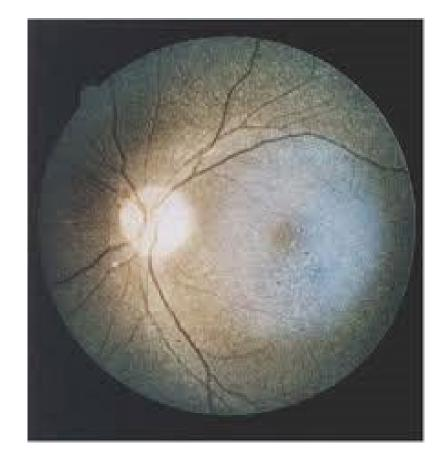

Crystalline retinopathy in cystinosis

## Q

#### Systemic Meds and Ocular Toxicity



- Chlorpromazine (Thorazine)
- Thioridazine (Mellaril) +
- Tamoxifen -
- Sildenafil (Viagra)
  - Cidofovir

What sort of med is tamoxifen, and what is its mechanism of action? An antiestrogen, it works by binding the estrogen receptor

What is the most common indications for tamoxifen therapy?

*In one word, what sort of condition is cystinosis?* A metabolic disorder

*What is the metabolic issue?* The amino acid cystine cannot be properly disposed of, and accumulates in organs

Which organ is most profoundly affected? (It's not the eye)

- Blue tinting of vision
  Retinopathy rare at doses <800 mg/d</li>
- Blair Witch cataract
- Iritis, hypotony can develop
  - Causes a <u>crystalline</u> retinopathy
  - Causes nyctalopia Yellow tinting of

**Drug-induced** 

└─ Canthaxanthine

L Tamoxifen

L Talc

Systemic dz

Cystinosis





- Chlorpromazine (Thorazine)
- Thioridazine (Mellaril) +
- Tamoxifen -
- Sildenafil (Viagra)
  - Cidofovir

What sort of med is tamoxifen, and what is its mechanism of action? An antiestrogen, it works by binding the estrogen receptor

What is the most common indications for tamoxifen therapy?

*In one word, what sort of condition is cystinosis?* A metabolic disorder

What is the metabolic issue? The amino acid cystine cannot be properly disposed of, and accumulates in organs

Which organ is most profoundly affected? (It's not the eye) The kidneys, resulting in Fanconi's syndrome

- Blue tinting of vision
  Retinopathy rare at doses <800 mg/d</li>
- Blair Witch cataract
- Iritis, hypotony can develop
  - Causes a <u>crystalline</u> retinopathy
  - Causes nyctalopia Yellow tinting of

**Drug-induced** 

└─ Canthaxanthine

L Tamoxifen

L Talc

Systemic dz

Cystinosis

## Q

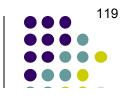

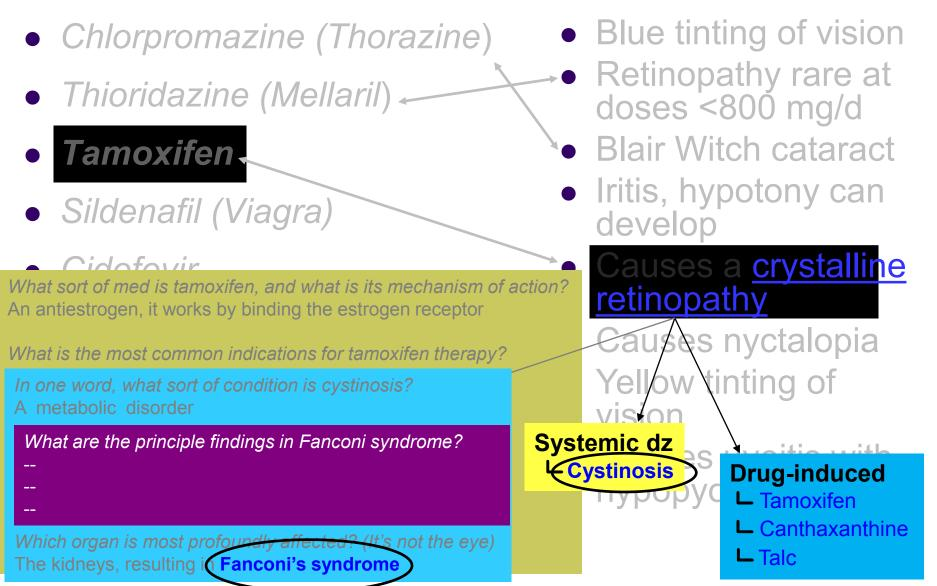





- Chlorpromazine (Thorazine)
- Thioridazine (Mellaril) +
- Tamoxifen -
- Sildenafil (Viagra)
  - Cidofovir

What sort of med is tamoxifen, and what is its mechanism of action? An antiestrogen, it works by binding the estrogen receptor

What is the most common indications for tamoxifen therapy?

*In one word, what sort of condition is cystinosis?* A metabolic disorder

What are the principle findings in Fanconi syndrome?

- --Failure to thrive→growth failure→short stature/dwarfism
- --Rickets
- --Progressive renal failure→ESRD

Which organ is most profoundly affected? (It's not the eye) The kidneys, resulting in **Fanconi's syndrome** 

- Blue tinting of vision
  Retinopathy rare at doses <800 mg/d</li>
- Blair Witch cataract
- Iritis, hypotony can develop

Causes a <u>crystalline</u> retinopathy

**Drug-induced** 

└─ Canthaxanthine

L Tamoxifen

L Talc

Causes nyctalopia Yellow tinting of

Systemic dz

Cystinosis





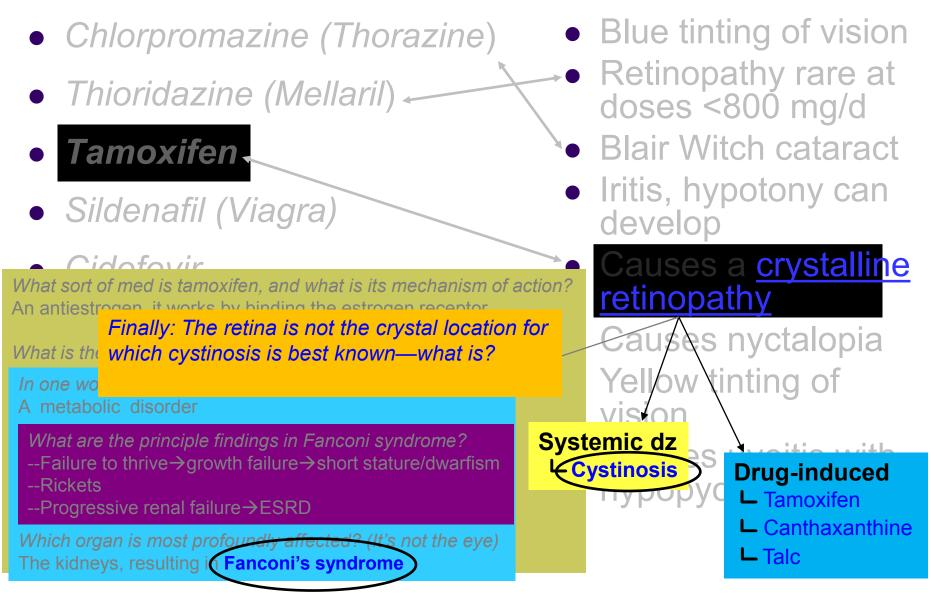





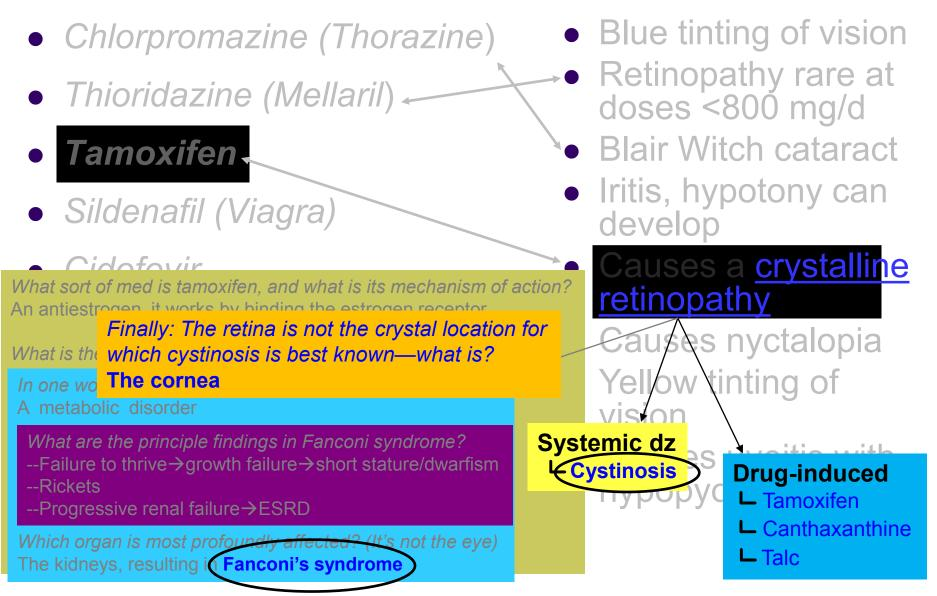

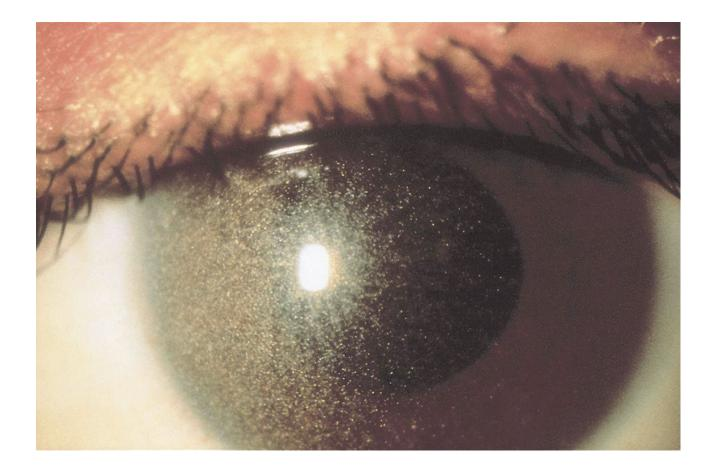

Corneal crystals in cystinosis







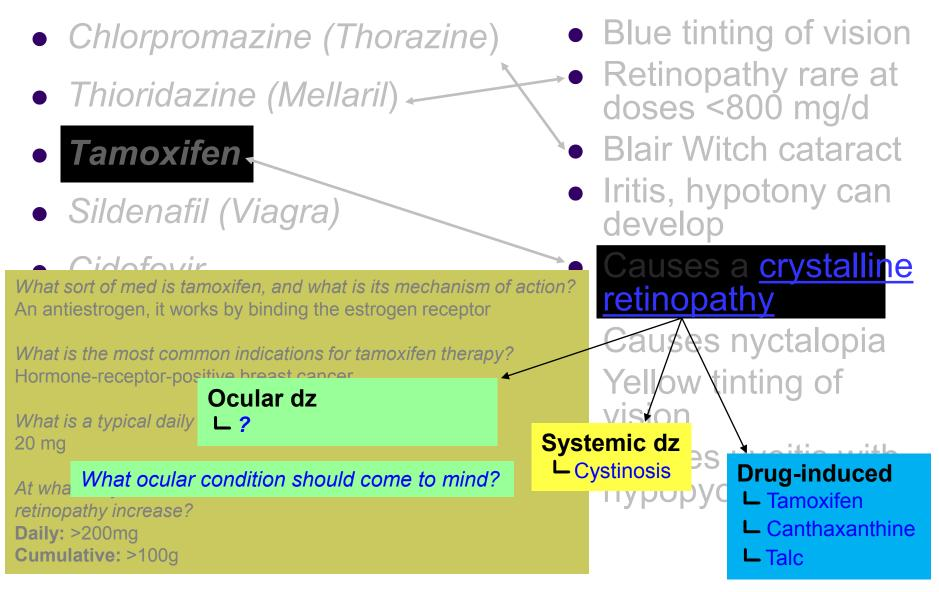





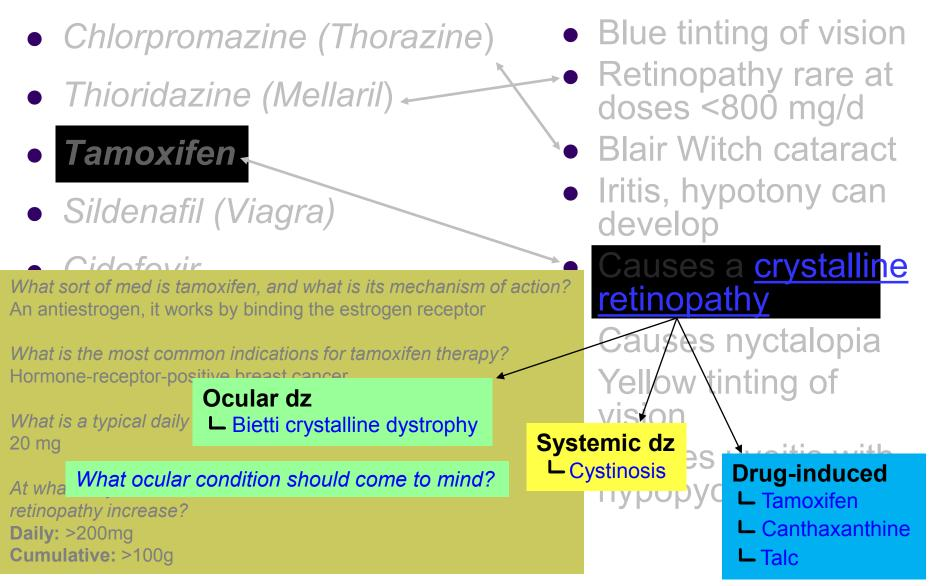





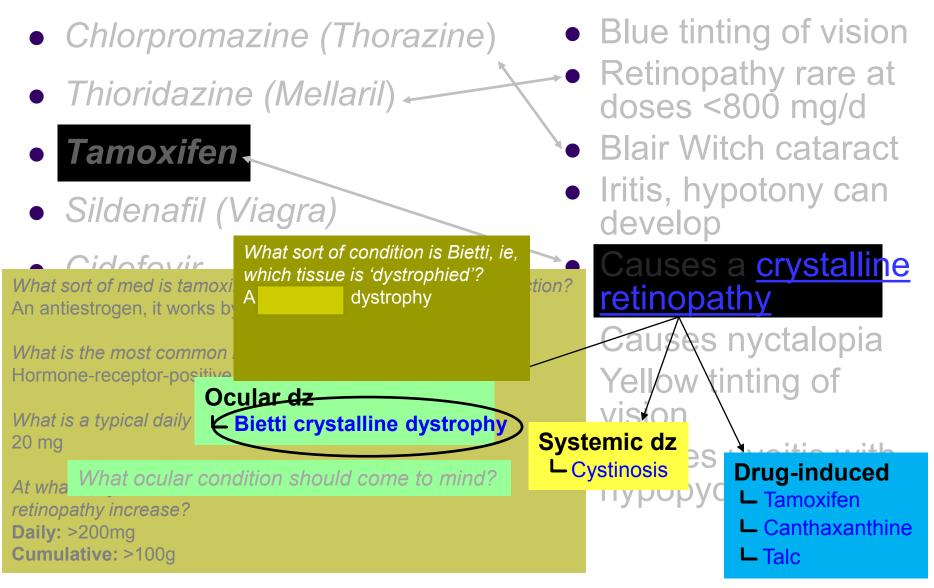





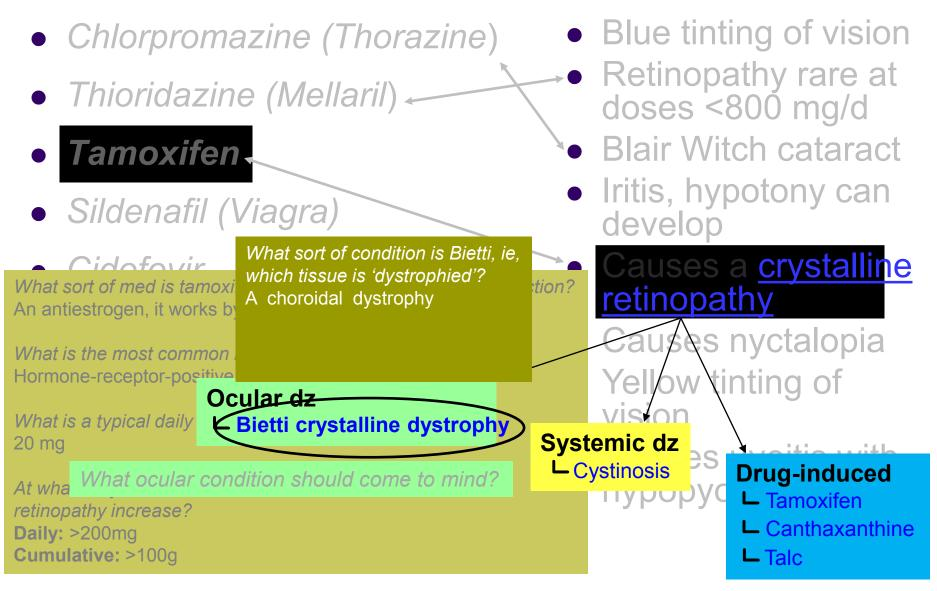

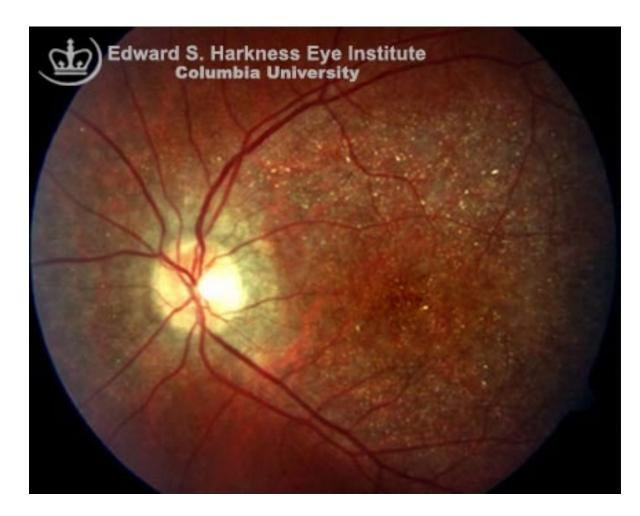



Bietti crystalline dystrophy





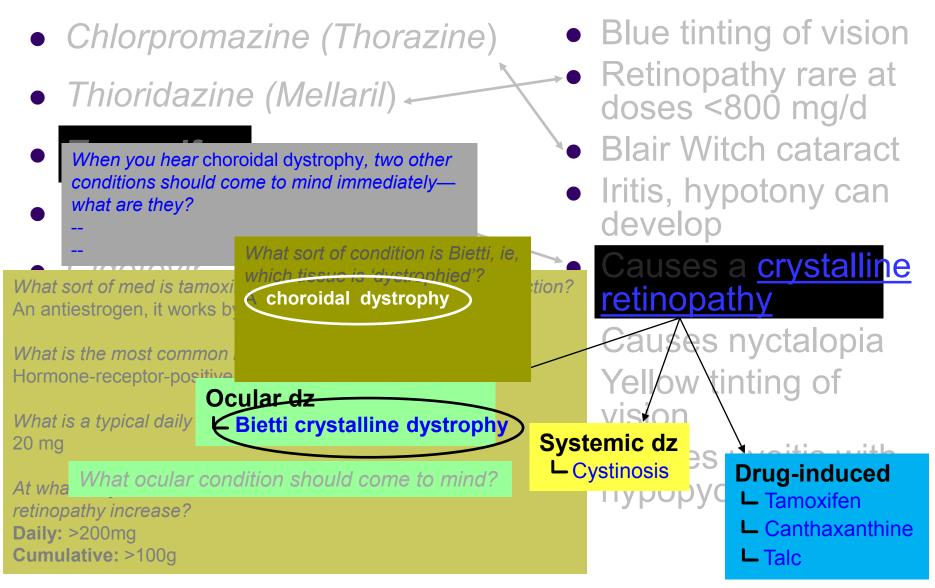





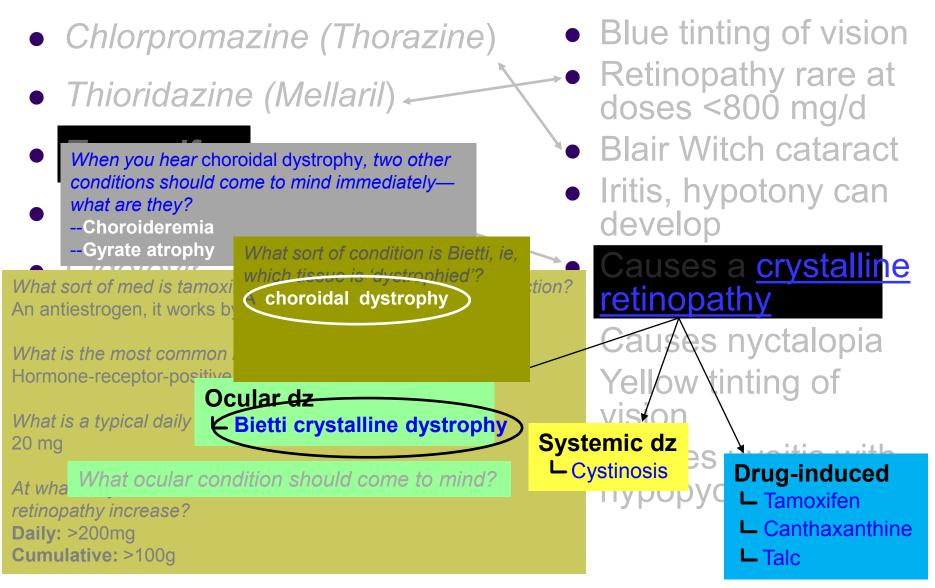





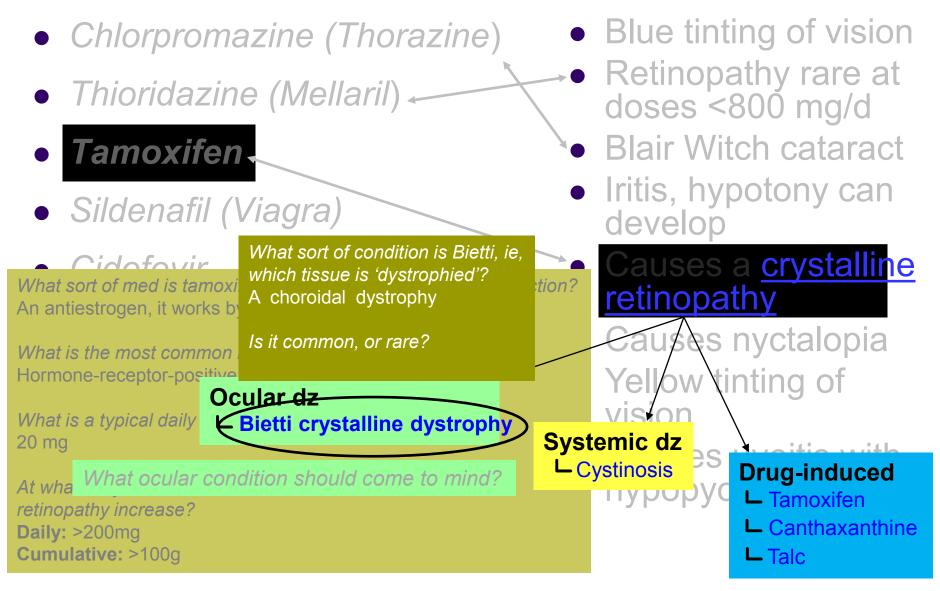





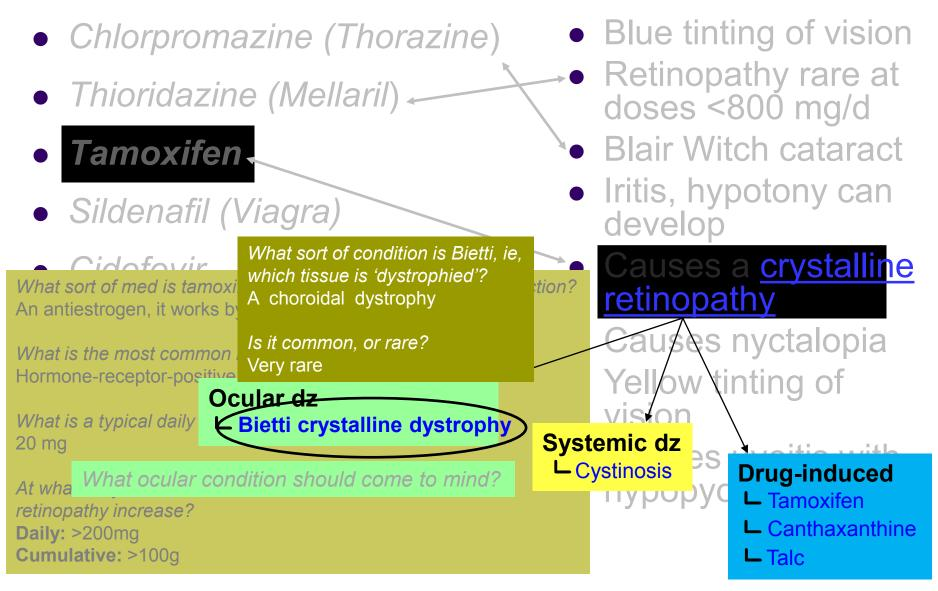



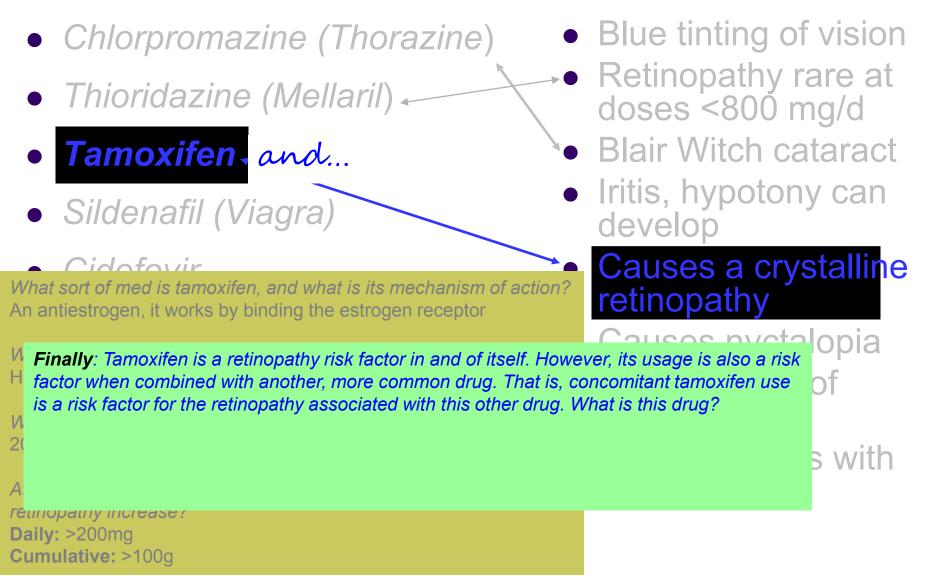





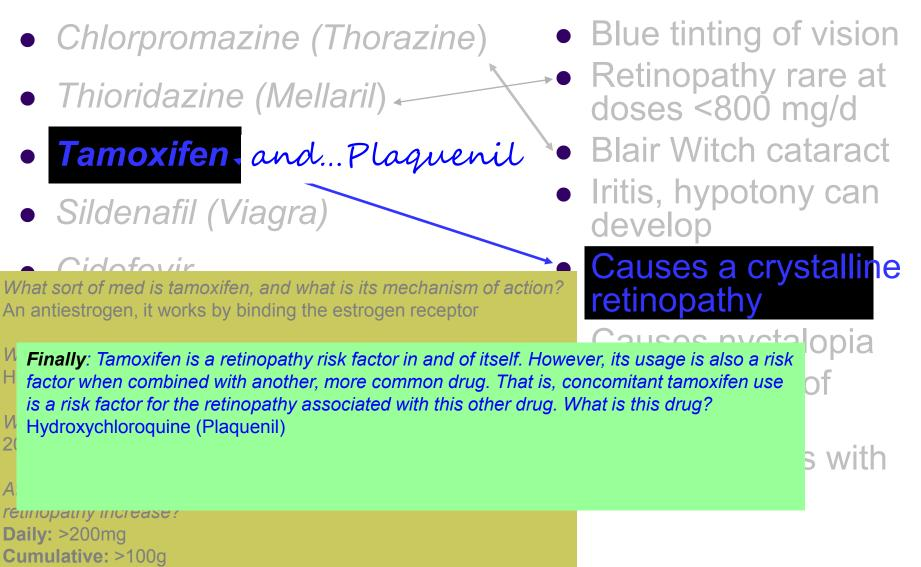

2



 Blue tinting of vision Chlorpromazine (Thorazine) Retinopathy rare at Thioridazine (Mellaril) doses <800 mg/d Tamoxifen, and ... Plaquenil Blair Witch cataract Iritis, hypotony can Sildenafil (Viagra develop Causes a crystalline Cidofovir What sort of med is tamoxifen, and what is its mechanism of action? retinopathy An antiestrogen, it works by binding the estrogen receptor usos pystalonia Finally: Tamoxifen is a retinopathy risk factor in and of itself. However, its usage is also a risk factor when combined with another, more common drug. That is, concomitant tamoxifen use is a risk factor for the retinopathy associated with this other drug. What is this drug? Hydroxychloroguine (Plaguenil) s with Does tamoxifen in conjunction with Plaquenil cause or exacerbate a crystalline maculopathy? reimopainy micrease? **Daily:** >200mg Cumulative: >100g



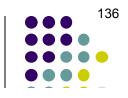

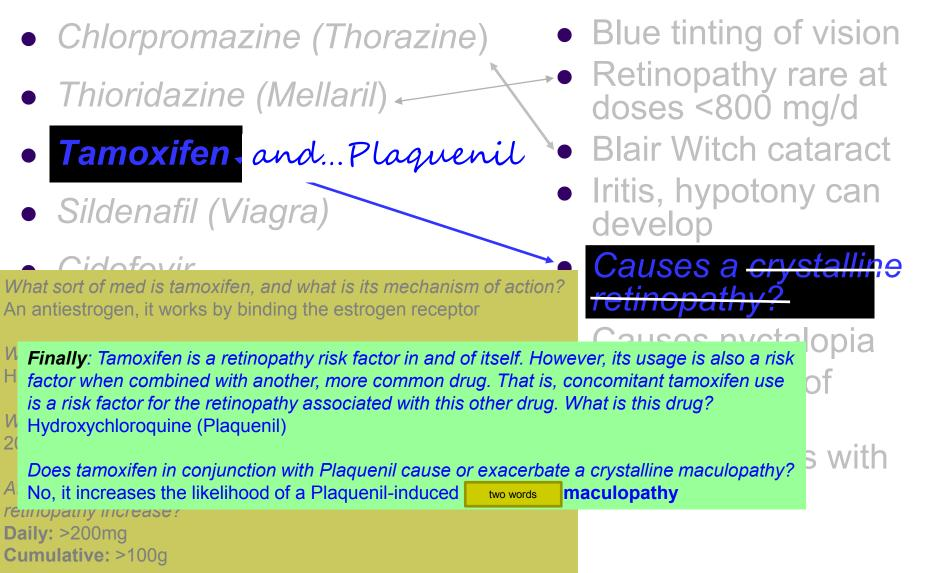







- Thioridazine (Mellaril) ←
- Tamoxifen, and ... Plaquenil
- Sildenafil (Viagra
  - Cidofovir

What sort of med is tamoxifen, and what is its mechanism of action? An antiestrogen, it works by binding the estrogen receptor

- Blue tinting of vision
  Retinopathy rare at doses <800 mg/d</li>
- Blair Witch cataract
- Iritis, hypotony can develop

Causes a bull's eye maculopathy!

Causos nyetalopia

Finally: Tamoxifen is a retinopathy risk factor in and of itself. However, its usage is also a risk factor when combined with another, more common drug. That is, concomitant tamoxifen use is a risk factor for the retinopathy associated with this other drug. What is this drug?
 Hydroxychloroquine (Plaquenil)

Does tamoxifen in conjunction with Plaquenil cause or exacerbate a crystalline maculopathy? S With No, it increases the likelihood of a Plaquenil-induced bull's eye maculopathy

#### Daily: >200mg Cumulative: >100g

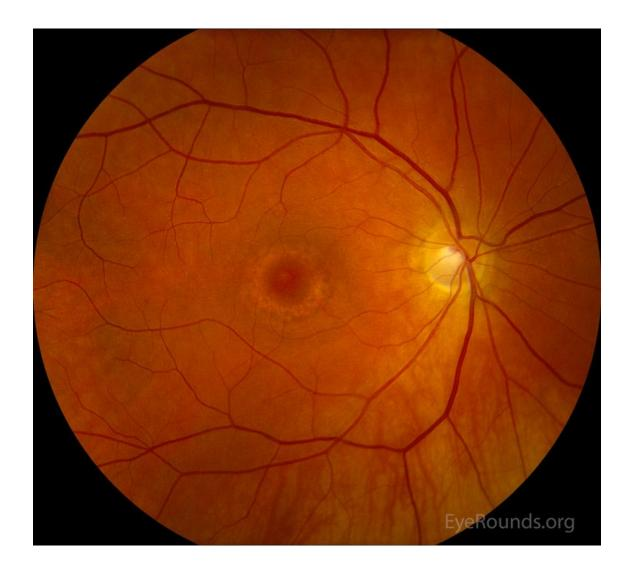



#### Tamoxifen + Plaquenil: Bull's eye maculopathy

## Q



- Chlorpromazine (Thorazine)
- Thioridazine (Mellaril)
- Tamoxifen 🗸
- Sildenafil (Viagra)?
- Cidofovir
- Isotretinoin (Accutane)
- Rifabutin
- Digitalis

- Blue tinting of vision
- Retinopathy rare at doses <800 mg/d</li>
- Blair Witch cataract
- Iritis, hypotony can develop
- Causes a crystalline retinopathy
- Causes nyctalopia
- Yellow tinting of vision
- Causes uveitis with hypopyon





- Chlorpromazine (Thorazine)
- Thioridazine (Mellaril) •
- Tamoxifen •
- Sildenafil (Viagra)
- Cidofovir
- Isotretinoin (Accutane)
- Rifabutin
- Digitalis

### Blue tinting of vision

- Retinopathy rare at doses <800 mg/d
- Blair Witch cataract
- Iritis, hypotony can develop
- Causes a crystalline retinopathy
- Causes nyctalopia
- Yellow tinting of vision
- Causes uveitis with hypopyon





- Chlorpromazine (Thorazine)
- Thioridazine (Mellaril)
- Tamoxifen 🗸
- Sildenafil (Viagra)
- Cidofovir
- Isotretinoin (Accutane)
- Rifabutin
- Digitalis

What class of med is sildenafil?

vision

• Causes uveitis with hypopyon

Blue tinting of vision

Retinopathy rare at





• *Chlorpromazine (Thorazine)* 

## Blue tinting of visionRetinopathy rare at

- Thioridazine (Mellaril)
- Tamoxifen 🗸
- Sildenafil (Viagra)
- Cidofovir
- Isotretinoin (Accutane)
- Rifabutin
- Digitalis

*What class of med is sildenafil?* It is a phosphodiesterase-5 (PDE5) inhibitor

- vision
- Causes uveitis with hypopyon

Q



• Chlorpromazine (Thorazine)

## Blue tinting of visionRetinopathy rare at

- Thioridazine (Mellaril)
- Tamoxifen 🗸
- Sildenafil (Viagra)✓
- Cidofovir
- Isotretinoin (Accutane)
- Rifabutin
- Digitalis

*What class of med is sildenafil?* It is a phosphodiesterase-5 (PDE5) inhibitor

How do PDE5 inhibitors affect vision?

- vision
- Causes uveitis with hypopyon





• Chlorpromazine (Thorazine)

# Blue tinting of vision Retinopathy rare at

- Thioridazine (Mellaril)
- Tamoxifen •
- Sildenafil (Viagra)
- Cidofovir
- Isotretinoin (Accutane)
- Rifabutin
- Digitalis

*What class of med is sildenafil?* It is a phosphodiesterase-5 (PDE5) inhibitor

*How do PDE5 inhibitors affect vision?* Because they have a modest inhibitory effect on PDE-<u>6</u>, an enzyme in the phototransduction process

- vision
- Causes uveitis with hypopyon



• Chlorpromazine (Thorazine)

# Blue tinting of vision Retinopathy rare at

- Thioridazine (Mellaril)
- Tamoxifen •
- Sildenafil (Viagra)
- Cidofovir
- Isotretinoin (Accutane)
- Rifabutin
- Digitalis

*What class of med is sildenafil?* It is a phosphodiesterase-5 (PDE5) inhibitor

*How do PDE5 inhibitors affect vision?* Because they have a modest inhibitory effect on PDE-<u>6</u>, an enzyme in the phototransduction process

Is it all PDE5 inhibitors, or just sildenafil?

- vision
- Causes uveitis with hypopyon





• *Chlorpromazine (Thorazine)* 

# Blue tinting of vision Retinopathy rare at

- Thioridazine (Mellaril)
- Tamoxifen •
- Sildenafil (Viagra)✓
- Cidofovir
- Isotretinoin (Accutane)
- Rifabutin
- Digitalis

*What class of med is sildenafil?* It is a phosphodiesterase-5 (PDE5) inhibitor

*How do PDE5 inhibitors affect vision?* Because they have a modest inhibitory effect on PDE-<u>6</u>, an enzyme in the phototransduction process

*Is it all PDE5 inhibitors, or just sildenafil?* All of them can have this effect

- vision
- Causes uveitis with hypopyon



• Chlorpromazine (Thorazine)

## Blue tinting of vision Retinopathy rare at

- Thioridazine (Mellaril)
- Tamoxifen •
- Sildenafil (Viagra)✓
- Cidofovir
- Isotretinoin (Accutane)
- Rifabutin
- Digitalis

*What class of med is sildenafil?* It is a phosphodiesterase-5 (PDE5) inhibitor

*How do PDE5 inhibitors affect vision?* Because they have a modest inhibitory effect on PDE-<u>6</u>, an enzyme in the phototransduction process

*Is it all PDE5 inhibitors, or just sildenafil?* All of them can have this effect

Are the effects reversible?

vision

• Causes uveitis with hypopyon





• Chlorpromazine (Thorazine)

# Blue tinting of vision Retinopathy rare at

- Thioridazine (Mellaril)
- Tamoxifen -
- Sildenafil (Viagra)✓
- Cidofovir
- Isotretinoin (Accutane)
- Rifabutin
- Digitalis

*What class of med is sildenafil?* It is a phosphodiesterase-5 (PDE5) inhibitor

*How do PDE5 inhibitors affect vision?* Because they have a modest inhibitory effect on PDE-<u>6</u>, an enzyme in the phototransduction process

*Is it all PDE5 inhibitors, or just sildenafil?* All of them can have this effect

Are the effects reversible? Yes

vision

• Causes uveitis with hypopyon



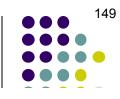

- Chlorpromazine (Thorazine)
- Thioridazine (Mellaril)
- Tamoxifen 🗸
- Sildenafil (Viagra)

Sildenafil has another, unrelated ocular effect. What is it?

*What class of med is sildenafil?* It is a phosphodiesterase-5 (PDE5) inhibitor

*How do PDE5 inhibitors affect vision?* Because they have a modest inhibitory effect on PDE-<u>6</u>, an enzyme in the phototransduction process

> *DE5 inhibitors, or just sildenafil?* m can have this effect

effects reversible?

vision

• Causes uveitis with hypopyon

Blue tinting of vision







- Chlorpromazine (Thorazine)
- Thioridazine (Mellaril)
- Tamoxifen 🗸

• Sildenafil (Viagra)\*

Sildenafil has another, unrelated ocular effect. What is it? It can cause serous retinal detachments, mimicking central serous chorioretinopathy (CSCR)

What class of med is sildenafil? It is a phosphodiesterase-5 (PDE5) inhibitor

*How do PDE5 inhibitors affect vision?* Because they have a modest inhibitory effect on PDE-<u>6</u>, an enzyme in the phototransduction process

> *DE5 inhibitors, or just sildenafil?* m can have this effect

effects reversible?

vision

• Causes uveitis with hypopyon

Blue tinting of vision





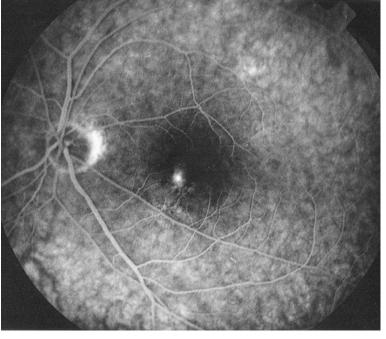



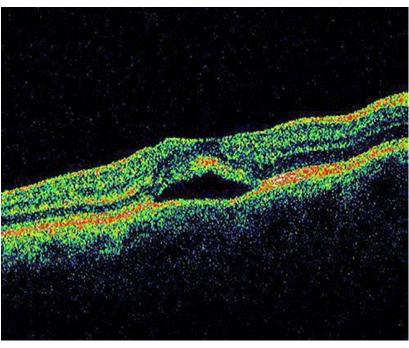

OCT

CSR-like finding in a sildenafil pt



- Chlorpromazine (Thorazine)
- Thioridazine (Mellaril)
- Tamoxifen 🗸

• Sildenafil (Viagra)\*

Sildenafil has another, unrelated ocular effect. What is it? It can cause serous retinal detachments, mimicking central serous chorioretinopathy (CSCR)

Is this manifestation common, or rare?

#### mabath

• Digitalis

*What class of med is sildenafil?* It is a phosphodiesterase-5 (PDE5) inhibitor

*How do PDE5 inhibitors affect vision?* Because they have a modest inhibitory effect on PDE-<u>6</u>, an enzyme in the phototransduction process

> *DE5 inhibitors, or just sildenafil?* m can have this effect

effects reversible?

vision

• Causes uveitis with hypopyon

Blue tinting of vision





- Chlorpromazine (Thorazine)
- Thioridazine (Mellaril)
- Tamoxifen 🗸

• Sildenafil (Viagra)\*

Sildenafil has another, unrelated ocular effect. What is it? It can cause serous retinal detachments, mimicking central serous chorioretinopathy (CSCR)

*Is this manifestation common, or rare?* It is quite rare

парат



*What class of med is sildenafil?* It is a phosphodiesterase-5 (PDE5) inhibitor

*How do PDE5 inhibitors affect vision?* Because they have a modest inhibitory effect on PDE-<u>6</u>, an enzyme in the phototransduction process

> *DE5 inhibitors, or just sildenafil?* m can have this effect

effects reversible?

vision

• Causes uveitis with hypopyon

Blue tinting of vision

It is

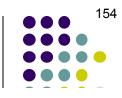

- Chlorpromazine (Thorazine)
- Thioridazine (Mellaril)
- Tamoxifen 🗸

• Sildenafil (Viagra)\*

Sildenafil has another, unrelated ocular effect. What is it? It can cause serous retinal detachments, mimicking central serous chorioretinopathy (CSCR)

What med is the classic cause of CSCR?

What class of med is sildenafil? It is a phosphodiesterase-5 (PDE5) inhibitor

*How do PDE5 inhibitors affect vision?* Because they have a modest inhibitory effect on PDE-<u>6</u>, an enzyme in the phototransduction process

> *DE5 inhibitors, or just sildenafil?* m can have this effect

effects reversible?

vision

• Causes uveitis with hypopyon

Blue tinting of vision





- Chlorpromazine (Thorazine)
- Thioridazine (Mellaril)
- Tamoxifen 🗸

• Sildenafil (Viagra)\*

Sildenafil has another, unrelated ocular effect. What is it? It can cause serous retinal detachments, mimicking central serous chorioretinopathy (CSCR)

*Is What med is the* classic *cause of* CSCR?

What class of med is sildenafil? It is a phosphodiesterase-5 (PDE5) inhibitor

*How do PDE5 inhibitors affect vision?* Because they have a modest inhibitory effect on PDE-<u>6</u>, an enzyme in the phototransduction process

> *DE5 inhibitors, or just sildenafil?* m can have this effect

effects reversible?

vision

• Causes uveitis with hypopyon

Blue tinting of vision



- Chlorpromazine (Thorazine)
- Thioridazine (Mellaril)
- Tamoxifen 🗸

• Sildenafil (Viagra)\*

*What class of med is sildenafil?* It is a phosphodiesterase-5 (PDE5) inhibitor

*How do PDE5 inhibitors affect vision?* Because they have a modest inhibitory effect on PDE-<u>6</u>, an enzyme in the phototransduction process

Sildenafil has another, unrelated ocular effect. What is it? It can cause serous retinal detachments, mimicking central serous chorioretinopathy (CSCR)

What med is the classic cause of CSCR?

What (other) med is yet another cause of CSCR? (You've probably never heard of it--I know I hadn't.) *DE5 inhibitors, or just sildenafil?* m can have this effect

effects reversible?

vision

• Causes uveitis with hypopyon

Blue tinting of vision





- Chlorpromazine (Thorazine)
- Thioridazine (Mellaril)
- Tamoxifen 🗸

• Sildenafil (Viagra)\*

*What class of med is sildenafil?* It is a phosphodiesterase-5 (PDE5) inhibitor

*How do PDE5 inhibitors affect vision?* Because they have a modest inhibitory effect on PDE-<u>6</u>, an enzyme in the phototransduction process

Sildenafil has another, unrelated ocular effect. What is it? It can cause serous retinal detachments, mimicking central serous chorioretinopathy (CSCR)

What med is the classic cause of CSCR?

What (other) med is yet another cause of CSCR? (You've probably never heard of it--I know I hadn't.) **MEK inhibitors**  *DE5 inhibitors, or just sildenafil?* m can have this effect

effects reversible?

vision

• Causes uveitis with hypopyon

Blue tinting of vision



- Chlorpromazine (Thorazine)
- Thioridazine (Mellaril)
- Tamoxifen 🗸

● Sildenafil (Viagra)\*

*What class of med is sildenafil?* It is a phosphodiesterase-5 (PDE5) inhibitor

*How do PDE5 inhibitors affect vision?* Because they have a modest inhibitory effect on PDE-<u>6</u>, an enzyme in the phototransduction process

Sildenafil has another, unrelated ocular effect. What is it? It can cause serous retinal detachments, mimicking central serous chorioretinopathy (CSCR)

What med is the classic cause of CSCR?

What (other) med is yet another cause of CSCR? (You've probably never heard of it--I know I hadn't.) **MEK inhibitors** 

What are MEK inhibitors used to treat?

*DE5 inhibitors, or just sildenafil?* m can have this effect

effects reversible?

vision

• Causes uveitis with hypopyon

Blue tinting of vision





- Chlorpromazine (Thorazine)
- Thioridazine (Mellaril)
- Tamoxifen 🗸

■ Sildenafil (Viagra)

*What class of med is sildenafil?* It is a phosphodiesterase-5 (PDE5) inhibitor

*How do PDE5 inhibitors affect vision?* Because they have a modest inhibitory effect on PDE-<u>6</u>, an enzyme in the phototransduction process

Sildenafil has another, unrelated ocular effect. What is it? It can cause serous retinal detachments, mimicking central serous chorioretinopathy (CSCR)

What med is the classic cause of CSCR?

What (other) med is yet another cause of CSCR? (You've probably never heard of it--I know I hadn't.) **MEK inhibitors** 

*What are MEK inhibitors used to treat?* Metastatic cancer

*DE5 inhibitors, or just sildenafil?* m can have this effect

effects reversible?

vision

• Causes uveitis with hypopyon

Blue tinting of vision



• Chlorpromazine (Thorazine)

### Blue tinting of vision Retinopathy rare at

- Thioridazine (Mellaril)
- Tamoxifen 🗸

• Sildenafil (Viagra)\*

Sildenafil has another, unrelated ocular effect It can cause serous retinal detachments, mim central serous chorioretinopathy (CSCR)

s t What med is the classic cause of CSCR? t is Corticosteroids

What (other) med is yet another cause of (You've probably never heard of it--I know MEK inhibitors

*What are MEK inhibitors used to treat?* Metastatic cancer *What class of med is sildenafil?* It is a phosphodiesterase-5 (PDE5) inhibitor

What does MEK stand for in this context?





Blue tinting of vision

Retinopathy rare at

- Chlorpromazine (Thorazine)
- Thioridazine (Mellaril)
- Tamoxifen 🗸

• Sildenafil (Viagra)\*

Sildenafil has another, unrelated ocular effect It can cause serous retinal detachments, mim central serous chorioretinopathy (CSCR)

*Is t* What med is the classic cause of CSCR? It is Corticosteroids

What (other) med is yet another cause of (Y<del>ou've probab</del>ly never heard of it--I know MEK inhibitors

*What are MEK inhibitors used to treat?* Metastatic cancer What class of med is sildenafil? It is a phosphodiesterase-5 (PDE5) inhibitor

*What does* MEK *stand for in this context?* Don't ask—it's complicated





Retinopathy rare at

- Chlorpromazine (Thorazine)
- Thioridazine (Mellaril)
- Tamoxifen 🗸

Sildenafil (Viagra)

Sildenafil has another, unrelated ocular effect It can cause serous retinal detachments, mim central serous chorioretinopathy (CSCR)

s t What med is the classic cause of CSCR? t is Corticosteroids

What (other) med is yet another cause of (You've probably never heard of it--I know MEK inhibitors

*What are MEK inhibitors used to treat?* Metastatic cancer *What class of med is sildenafil?* It is a phosphodiesterase-5 (PDE5) inhibitor

What does MEK stand for in this context? Don't ask—it's complicated

What is MEK inhibitor-associated retinopathy called?





Retinopathy rare at

- Chlorpromazine (Thorazine)
- Thioridazine (Mellaril)

## • Tamoxifen 🗸

Sildenafil (Viagra)✓

Sildenafil has another, unrelated ocular effect It can cause serous retinal detachments, mim central serous chorioretinopathy (CSCR)

*Is t What med is the* classic *cause of CSCR?* It is Corticosteroids

What (other) med is yet another cause of (Y<del>ou've probabl</del>y never heard of it--I know MEK inhibitors

*What are MEK inhibitors used to treat?* Metastatic cancer *What class of med is sildenafil?* It is a phosphodiesterase-5 (PDE5) inhibitor

What does MEK stand for in this context? Don't ask—it's complicated

What is MEK inhibitor-associated retinopathy called? It is called 'MEK inhibitor-associated retinopathy' (MEKAR)



Retinopathy rare at

- Chlorpromazine (Thorazine)
- Thioridazine (Mellaril)

## • Tamoxifen 🗸

Sildenafil (Viagra)✓

Sildenafil has another, unrelated ocular effect It can cause serous retinal detachments, mim central serous chorioretinopathy (CSCR)

*Is t* What med is the classic cause of CSCR? It is Corticosteroids

What (other) med is yet another cause of (Y<del>ou've probab</del>ly never heard of it--I know MEK inhibitors

What are MEK inhibitors used to treat? Metastatic cancer *What class of med is sildenafil?* It is a phosphodiesterase-5 (PDE5) inhibitor

What does MEK stand for in this context? Don't ask—it's complicated

What is MEK inhibitor-associated retinopathy called? It is called 'MEK inhibitor-associated retinopathy' (MEKAR)

How prevalent is MEKAR?





Retinopathy rare at

- Chlorpromazine (Thorazine)
- Thioridazine (Mellaril)
- Tamoxifen

Sildenafil (Viagra)

Sildenafil has another, unrelated ocular effect It can cause serous retinal detachments, mim central serous chorioretinopathy (CSCR)

What med is the classic cause of CSCR? ls

(You've probably never heard of it--I know **MEK** inhibitors

What class of med is sildenafil? It is a phosphodiesterase-5 (PDE5) inhibitor

What does MEK stand for in this context? Don't ask-it's complicated

What is MEK inhibitor-associated retinopathy called? It is called 'MEK inhibitor-associated retinopathy' (MEKAR)

*How prevalent is MEKAR?* Very--estimates run as high as 90% of MEK users will experience MEKAR



Blue tinting of vision

Retinopathy rare at

- Chlorpromazine (Thorazine)
- Thioridazine (Mellaril)

## • Tamoxifen 👡

Sildenafil (Viagra)

Sildenafil has another, unrelated ocular effect It can cause serous retinal detachments, mim central serous chorioretinopathy (CSCR)

*Is t* What med is the classic cause of CSCR? It is Corticosteroids

What (other) med is yet another cause of (You've probably never heard of it--I know MEK inhibitors

*What are MEK inhibitors used to treat?* Metastatic cancer *What class of med is sildenafil?* It is a phosphodiesterase-5 (PDE5) inhibitor

What does MEK stand for in this context? Don't ask—it's complicated

What is MEK inhibitor-associated retinopathy called? It is called 'MEK inhibitor-associated retinopathy' (MEKAR)

*How prevalent is MEKAR?* Very--estimates run as high as 90% of MEK users will experience MEKAR

What is the classic finding on exam?





Retinopathy rare at

- Chlorpromazine (Thorazine)
- Thioridazine (Mellaril)

## • Tamoxifen 👡

Sildenafil (Viagra)

Sildenafil has another, unrelated ocular effect It can cause serous retinal detachments, mim central serous chorioretinopathy (CSCR)

*Is t* What med is the classic cause of CSCR? It is Corticosteroids

What (other) med is yet another cause of (You've probably never heard of it--I know MEK inhibitors)

*What are MEK inhibitors used to treat?* Metastatic cancer *What class of med is sildenafil?* It is a phosphodiesterase-5 (PDE5) inhibitor

What does MEK stand for in this context? Don't ask—it's complicated

What is MEK inhibitor-associated retinopathy called? It is called 'MEK inhibitor-associated retinopathy' (MEKAR)

*How prevalent is MEKAR?* Very--estimates run as high as 90% of MEK users will experience MEKAR

What is the classic finding on exam? Multifocal serous RDs throughout the posterior poles OU

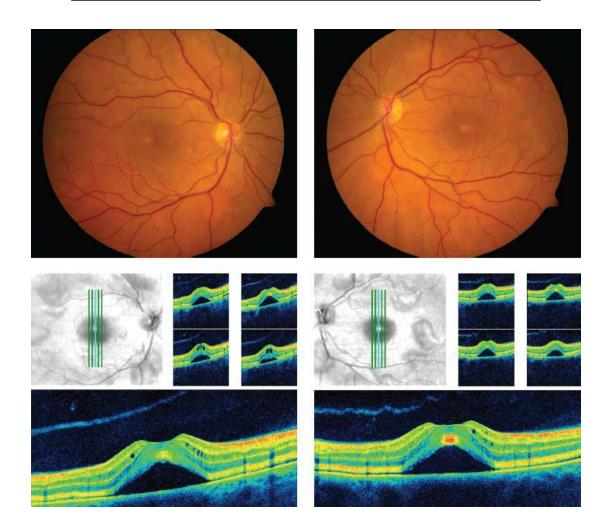

MEK toxicity. Patient reported decreased vision 3 weeks after starting a MEK inhibitor for metastatic cutaneous melanoma. Fundus photos and OCT images demonstrate multifocal serous detachments involving the fovea and around the arcades.



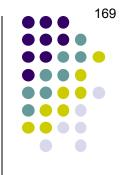

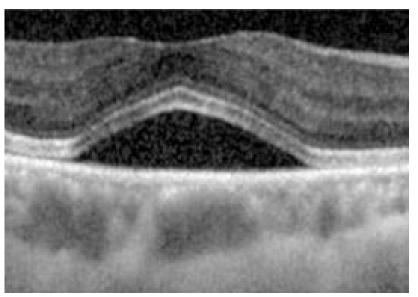

Dome configuration

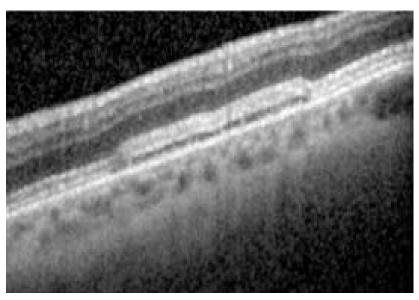

Caterpillar configuration

CSR-like findings in a MEKAR



Blue tinting of vision

Retinopathy rare at

- Chlorpromazine (Thorazine)
- Thioridazine (Mellaril)

## • Tamoxifen 👡

Sildenafil (Viagra)

Sildenafil has another, unrelated ocular effect It can cause serous retinal detachments, mim central serous chorioretinopathy (CSCR)

*Is t* What med is the classic cause of CSCR? It is Corticosteroids

What (other) med is yet another cause of (You've probably never heard of it--I know MEK inhibitors

*What are MEK inhibitors used to treat?* Metastatic cancer *What class of med is sildenafil?* It is a phosphodiesterase-5 (PDE5) inhibitor

What does MEK stand for in this context? Don't ask—it's complicated

What is MEK inhibitor-associated retinopathy called? It is called 'MEK inhibitor-associated retinopathy' (MEKAR)

*How prevalent is MEKAR?* Very--estimates run as high as 90% of MEK users will experience MEKAR

What is the classic finding on exam? Multifocal serous RDs throughout the posterior poles OU

How visually significant is MEKAR?





Retinopathy rare at

- Chlorpromazine (Thorazine)
- Thioridazine (Mellaril)

## • Tamoxifen 🗸

Sildenafil (Viagra)

Sildenafil has another, unrelated ocular effect It can cause serous retinal detachments, mim central serous chorioretinopathy (CSCR)

*Is t* What med is the classic cause of CSCR? It is Corticosteroids

What (other) med is yet another cause of (You've probably never heard of it--I know MEK inhibitors)

*What are MEK inhibitors used to treat?* Metastatic cancer

*What class of med is sildenafil?* It is a phosphodiesterase-5 (PDE5) inhibitor

What does MEK stand for in this context? Don't ask—it's complicated

What is MEK inhibitor-associated retinopathy called? It is called 'MEK inhibitor-associated retinopathy' (MEKAR)

*How prevalent is MEKAR?* Very--estimates run as high as 90% of MEK users will experience MEKAR

*What is the classic finding on exam?* Multifocal serous RDs throughout the posterior poles OU

*How visually significant is MEKAR?* Not very--most pts are asymptomatic, or only slight affected



Blue tinting of vision

Retinopathy rare at

- Chlorpromazine (Thorazine)
- Thioridazine (Mellaril)

## • Tamoxifen 🗸

Sildenafil (Viagra)

Sildenafil has another, unrelated ocular effect It can cause serous retinal detachments, mim central serous chorioretinopathy (CSCR)

*Is t* What med is the classic cause of CSCR? It is Corticosteroids

What (other) med is yet another cause of (You've probably never heard of it--I know MEK inhibitors)

*What are MEK inhibitors used to treat?* Metastatic cancer

*What class of med is sildenafil?* It is a phosphodiesterase-5 (PDE5) inhibitor

What does MEK stand for in this context? Don't ask—it's complicated

What is MEK inhibitor-associated retinopathy called? It is called 'MEK inhibitor-associated retinopathy' (MEKAR)

*How prevalent is MEKAR?* Very--estimates run as high as 90% of MEK users will experience MEKAR

*What is the classic finding on exam?* Multifocal serous RDs throughout the posterior poles OU

*How visually significant is MEKAR?* Not very--most pts are asymptomatic, or only slight affected

Is MEKAR an indication to stop the MEKi?





Blue tinting of vision

Retinopathy rare at

- Chlorpromazine (Thorazine)
- Thioridazine (Mellaril)

## • Tamoxifen 🗸

Sildenafil (Viagra)

Sildenafil has another, unrelated ocular effect It can cause serous retinal detachments, mim central serous chorioretinopathy (CSCR)

*Is t* What med is the classic cause of CSCR? It is Corticosteroids

What (other) med is yet another cause of (Y<del>ou've probabl</del>y never heard of it--I know MEK inhibitors

*What are MEK inhibitors used to treat?* Metastatic cancer

*What class of med is sildenafil?* It is a phosphodiesterase-5 (PDE5) inhibitor

What does MEK stand for in this context? Don't ask—it's complicated

What is MEK inhibitor-associated retinopathy called? It is called 'MEK inhibitor-associated retinopathy' (MEKAR)

*How prevalent is MEKAR?* Very--estimates run as high as 90% of MEK users will experience MEKAR

What is the classic finding on exam? Multifocal serous RDs throughout the posterior poles OU

*How visually significant is MEKAR?* Not very--most pts are asymptomatic, or only slight affected

Is MEKAR an indication to stop the MEKi?



Blue tinting of vision

Retinopathy rare at

- Chlorpromazine (Thorazine)
- Thioridazine (Mellaril)
- Tamoxifen 🗸



*What class of med is sildenafil?* It is a phosphodiesterase-5 (PDE5) inhibitor

What does MEK stand for in this context? Don't ask—it's complicated

Sildenafil has another, unrelated ocular effect It can cause serous retinal detachments, mim central serous chorioretinopathy (CSCR)

Is the classic cause of CSCR?

What (other) med is yet another cause of (You've probably never heard of it--I know MEK inhibitors

*What are MEK inhibitors used to treat?* Metastatic cancer

So when faced with a pt with apparent CSCR, be sure to inquire about three meds: --Steroids --Sildenafil

### --MEK inhibitors

What is the classic finding on exam? Multifocal serous RDs throughout the posterior poles OU

*How visually significant is MEKAR?* Not very--most pts are asymptomatic, or only slight affected

Is MEKAR an indication to stop the MEKi?





- Chlorpromazine (Thorazine)
- Thioridazine (Mellaril) -
- Tamoxifen -
- Sildenafil (Viagra)\*
- Cidofovir?
- Isotretinoin (Accutane)
- Rifabutin
- Digitalis

- Blue tinting of vision
   Retinopathy rare at doses <800 mg/d</li>
- Blair Witch cataract
- Iritis, hypotony can develop
- Causes a crystalline retinopathy
- Causes nyctalopia
- Yellow tinting of vision
- Causes uveitis with hypopyon



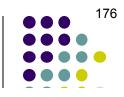

- Chlorpromazine (Thorazine)
- Thioridazine (Mellaril) -
- Tamoxifen -
- Sildenafil (Viagra)
- Cidofovir
- Isotretinoin (Accutane)
- Rifabutin
- Digitalis

- Blue tinting of vision
   Retinopathy rare at doses <800 mg/d</li>
- Blair Witch cataract
   Iritis, hypotony can develop
- Causes a crystalline retinopathy
- Causes nyctalopia
- Yellow tinting of vision
- Causes uveitis with hypopyon





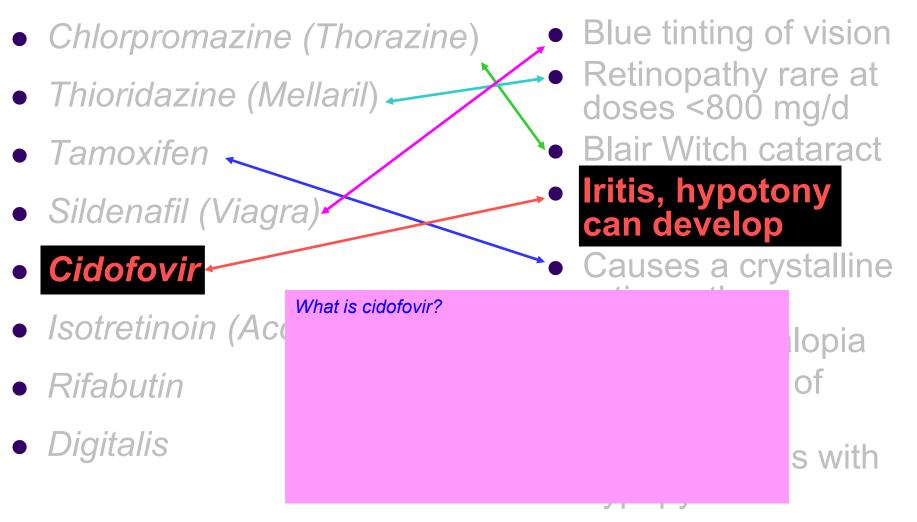





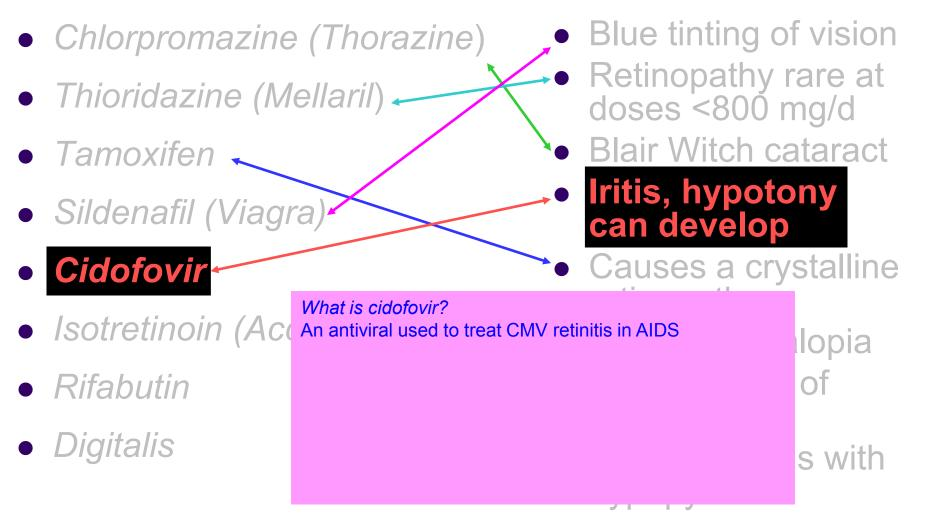





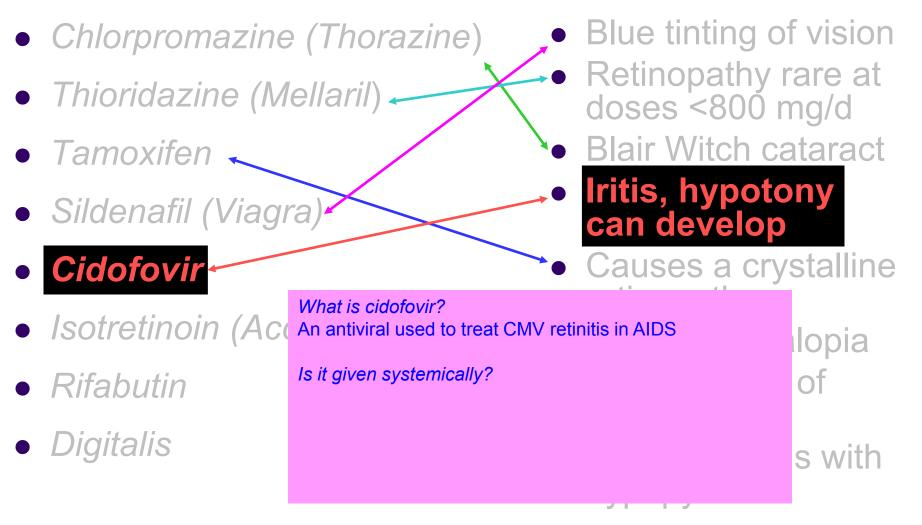



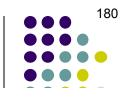

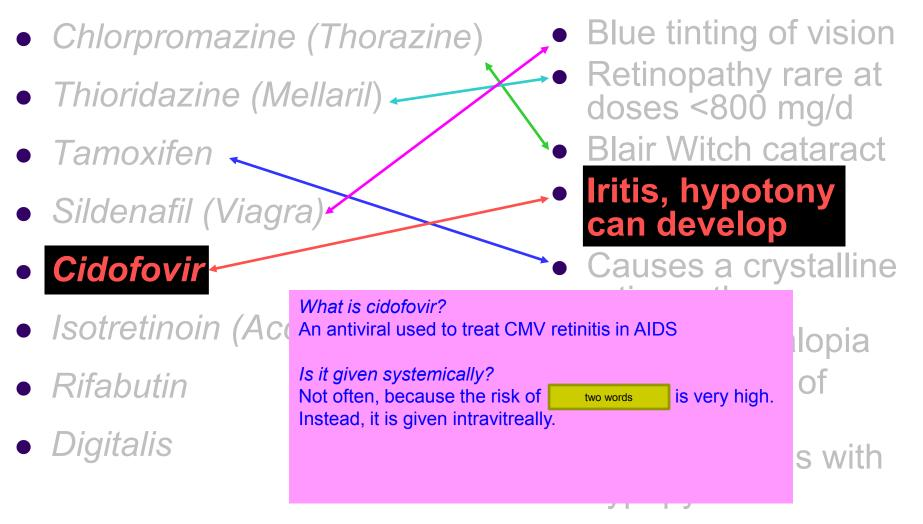





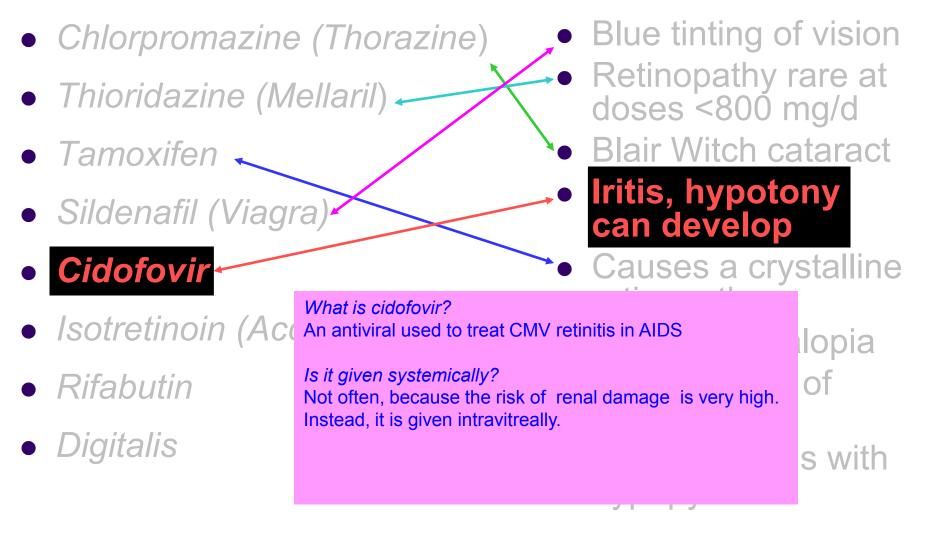





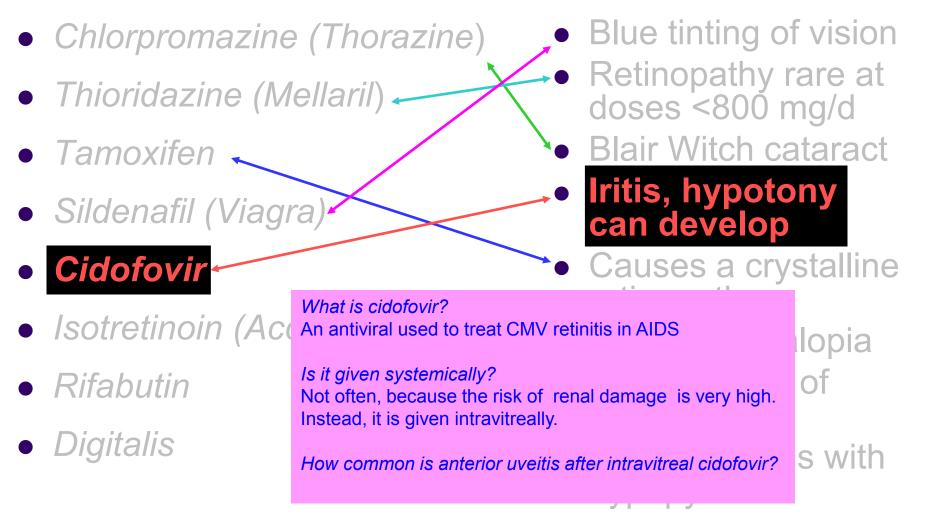



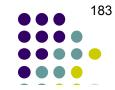

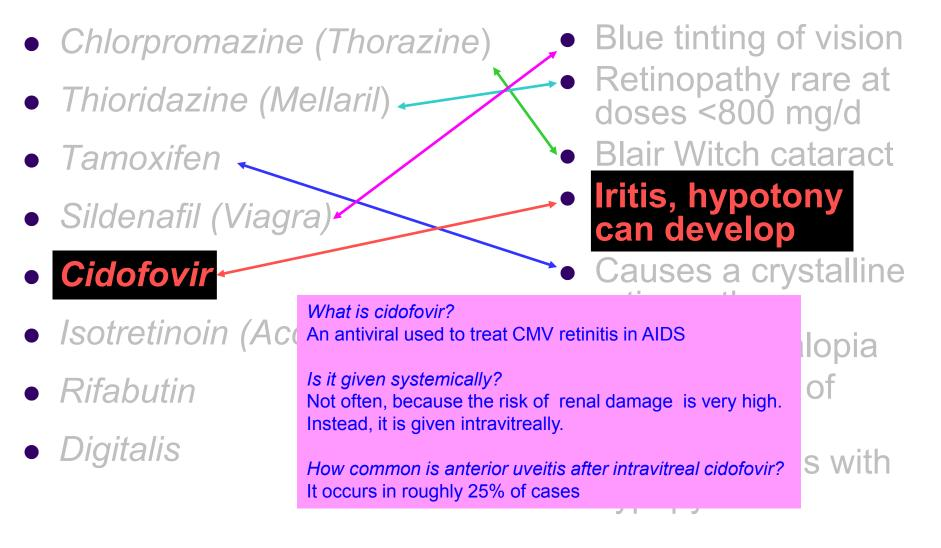

# Q



- Chlorpromazine (Thorazine)
- Thioridazine (Mellaril) -
- Tamoxifen 🗸
- Sildenafil (Viagra)
- Cidofovir 4
- Isotretinoin (Accutane)?
- Rifabutin
- Digitalis

- Blue tinting of vision
   Retinopathy rare at doses <800 mg/d</li>
- Blair Witch cataract
- Iritis, hypotony can develop
- Causes a crystalline retinopathy
- Causes nyctalopia
- Yellow tinting of vision
- Causes uveitis with hypopyon





- Chlorpromazine (Thorazine)
- Thioridazine (Mellaril) -
- Tamoxifen 🗸
- Sildenafil (Viagra)
- Cidofovir ·
- Isotretinoin (Accutane)
- Rifabutin
- Digitalis

- Blue tinting of vision
   Retinopathy rare at doses <800 mg/d</li>
- Blair Witch cataract
- Iritis, hypotony can develop
- Causes a crystalline retinopathy
  - Causes nyctalopia
- Yellow tinting of vision
- Causes uveitis with hypopyon



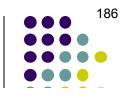

 Chlorpromazine (Thorazine) Blue tinting of vision Retinopathy rare at • Thioridazine (Mellaril) doses <800 mg/d **Blair Witch cataract**  Tamoxifen Iritis, hypotony can Sildenafil (Viagra) develop Causes a crystalline Cidofovir retinopathy Isotretinoin (Accutane) **Causes nyctalopia** In layman's terms, what is nyctalopia? Yellow tinting of Rifabutin vision Digitalis Causes uveitis with hypopyon





 Chlorpromazine (Thorazine) Blue tinting of vision Retinopathy rare at • Thioridazine (Mellaril) doses <800 mg/d Blair Witch cataract Tamoxifen Iritis, hypotony can Sildenafil (Viagra) develop Causes a crystalline Cidofovir retinopathy Isotretinoin (Accutane) **Causes nyctalopia** In layman's terms, what is nyctalopia? Yellow tinting of Rifabutin Night blindness vision Digitalis Causes uveitis with hypopyon





- Chlorpromazine (Thorazine)
- Thioridazine (Mellaril) -
- Tamoxifen 🗸
- Sildenafil (Viagra)
- Cidofovir 4
- Isotretinoin (Accutane)
- Rifabutin
- Digitalis

*In layman's terms, what is* nyctalopia? Night blindness

What is Accutane used to treat?

- Blue tinting of vision
  Retinopathy rare at doses <800 mg/d</li>
- Blair Witch cataract
- lritis, hypotony can develop
- Causes a crystalline retinopathy

## Causes nyctalopia

Yellow tinting of vision



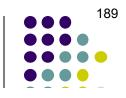

- Chlorpromazine (Thorazine)
- Thioridazine (Mellaril) -
- Tamoxifen 🗸
- Sildenafil (Viagra)
- Cidofovir
- Isotretinoin (Accutane)
- Rifabutin
- Digitalis

*In layman's terms, what is* nyctalopia? Night blindness

*What is Accutane used to treat?* Acne

- Blue tinting of vision
  Retinopathy rare at doses <800 mg/d</li>
- Blair Witch cataract
- lritis, hypotony can develop
- Causes a crystalline retinopathy

## Causes nyctalopia

Yellow tinting of vision





- Chlorpromazine (Thorazine)
- Thioridazine (Mellaril) ←
- Tamoxifen 🗸
- Sildenafil (Viagra)
- Cidofovir
- Isotretinoin (Accutane)
- Rifabutin
- Digitalis

*In layman's terms, what is* nyctalopia? Night blindness

*What is Accutane used to treat?* Acne

What other ocular condition is isotretinoin notorious for causing?

- Blue tinting of vision Retinopathy rare at doses <800 mg/d
- Blair Witch cataract
- lritis, hypotony can develop
- Causes a crystalline retinopathy

## **Causes nyctalopia**

Yellow tinting of vision





- Chlorpromazine (Thorazine)
- Thioridazine (Mellaril) ←
- Tamoxifen 🗸
- Sildenafil (Viagra)
- Cidofovir
- Isotretinoin (Accutane)
- Rifabutin
- Digitalis

*In layman's terms, what is* nyctalopia? Night blindness

*What is Accutane used to treat?* Acne

What other ocular condition is isotretinoin notorious for causing? Idiopathic intracranial hypertension, IIH (aka pseudotumor cerebri, PC)

- Blue tinting of vision Retinopathy rare at doses <800 mg/d
- Blair Witch cataract
- lritis, hypotony can develop
- Causes a crystalline retinopathy

## **Causes nyctalopia**

Yellow tinting of vision

# Q

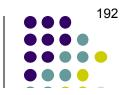

- Chlorpromazine (Thorazine)
- Thioridazine (Mellaril) -
- Tamoxifen 🗸
- Sildenafil (Viagra)
- Cidofovir •
- Isotretinoin (Accutane)
- Rifabutin?
- Digitalis

- Blue tinting of vision
   Retinopathy rare at doses <800 mg/d</li>
- Blair Witch cataract
- Iritis, hypotony can develop
- Causes a crystalline retinopathy
- Causes nyctalopia
  - Yellow tinting of vision
  - Causes uveitis with hypopyon





- Chlorpromazine (Thorazine)
- Thioridazine (Mellaril) -
- Tamoxifen 🗸
- Sildenafil (Viagra)
- Cidofovir •
- Isotretinoin (Accutane)
- Rifabutin +
- Digitalis

- Blue tinting of vision
   Retinopathy rare at doses <800 mg/d</li>
- Blair Witch cataract
- Iritis, hypotony can develop
- Causes a crystalline retinopathy
- Causes nyctalopia
- Yellow tinting of vision
  - Causes uveitis with hypopyon



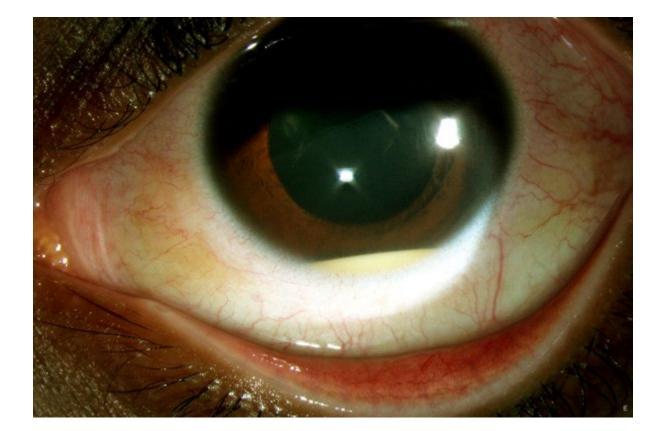

Rifabutin-associated uveitis with hypopyon





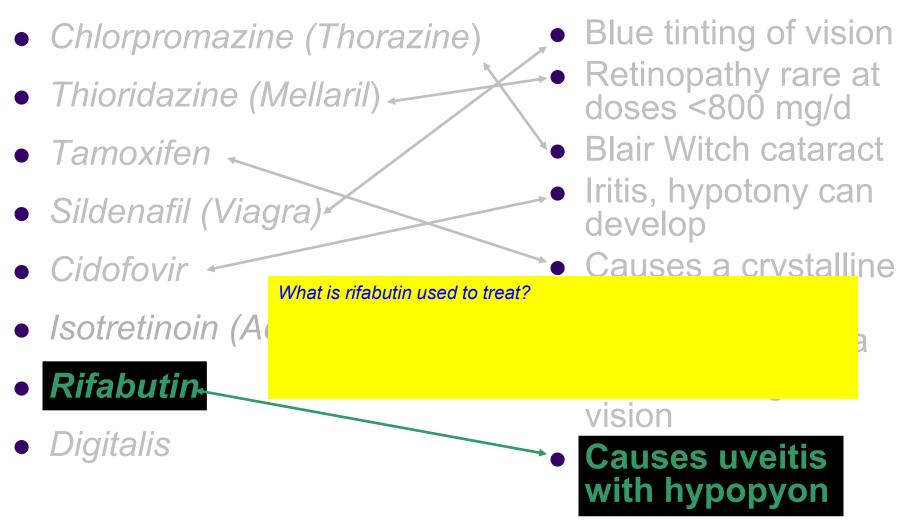





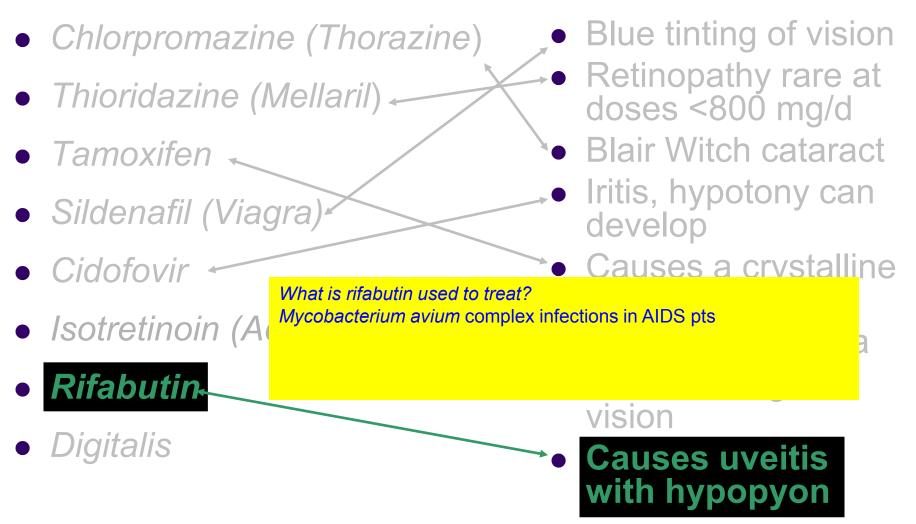





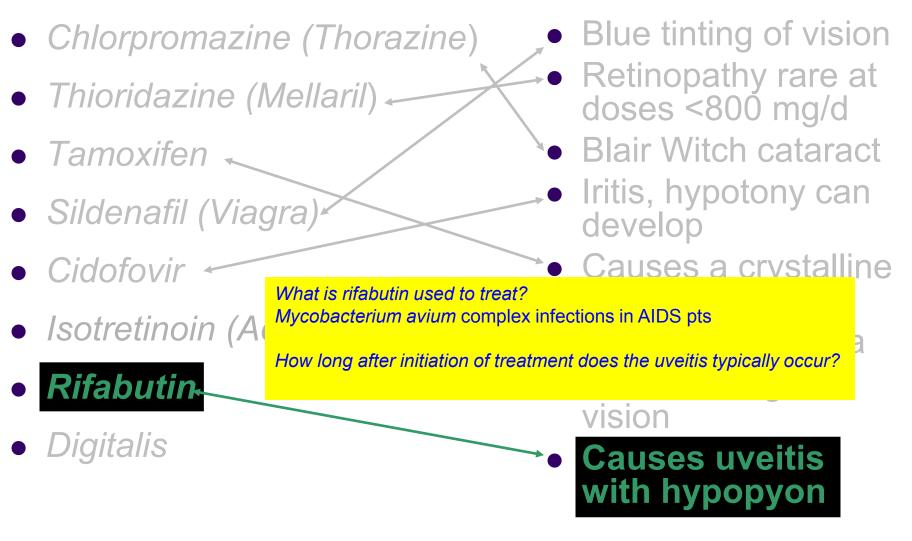





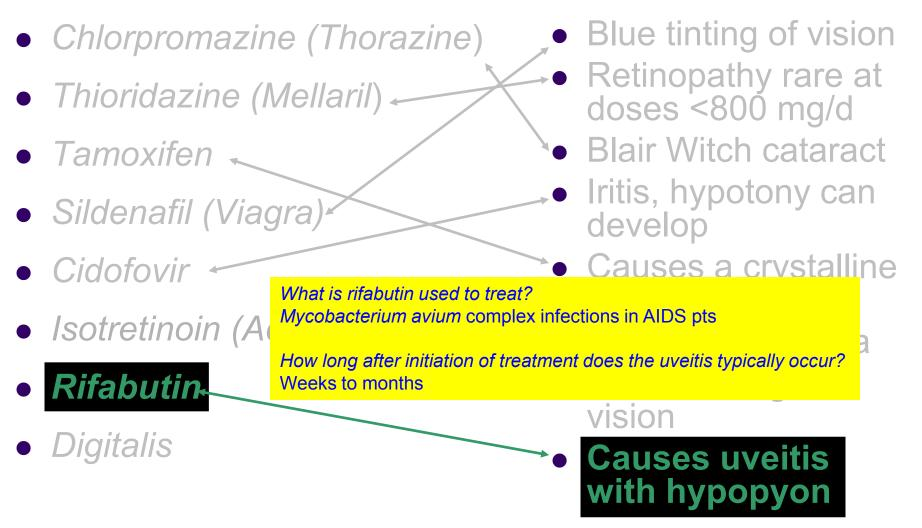

# Q



- Chlorpromazine (Thorazine)
- Thioridazine (Mellaril) -
- Tamoxifen 🗸
- Sildenafil (Viagra)
- Cidofovir 4
- Isotretinoin (Accutane)
- Rifabutin 👡
- Digitalis?

- Blue tinting of vision
   Retinopathy rare at doses <800 mg/d</li>
- Blair Witch cataract
- Iritis, hypotony can develop
- Causes a crystalline retinopathy
- Causes nyctalopia
- Yellow tinting of vision
- Causes uveitis with hypopyon



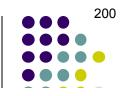

- Chlorpromazine (Thorazine)
- Thioridazine (Mellaril) ←
- Tamoxifen 🗸
- Sildenafil (Viagra)
- Cidofovir 4
- Isotretinoin (Accutane)
- Rifabutin 👡
- Digitalis

- Blue tinting of vision
   Retinopathy rare at doses <800 mg/d</li>
- Blair Witch cataract
- Iritis, hypotony can develop
- Causes a crystalline retinopathy
- Causes nyctalopia
  - Yellow tinting of vision
- Causes uveitis with hypopyon





- Chlorpromazine (Thorazine)
- Thioridazine (Mellaril)
- Tamoxifen .

In general (and non-technical) terms, what sort of drug is alkyl nitrite?



- Blue tinting of vision
   Retinopathy rare at doses <800 mg/d</li>
- Blair Witch cataract
- Iritis, hypotony can develop
- Causes a crystalline retinopathy
- Causes nyctalopia
  - Yellow tinting of vision
  - Causes uveitis with hypopyon



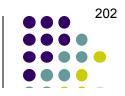

- Chlorpromazine (Thorazine)
- Thioridazine (Mellaril)
- Tamoxifen -

■ Digitalis



- Blue tinting of vision
   Retinopathy rare at doses <800 mg/d</li>
- Blair Witch cataract
- Iritis, hypotony can develop
- Causes a crystalline retinopathy
- Causes nyctalopia
  - Yellow tinting of vision
  - Causes uveitis with hypopyon



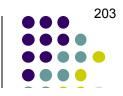

- Chlorpromazine (Thorazine)
- Thioridazine (Mellaril)
- Tamoxifen .

What is its street name?



- Blue tinting of vision
   Retinopathy rare at doses <800 mg/d</li>
- Blair Witch cataract
- Iritis, hypotony can develop
- Causes a crystalline retinopathy
- Causes nyctalopia
  - Yellow tinting of vision
  - Causes uveitis with hypopyon





- Chlorpromazine (Thorazine)
- Thioridazine (Mellaril)
- Tamoxifen .

What is its street name? It has many, but the OGs of the BCSC refer to it as



- Blue tinting of vision
   Retinopathy rare at doses <800 mg/d</li>
- Blair Witch cataract
- Iritis, hypotony can develop
- Causes a crystalline retinopathy
- Causes nyctalopia
- Yellow tinting of vision
- Causes uveitis with hypopyon



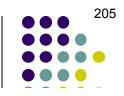

- Chlorpromazine (Thorazine)
- Thioridazine (Mellaril)
- Tamoxifen .

What is its street name? It has many, but the OGs of the BCSC refer to it as poppers



- Blue tinting of vision
   Retinopathy rare at doses <800 mg/d</li>
- Blair Witch cataract
- Iritis, hypotony can develop
- Causes a crystalline retinopathy
- Causes nyctalopia
  - Yellow tinting of vision
  - Causes uveitis with hypopyon





- Chlorpromazine (Thorazine)
- Thioridazine (Mellaril)
- Tamoxifen .

What is its street name?

It has many, but the OGs of the BCSC refer to it as poppers

What two desired effects does alkyl nitrite have on the user?

Digitalis

Alkyl nitrite

- Blue tinting of vision
   Retinopathy rare at doses <800 mg/d</li>
- Blair Witch cataract
- Iritis, hypotony can develop
- Causes a crystalline retinopathy
- Causes nyctalopia
- Yellow tinting of vision
- Causes uveitis with hypopyon



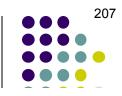

- Chlorpromazine (Thorazine)
- Thioridazine (Mellaril)
- Tamoxifen .

What is its street name? It has many, but the OGs of the BCSC refer to it as poppers

What two desired effects does alkyl nitrite have on the user?

- --It induces euphoria
- --It relaxes smooth muscles
- Digitalis



- Blue tinting of vision
   Retinopathy rare at doses <800 mg/d</li>
- Blair Witch cataract
- Iritis, hypotony can develop
- Causes a crystalline retinopathy
- Causes nyctalopia
- Yellow tinting of vision
- Causes uveitis with hypopyon



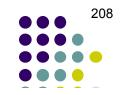

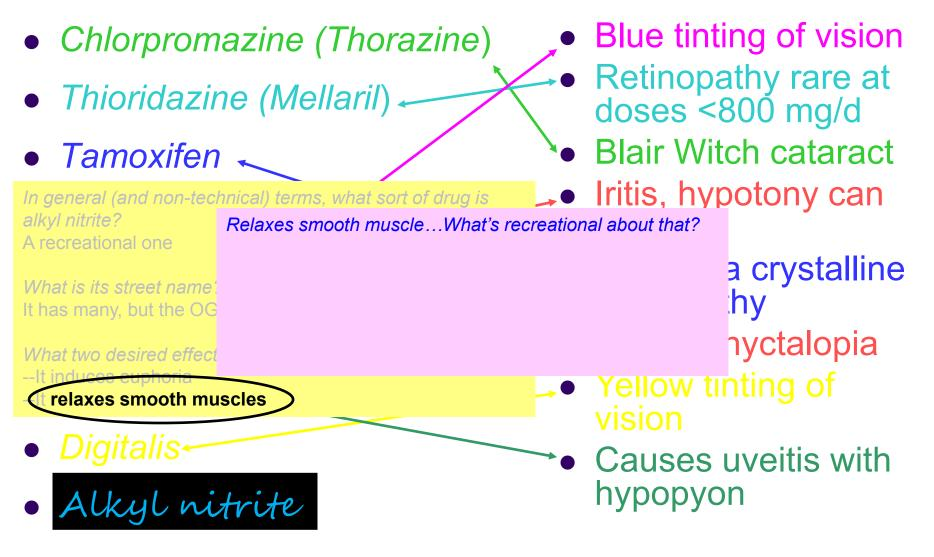



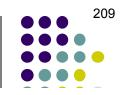

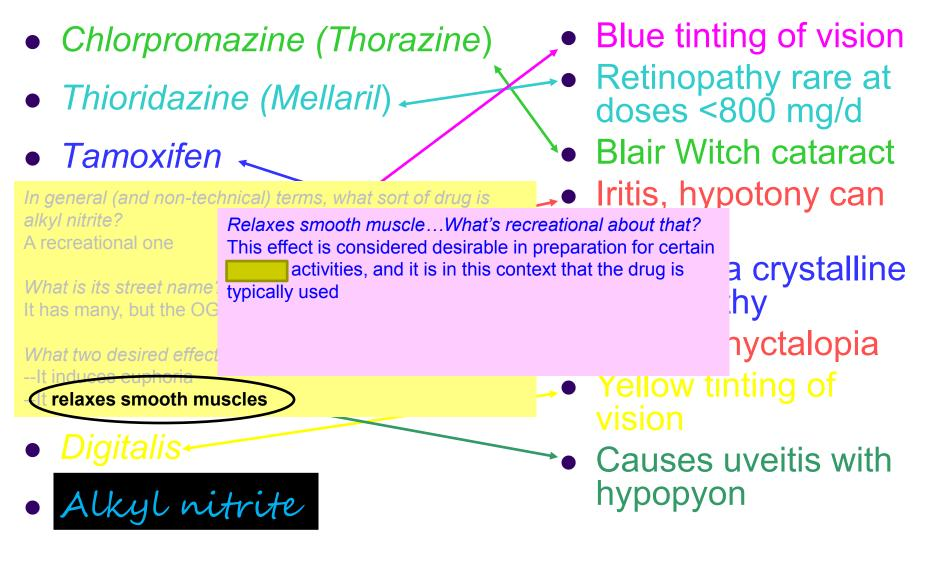





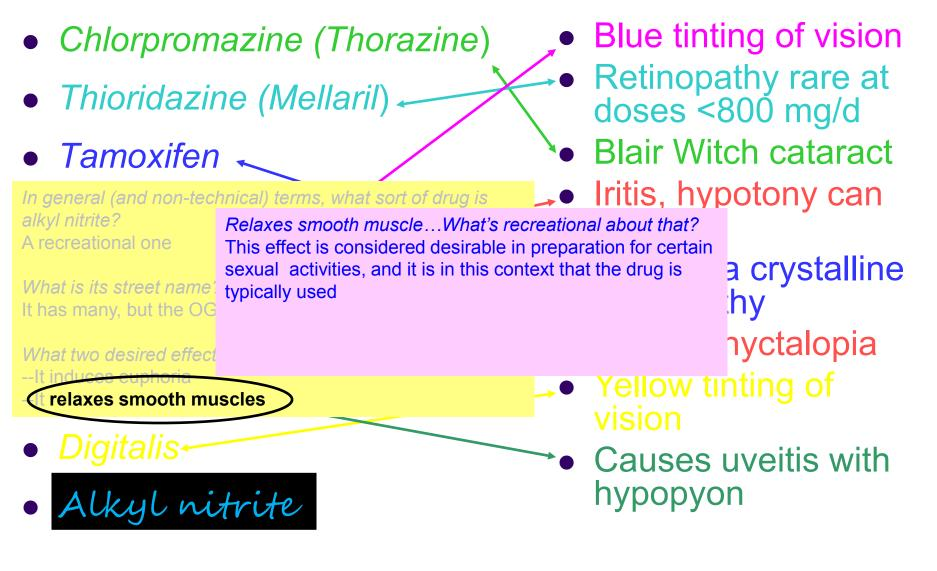





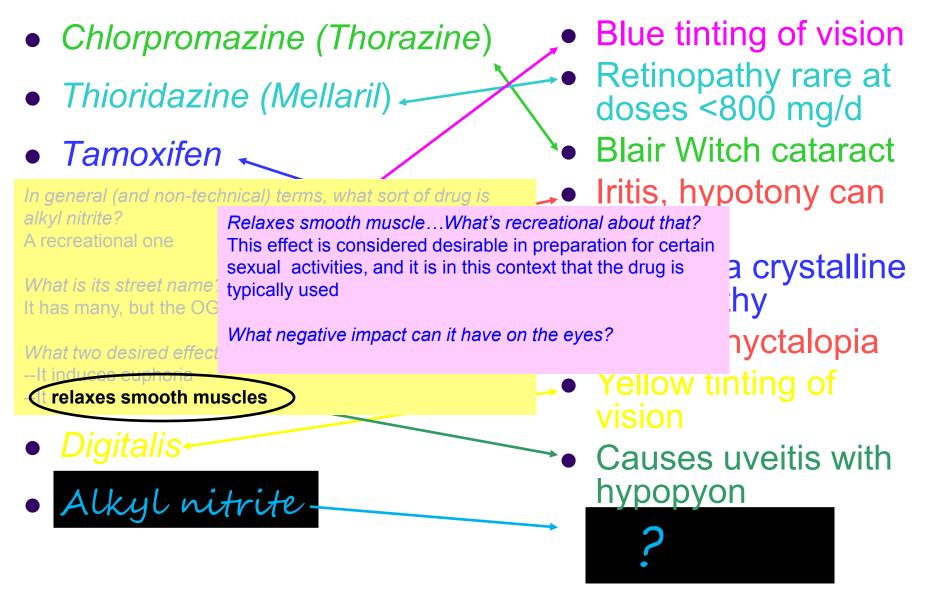





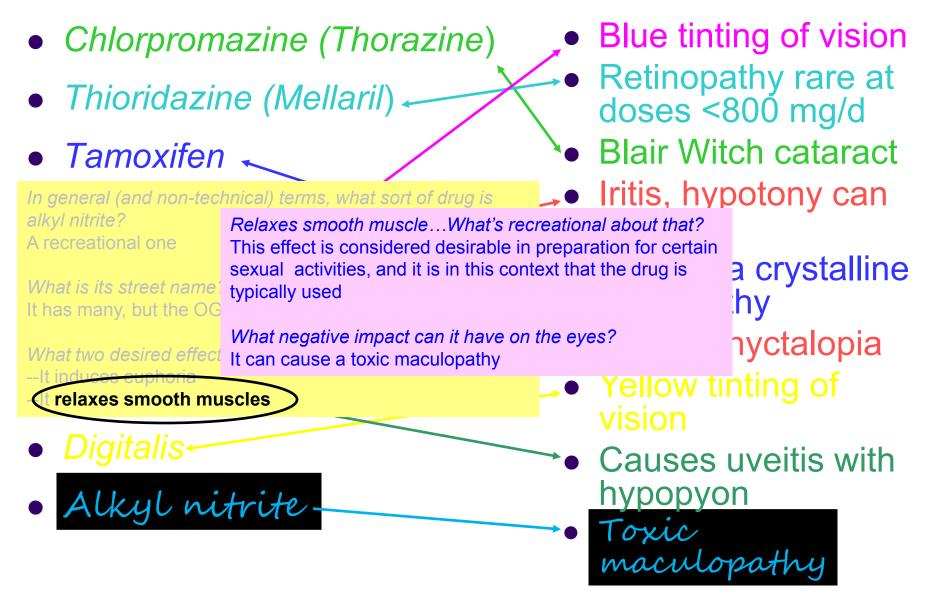





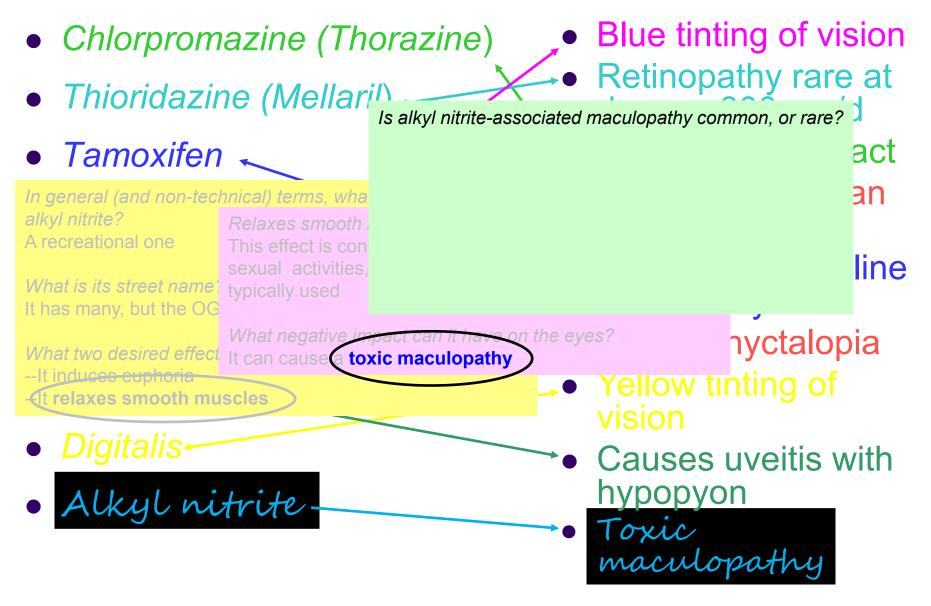





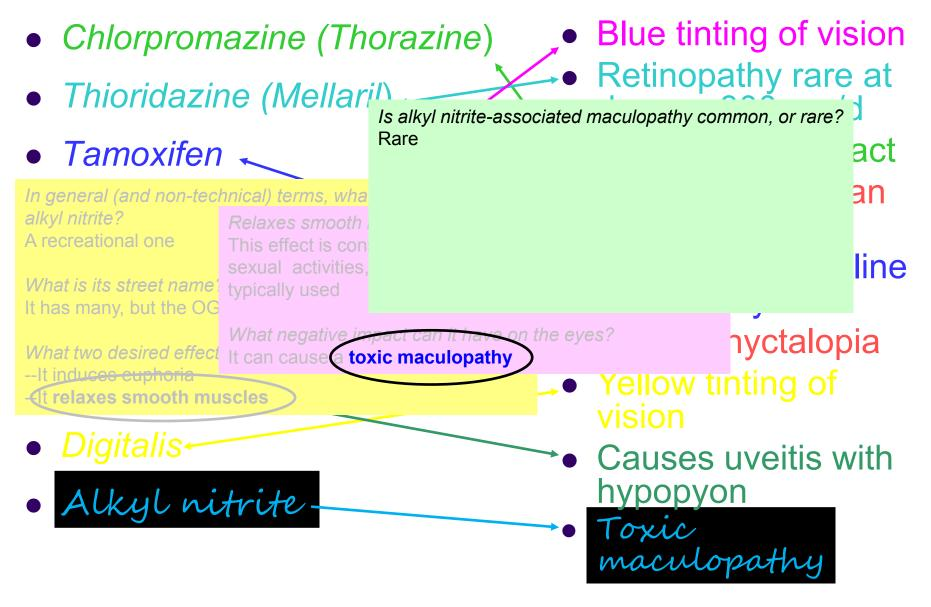





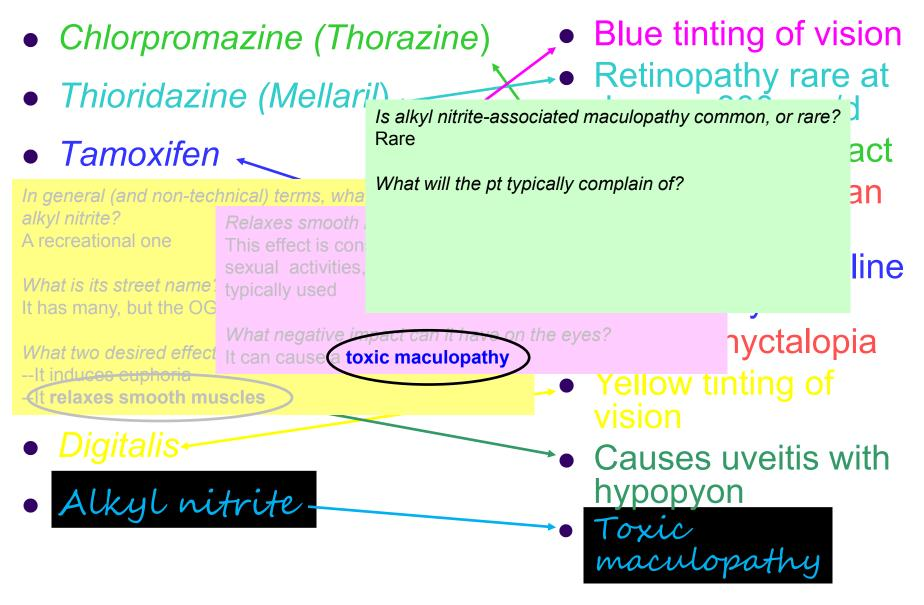





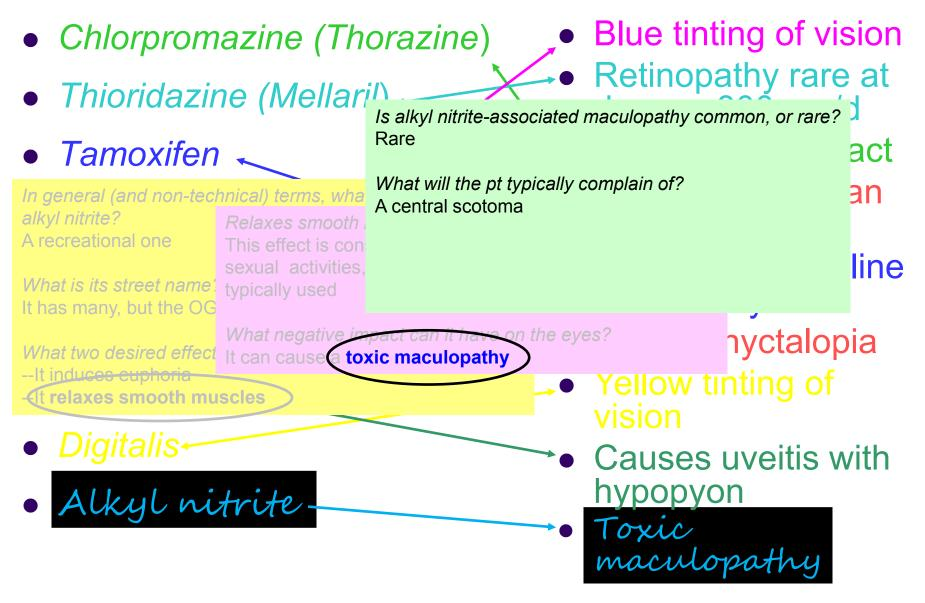





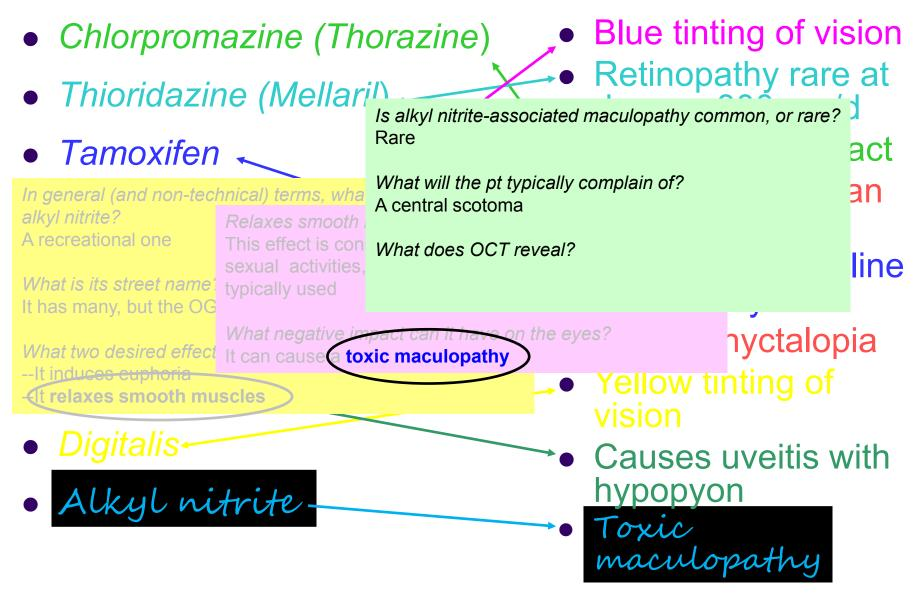





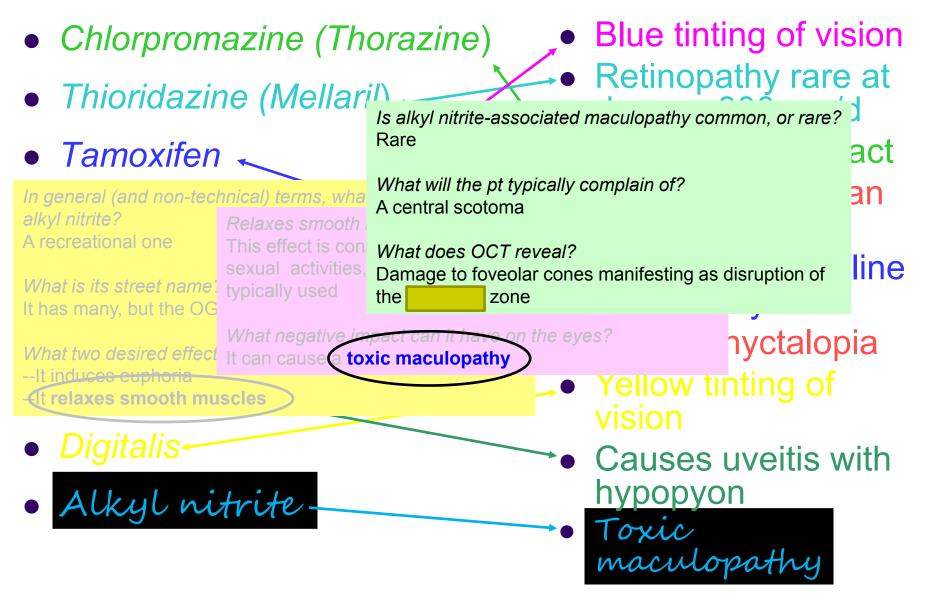





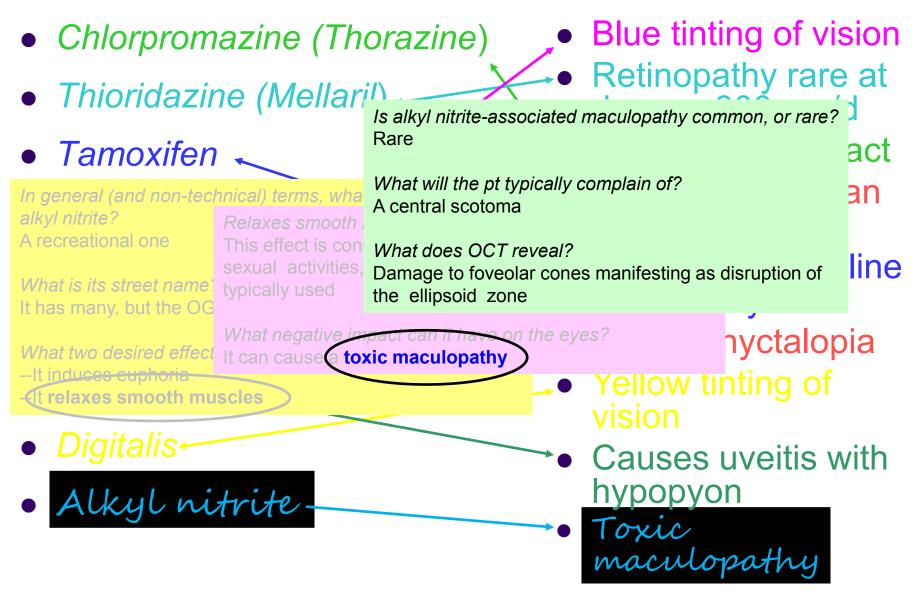



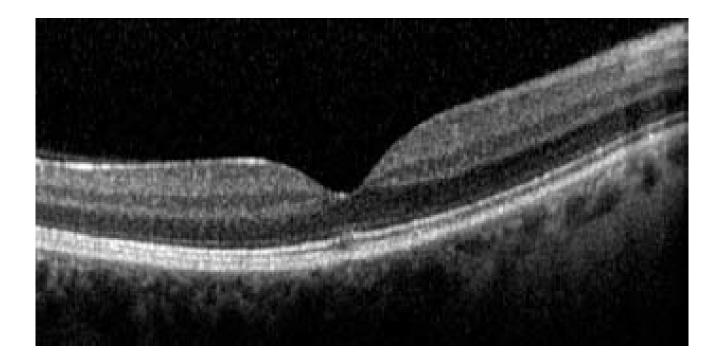

SD-OCT shows maculopathy in the eye of a patient with a 10-day history of a 'central white spot' that developed after inhalation of an alkyl nitrite ("popper") for recreational purposes. Note the ellipsoid-zone disruption.